Endograft for Aortoiliac Occlusive and Aneurysmal Disease

Case Presentation

Darren B. Schneider, MD
Associate Professor of Surgery
Chief, Vascular and Endovascular Surgery



Disclosure Statement of Financial Interest

Within the past 12 months, I or my spouse/partner have had a financial interest/arrangement or affiliation with the organization(s) listed below.

Affiliation/Financial Relationship

- Grant/Research Support
- Consulting Fees/Honoraria
- Major Stock Shareholder/Equity
- Royalty Income
- Ownership/Founder
- Intellectual Property Rights
- Other Financial Benefit

Company

- Cook, Endologix, W.L. Gore
- Abbott, Endologix, W.L. Gore
- N/A
- N/A
- N/A
- N/A
- N/A

All TCT 2018 faculty disclosures are listed online and on the App.



Case History

63 yo M with disabling B LE claudication with pain free walking distance < ½ block and numbness L foot/toes

PMH Soc Hx Meds

CAD PCI/stents Former smoker ASA 81

ESRD on HD LUE AVF (40 pack-years) Prasugrel

HL Rosuvastatin

HTN Allergy: NKDA Metoprolol

Lisinopril

Case History

63 yo M with disabling B LE claudication with pain free walking distance < ½ block and numbness L foot/toes

Exam

LUE AVF w thrill

Absent B fem, pop, and pedal pulses

No wounds or gangrene

CTA

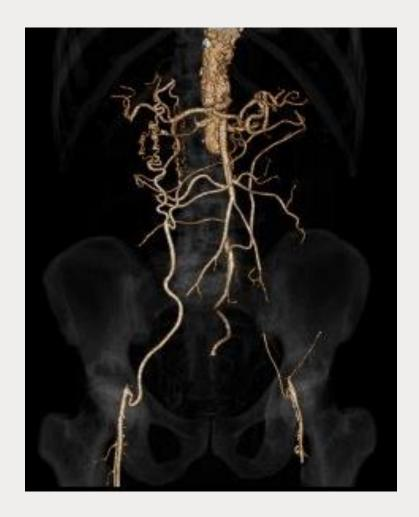

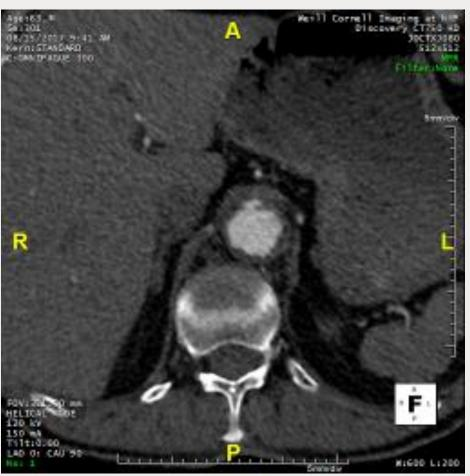

CTA

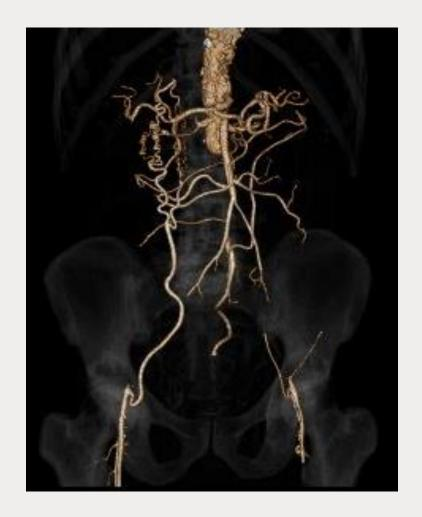

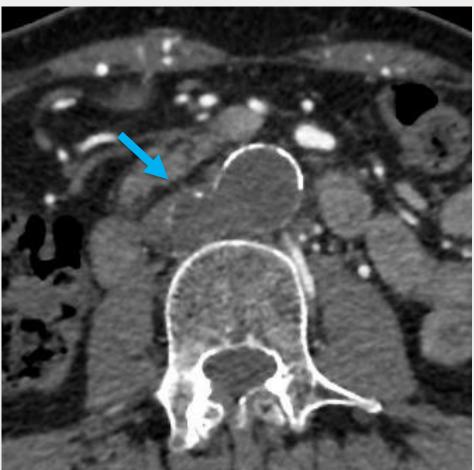

Options

- Open surgical repair: aorto-femoral bypass
- > Open surgical repair: axillo-femoral bypass
- Endovascular intervention: EVAR bifurcated
- Hybrid: EVAR AUI + fem-fem
- Non-operative: exercise, Rx, risk factor modification

Options

- > Open surgical repair: aorto-femoral bypass
- > Open surgical repair: axillo-femoral bypass
- Endovascular intervention: EVAR bifurcated
- > Hybrid: EVAR AUI + fem-fem
- Non-operative: exercise, Rx, risk factor modification

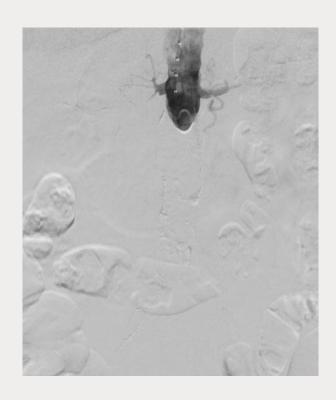

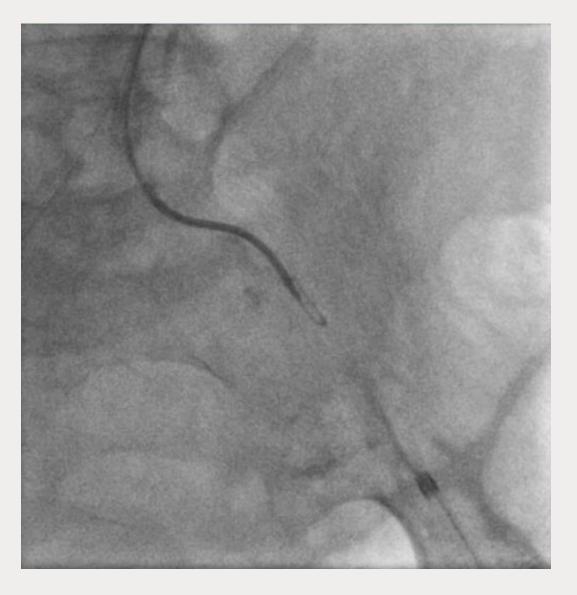

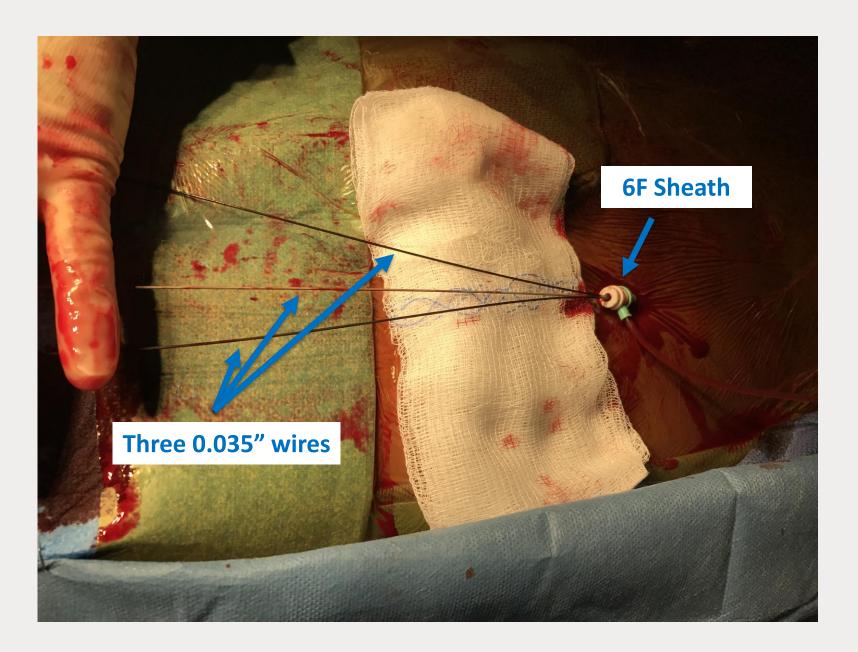

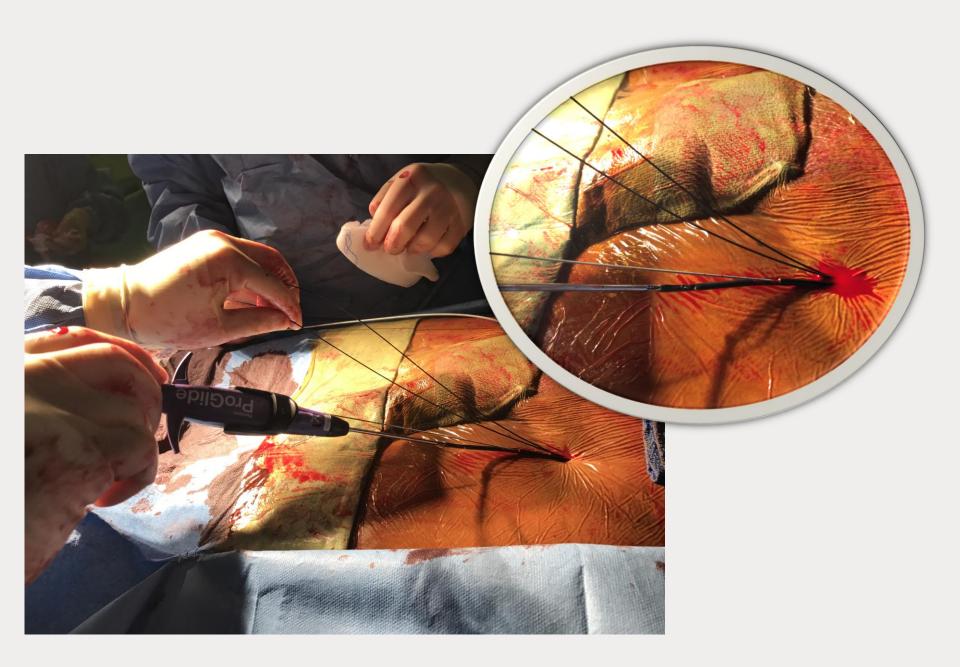

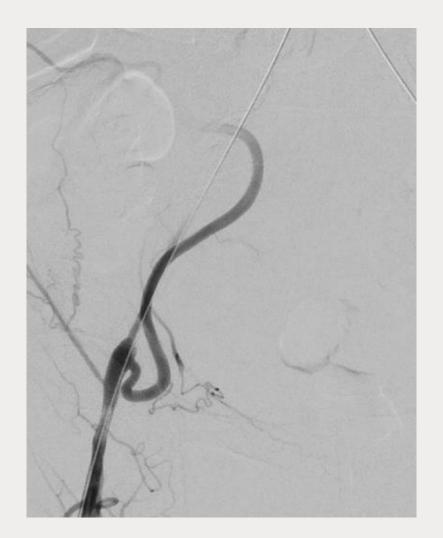



> Reline B iliac arteries with covered stents











