Case Presentation

- 64 year old man
- Being followed for two pericallosal fusiform aneurysms for 5 years
- Enlarged recently





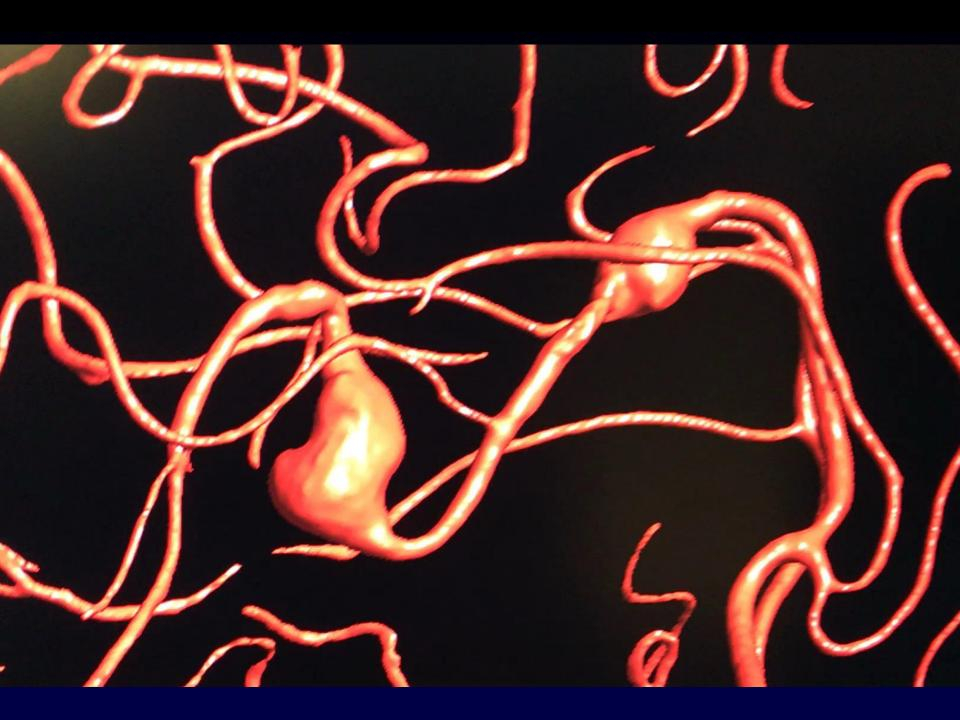

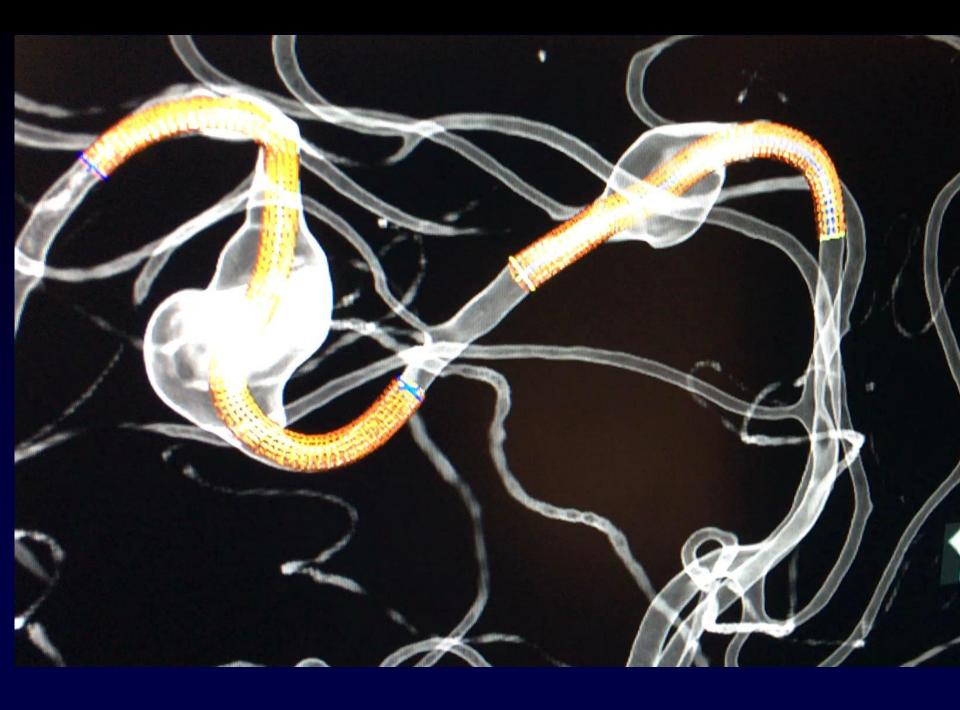

Case Presentation

- Neuron Max
- Navien 0.58
- Phenom
- First PED 3 x 30
- Second PED 2.5 x 18

