



AVM Removal of Onyx

R. Chapot



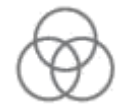

czek, Adalbert Gregor(M)
D: 0002464027
I01426533300
.1884 (032Y)

10.11.2016 10:
Se
BildN
LAOR/
CRAC/A



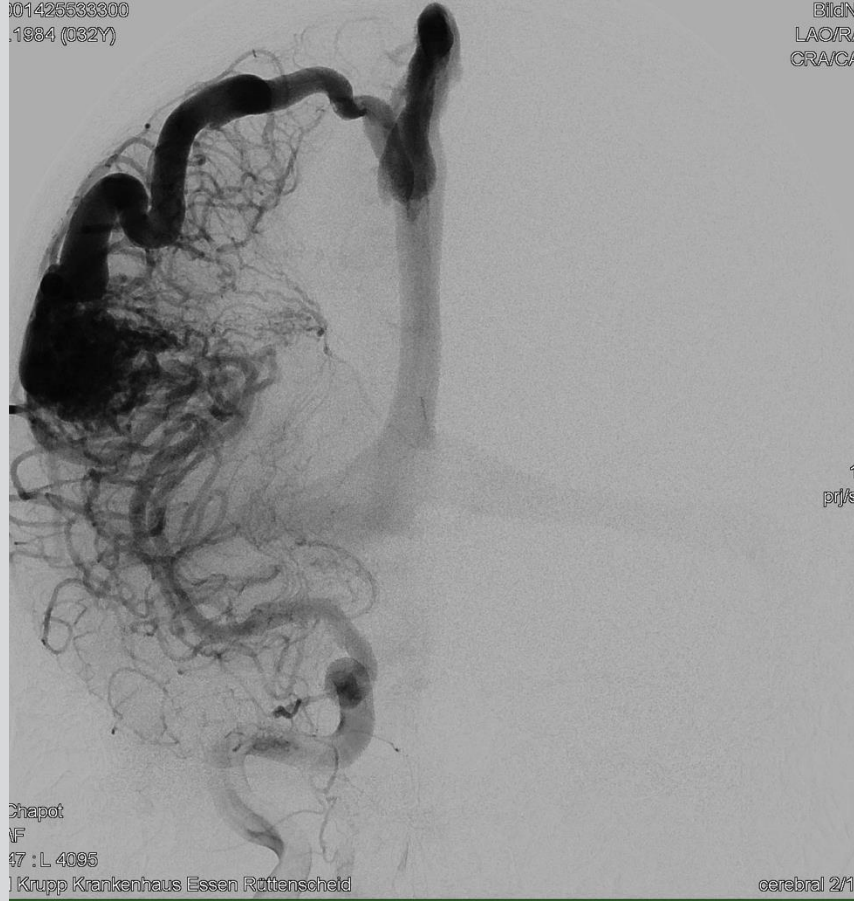

1
pr/s

Chapot
NF
37 : L 4095
Krupp Krankenhaus Essen Rüttenscheid

cerebral 2/1

czek, Adalbert Gregor(M)
D: 0002464027
I01426533300
.1884 (032Y)

10.11.2016 10:
Se
BildN
LAOR/
CRAC/A

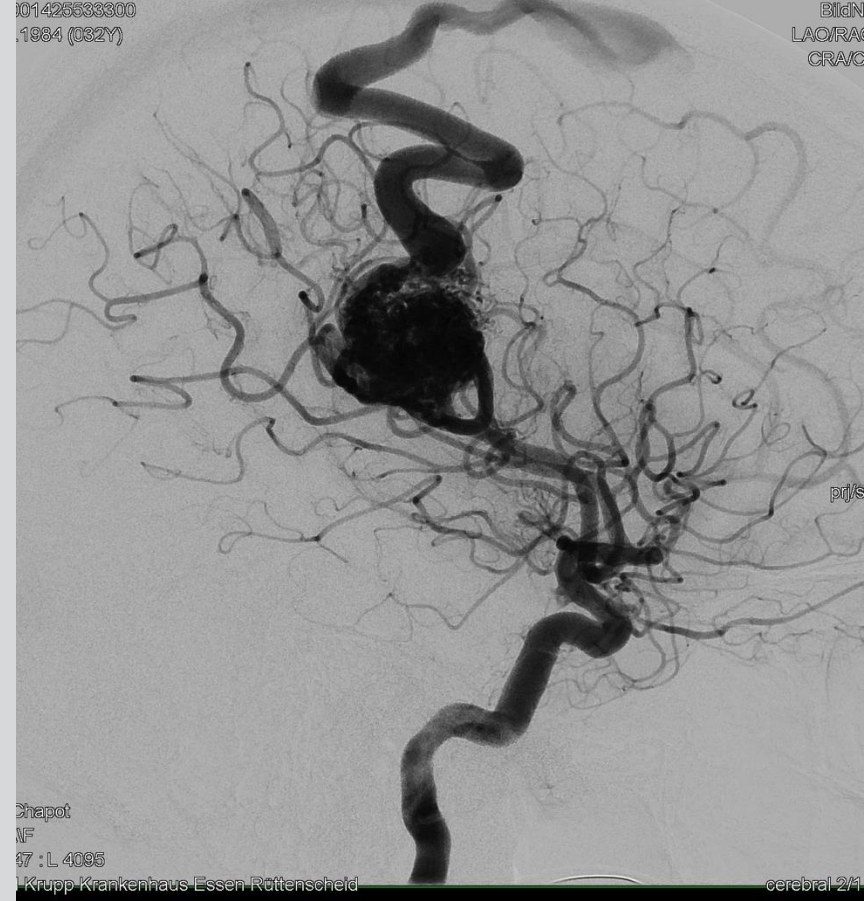

pr/s

Chapot
NF
37 : L 4095
Krupp Krankenhaus Essen Rüttenscheid

cerebral 2/1

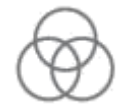

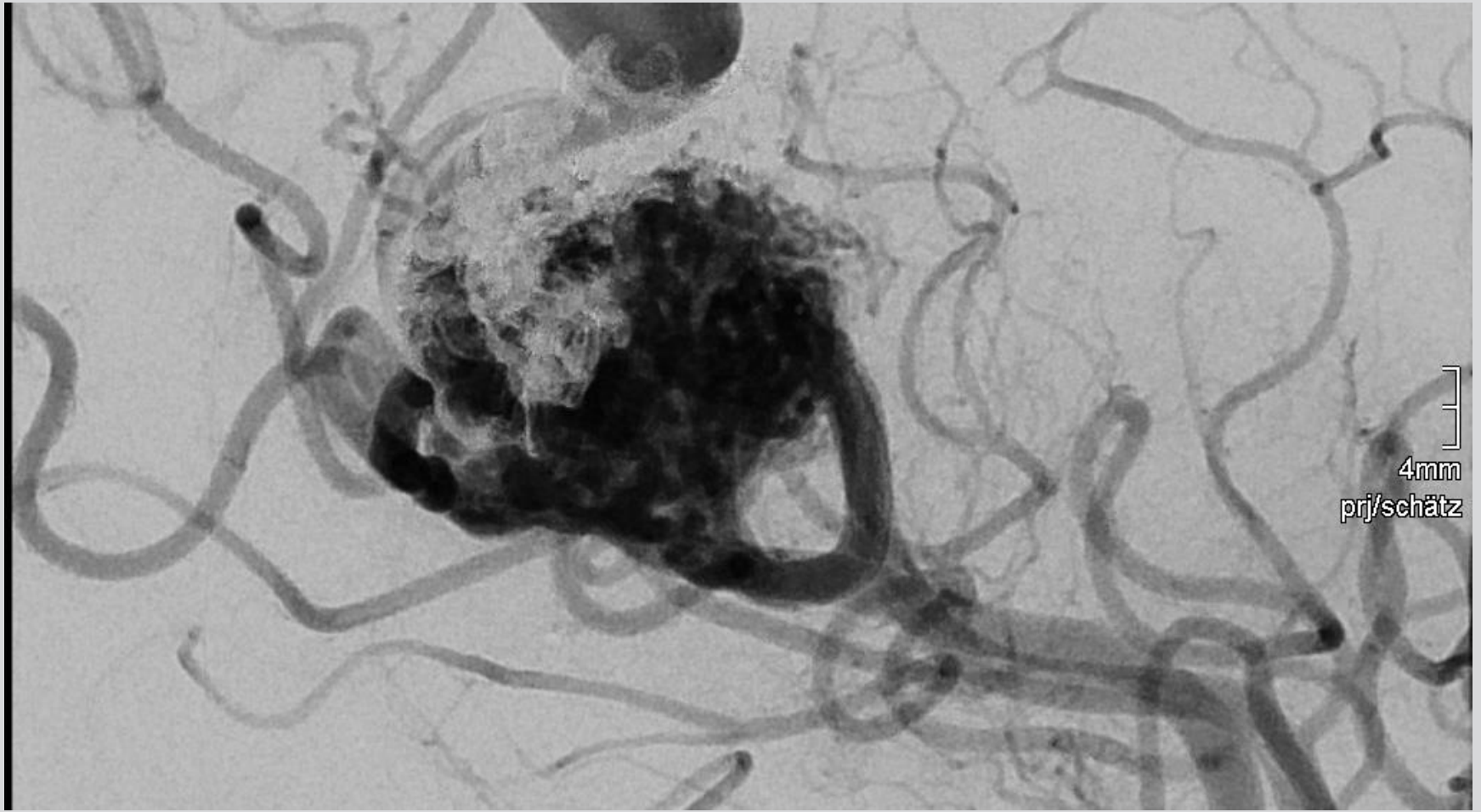

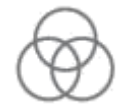

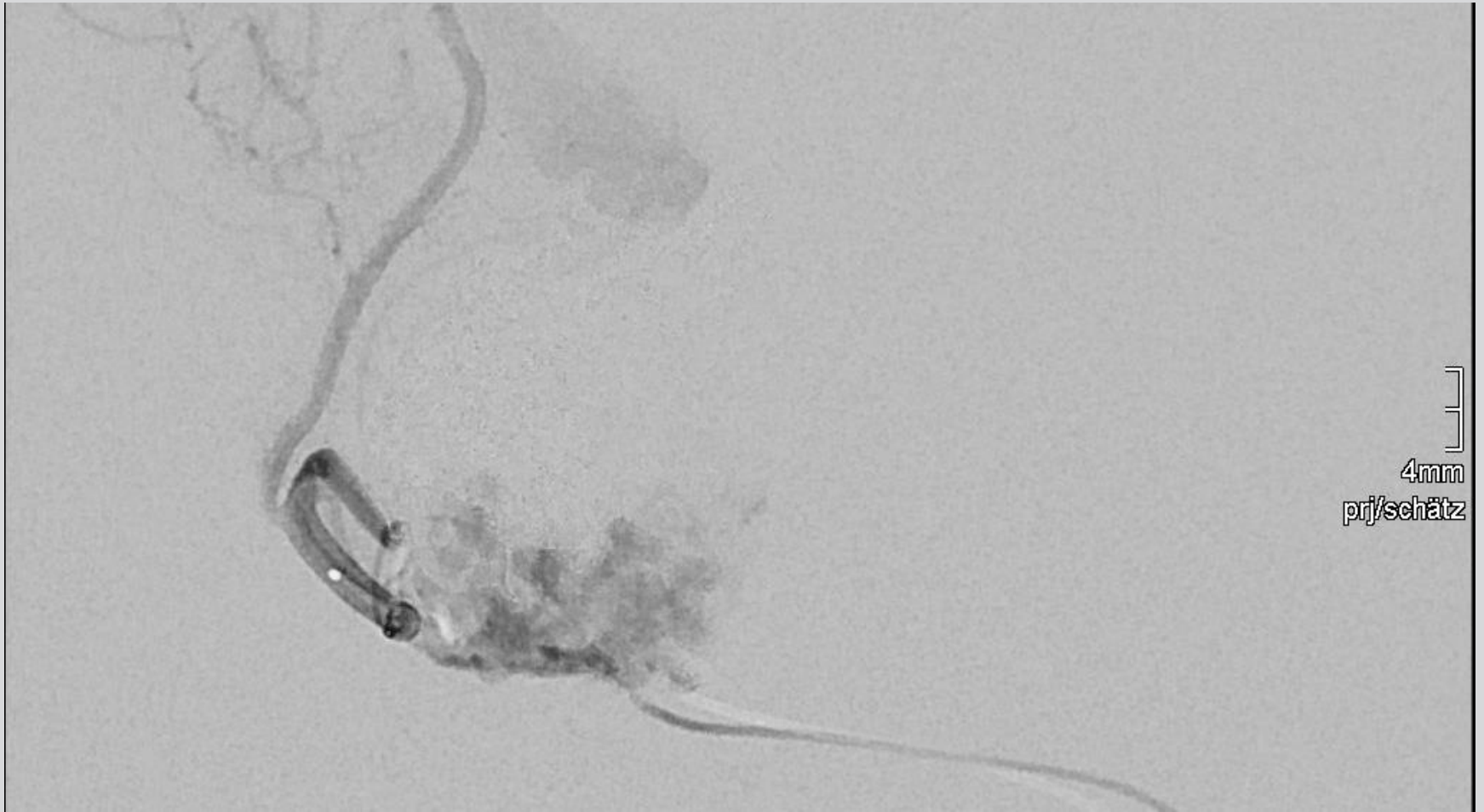

4mm
prj/schätz

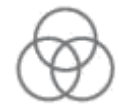

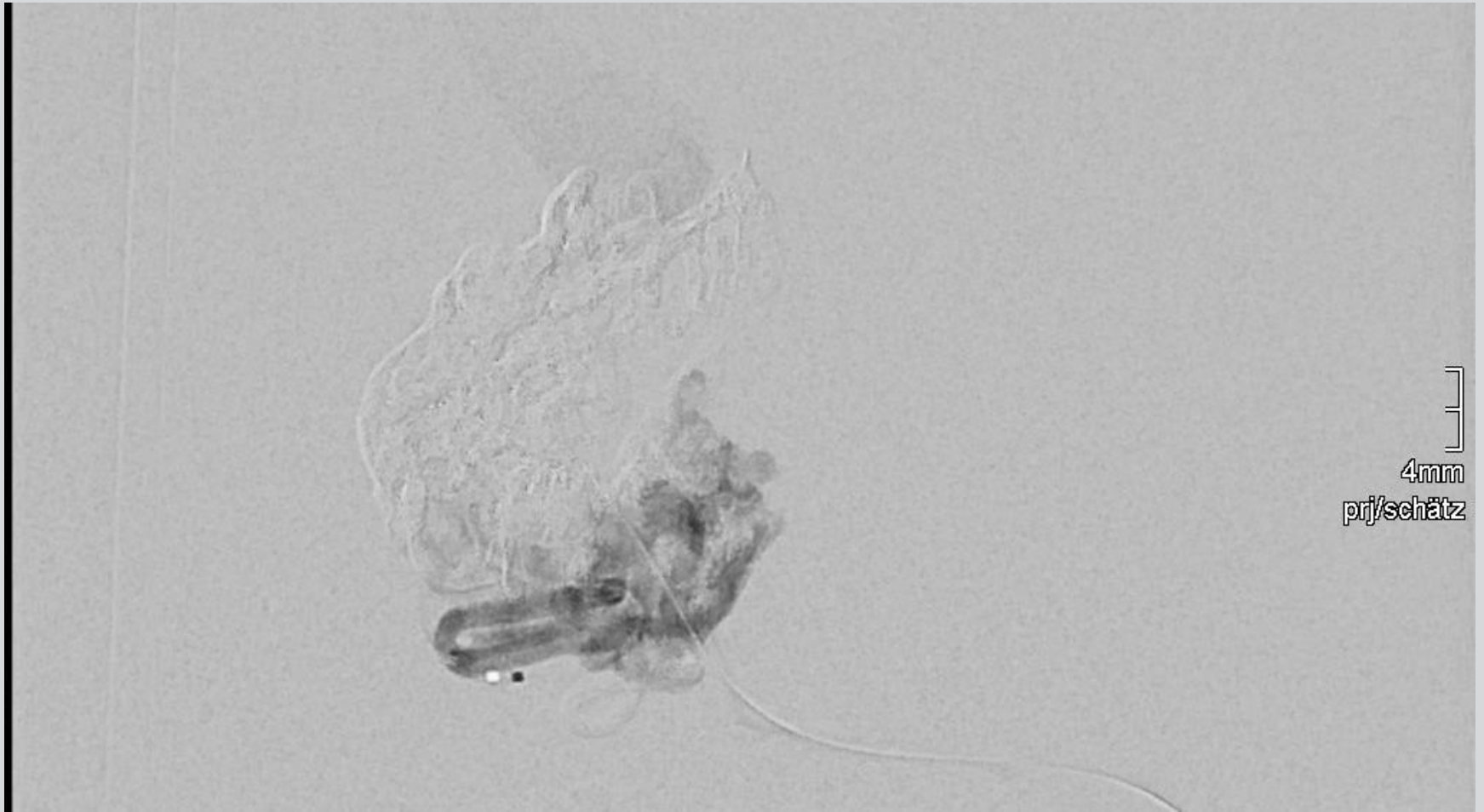

4mm
prj/schätz



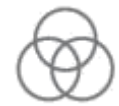

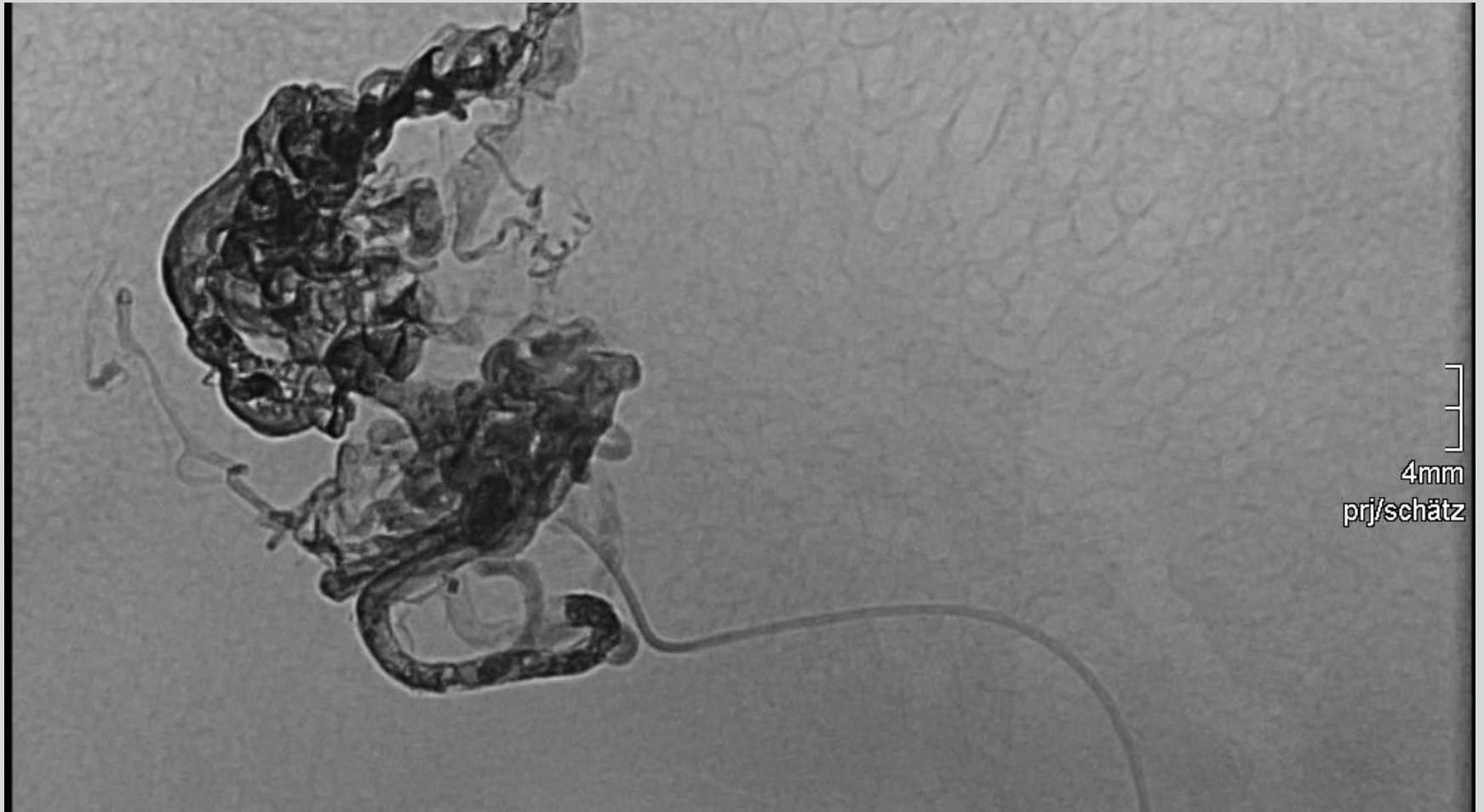



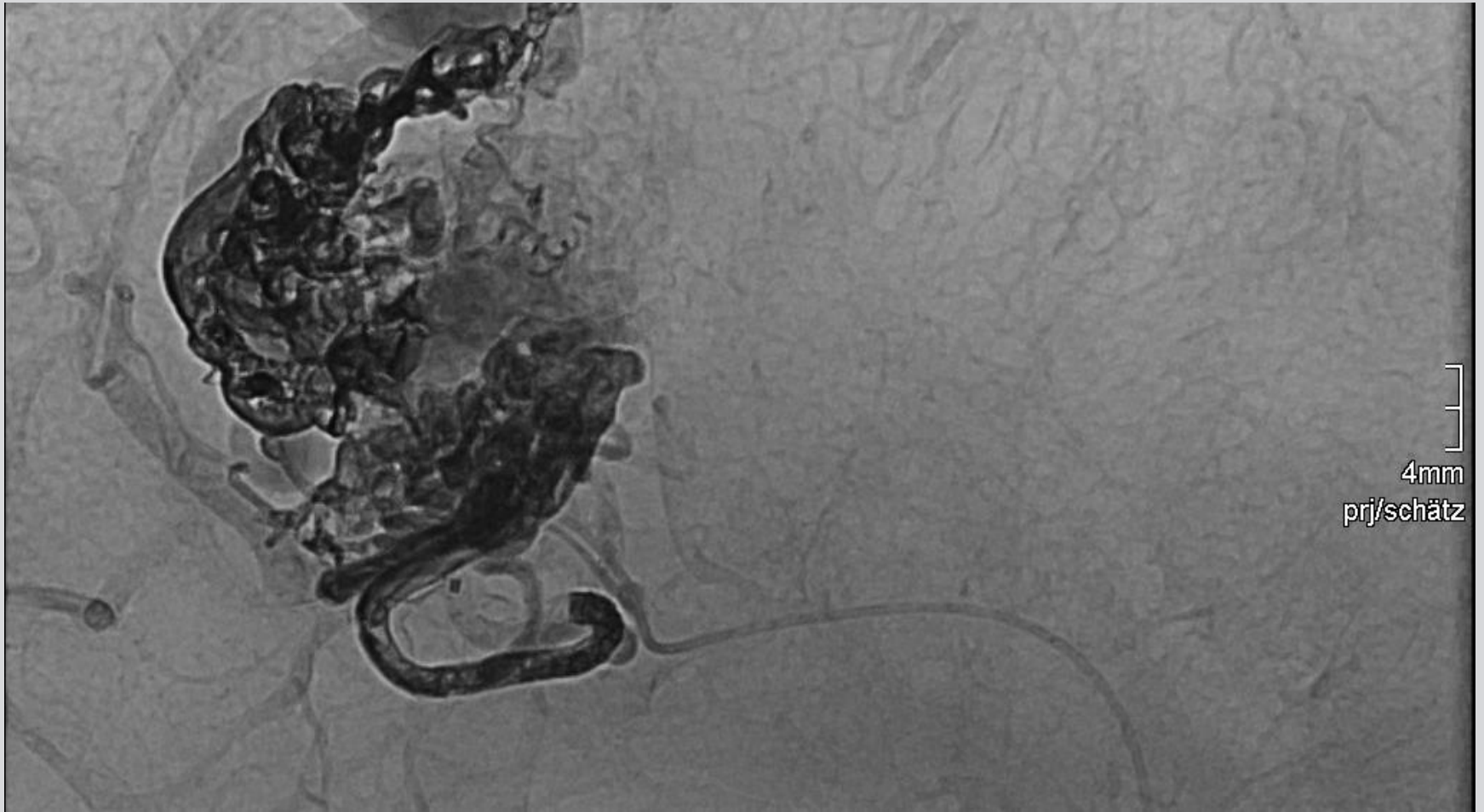

4mm
prj/schätz







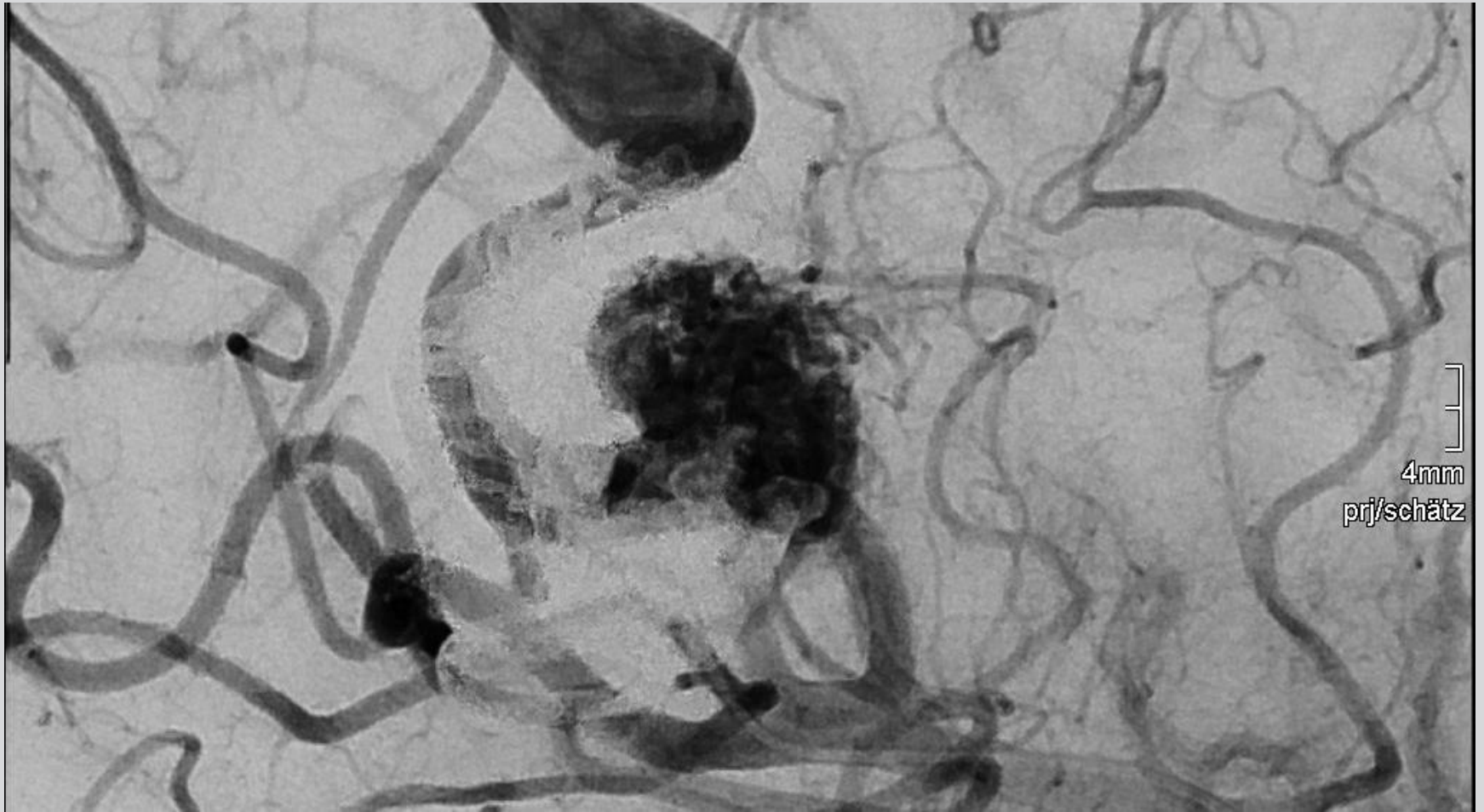



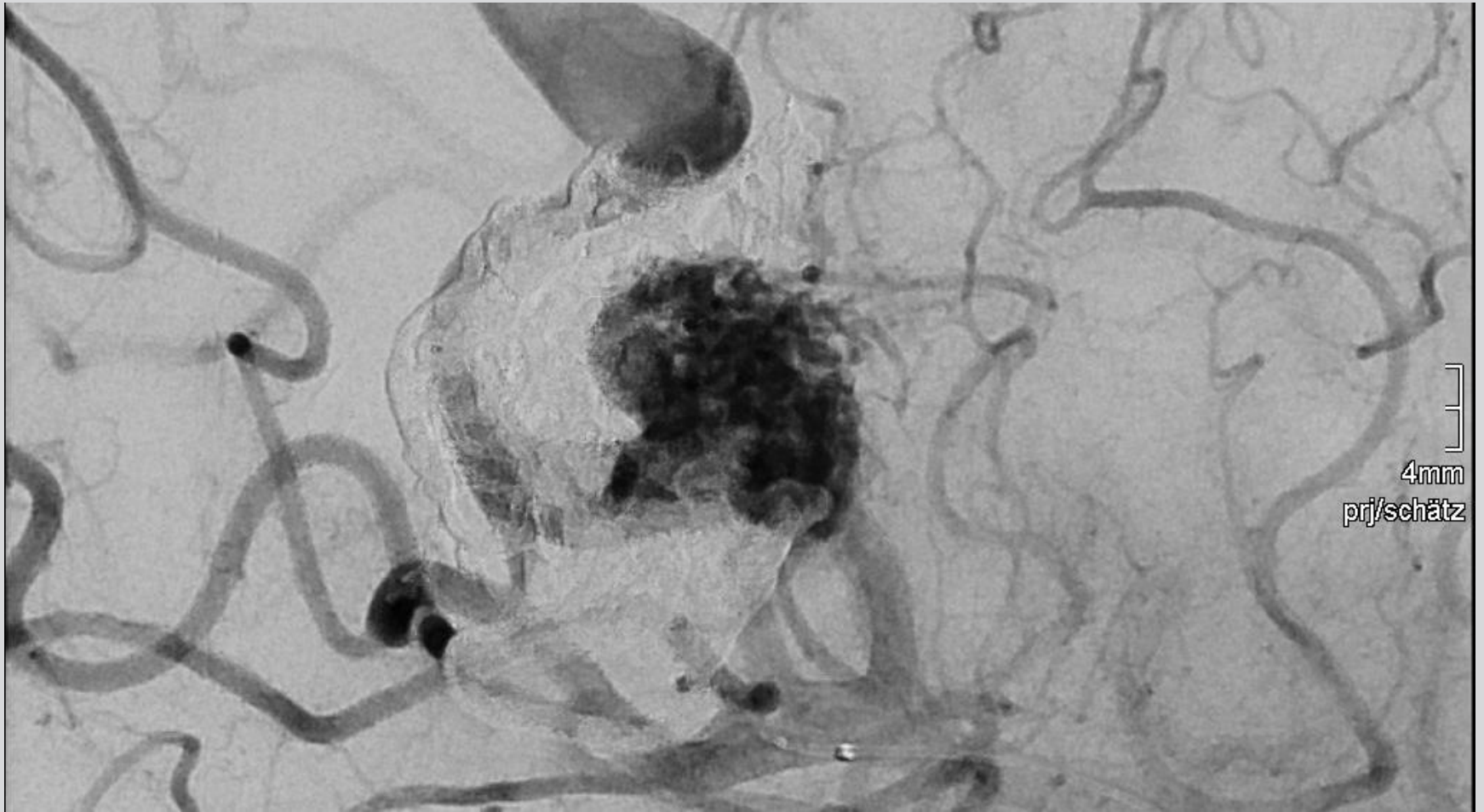

4mm
prj/schätz



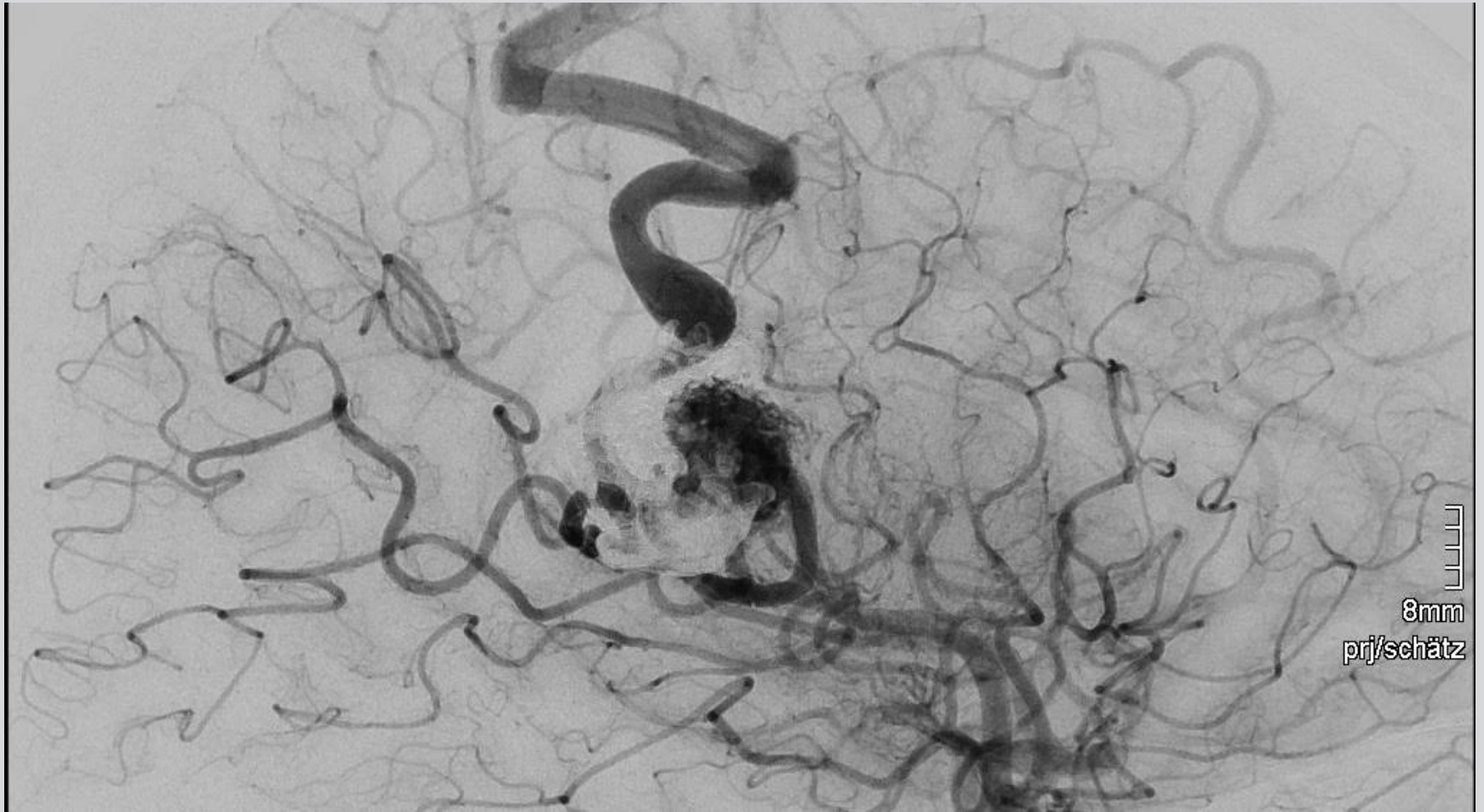



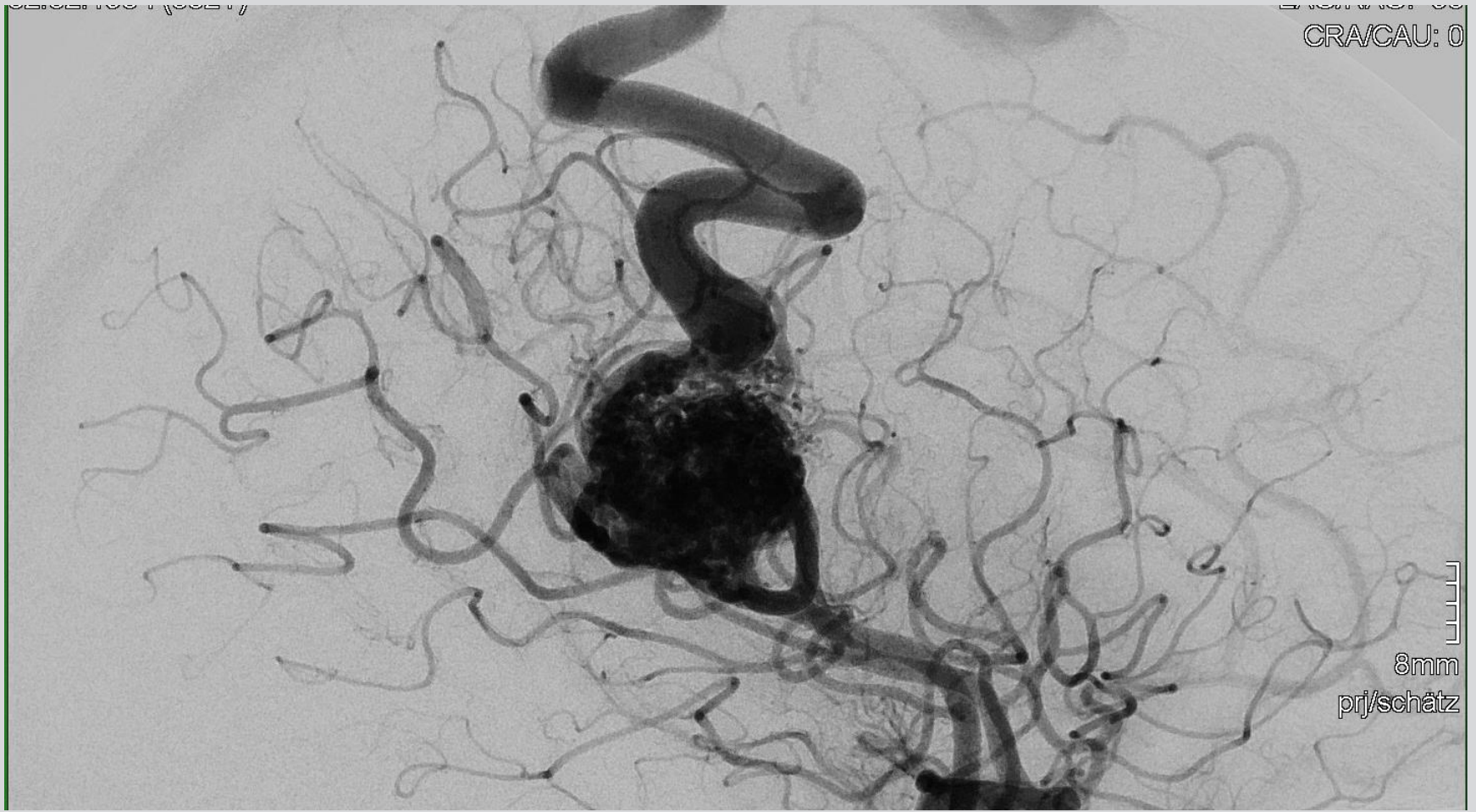

CRA/CAU: 0

8mm
prj/schätz



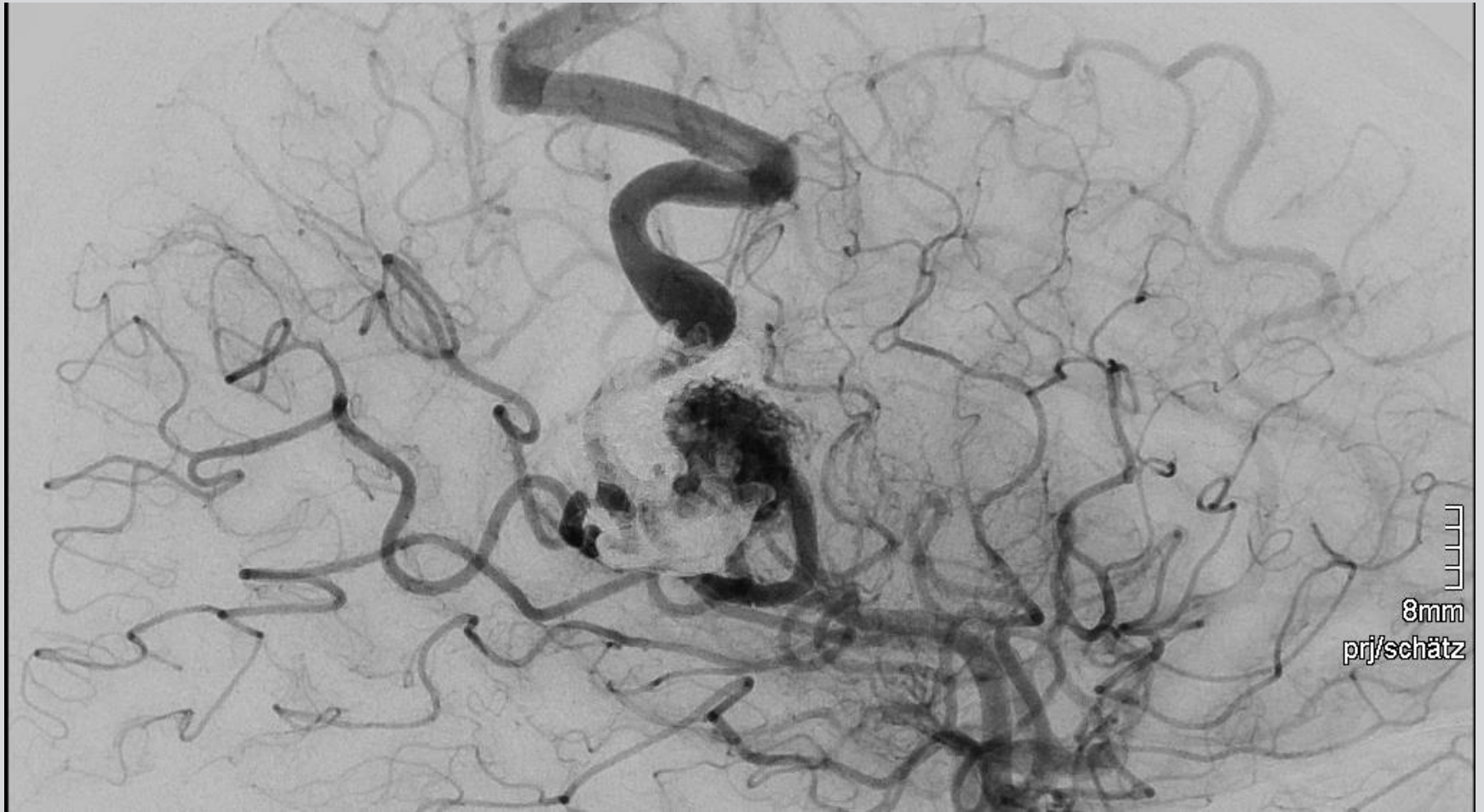



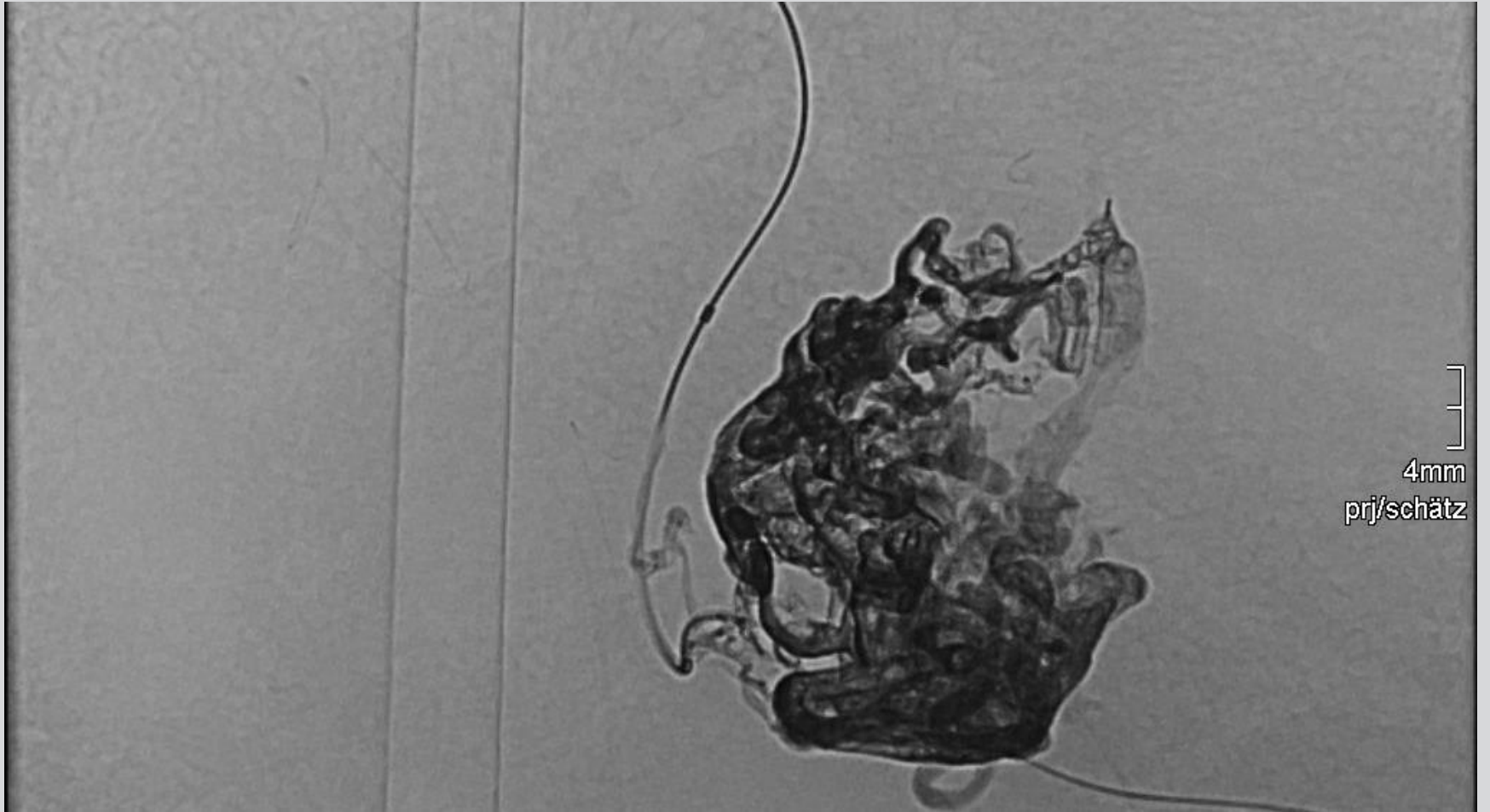

4mm
prj/schätz





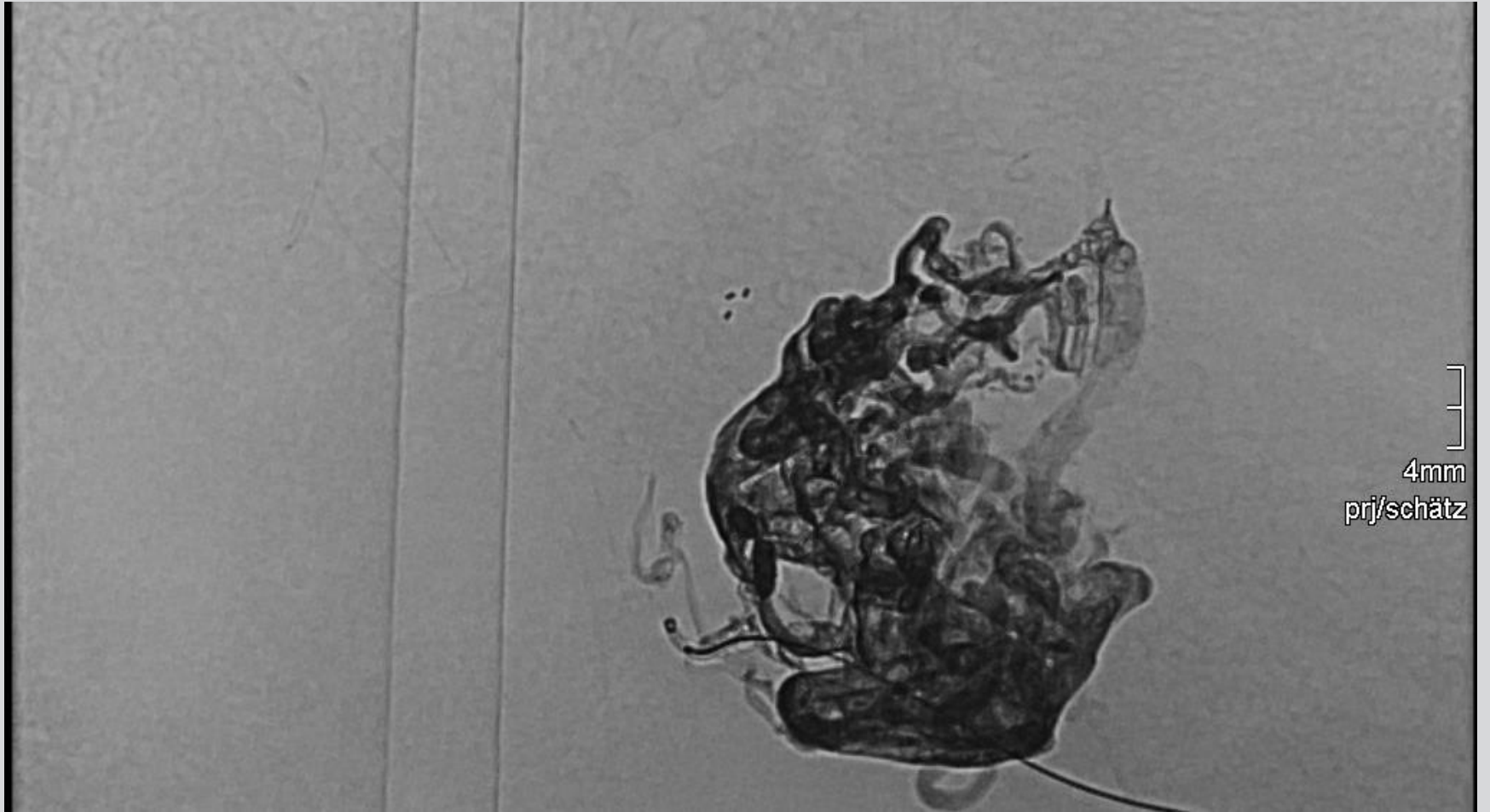



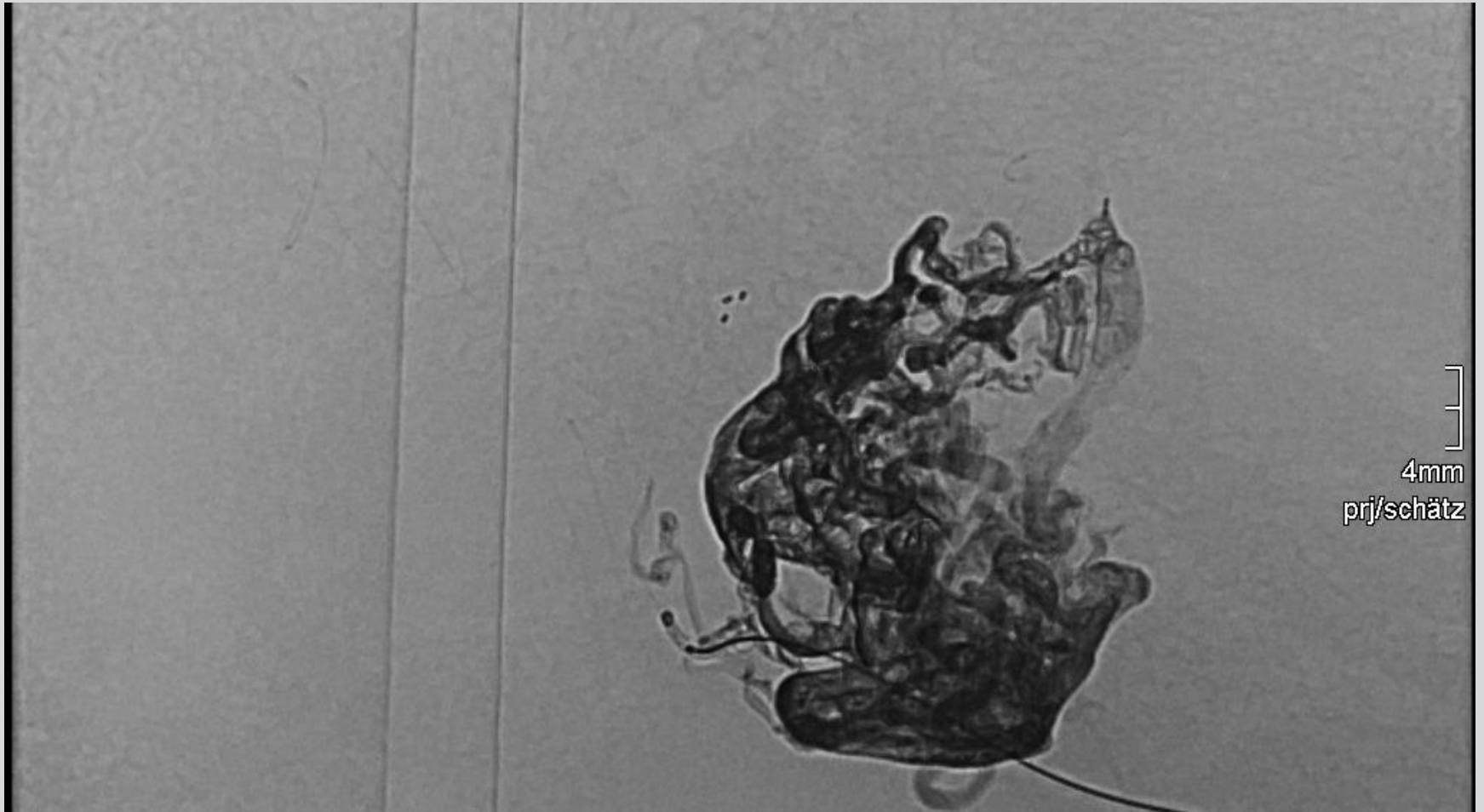



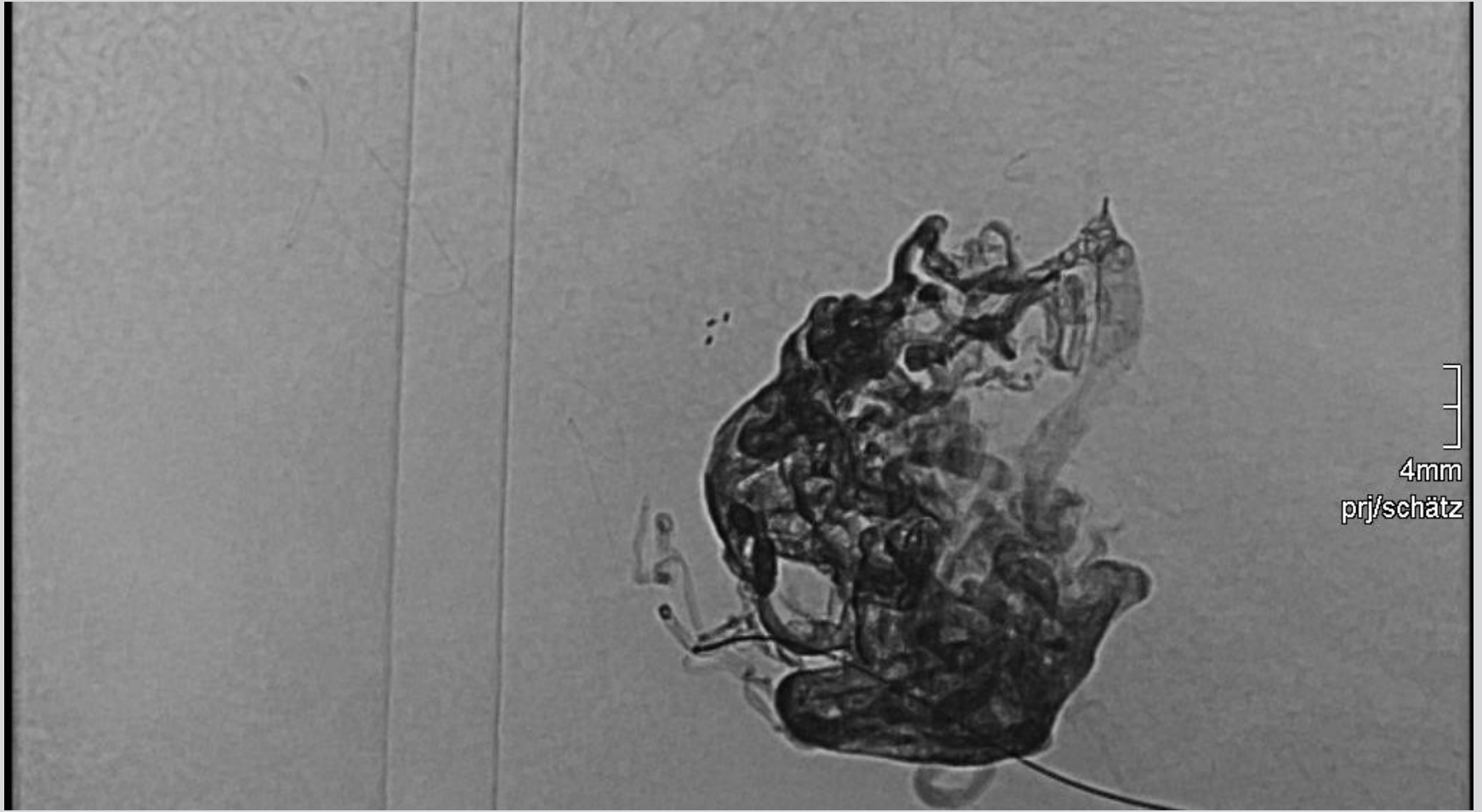

4mm
prj/schätz





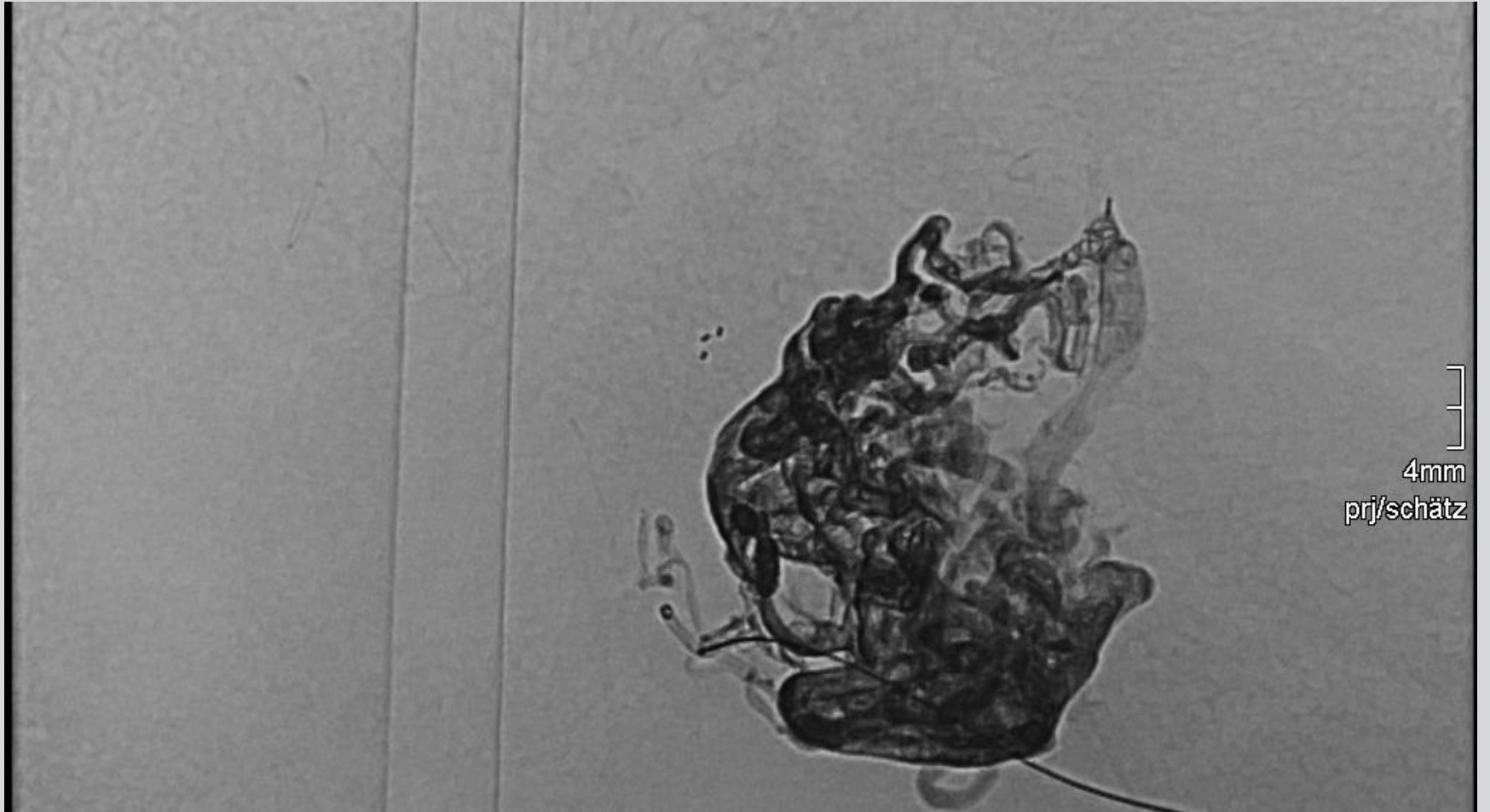

4mm
prj/schätz









4mm
prj/schätz





4mm
prj/schätz







4mm
prj/schätz









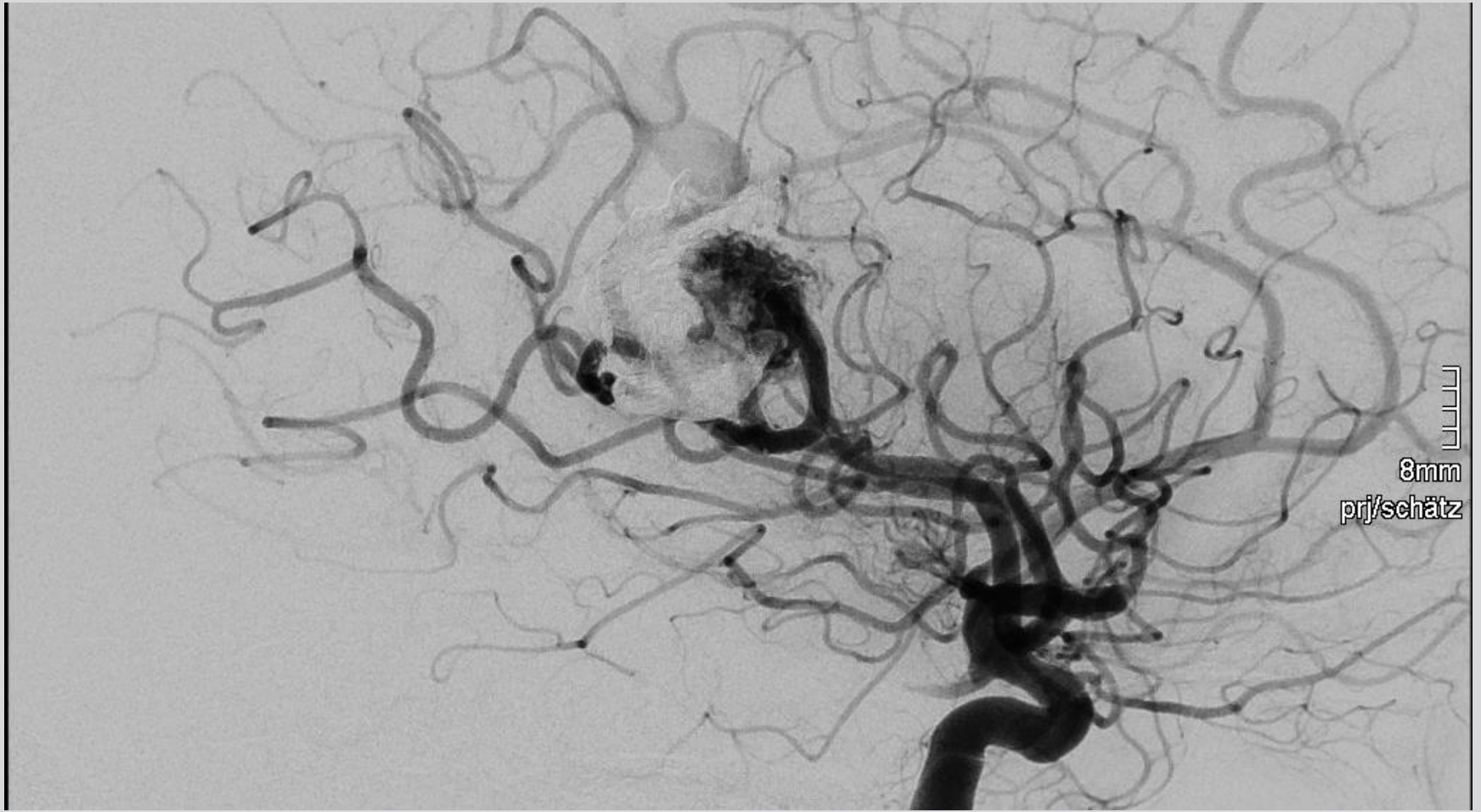

8mm
prj/schätz



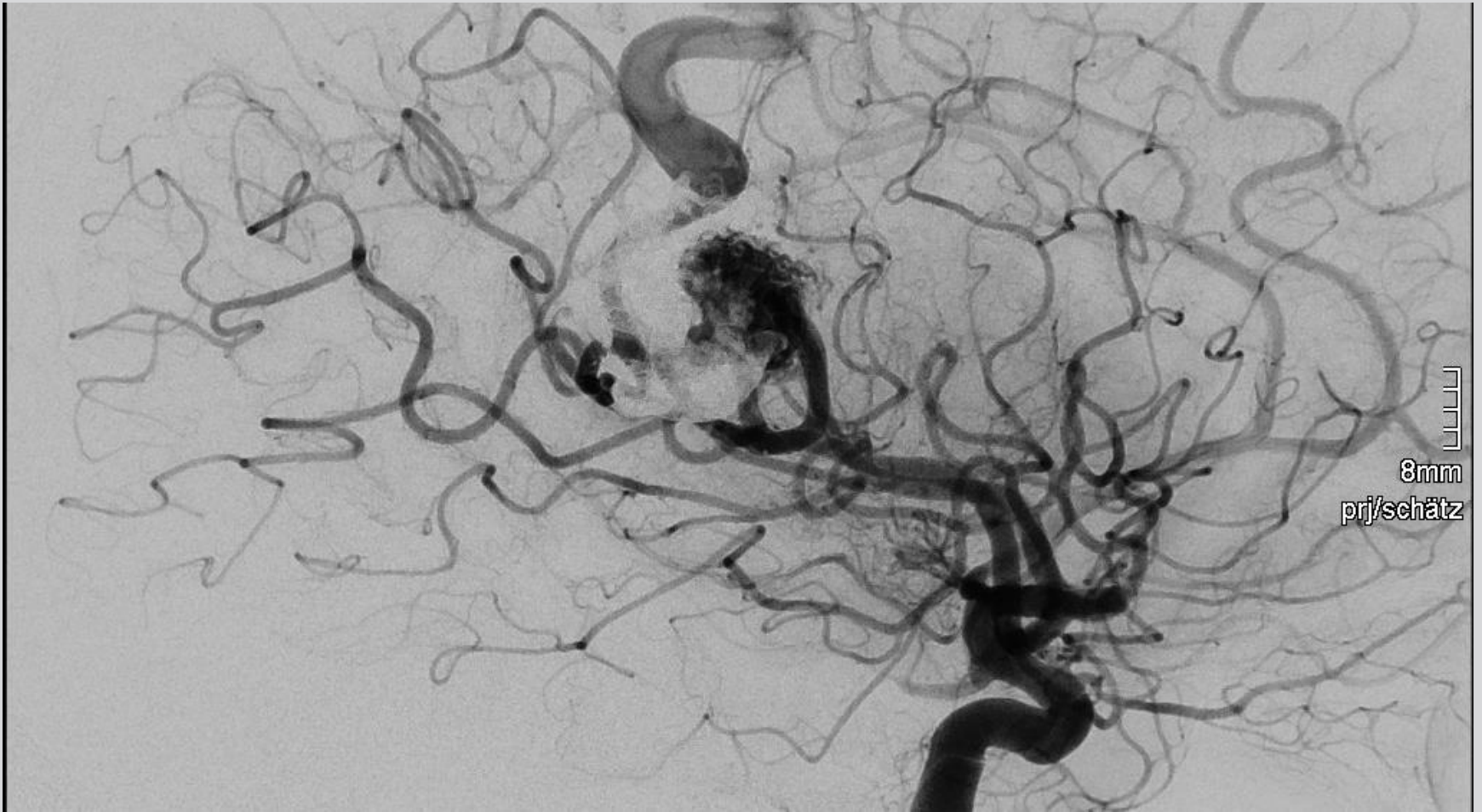



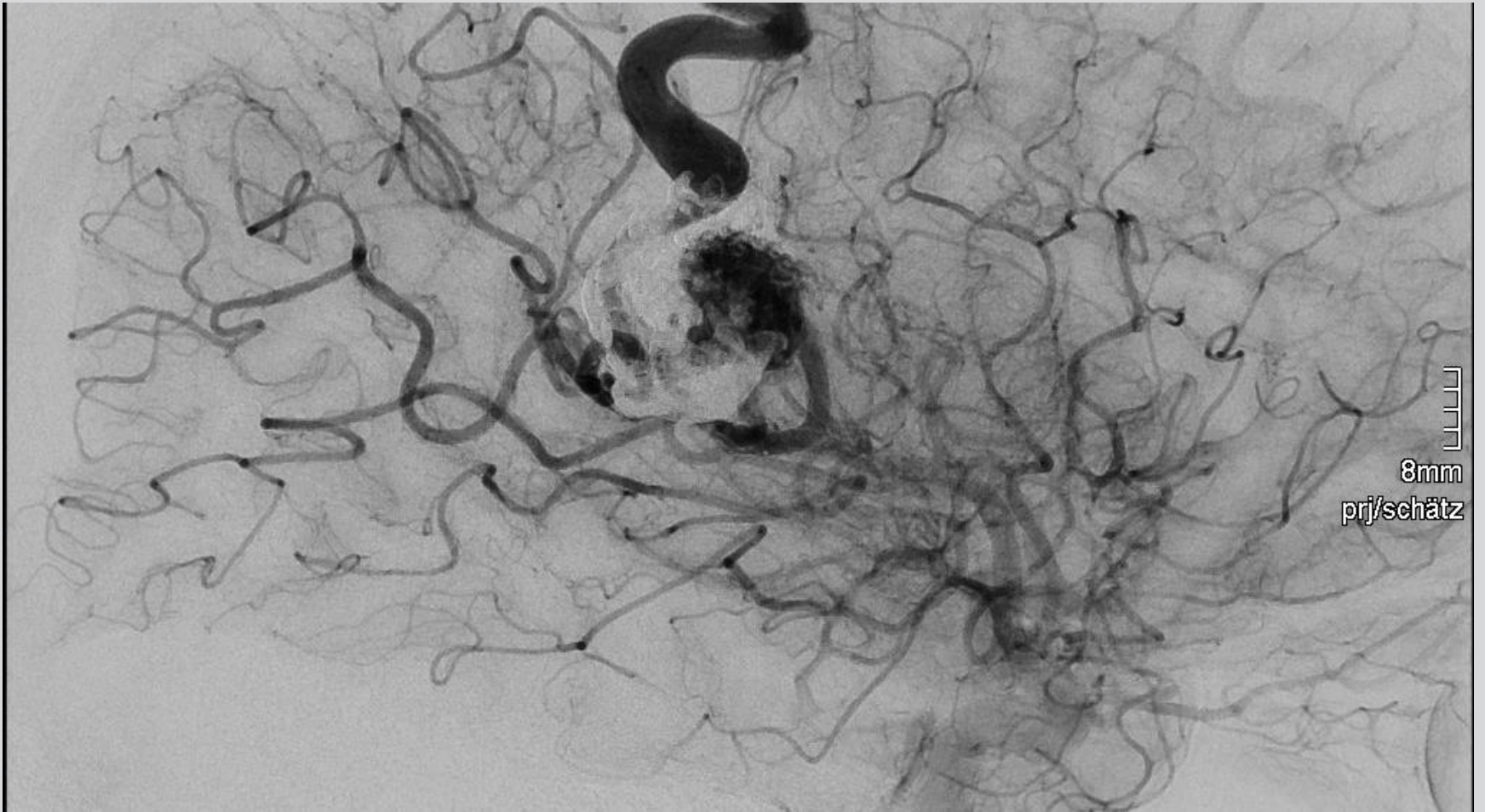

8mm
prj/schätz





After further treatment





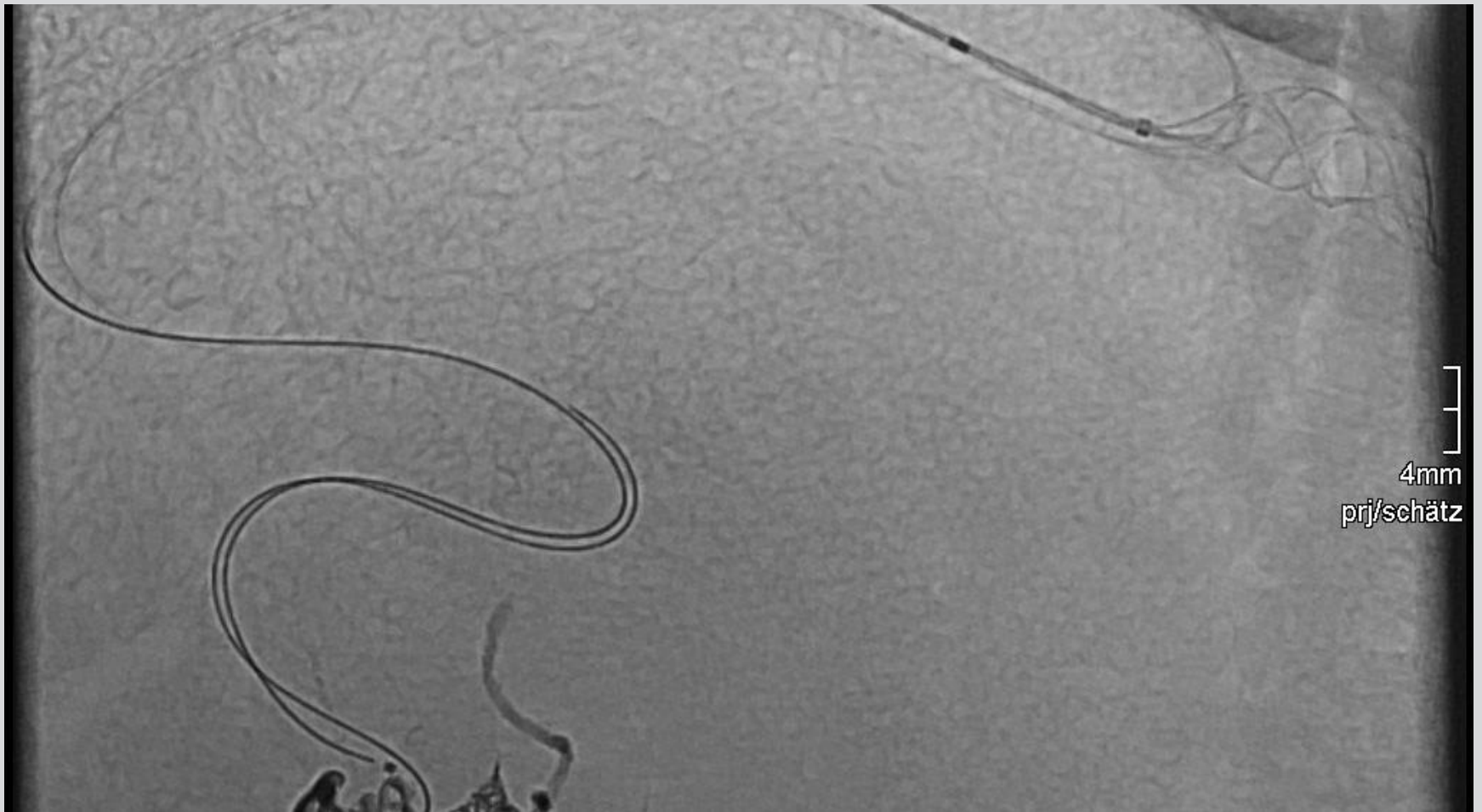



After further treatment

