Onyx Embolization

40-year f with migraines since childhood. Progression in intensity and frequency of migraines, decline in concentration and higher cognitive function as an executive.

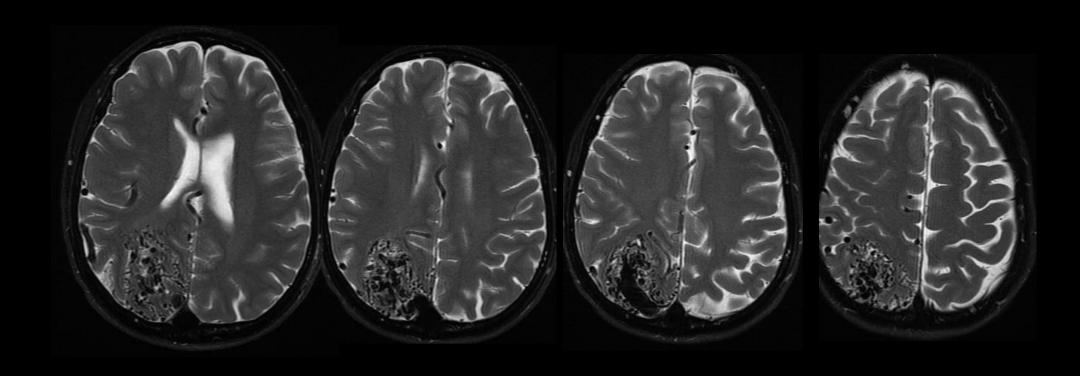

Onyx Embolization

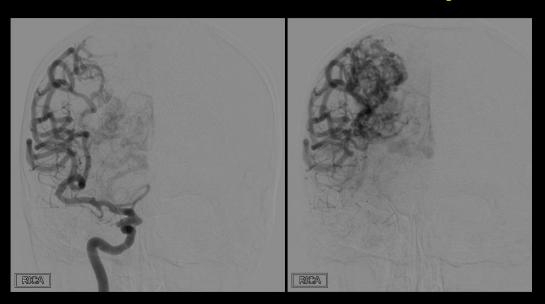

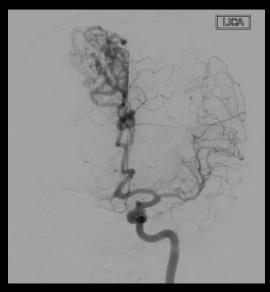

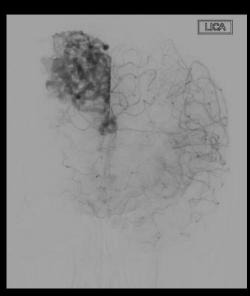

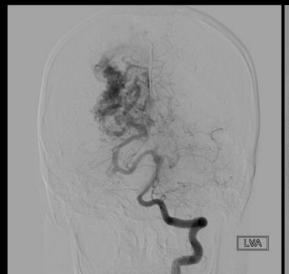

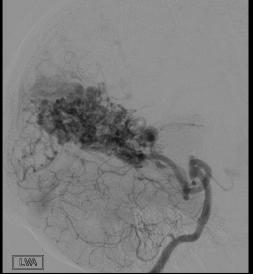

Onyx Embolization

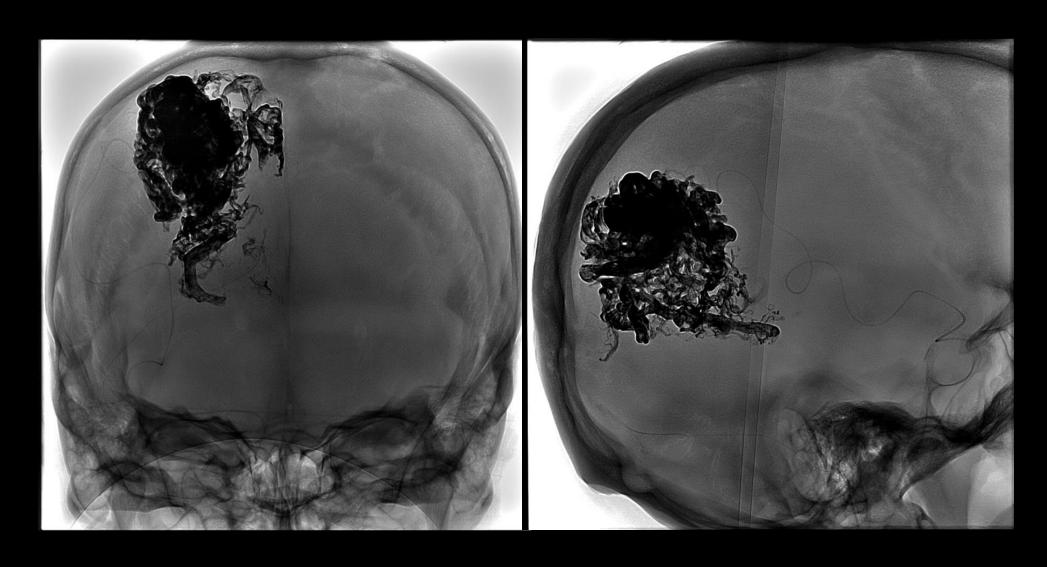

Onyx Embolization - Challenges

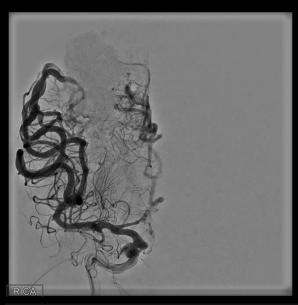

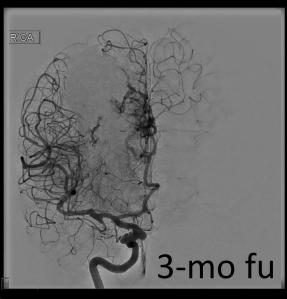

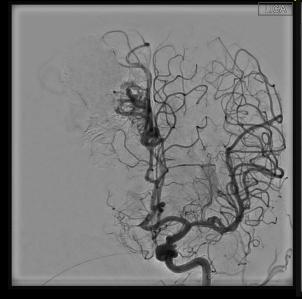

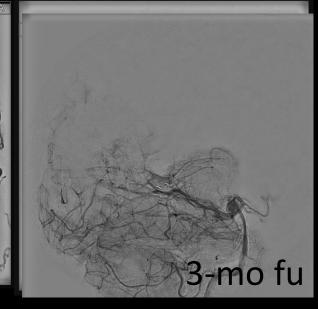

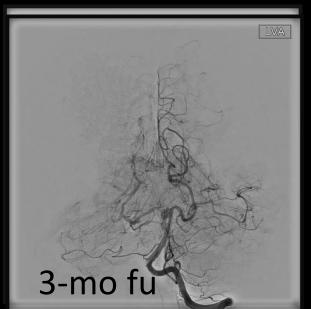

Impaired visibility through ONYX cast
Delayed nidal thrombosis (uncontrolled)
Deflection created by Tantalum for radiation
therapy

Onyx Embolization – MR Follow-up

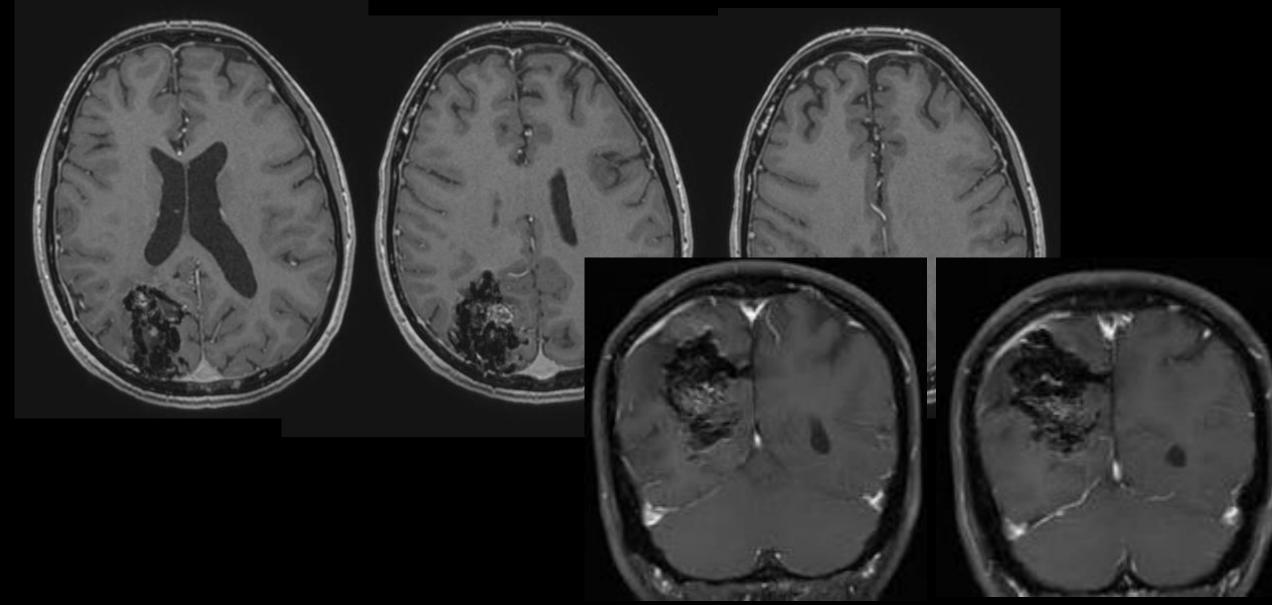

Onyx Embolization – MR Follow-up TRICKS wc

