30-something Y.O. Male

Pre

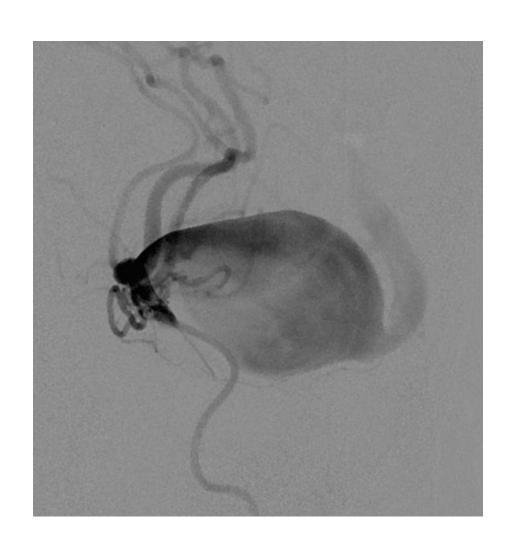

Pre

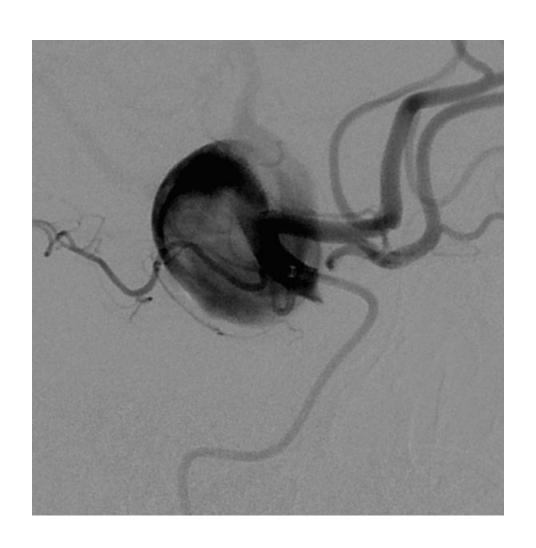

First 2 devices

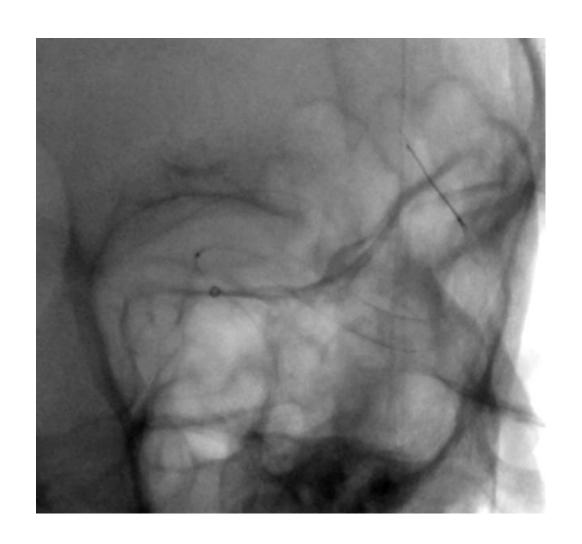

All 4 devices

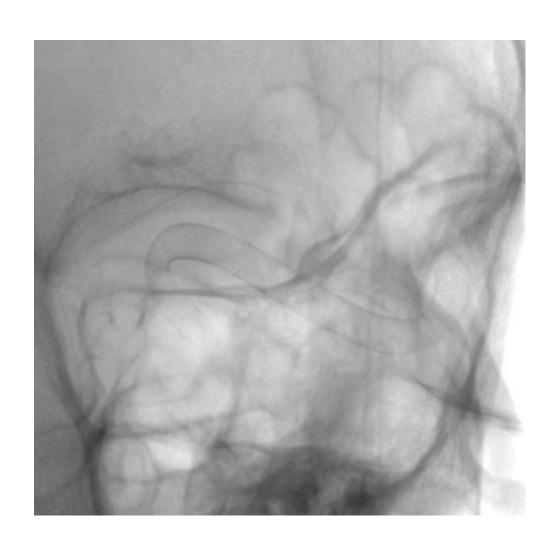

Post

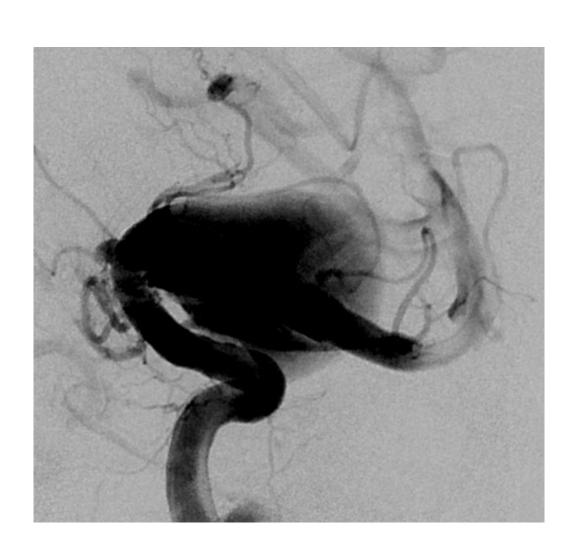

Post

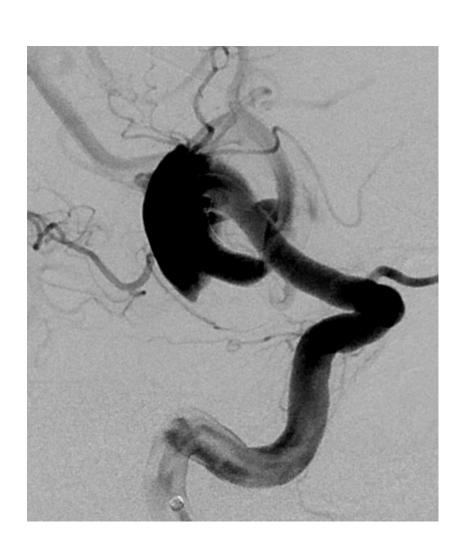

Vessel Analysis

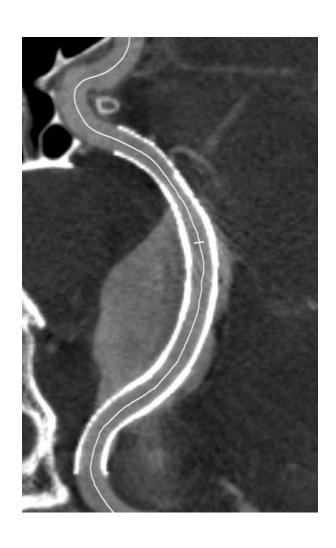

Distal vessel involvement

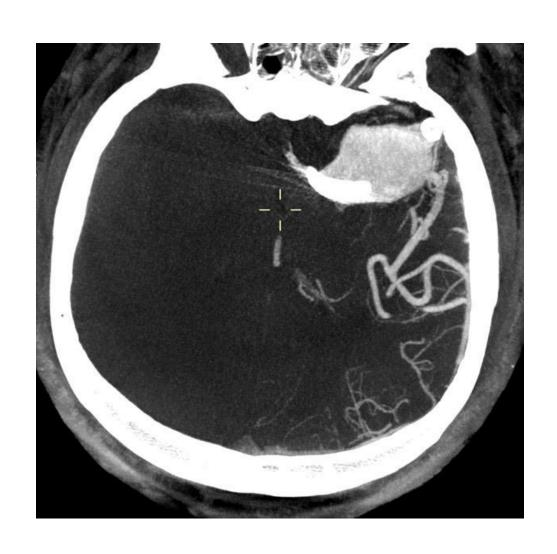

Distal vessel involvement

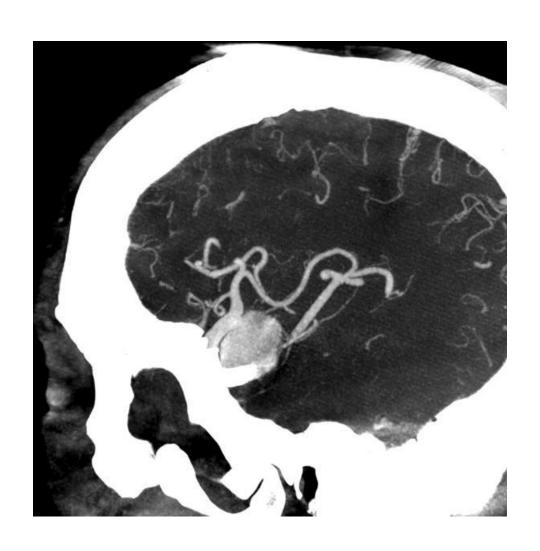

Admission 2 days post PED

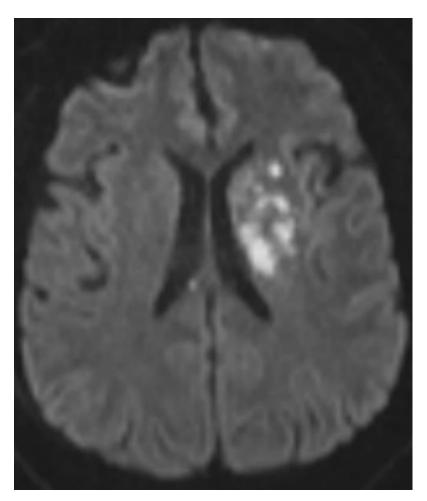

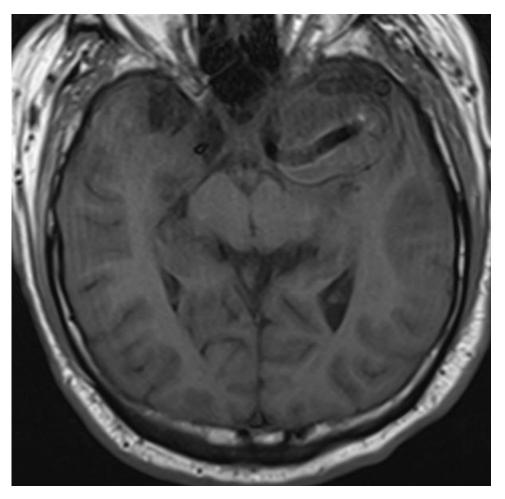

Presented w acute onset right brachiofacial weakness and dysarthria (NIHSS 3) after being non-compliant with anti-platelets (PRU of 279). Restarted Plavix with additional education. Symptoms completely resolved. Note uniform T1 isodensity in aneurysm 2 days after PED.

3-Month Follow-Up

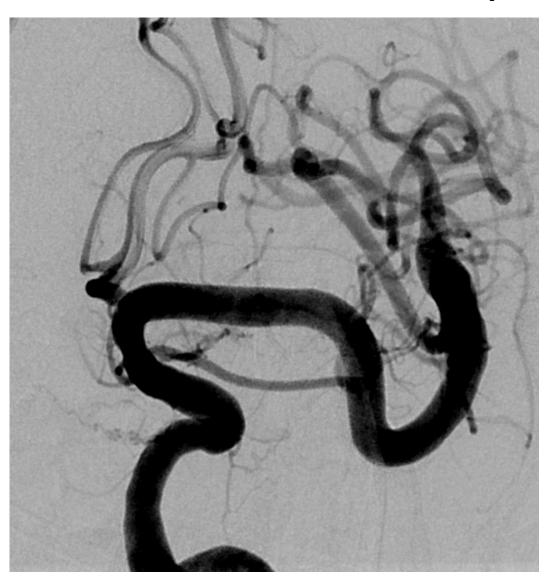

3-Month Follow-Up

