









០ជាខ្លែង Biកម្មាន 1951/01/01, Female Patient ID:

35917689390 11 kg01101131020489 SPIDVILL:

Exam Date: 2011/01/13

Rot: -180° Ang: 0°

Head Side

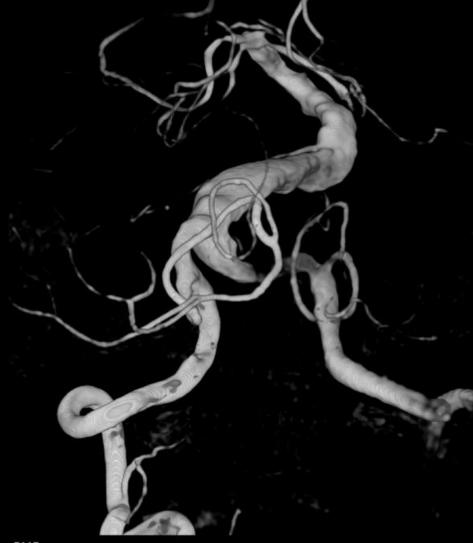

Patient ID: 35917689390 85140710:7741 8201101131020489 Exam Date: 2011/01/13

Rot: +90° Ang: 0°

Head Side

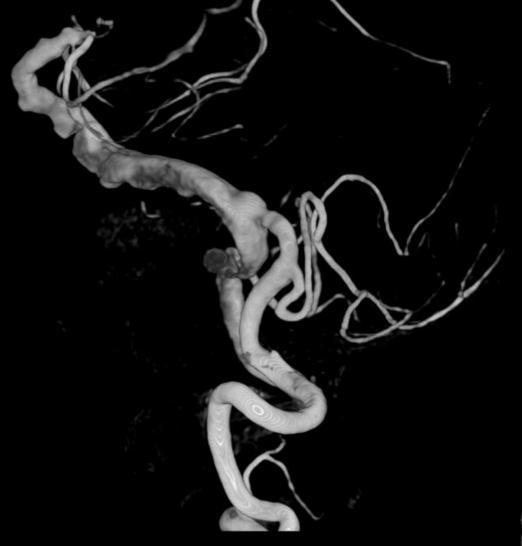

Run Number: 5005 Volume Type: 3DRA Run Date: 2011/ 2011/01/13 Run Time: 10:50:55 Cube Size: 82.66 mm

Run Number: 5005 Volume Type: 3DRA Run Date: 2011/01/13 Run Time: 10:50:55 Cube Size: 82.66 mm

[Itt: Cerminpasa TF) 9 ] Nororadyoloji BD.

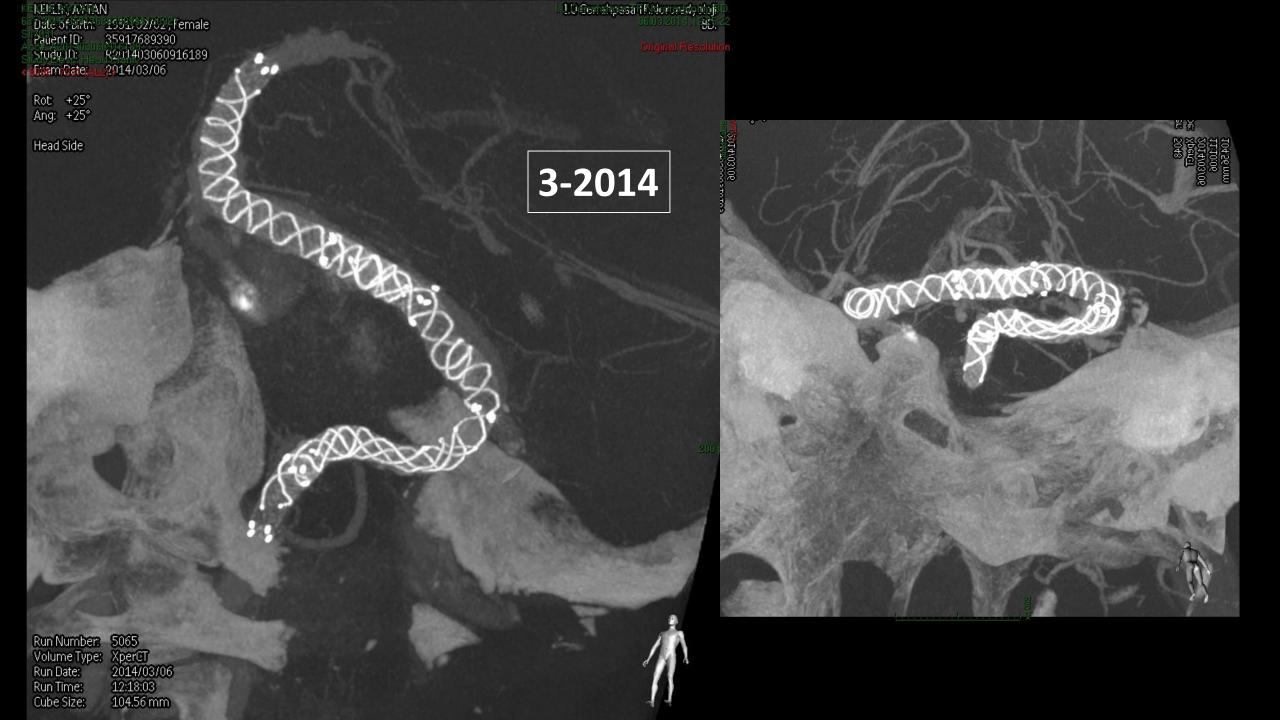

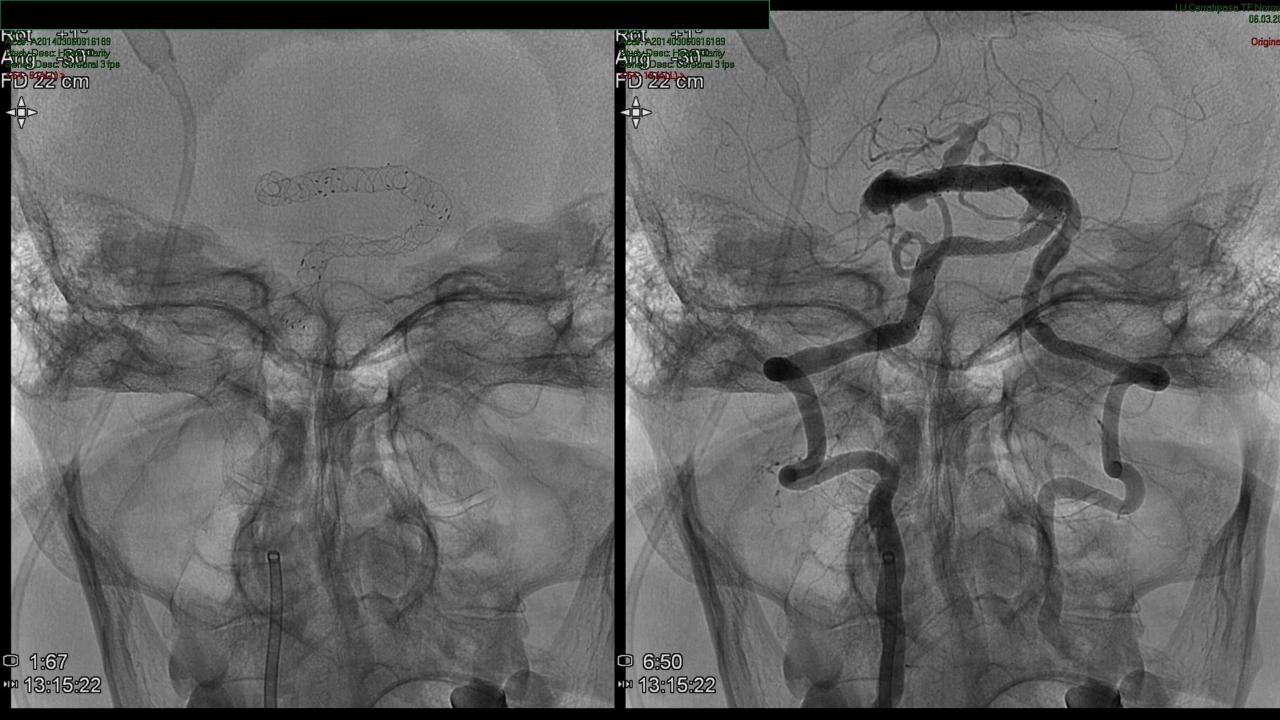

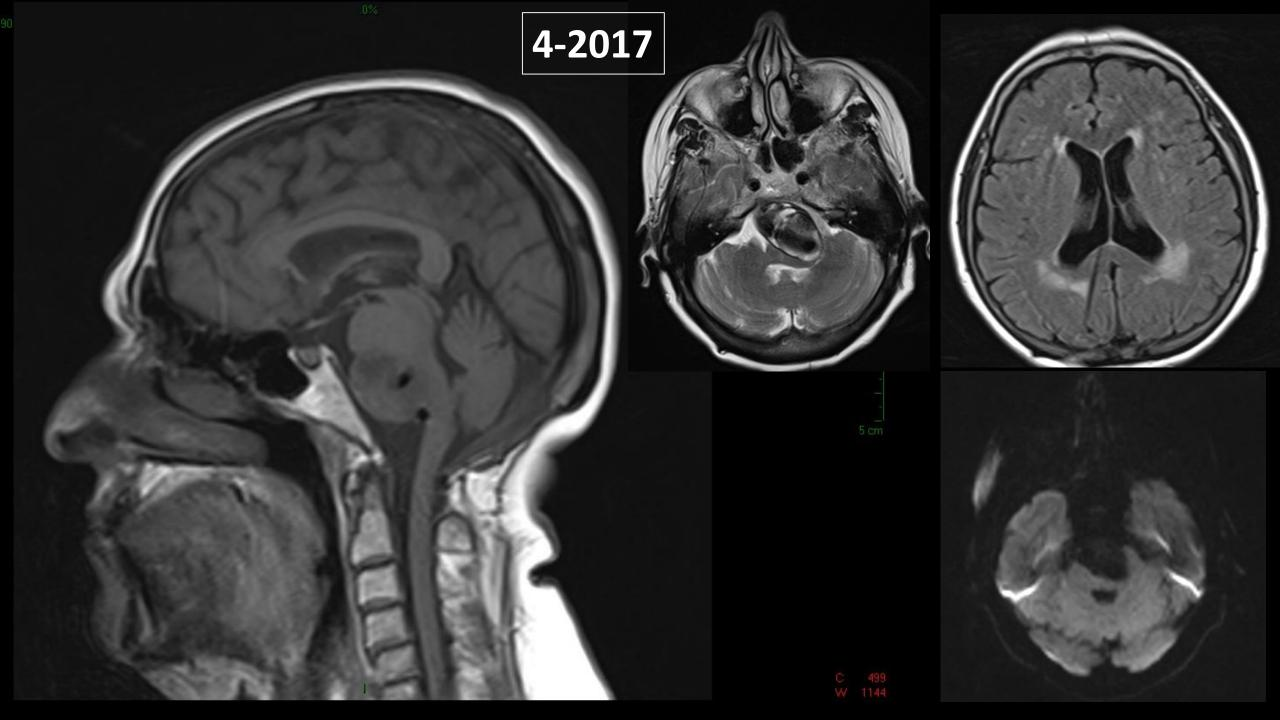

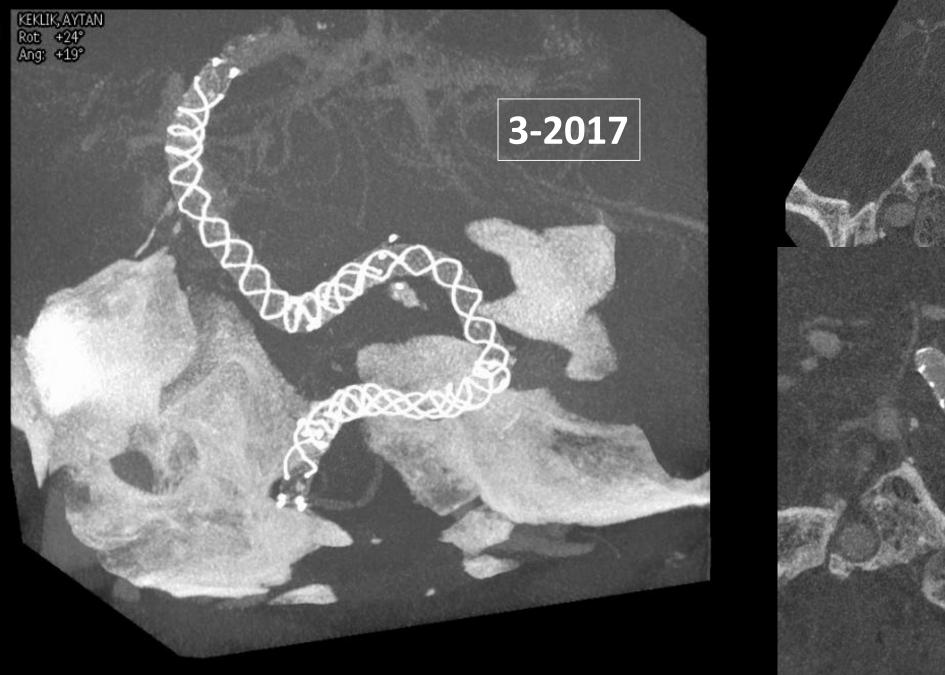

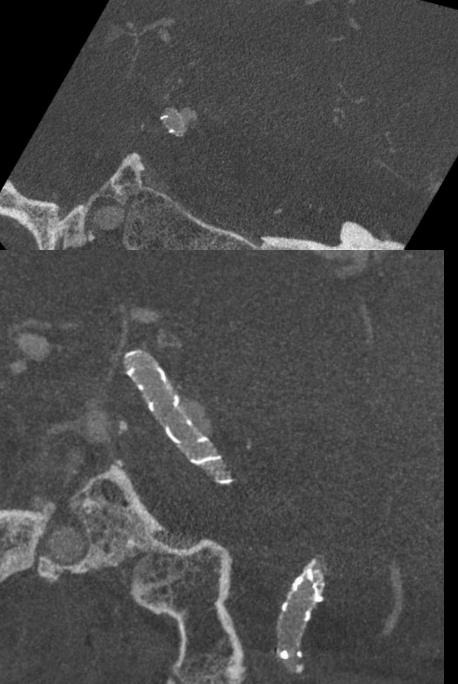

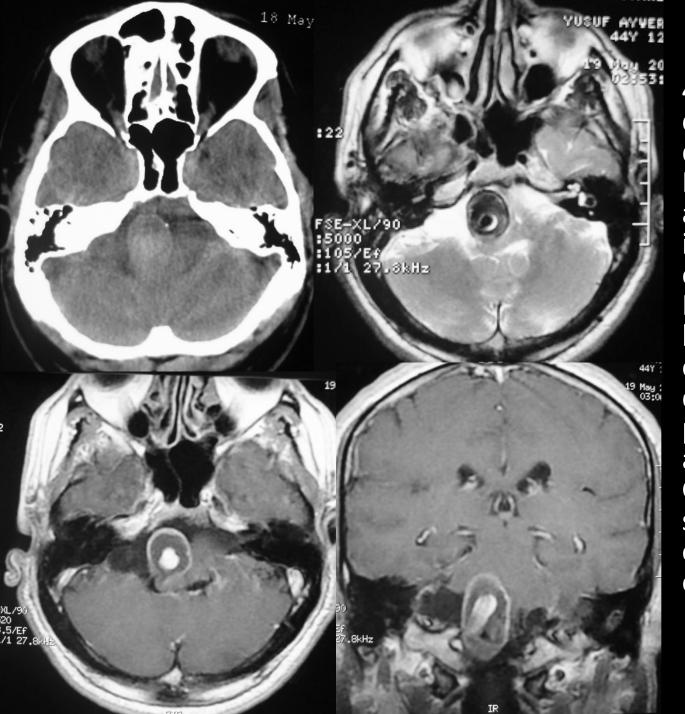

44-year-old man complaints difficulty in walking Bilateral clonus and increased DTR in both lower extremity, +ve Babinski reflex in left lower extremity, dismetria, frust paresis in right arm and absence of GAG reflex on both sides were found on neurological examination.

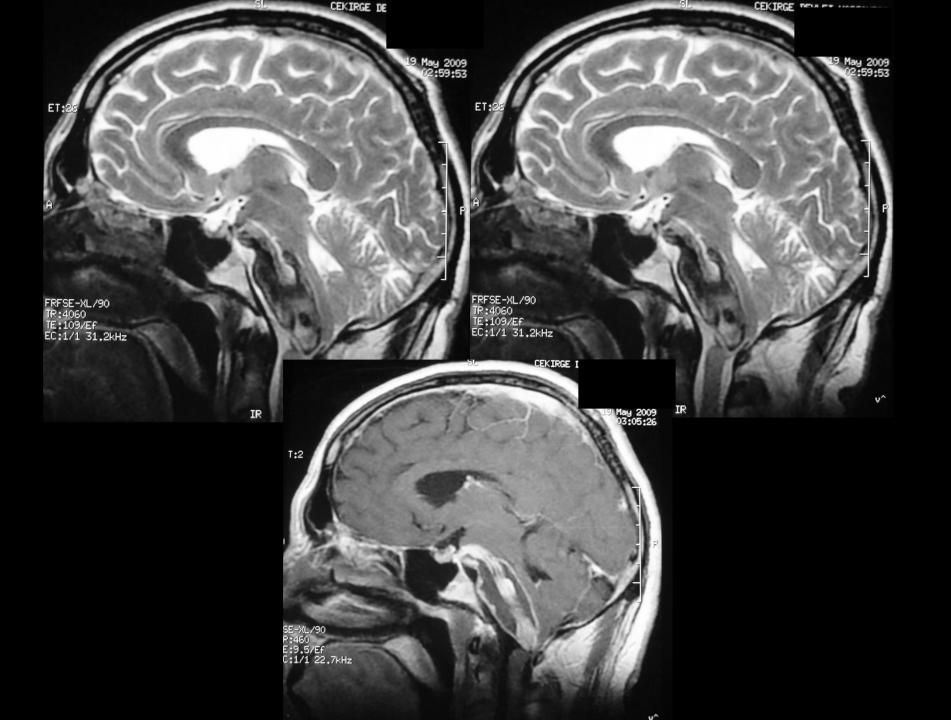

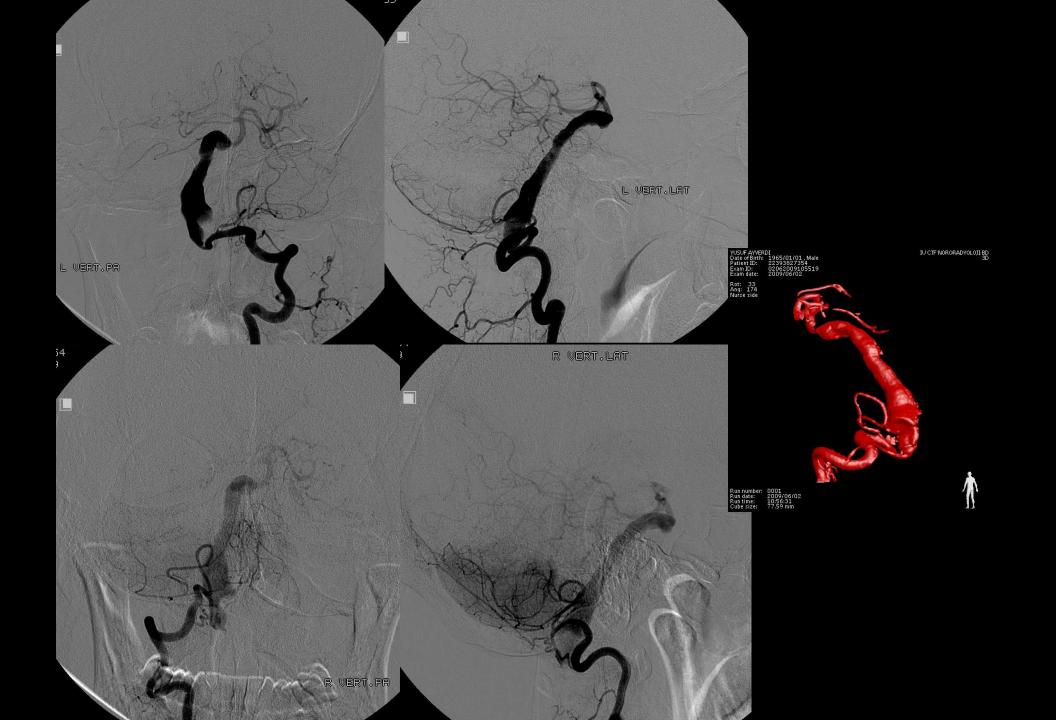

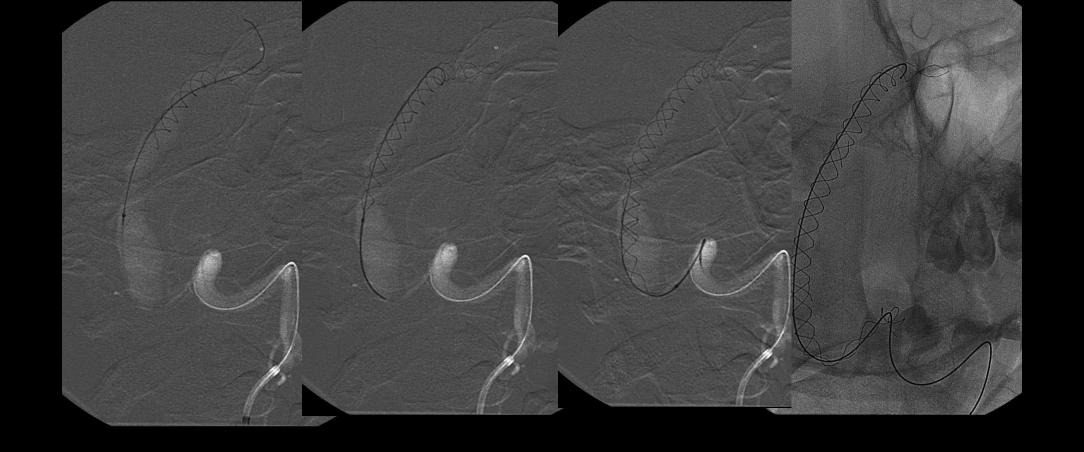

3 leo stent

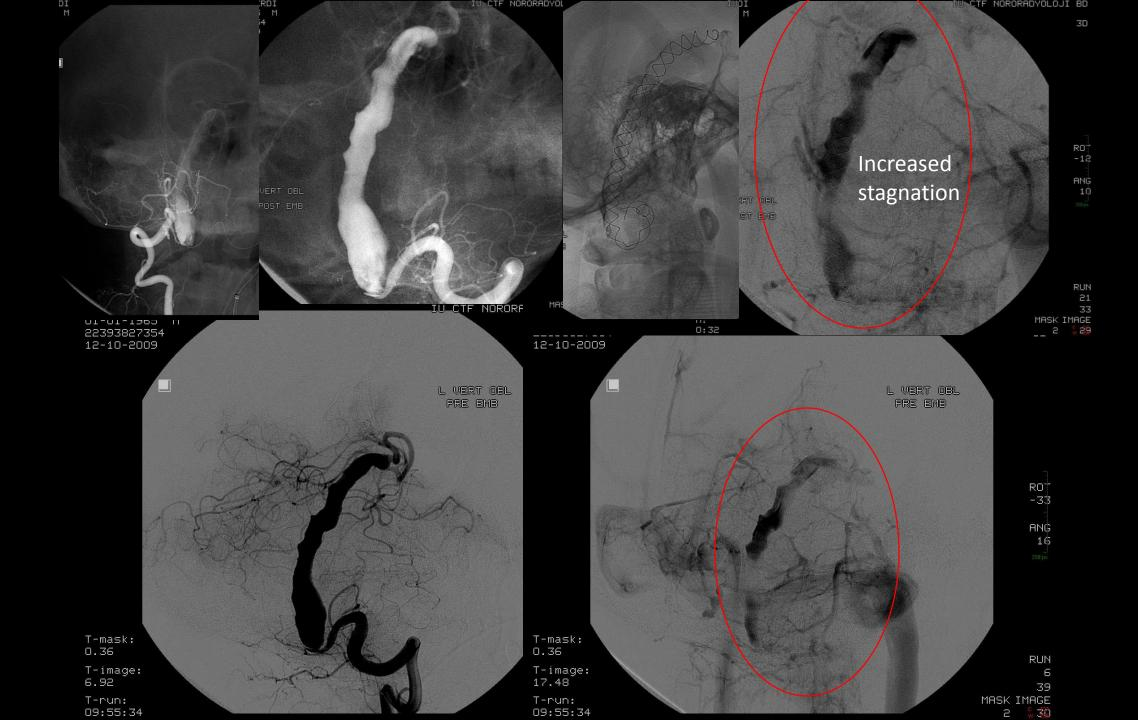

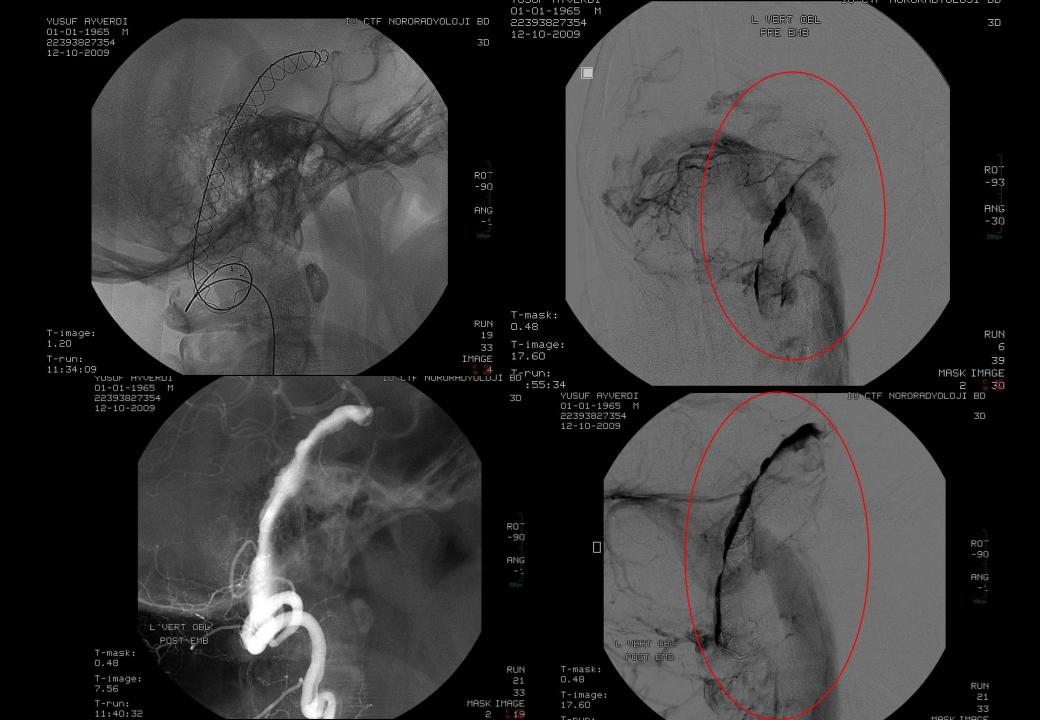

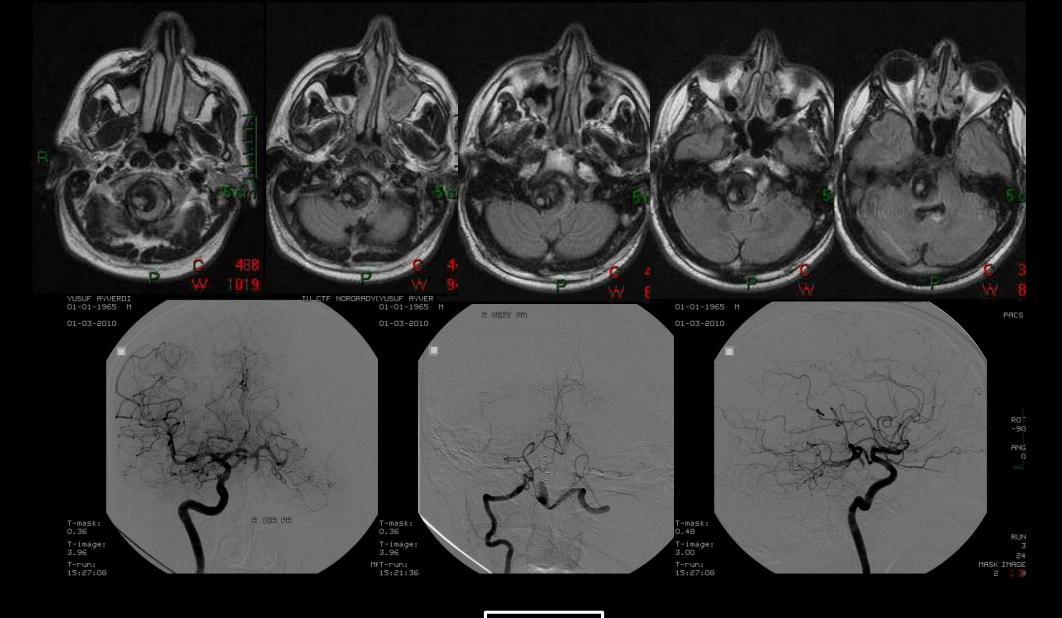

1 Y FU

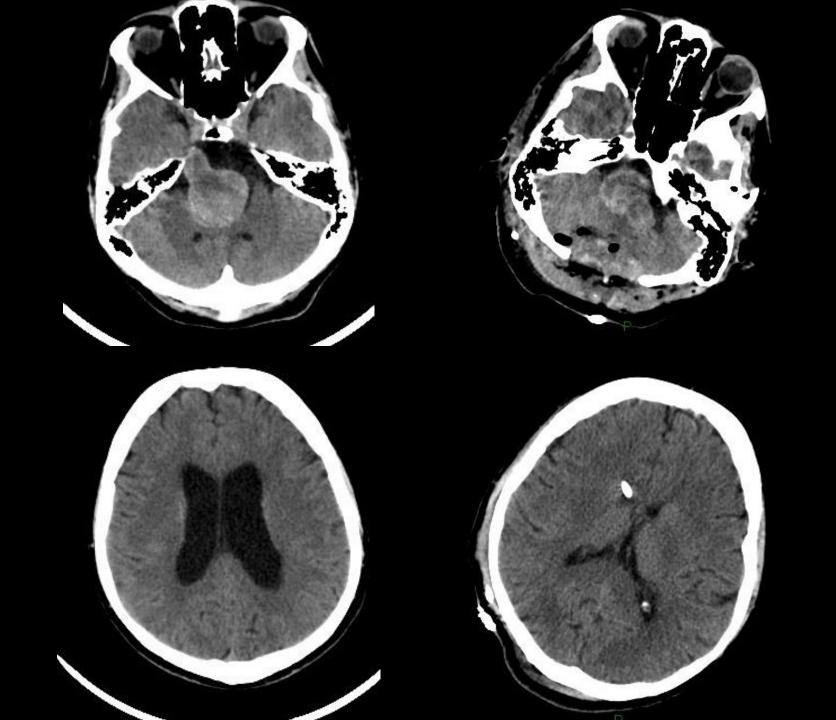

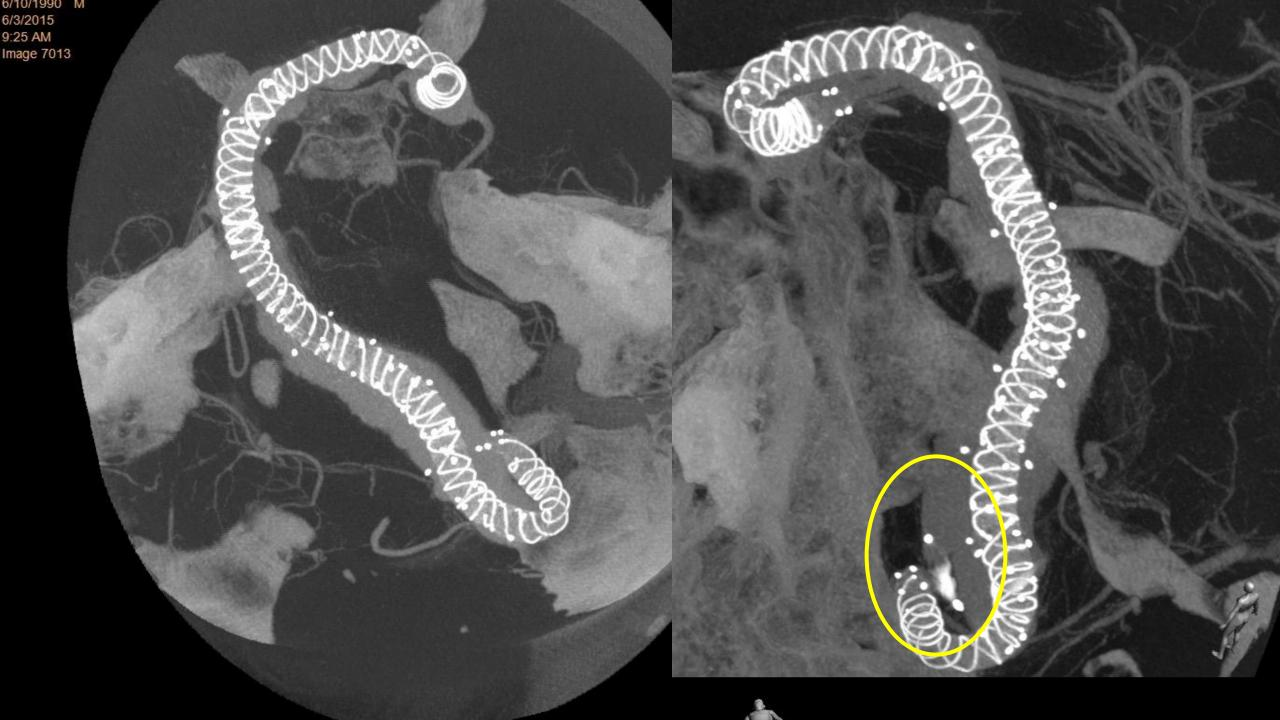

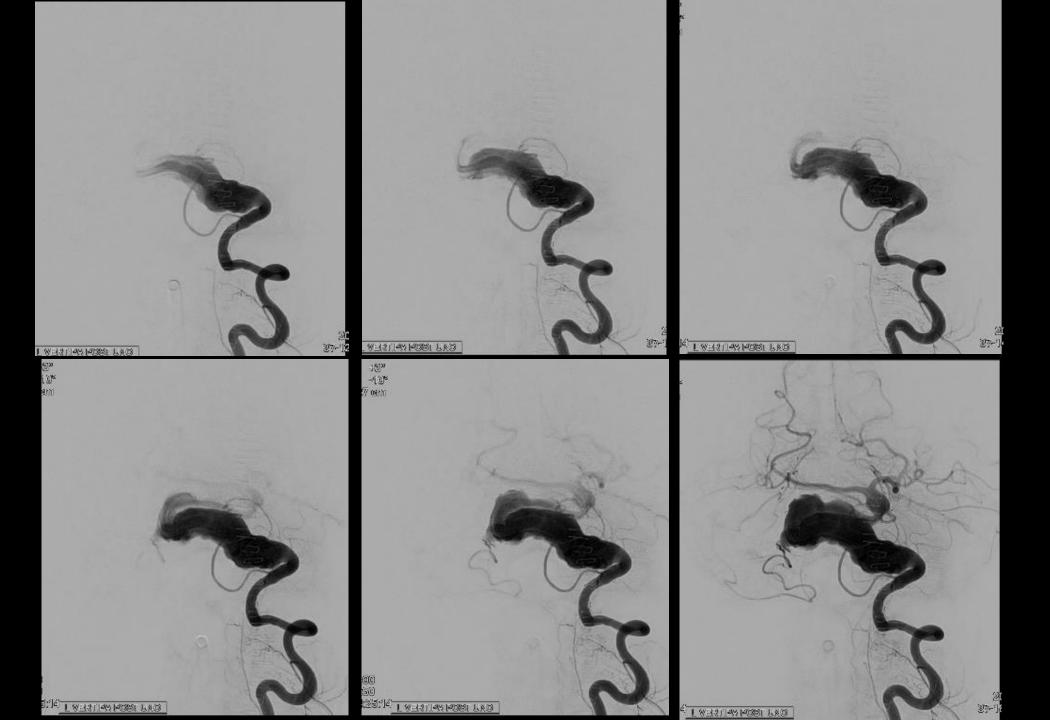

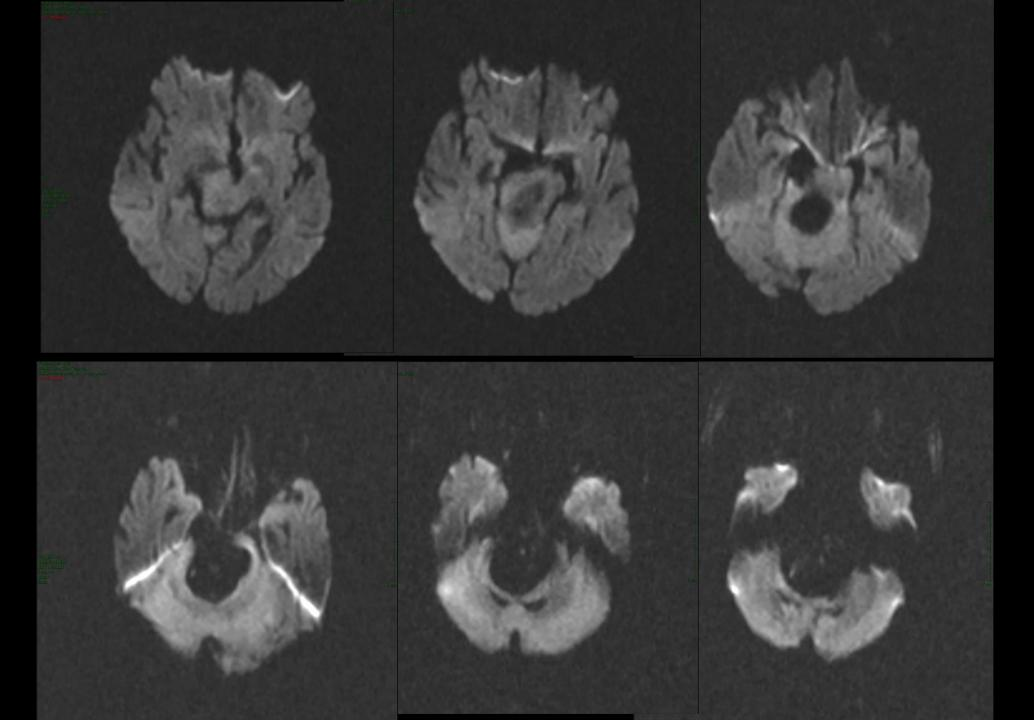

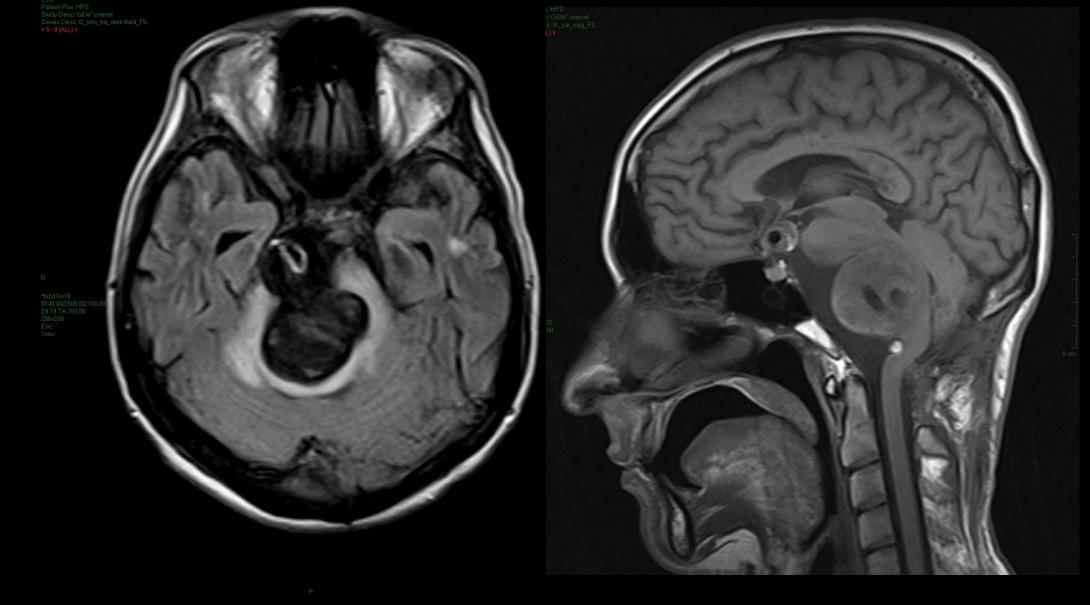

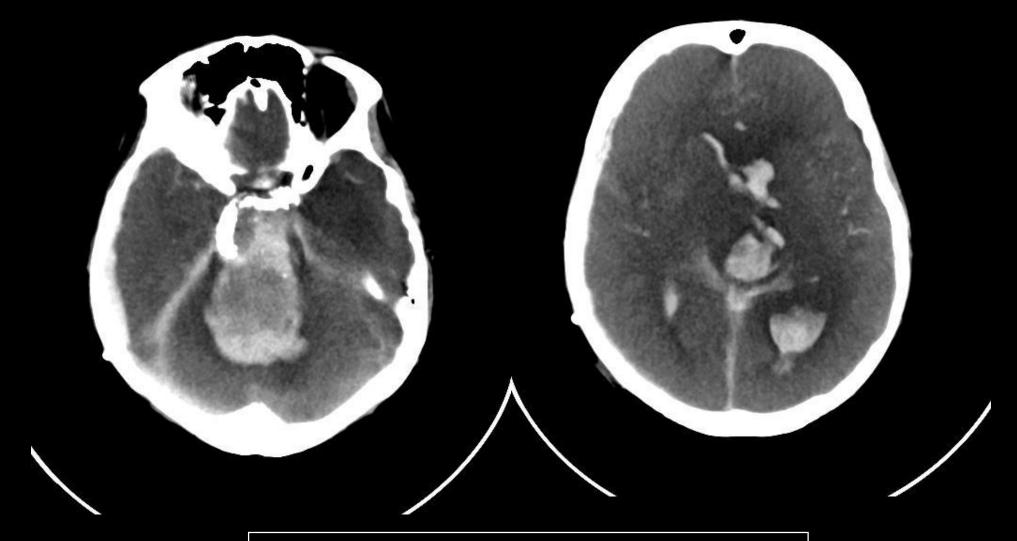

1 year later !!

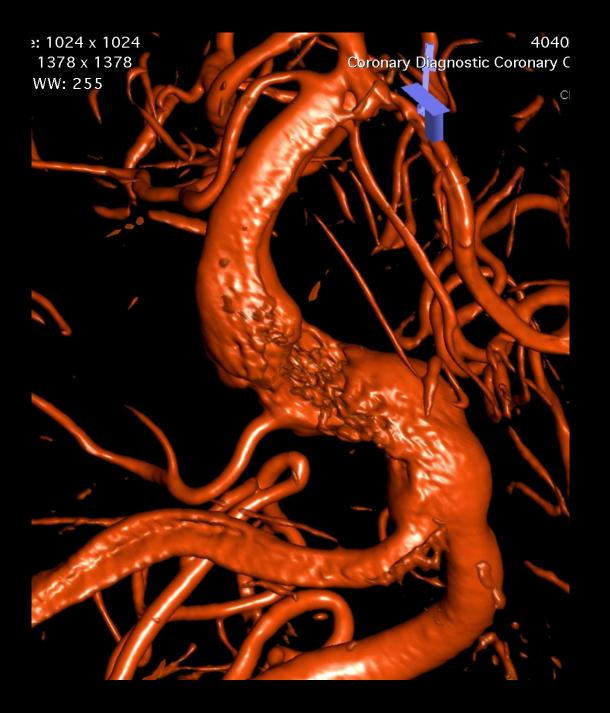

6-2014

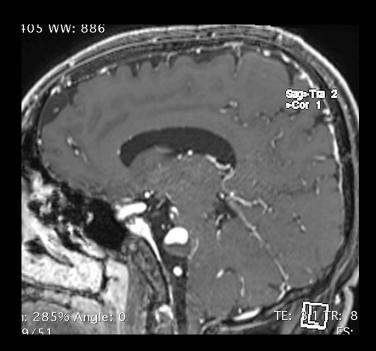

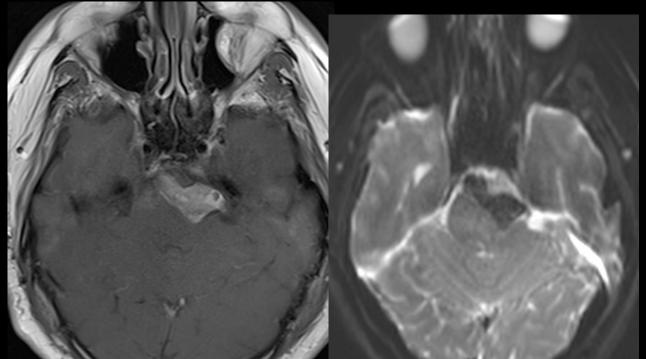

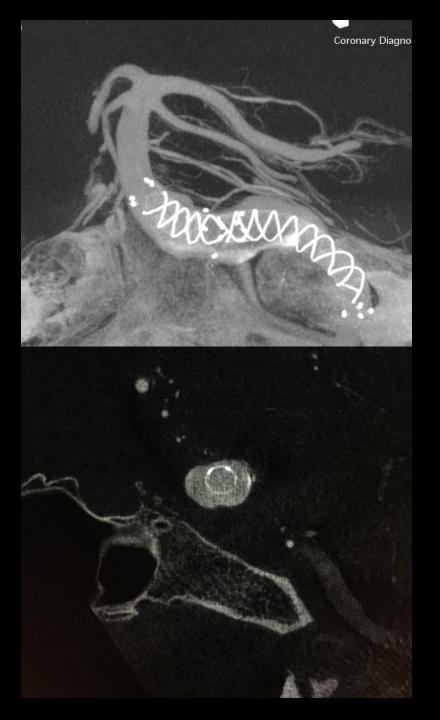

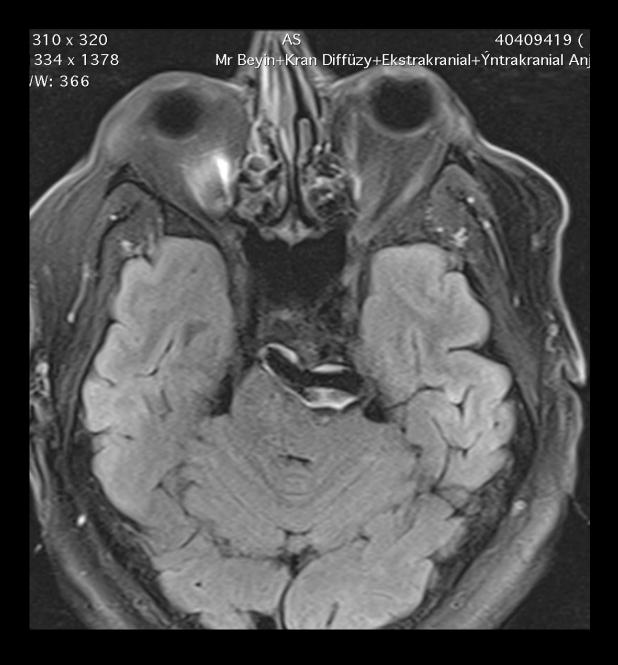

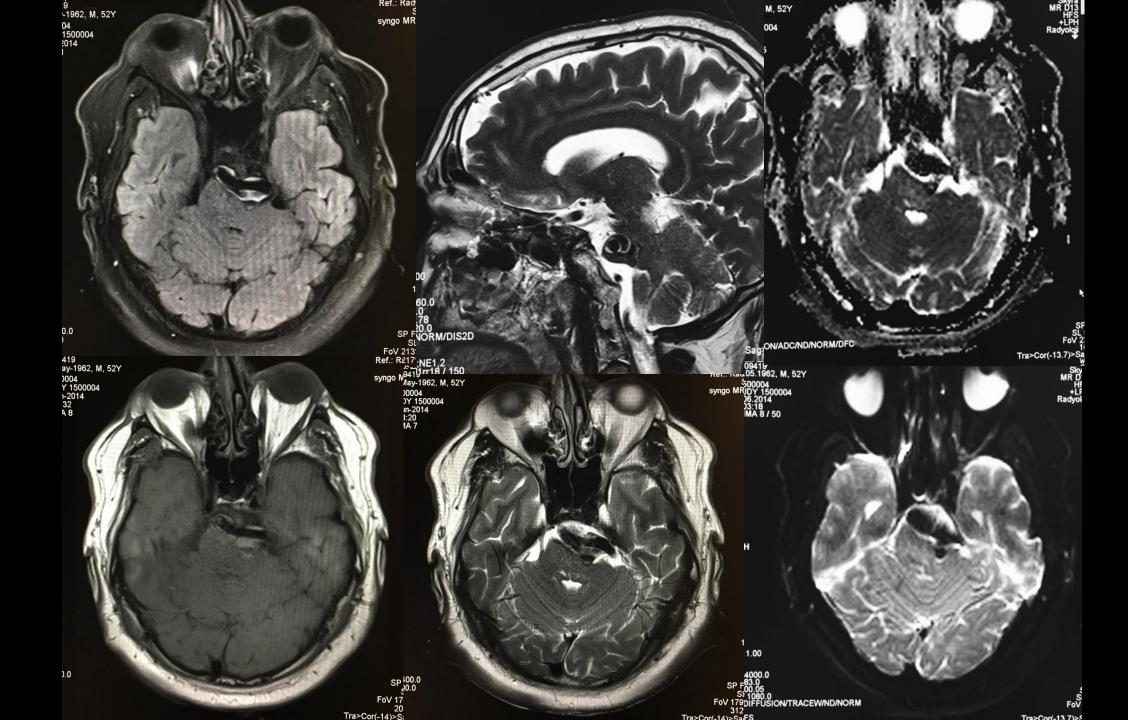

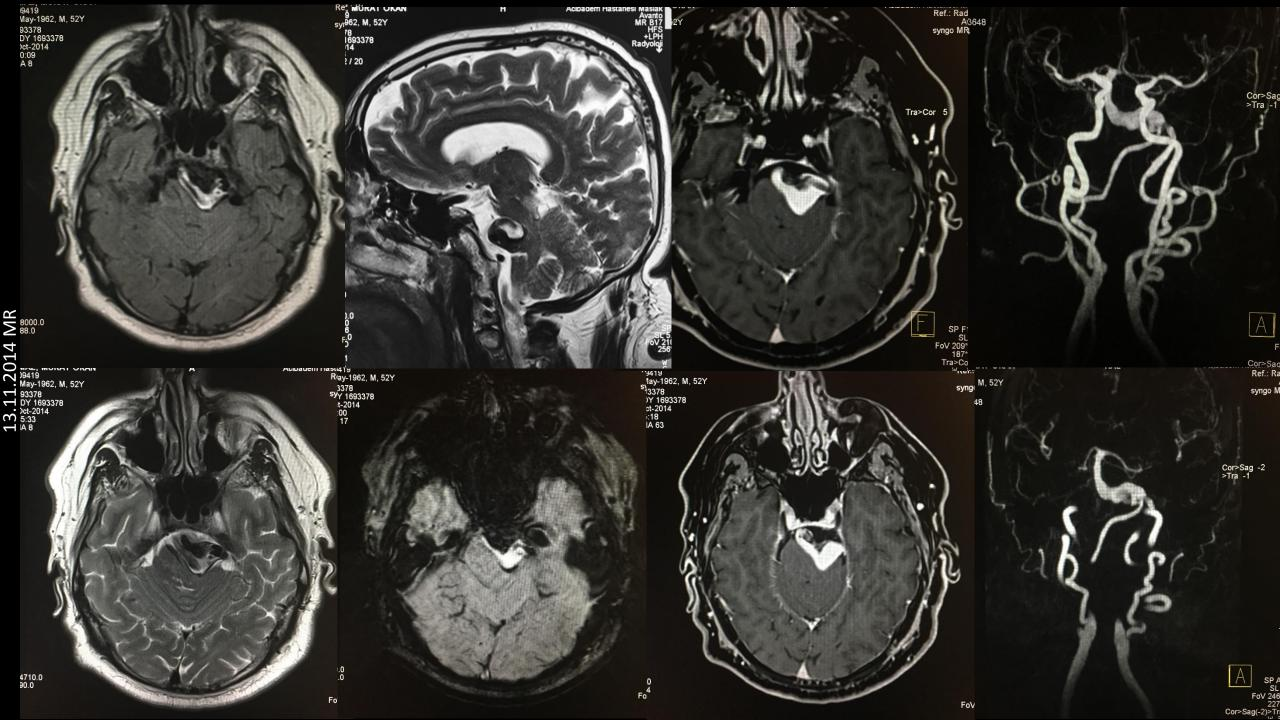

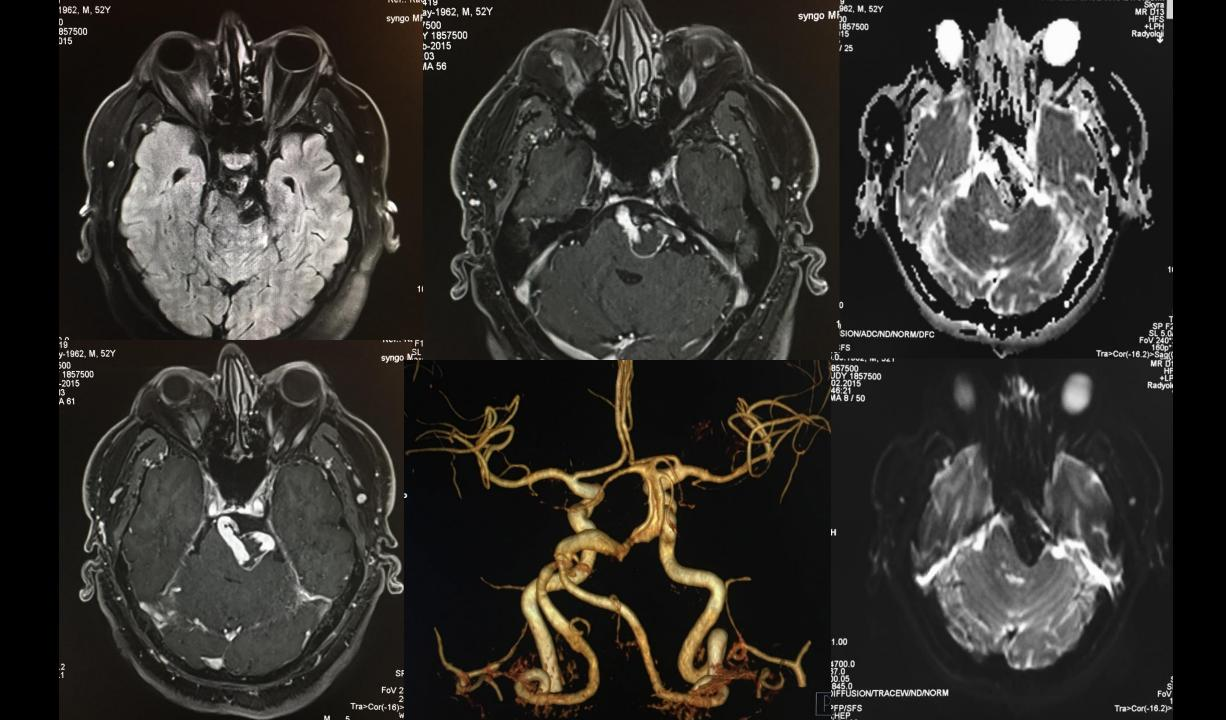

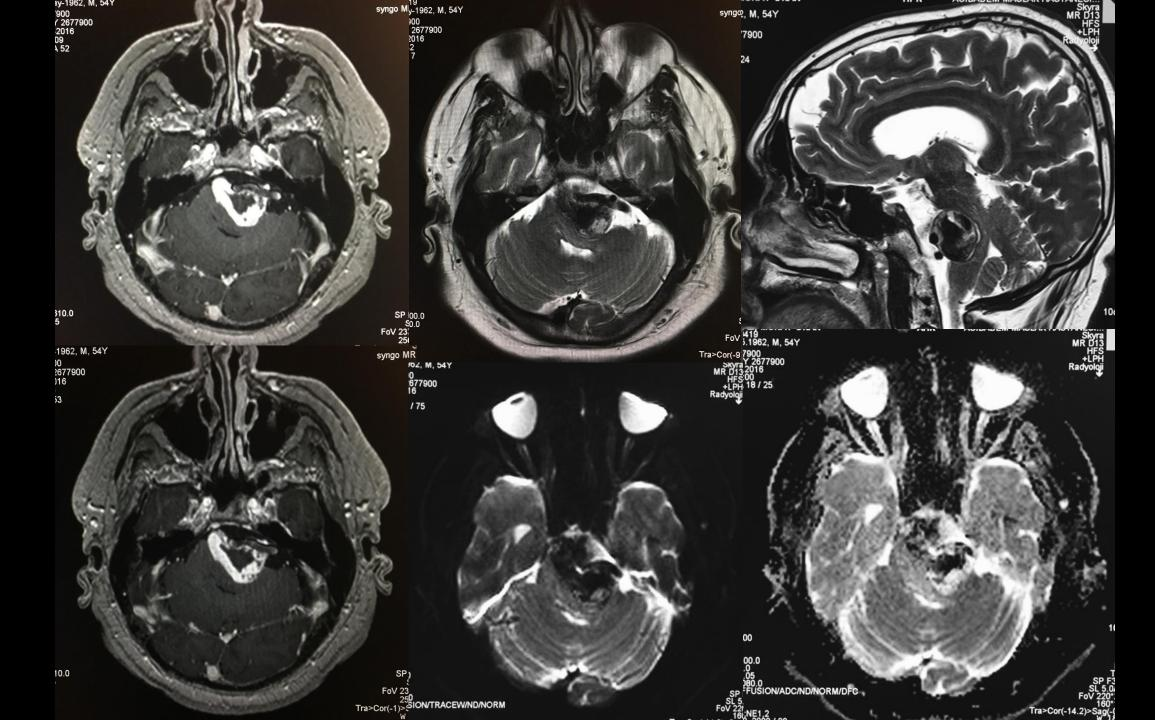

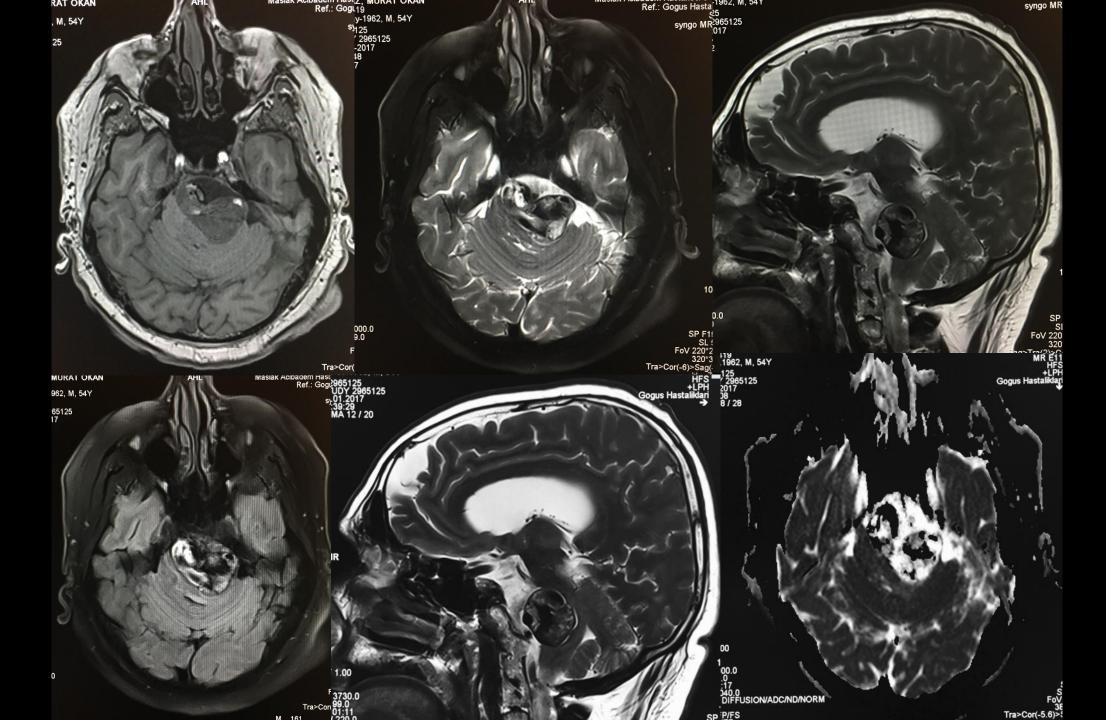

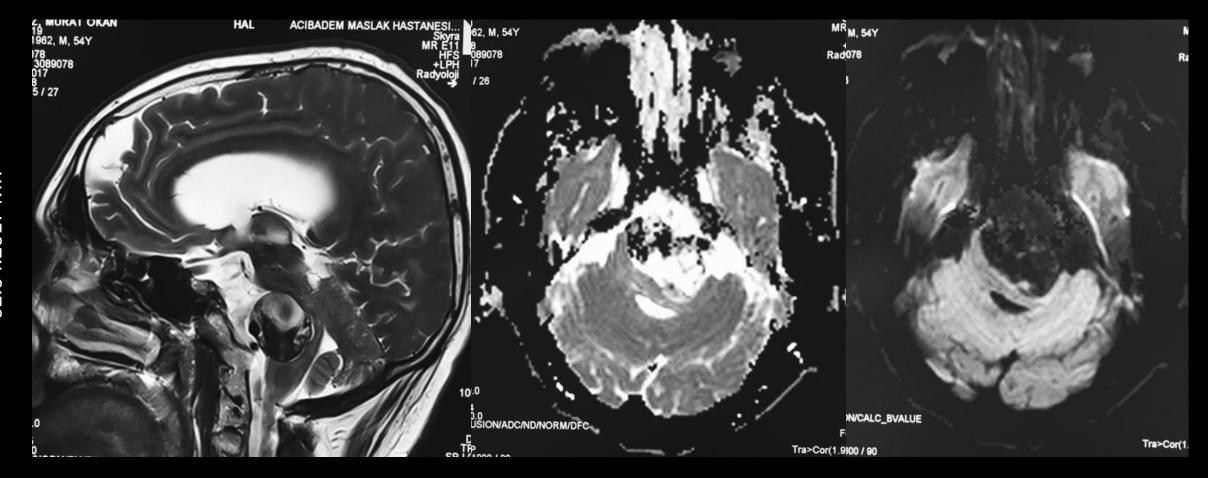

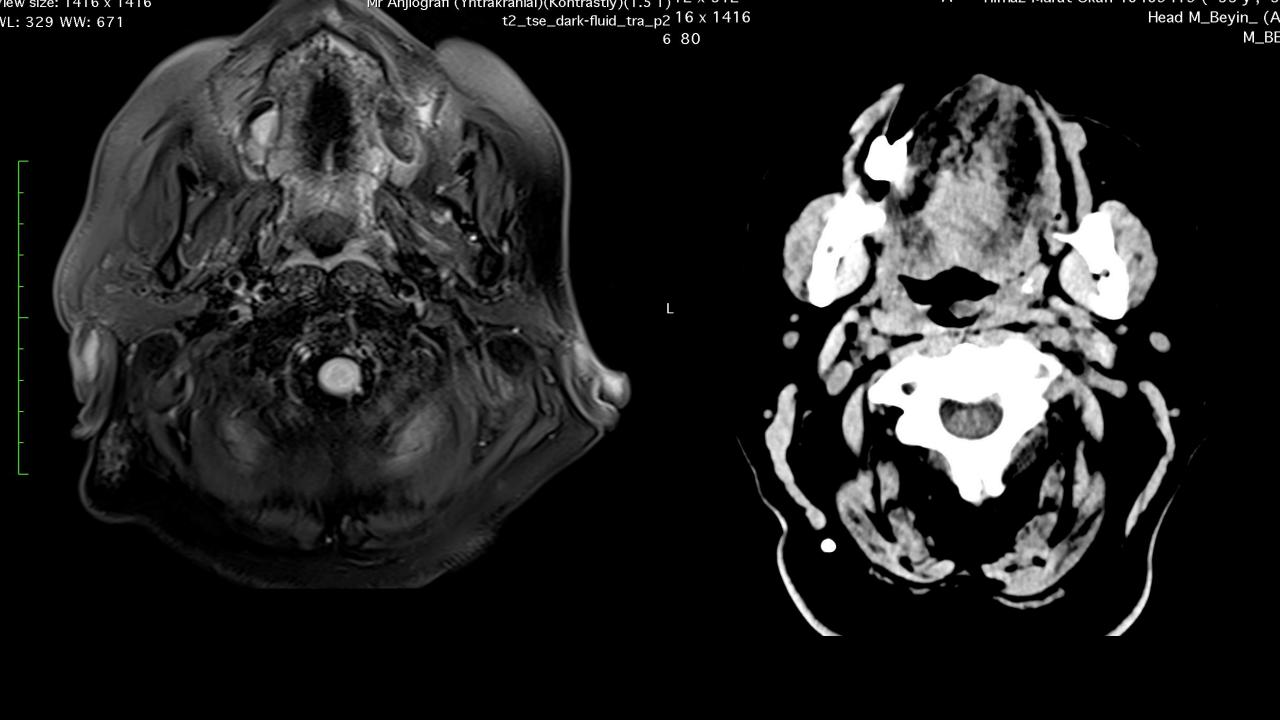

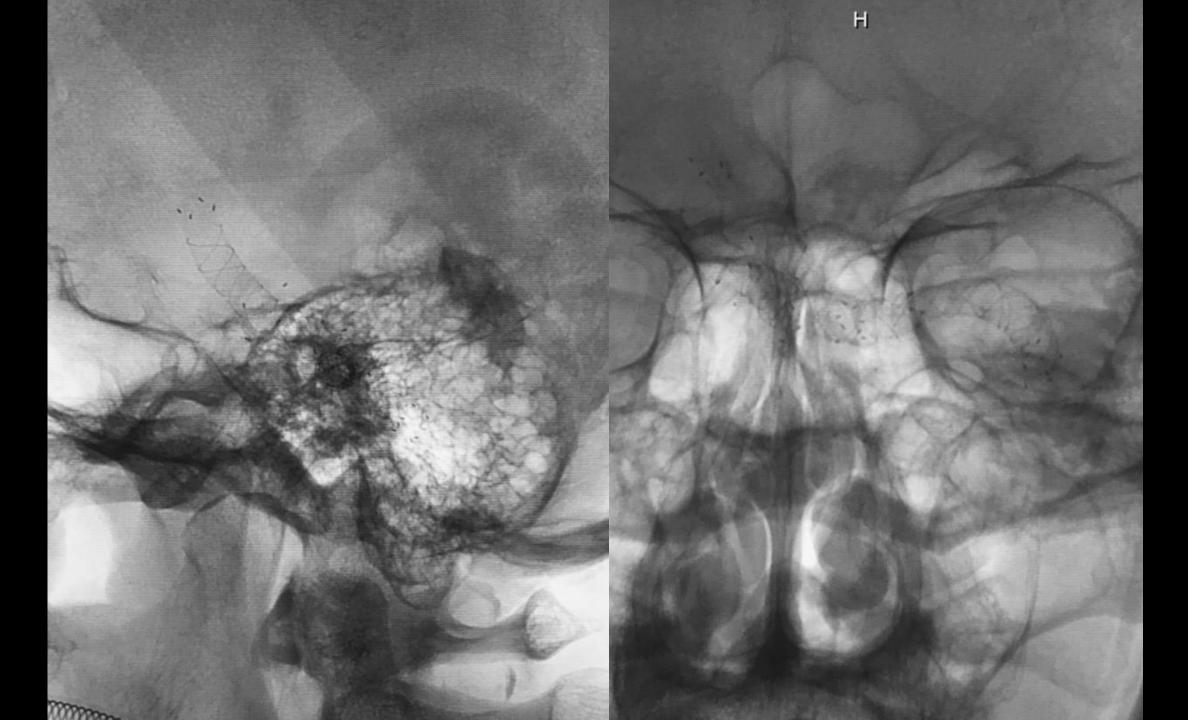

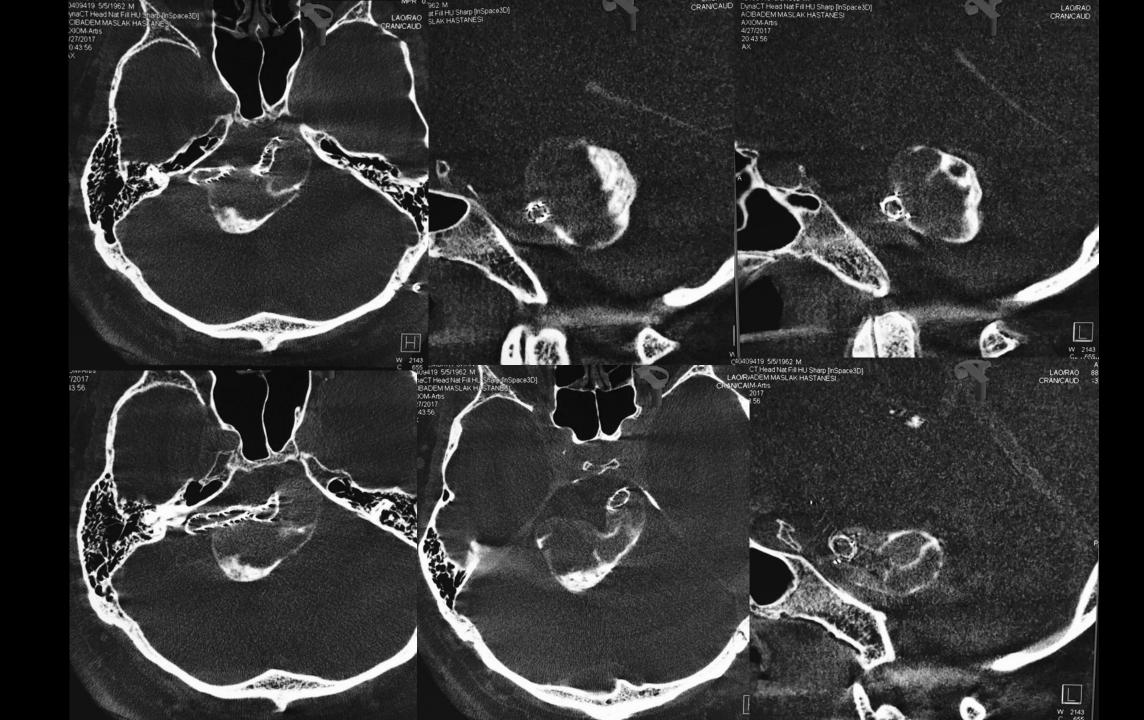

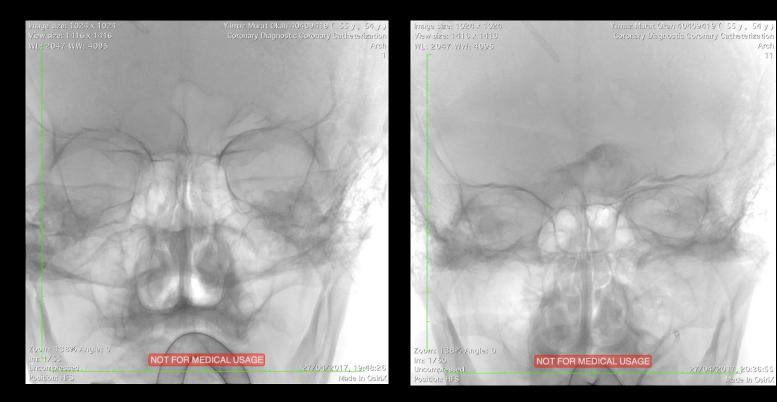



CERRAHPASA TIP FAK ES [28.01.2008,09:07:18]

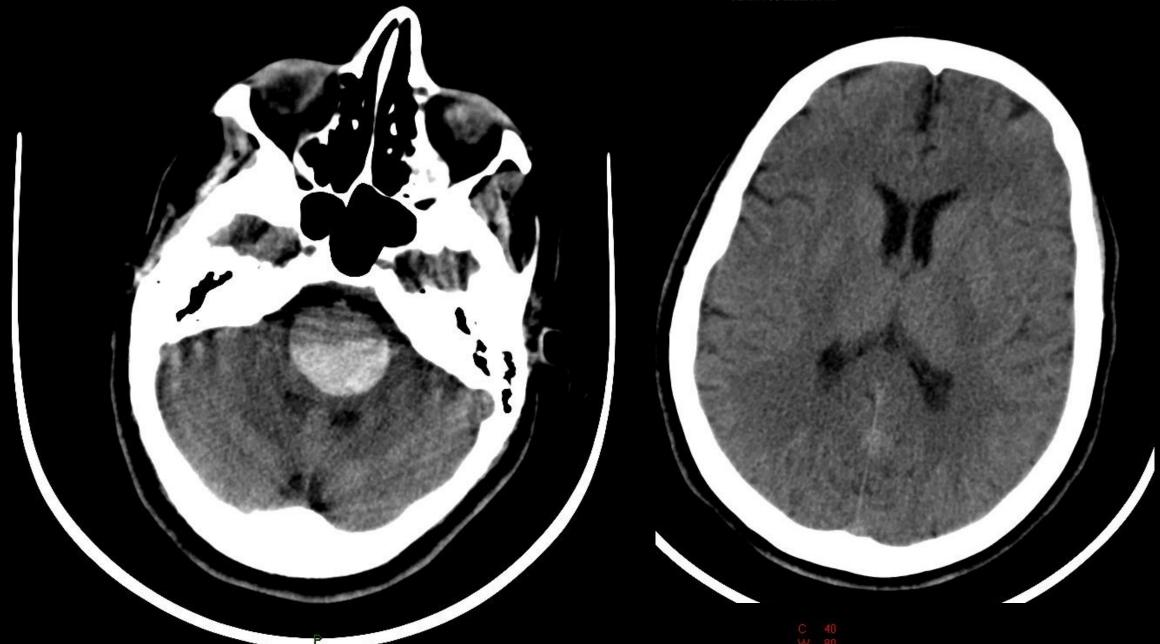

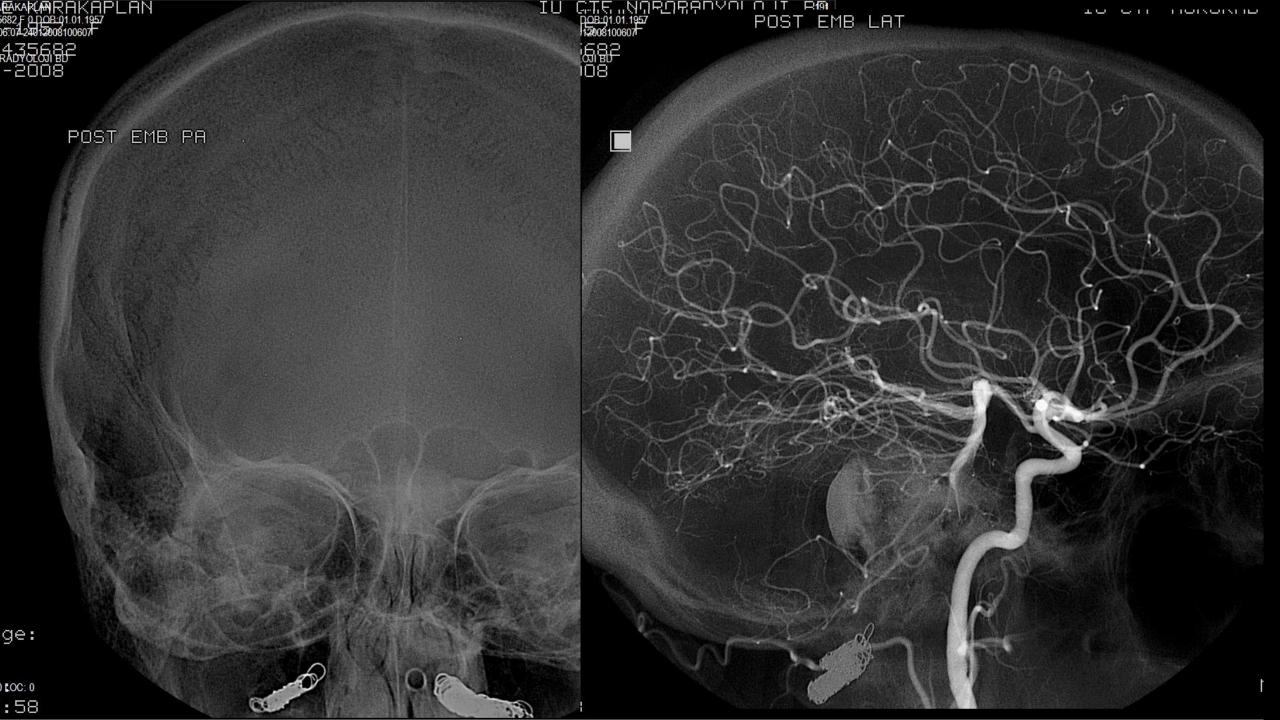

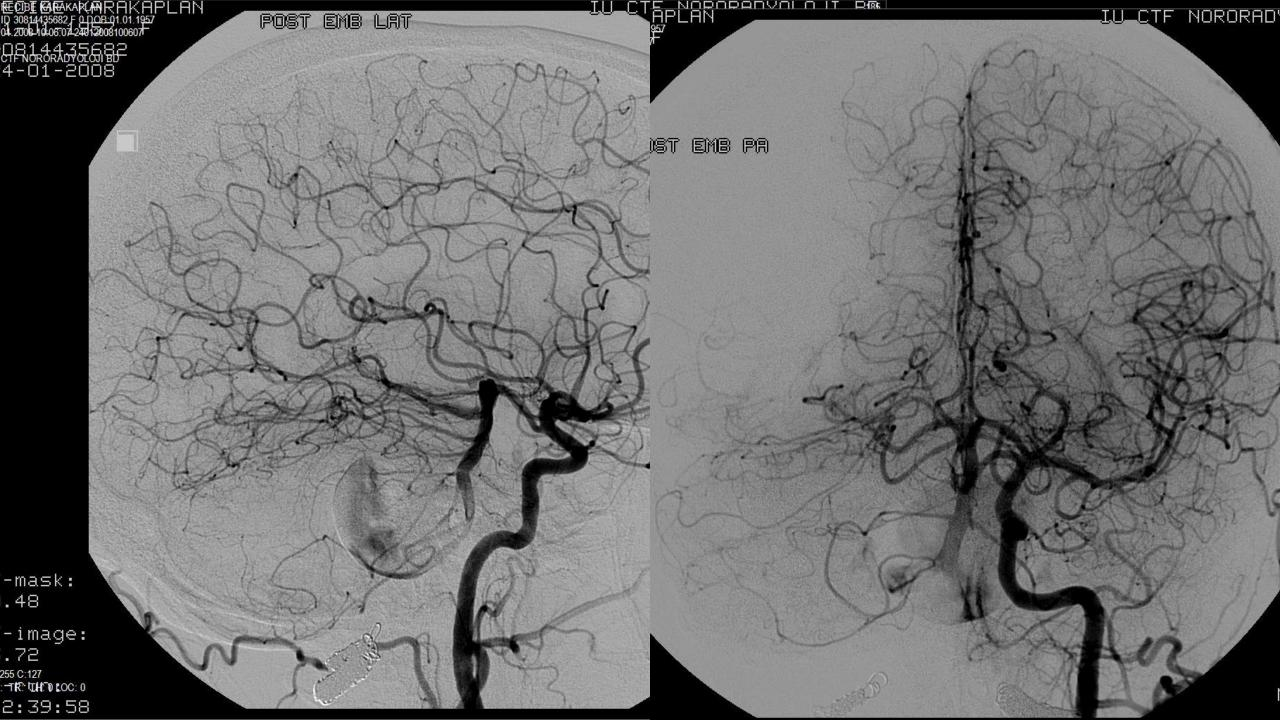

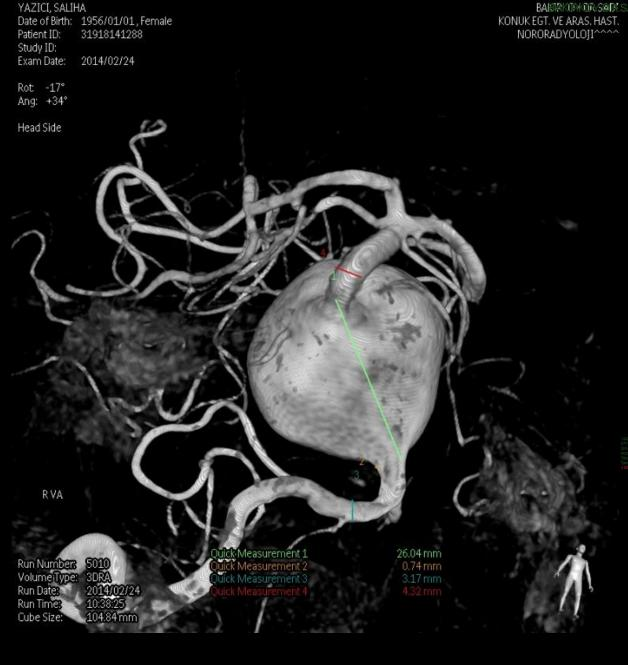

BABTAKT外でいる時代のDI KONUK EGT. VE ARAS. HAST. KONUK EGT. VE ARAS. HAST. [24.02.2014,10:49:19] NORORADYOLOJI^^^

000 60

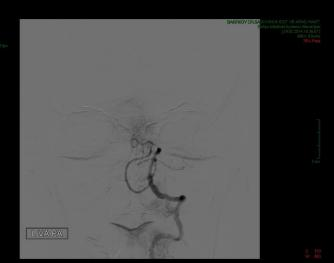

LAO/ILIIZ CRA

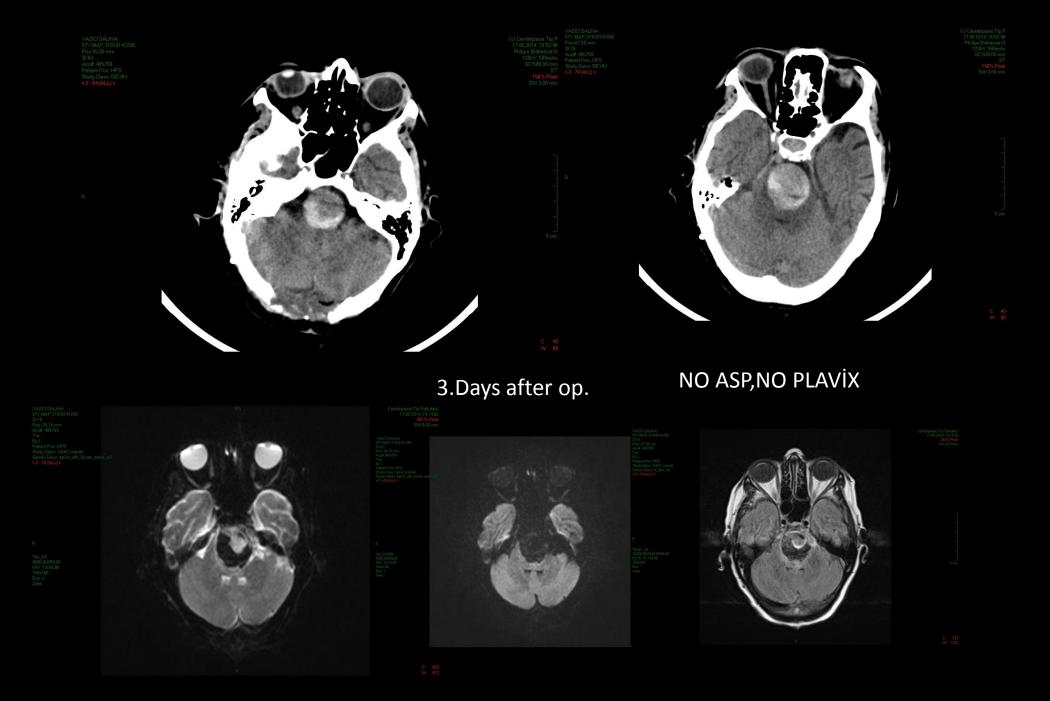

19.05.2014;16:18:47 Philips Brilliance16 120kV, 599mAs SC:500,00 mm

158% Pi SW 3,00 m

> --5 cm

