63 yrs Fem, with Giant, Partially Thrombosed Aneurysm on the Lt MCA

Gyula Gál

Department of Radiology
University Hospital
Odense, Denmark

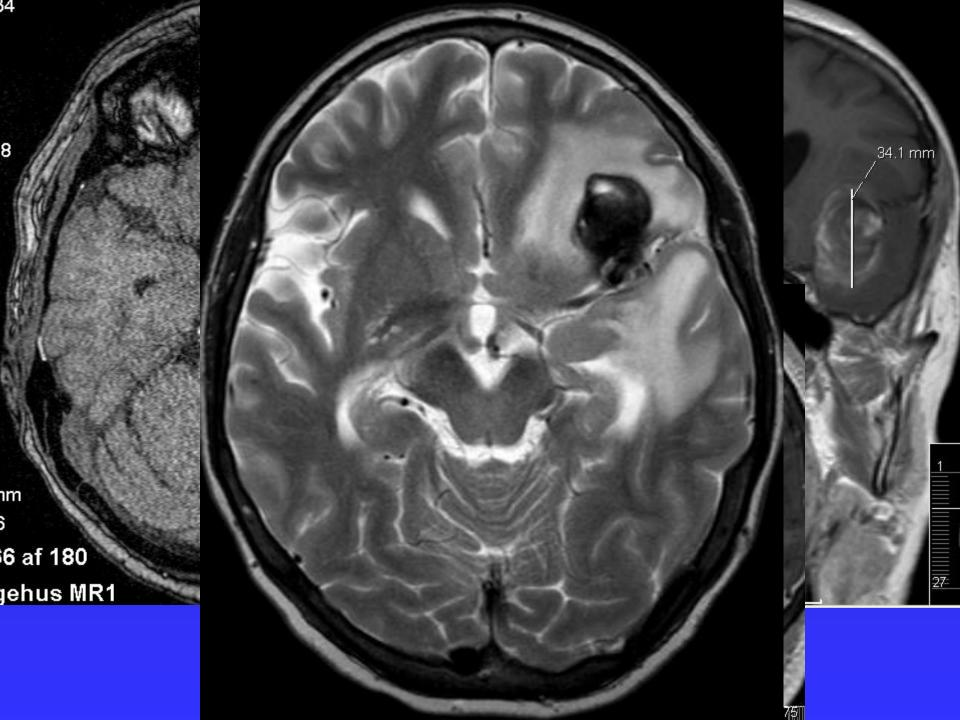

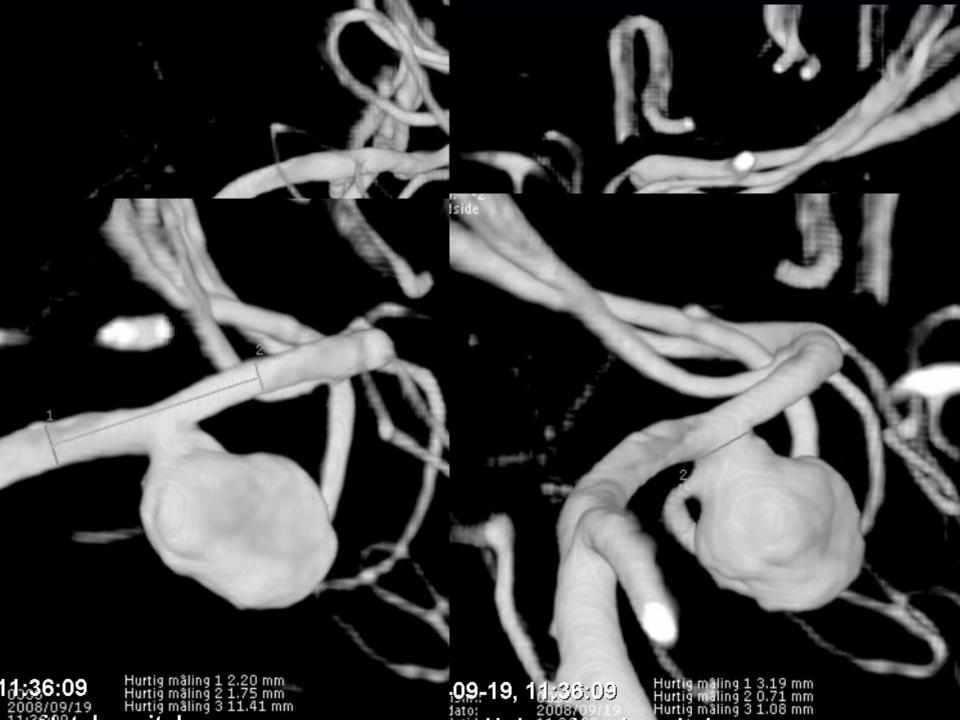

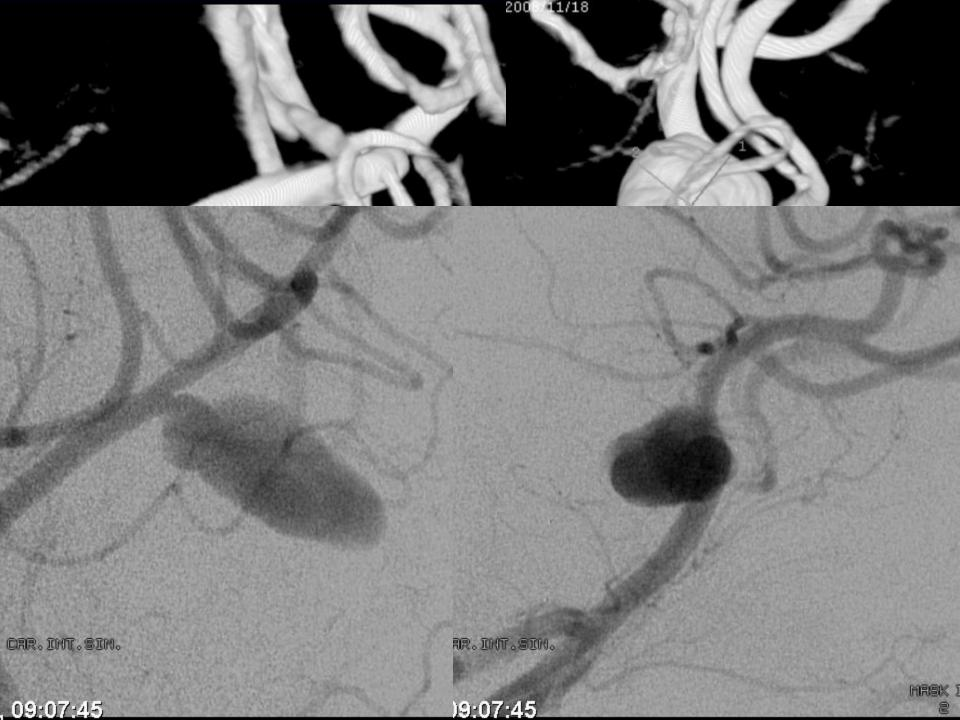

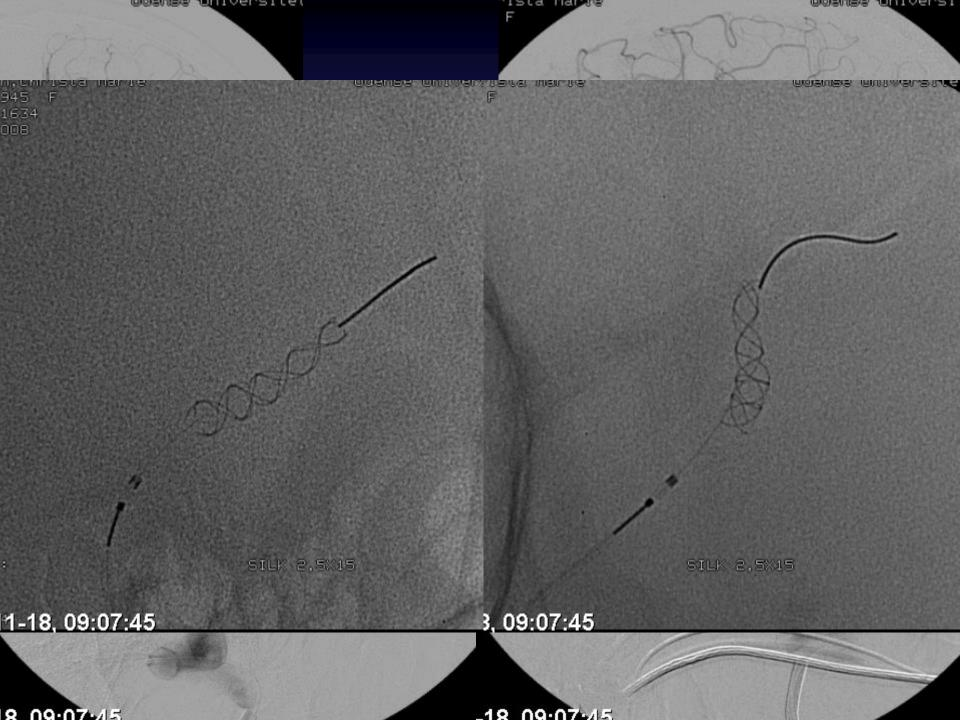

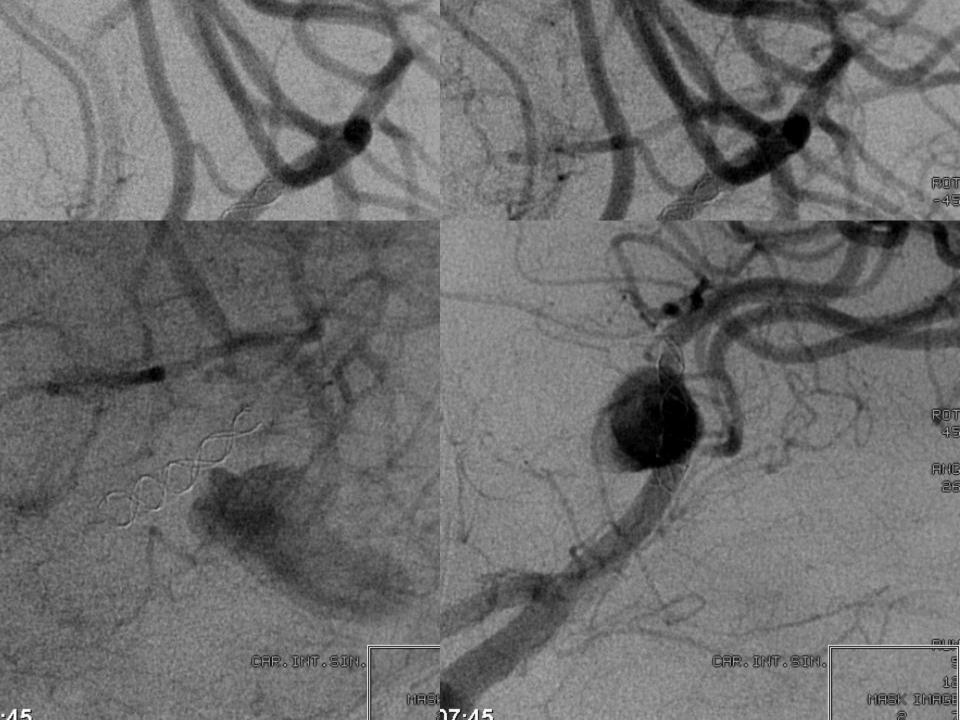

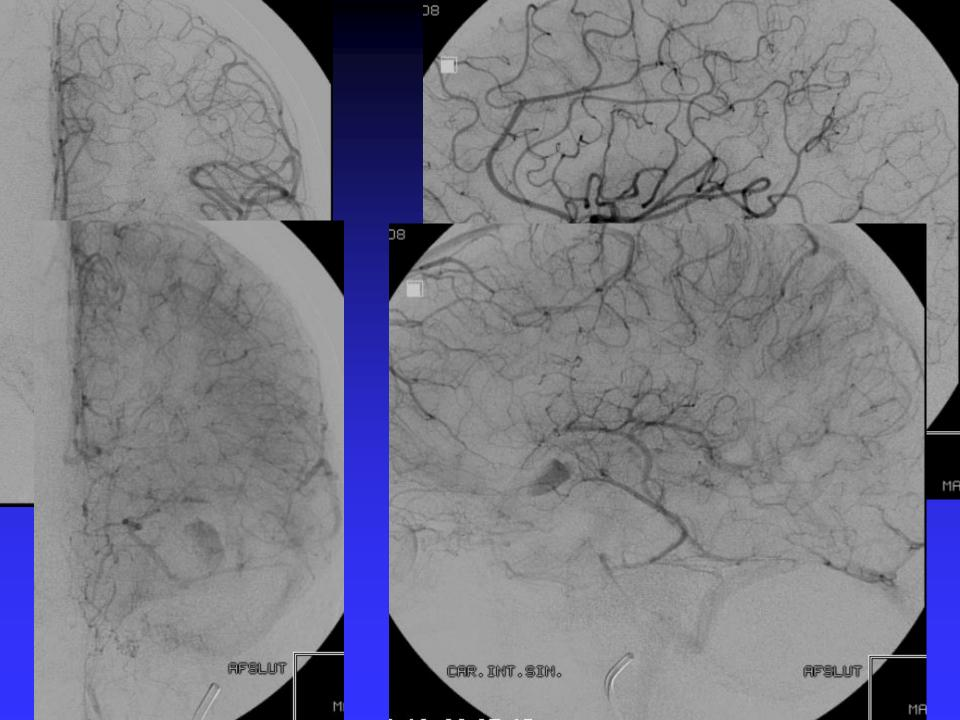

F u @ 1 yr

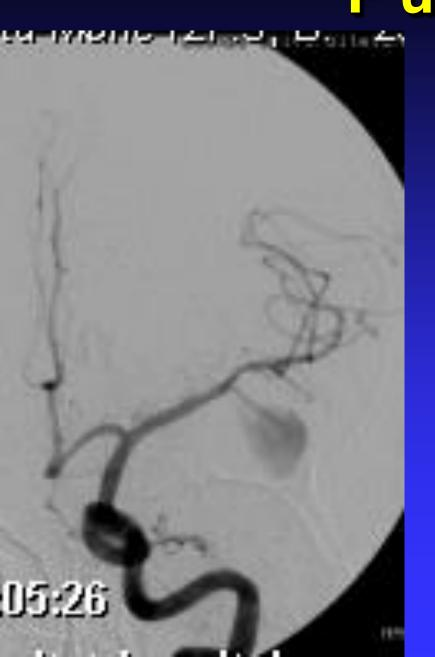

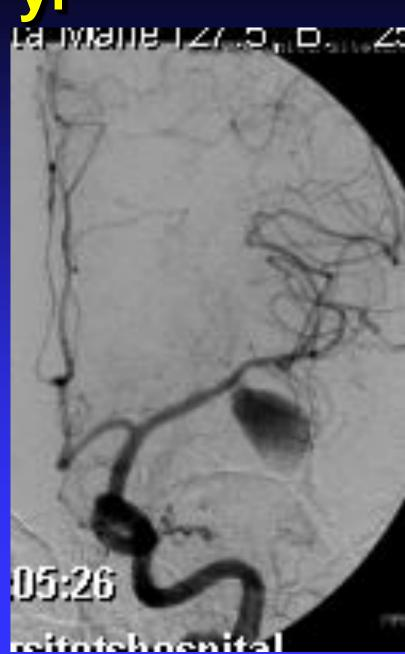

Fu@2yrs

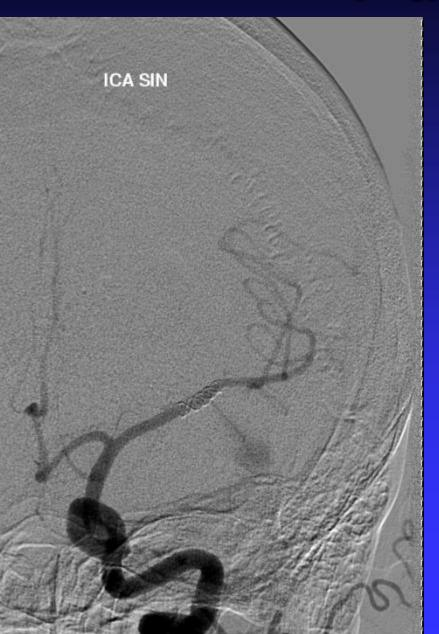

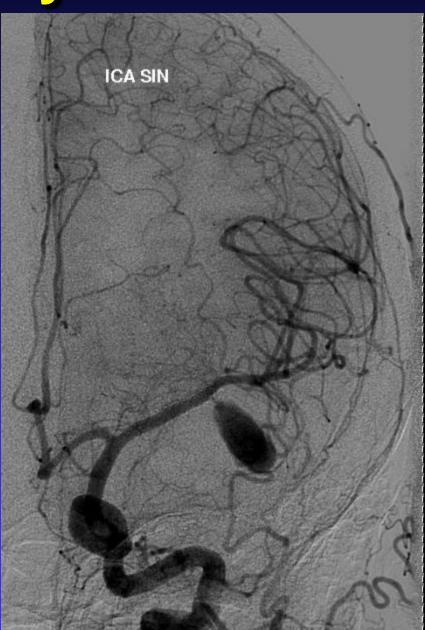

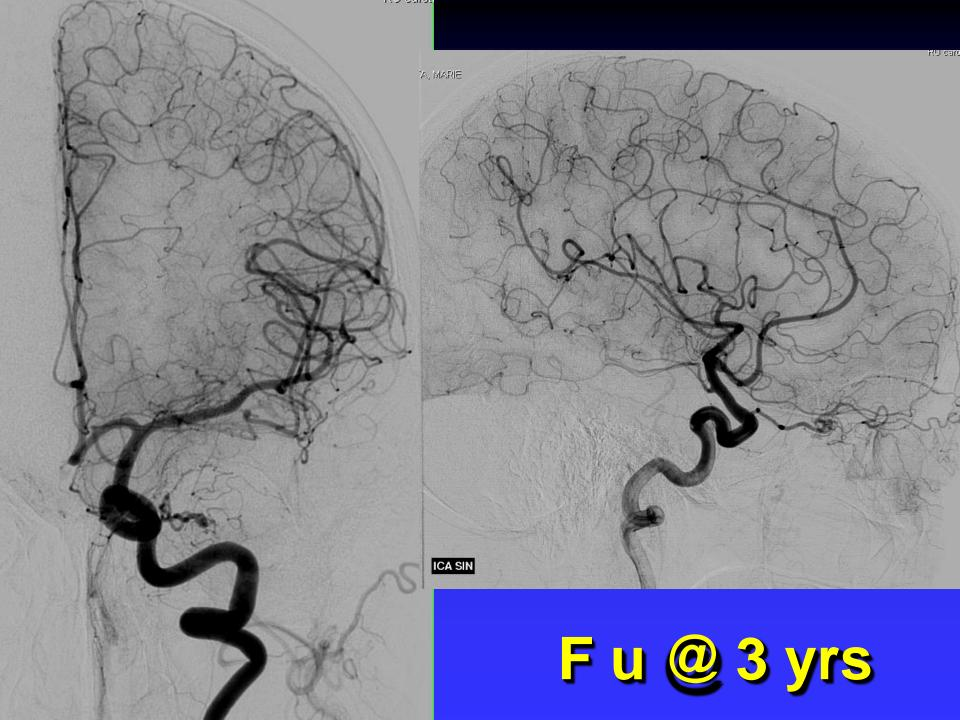

Fu@3yrs



