Case 19

80 yo female

NIHSS 18

Basilar thrombosis

No LVA

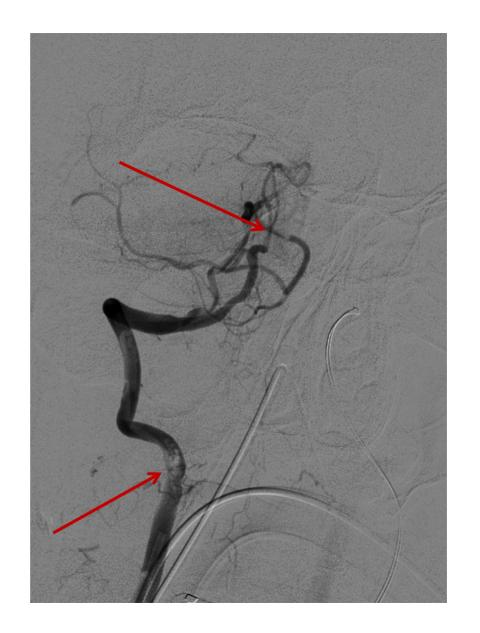



Case 19

6Fr Envoy DA BX in RVA

Distal injections with microcatheter (Orion, Medtronic®)

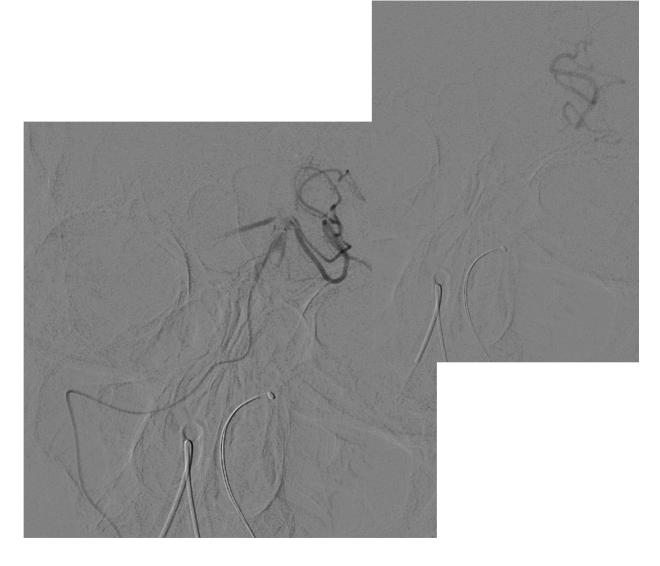



Case 19

Stentretriever in left PCA

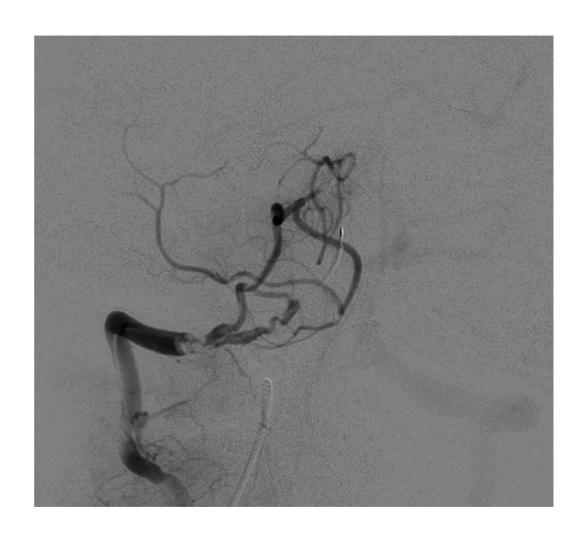



Case 19

After 1 pass proximal basilar art visible

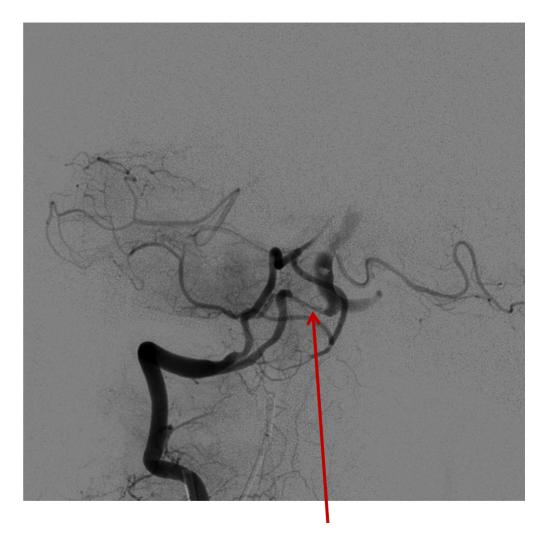

Small segment. Spasm?



Case 19

After 2 pass more basilar art visible

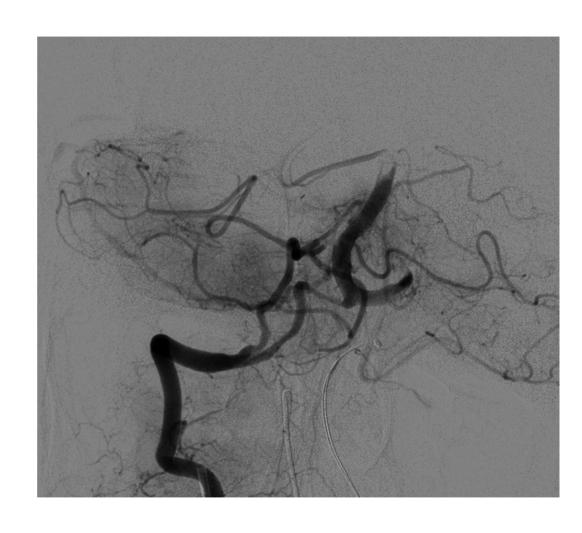



Case 19

After 3 pass more basilar art visible

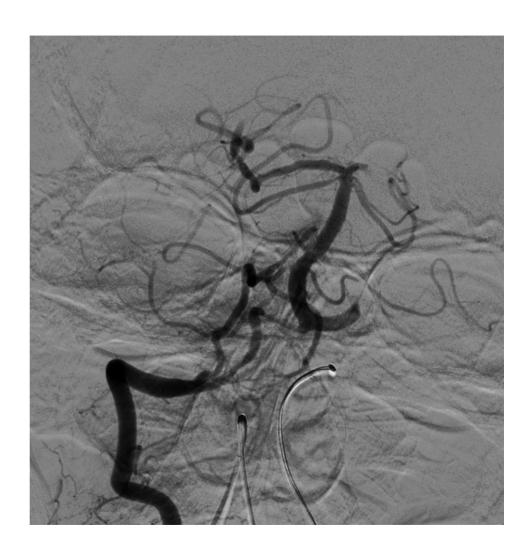



Case 19

After 4 pass final result

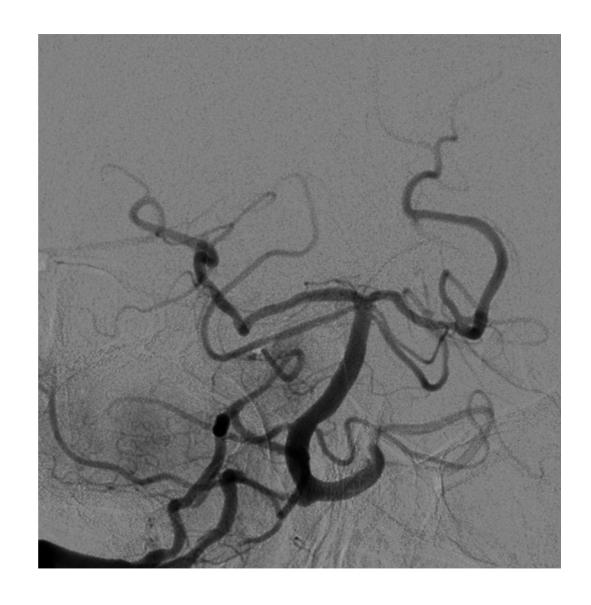



Case 19

No new infarct, Old infarct left frontal

mRS 90d 3

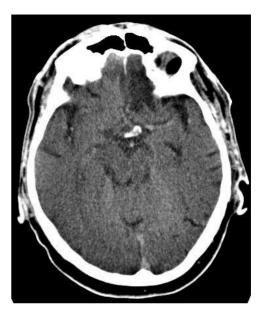

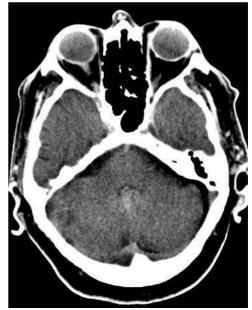



Posterior circulation

BASilar artery International Cooperation Study (BASICS) trial

Basilar Artery Occlusion Chinese Endovascular Trial

Acute Basilar Artery Occlusion: Endovascular Interventions vs Standard Medical Treatment (BEST)

