Acute Stroke: Rt CCA, Cervical ICA, ICA-T & MCA M1-2 occlusions

Satoshi Tateshima, MD, DMSc Associate Professor UCLA Interventional Neuroradiology 41 year old male without known relevant past medical history was brought to the ER by ambulance after a witnessed collapse. His neurological exam was significant for left hemiparesis, with an NIHSS of 16. Initial cervical angiogram

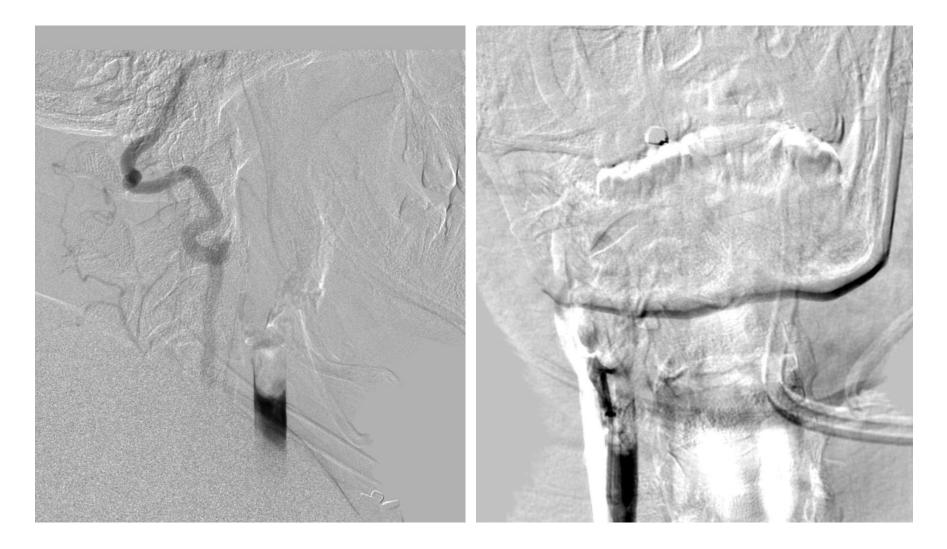

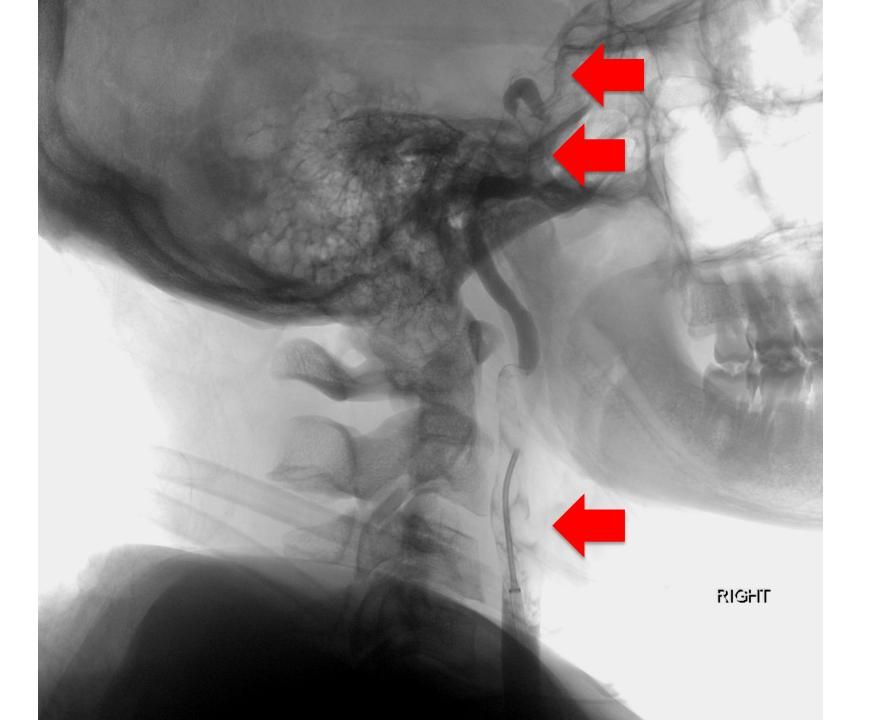

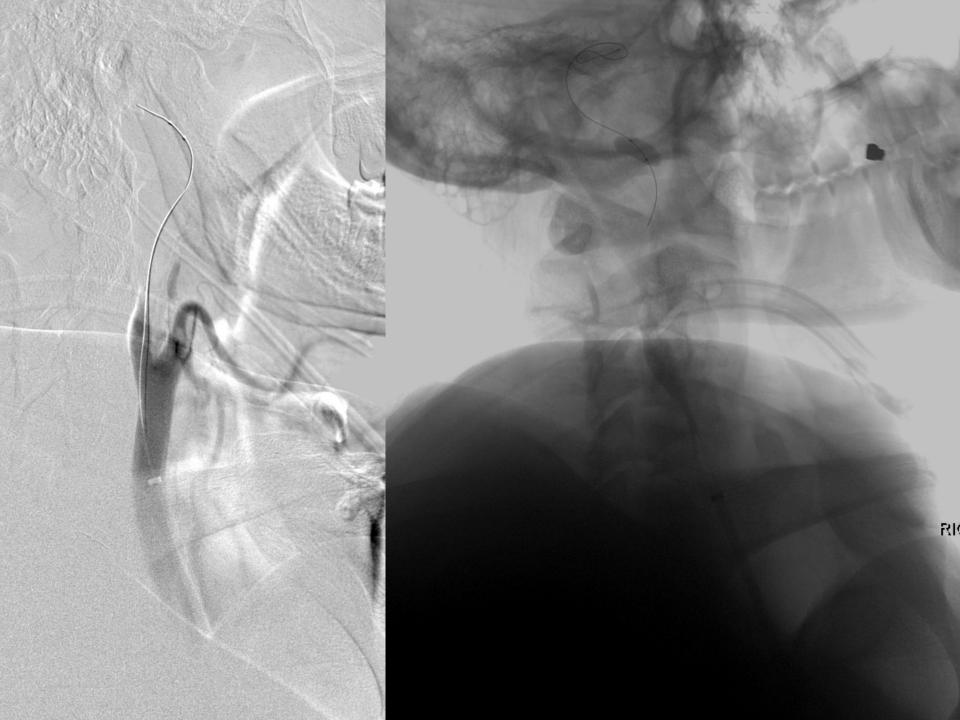

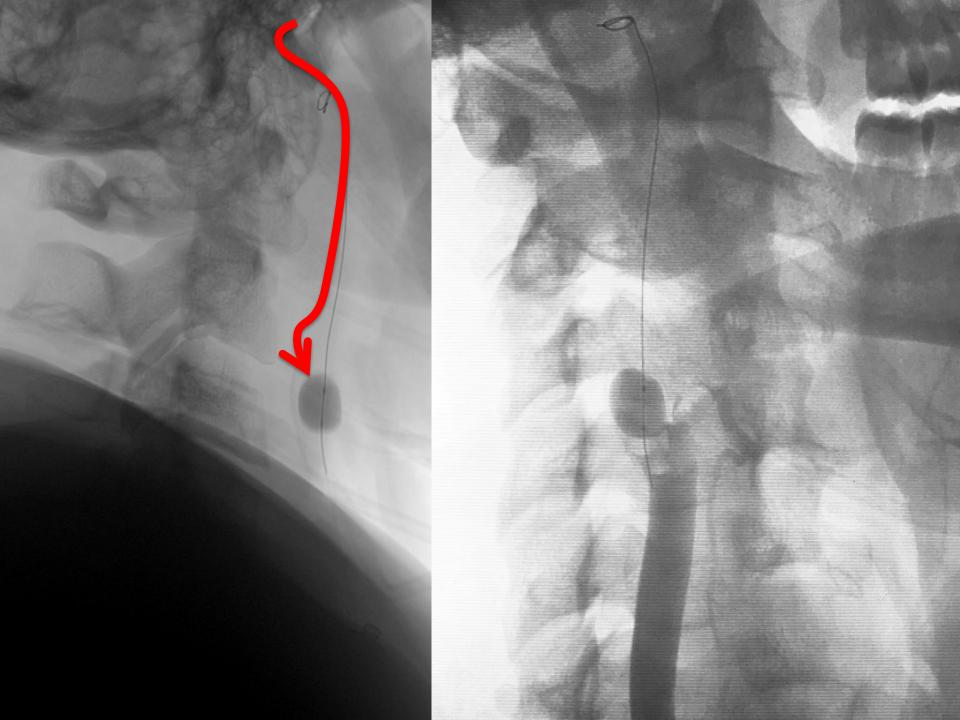

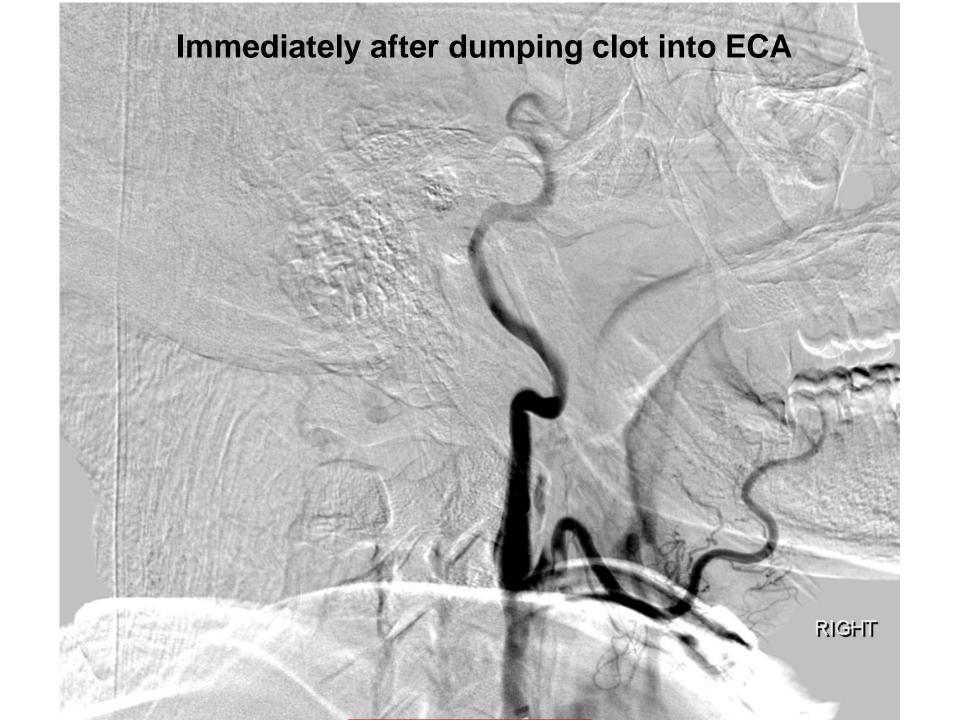

Intra-cranial Thrombectomy

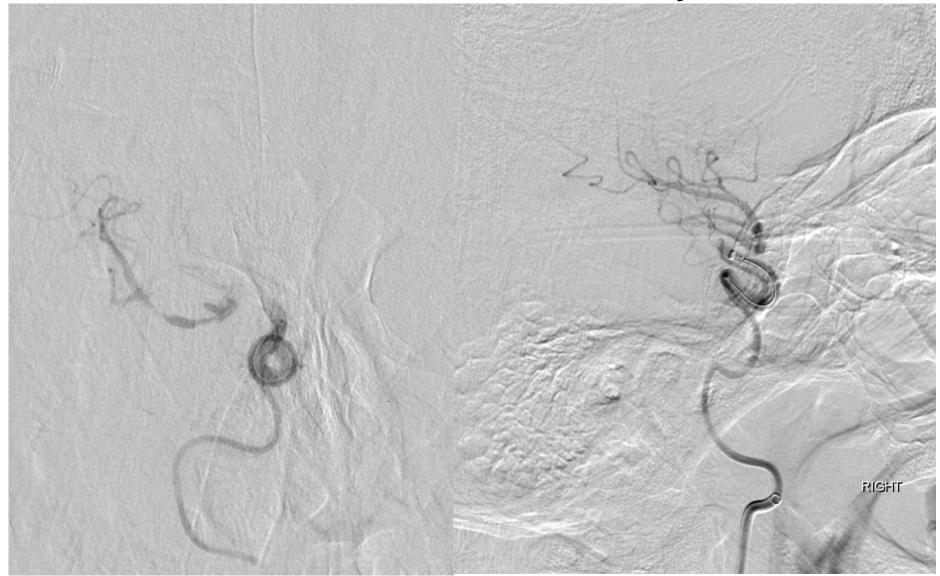

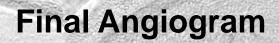

R