Tips and tricks of endovascular repair of challenging cerebrovascular cases



Shailesh Gaikwad Professor & HOD

Department of Neuroimaging & Interventional Neuroradiology, Neurosciences Center, All India Institute of Medical Sciences, New Delhi India

Case 1

51 year old male presented with headache and tinnitus. No focal deficits

Case No. 1-AXIAL CT And MR images

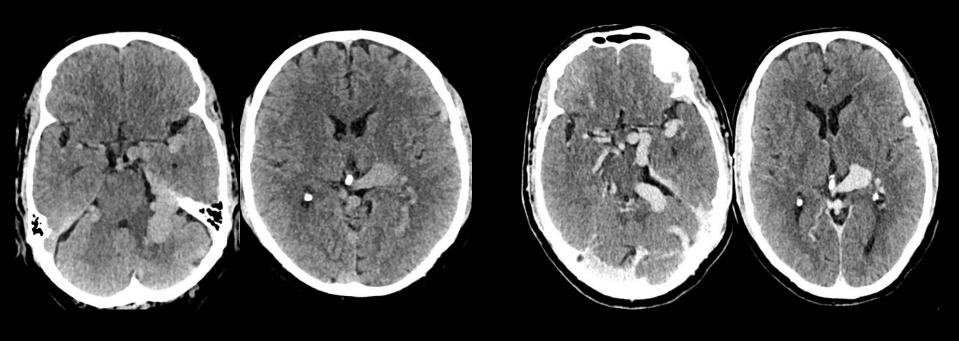

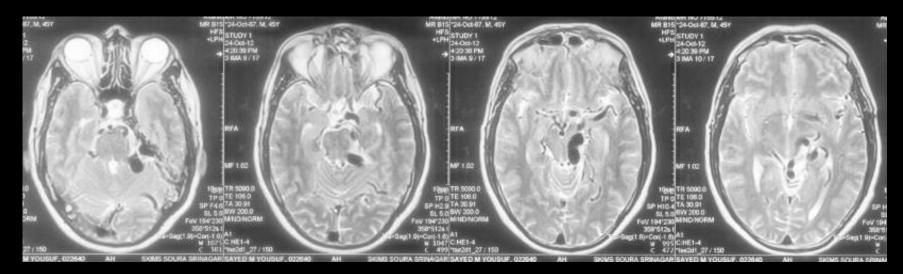

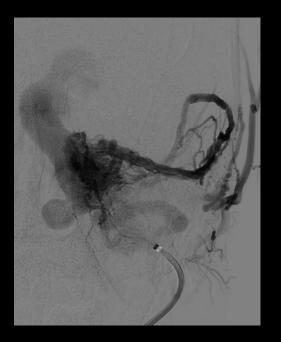

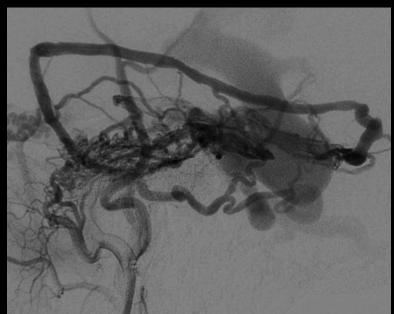

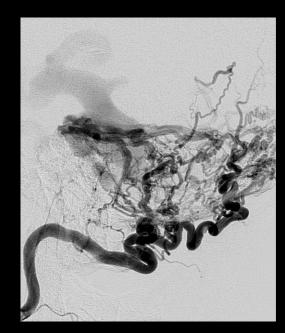



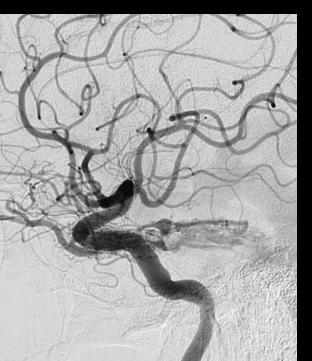

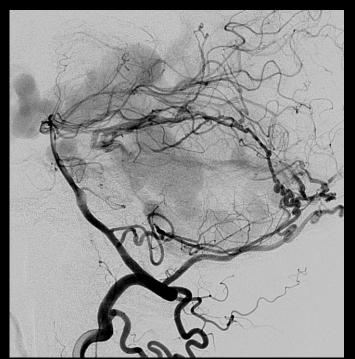

Case No.1-COILING from MMA feeder

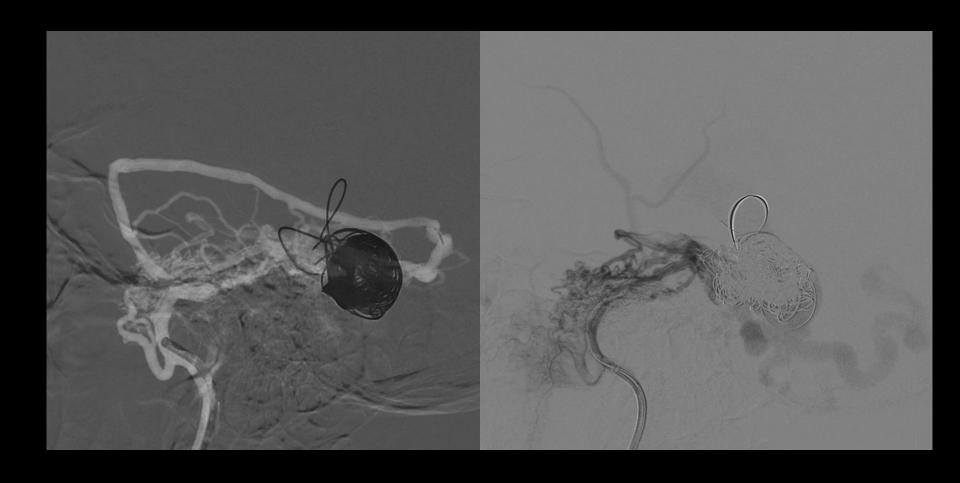

Case No. 1-ONYX INJECTION from same catheter

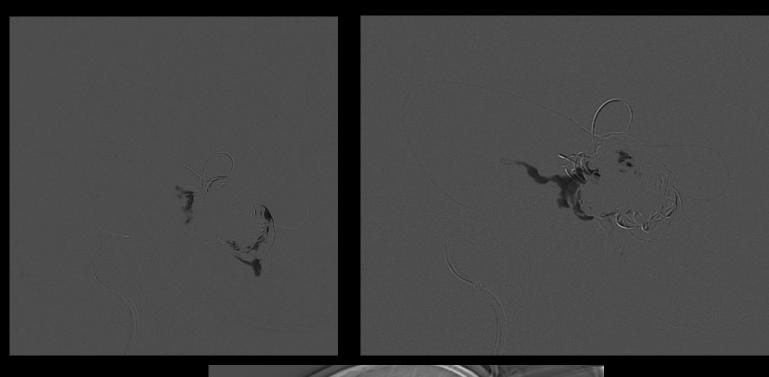

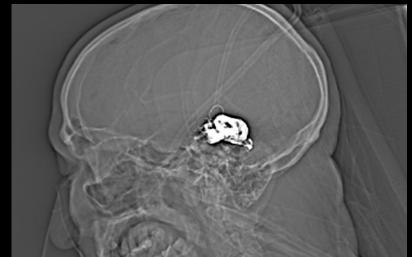

Case No.1-FINAL ANGIOGRAM

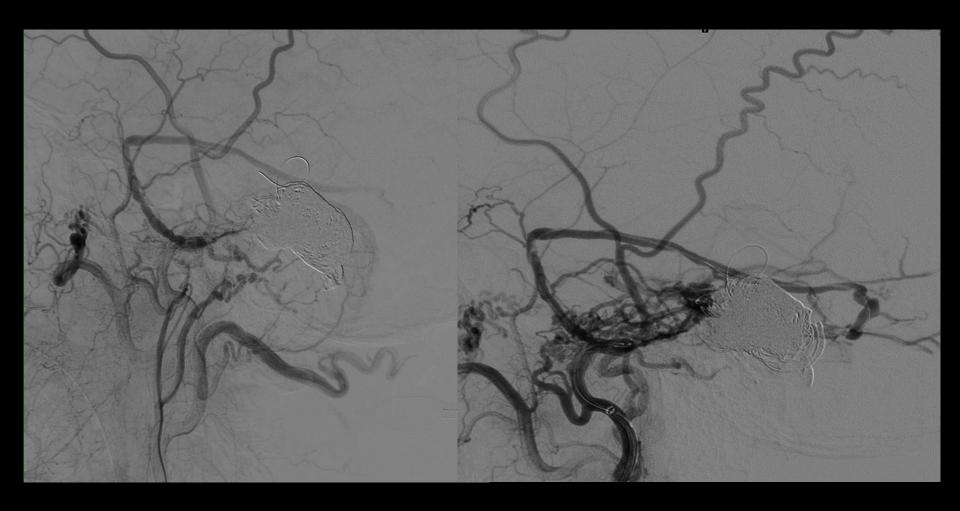

Check angiogram showing complete obliteration of the fistula