Case Presentation: Giant Midbasilar Aneurysm

Ricardo A Hanel, MD PhD

Director, Stroke and Cerebrovascular Center
Endowed Chair, Stroke and CV Surgery
Cerebrovascular Fellowship Director
Lyerly Neurosurgery, Baptist Neurological Institute

Jacksonville, FL

rhanel@lyerlyneuro.com



Jacksonville, FL



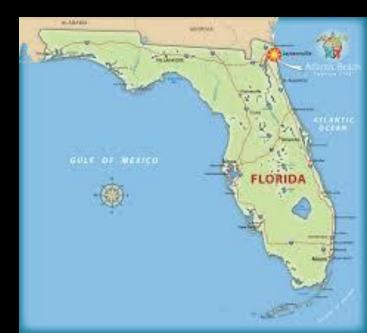

Acknowledgements

- Eric Sauvageau, MD
- Nima Aghaebrahim, MD
- J Entwistle, DO CV Fellow
- Pedro Aguilar Salinas, MD Research Fellow
- Lyerly Baptist NeuroCCS Team and Stroke Neurology Team





Disclosures

- Consultant:
 - Medtronic
 - Pipeline Proctor
 - PI Premier Pipeline
 - Stryker
 - PI SCENT Trial
 - Codman
- Educational Grant
 - Microvention
- Investor: InNeuroCo
- I do clip and coil, bypass and FD





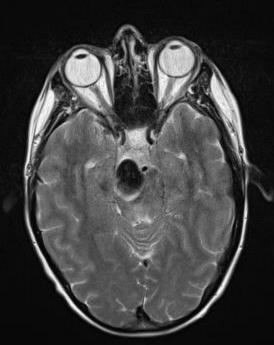

- 39 yo, female, Started in December with Brainstem compression symptoms: Rt 3rd; left Hemiparesis; swallowing difficulty.
- 4 weeks post partum
 - Mother of 5 kids!

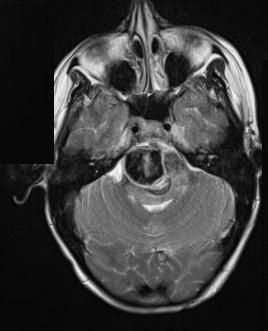

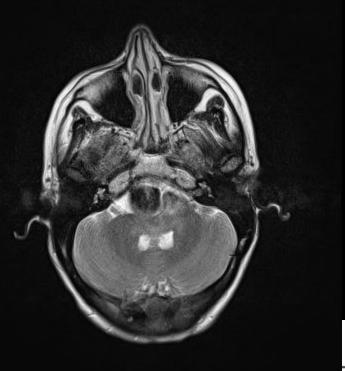





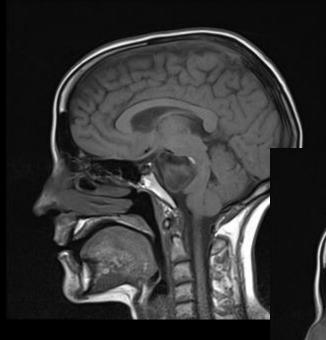

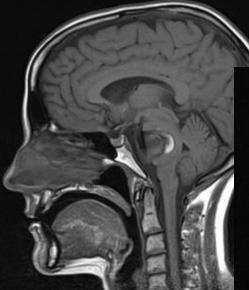

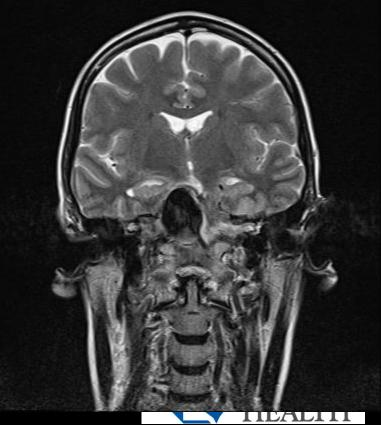



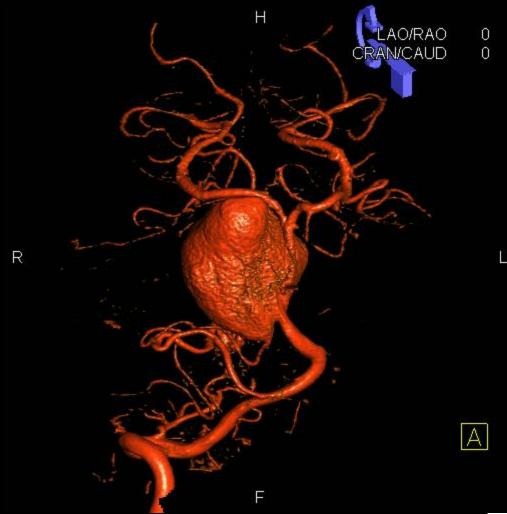





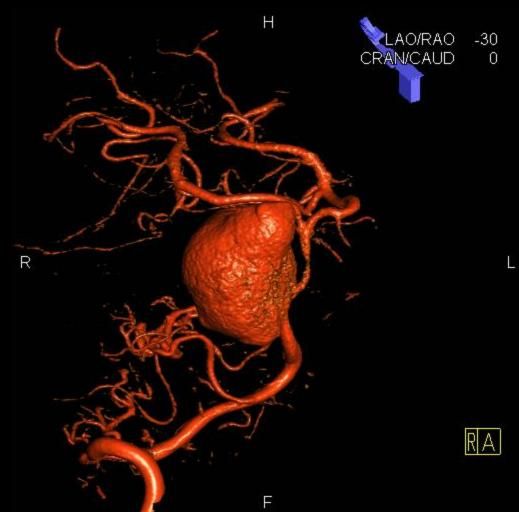





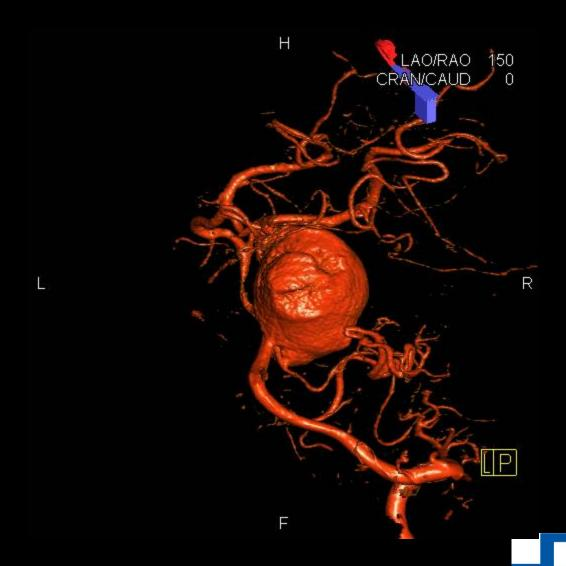



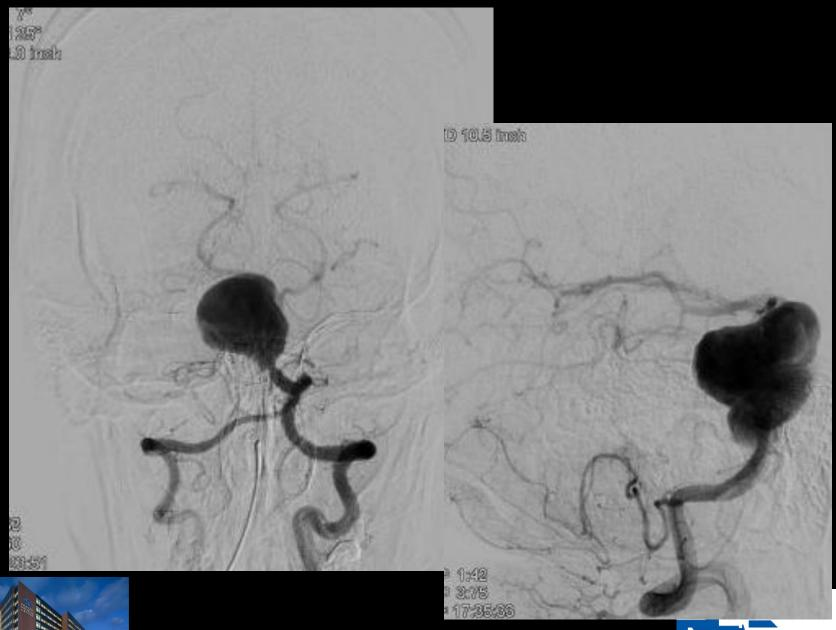



Diagnostic tests

- Alcock Test
 - Good Pcomm

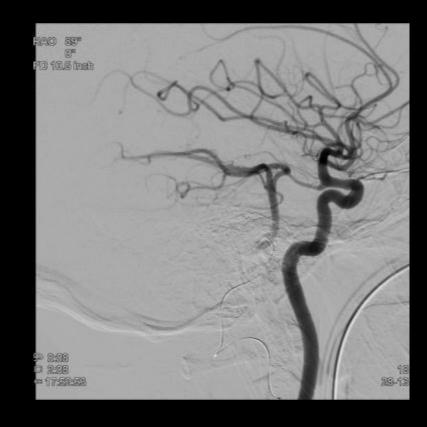





Options

- Deconstructive approach?
- Stent assisted coiling
- Flow diverter
 - To coil or not to coil

Any prophylactic invasive measures?





- VP Shunt placement
- PEG Tube placement





Treatment

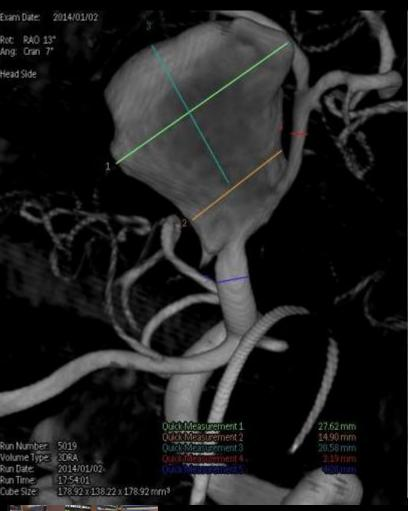

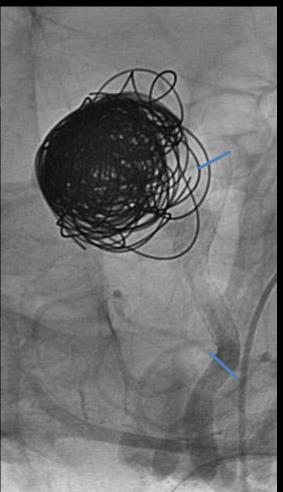

Neuron 070

Two microwires to get to the PCA and park the Marksman

Scepter balloon assisted coiling to protect AICA in case of herniation

8 coils; most of them Deltamaxx (24 mm x 60 cm to 14 mm x 45 cm)

PED 5 x 25



First day POP

• After getting out of bed: complete right IIIrd, left hemibody 1/5, increased slurred speech.

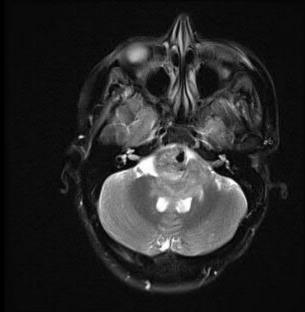

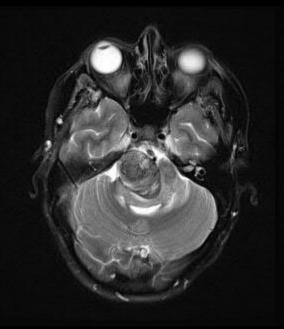

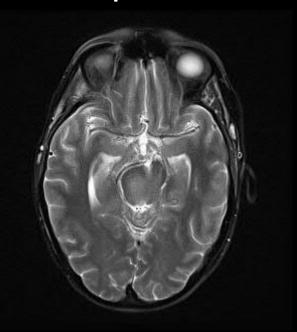





One week angiogram

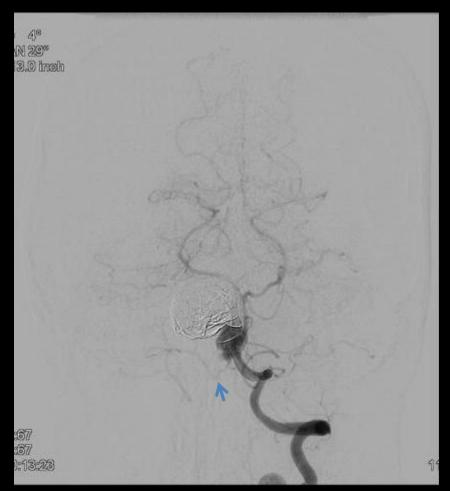





18 months FU: Deficits Resolved

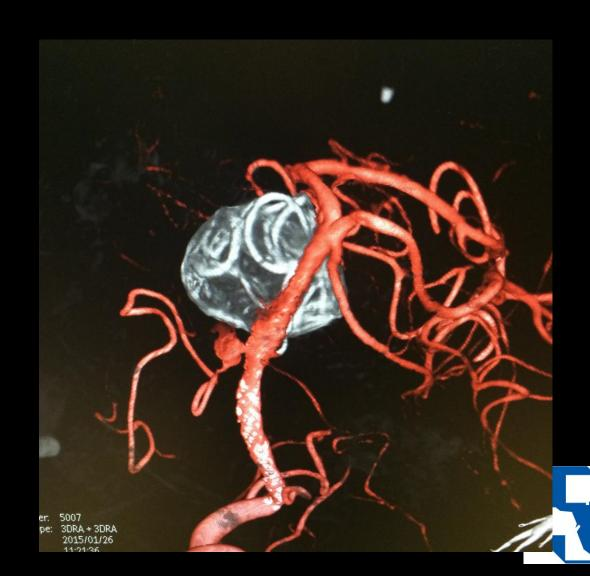



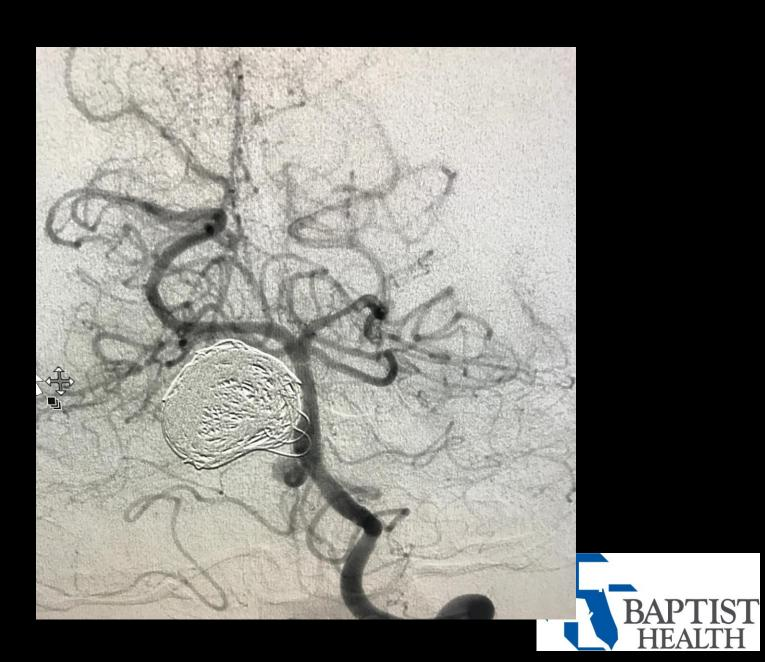



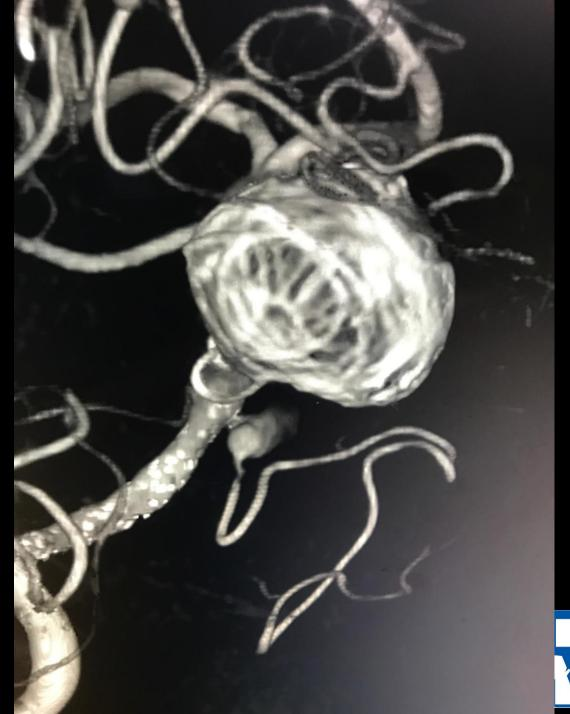





Options

Retreat Vs Watch



