33-yo-emale with headache,

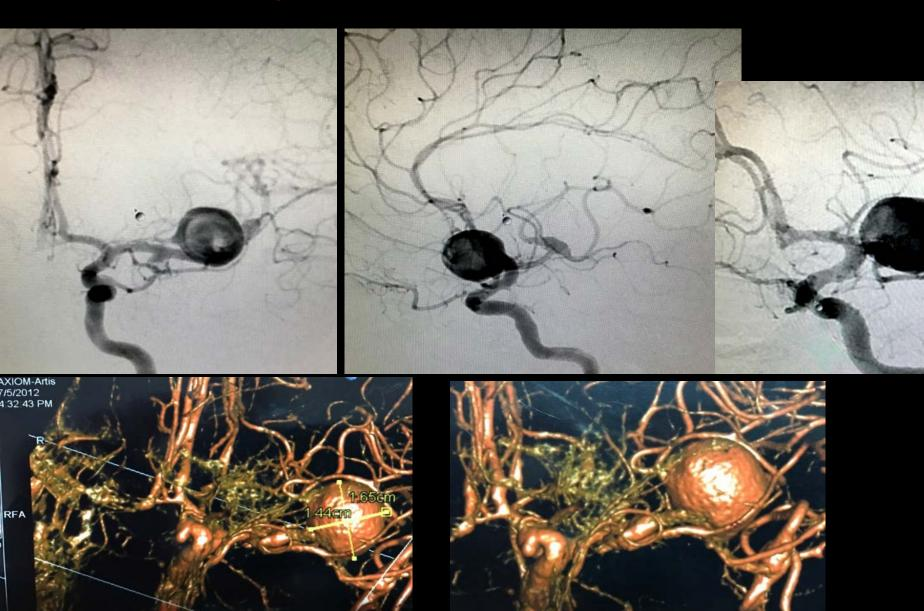

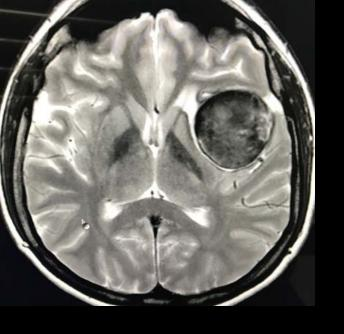

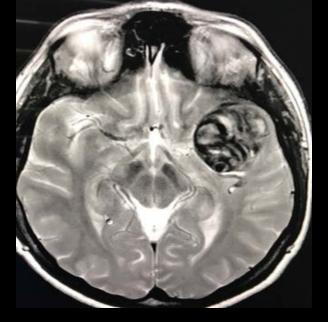

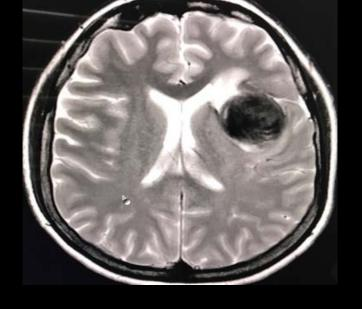

years later

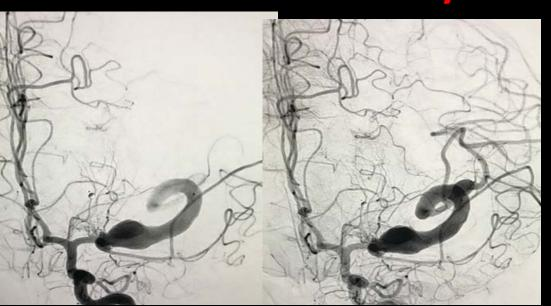

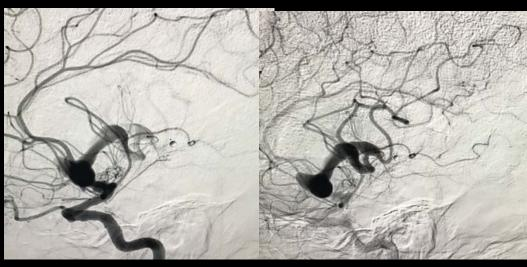

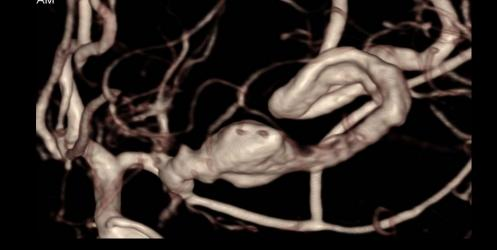

TEST OCC WITH 7X7 HYPERFORM IN DISTAL SERPENTINE ANEURYSM: PERFECTLY TOLERATED WITH HYPOTENSIVE CHALLANGE



