Managing Carotid Access from Straight - Forward to Complex

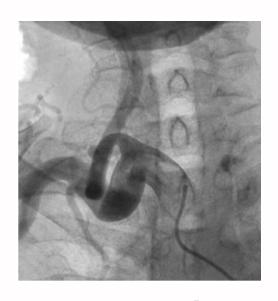

Bernhard Reimers
Cardiology Dept.
Mirano Italy





Disclosure Statement of Financial Interest

I, Bernhard Reimers DO NOT have a financial interest/arrangement or affiliation with one or more organizations that could be perceived as a real or apparent conflict of interest in the context of the subject of this presentation.



Access to the common carotid artery





Before you start:

- double check antiplatlet therapy

- give heparin (100U/kg)







Arch & access to CCA related complications

CAPTURE registry: 20% of neurologic events were contralateral.

That means that at least 40% of events are arch or acess related.

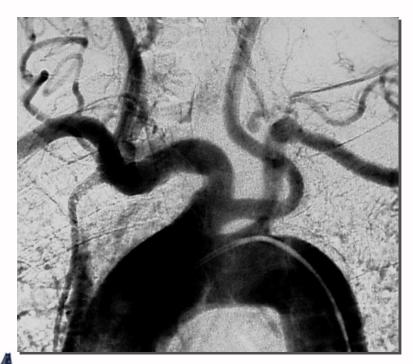

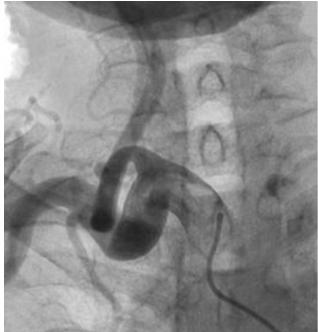







Before you start, how to evaluate the access?

- Previous CT/MRI imaging

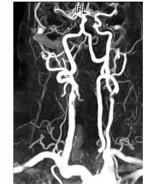

- Arch angiography

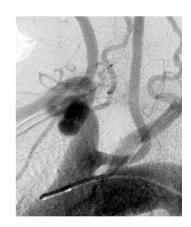

During selective diagnostic angiography
 (if difficult = difficult arch)





Diagnostic Angiogram

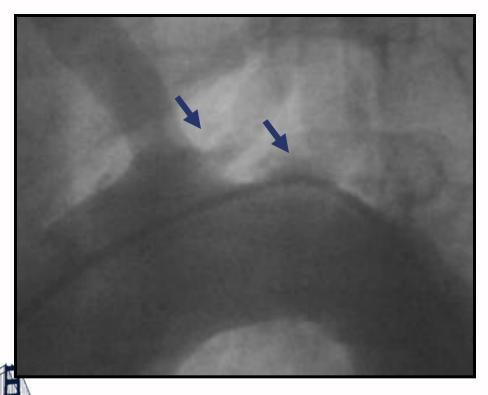

Disease in the origin of both the LCCA and the LScA

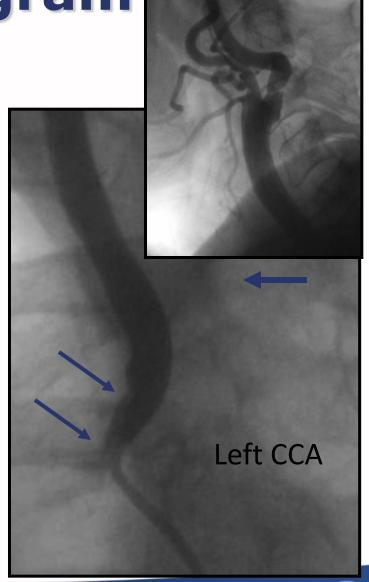



CCA engagement

Types of Aortic Arch

III

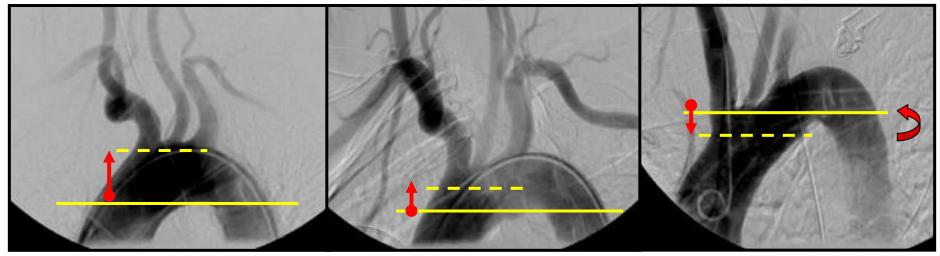

JR **Berenstein** AR mod.

Long sheath Guiding cath.

Simmons AR mod. **Hockey-stick** IM

Long sheath Guiding cath.

Simmons Hockey-stick IM

Guiding cath.



Long sheath

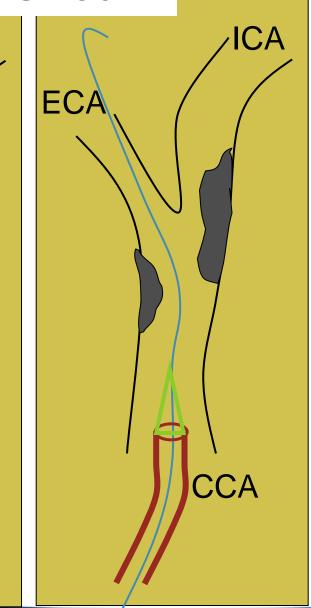

Advancement of sheath on 0.035"support wire positioned in the ECA

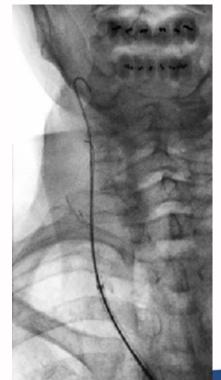





CCA

ECA

CCA engagement using 4-5 F diagnostic catheters and soft 0.035 J-tip hydrophyllic wires (terumo)

"Push and Pull" Technique

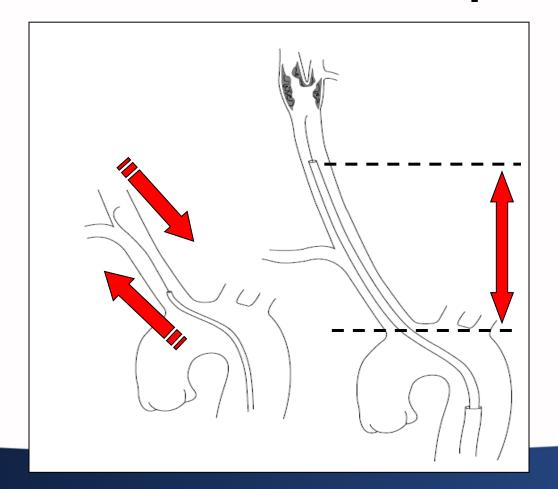





'Telescopic technique' (1)

For delicate arch-CCA transition or disease/absence of bifurcation

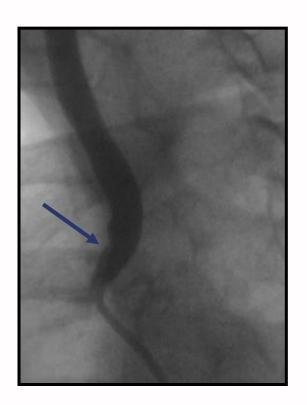

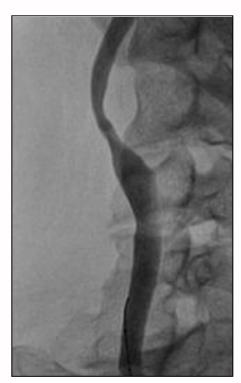



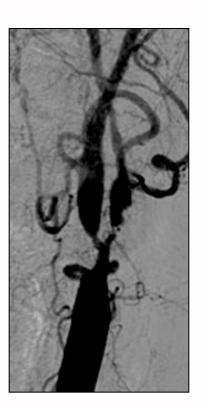







'Telescopic technique' (2)

Not necessary to touch bifurcation

Terumo Hydrophilic

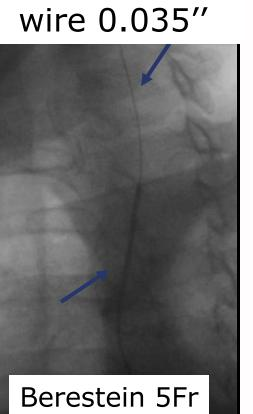

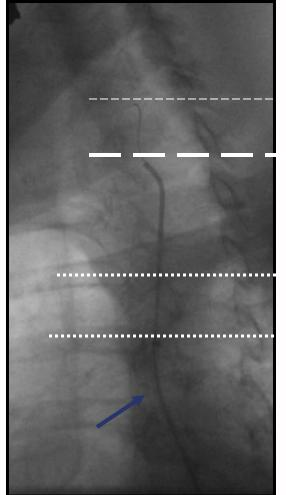

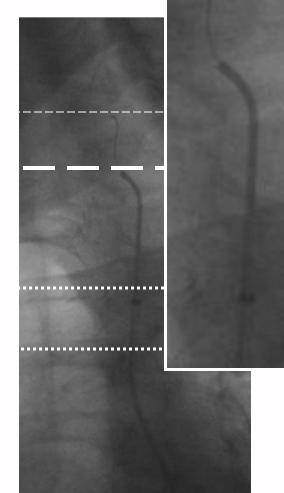

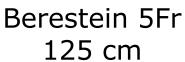

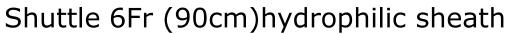

Long sheath technique

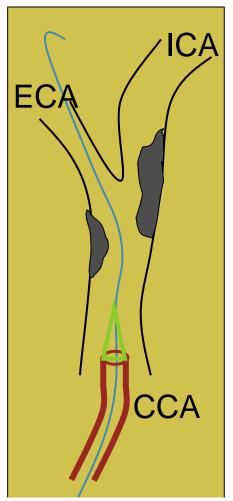



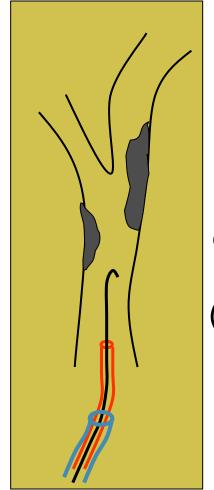

Requires 125cm, 5F, diagnostic catheters (JR4, Vert, ..)

VS

telescope





Difficult access

Guiding Catheters (7-8 Fr)

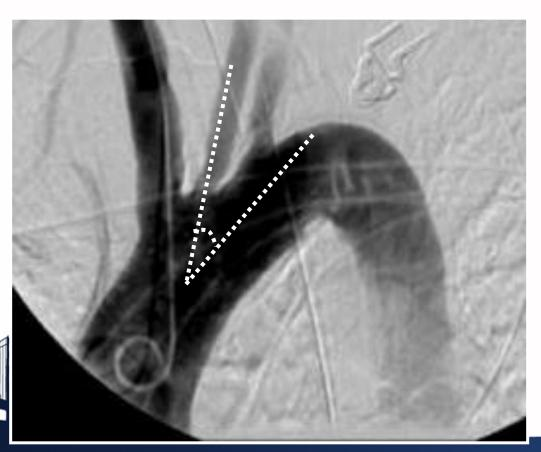

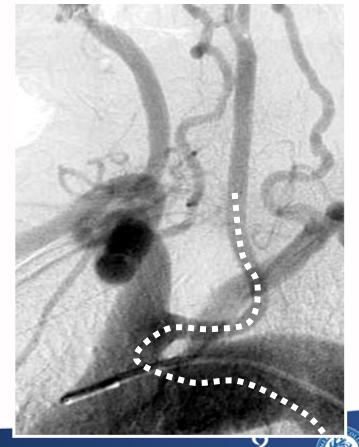

Guiding catheters parked in the aorta

Internal Mammary

Hockey Stick

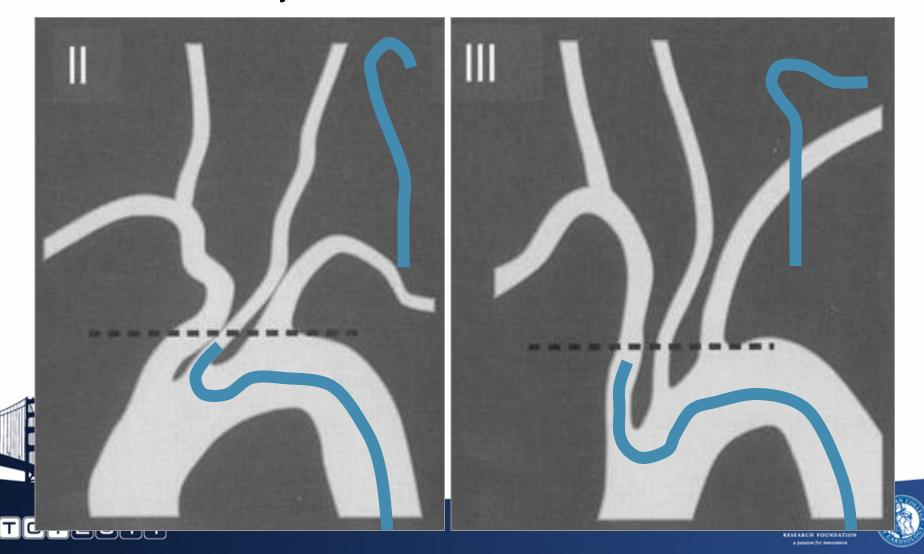

No touch technique

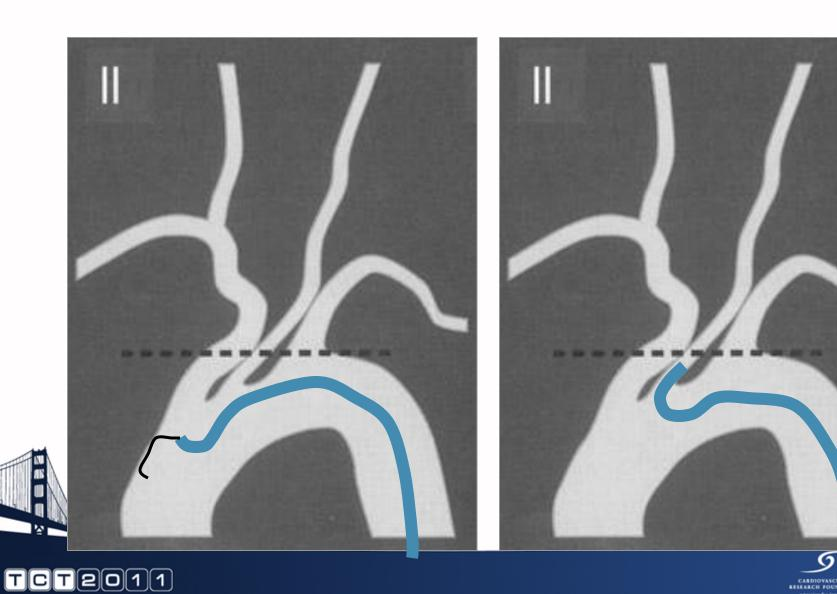

How to reach... with Guiding catheters



Vitek



Amplatz



Simmons









8 F guiding cath: Parked in the arch, don't advance into CCA

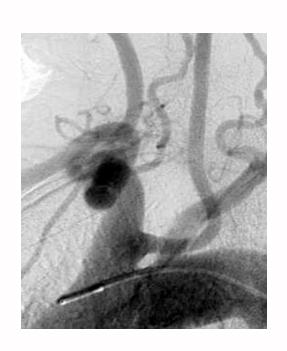

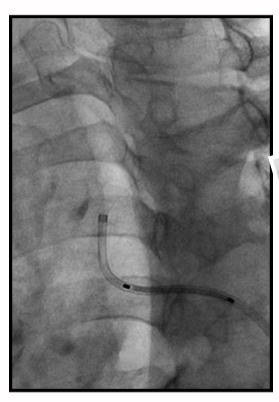



Pro: quick and easy

Con: 8F, not so much support, arch manipulation





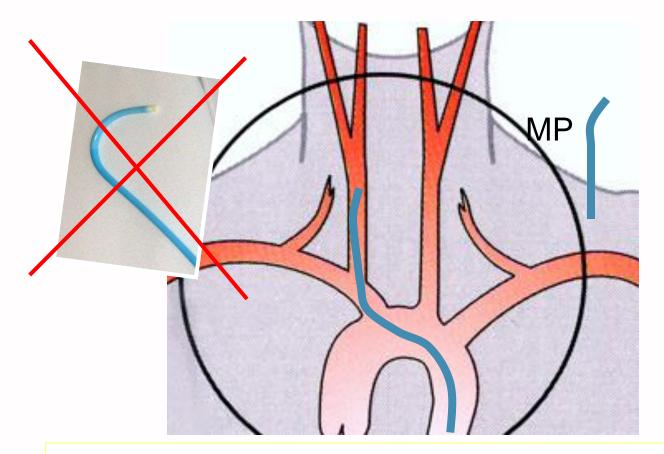

I discourage deep engagement of guiding catheters

if you want deep engagement use very, very soft tip catheters







Special soft, small curve 7-8 F guiding catheters + telescope

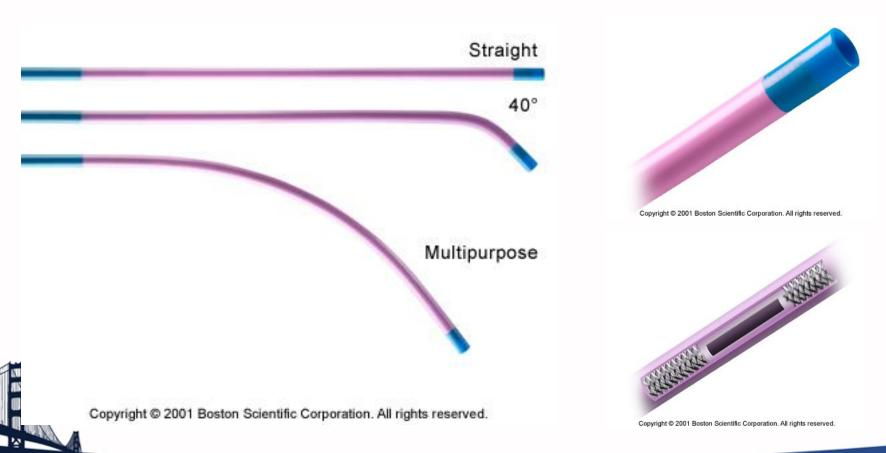



Simple Trick to increase guiding catheter support. "buddy wire" in the external carotid artery

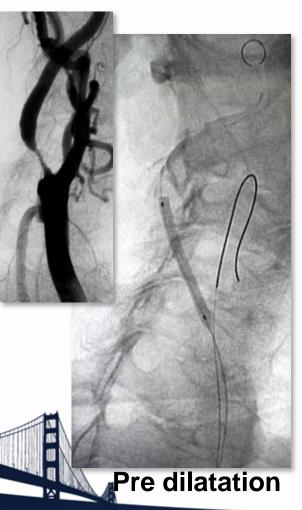

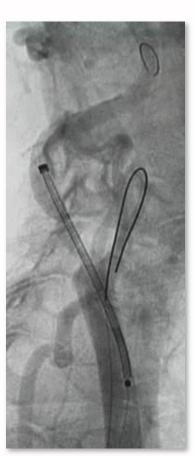

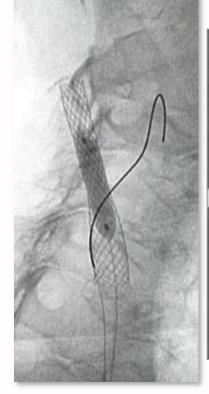

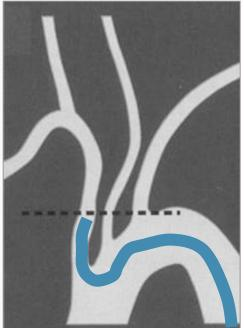

Stenting

Post dilatation





Buddy wire

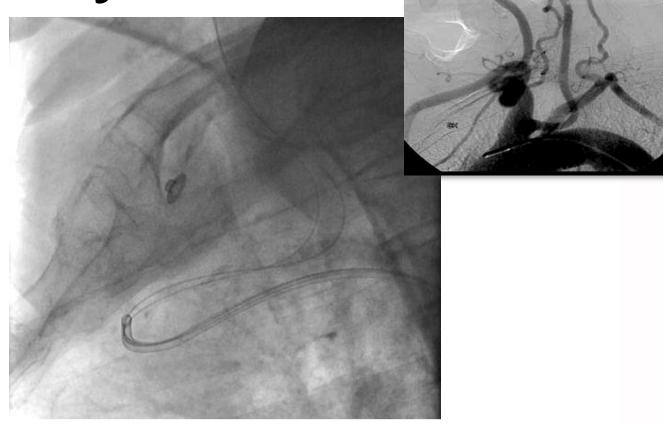



- 0.014" support wire positioned before protection system wire





"Buddy-wire" in ICA; 8F hockey stick in anonymous trunk

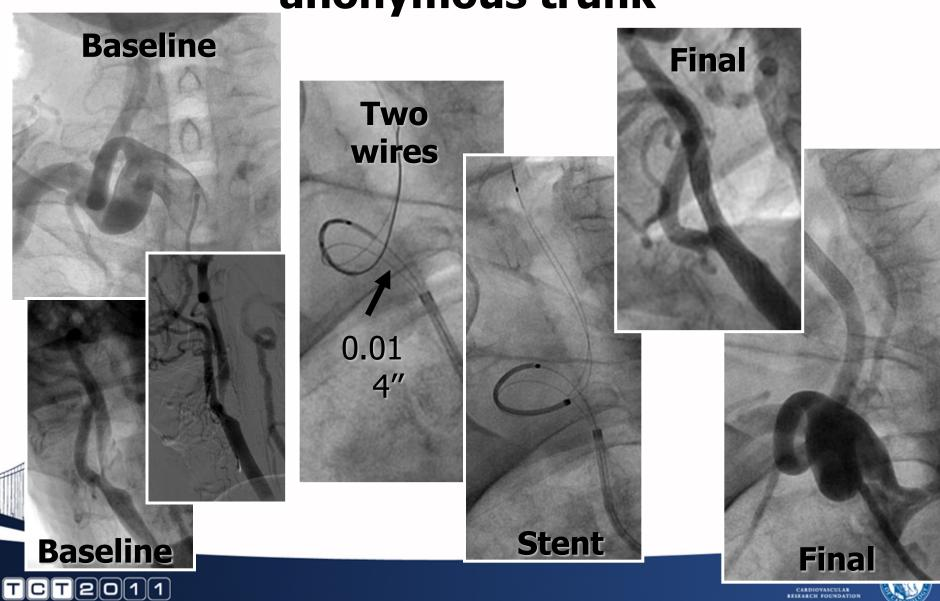

CCA engagement

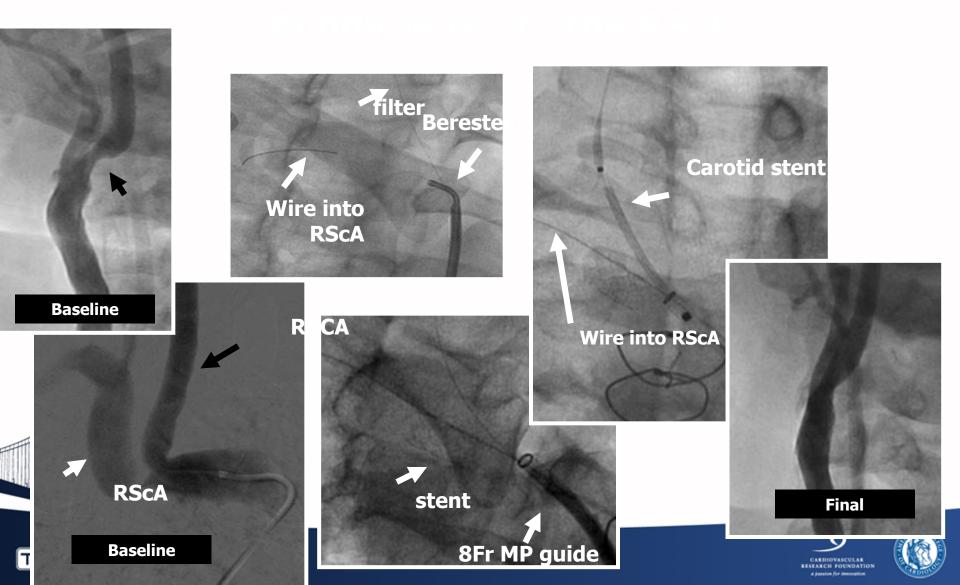

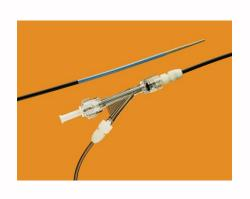

Long sheaths vs guiding catheters



	Long sheath	Guide cath
diameter	6 F	7-8 F
stability	++	0
Ease of use; speed	0	+
Arch manipulation	++	0
Difficult access	0	++





New tools maybe very helpful

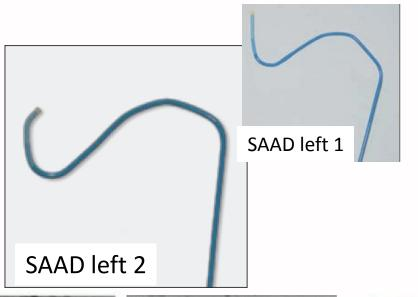



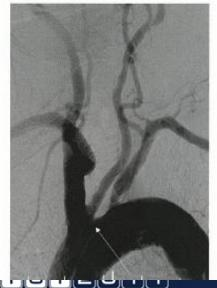

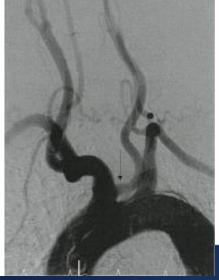

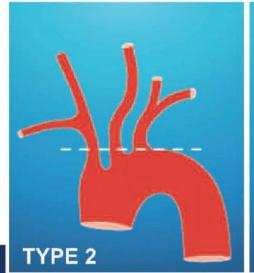



Cordis

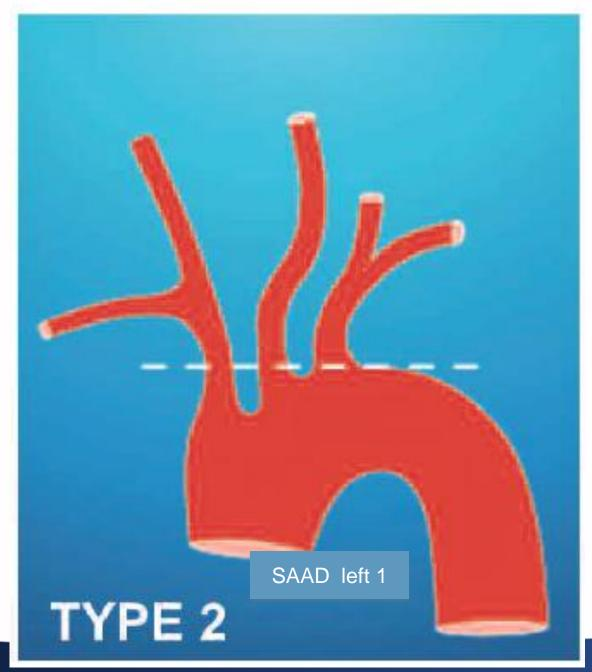









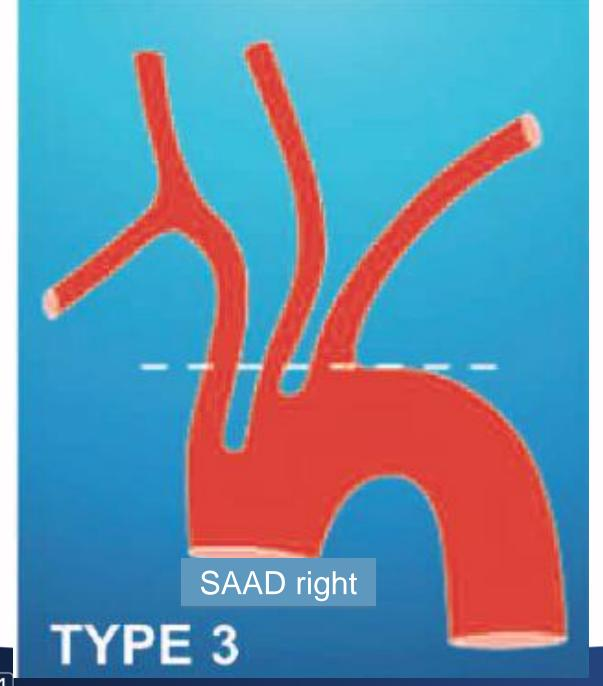







Position in arch on both wires

Canulate CCA/BET

Wire CCA with first soft and then support wires

Advance on both wires

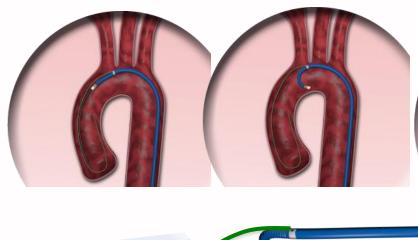

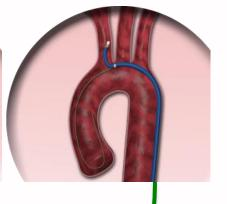

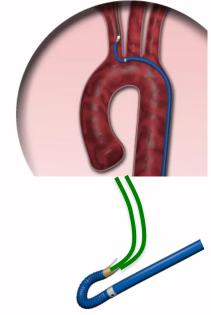

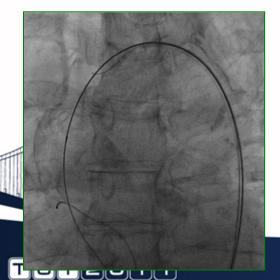

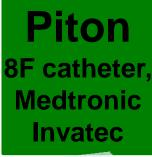



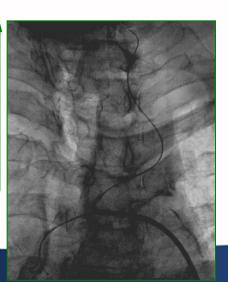

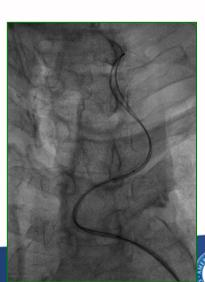

From difficult to impossible



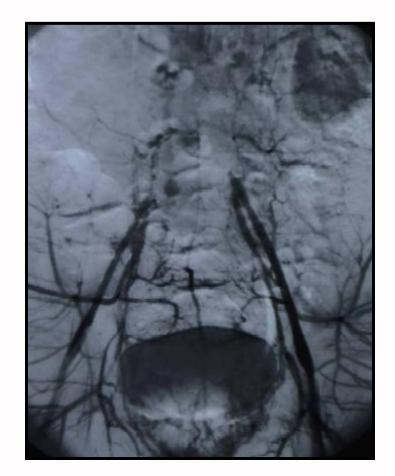





Brachial/radial approach

"Right to Left approach"

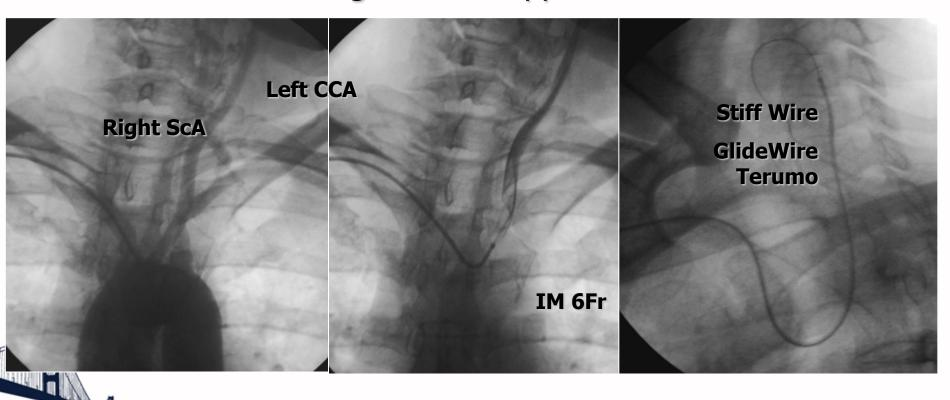



Brachial Approach

"Left to Right approach"

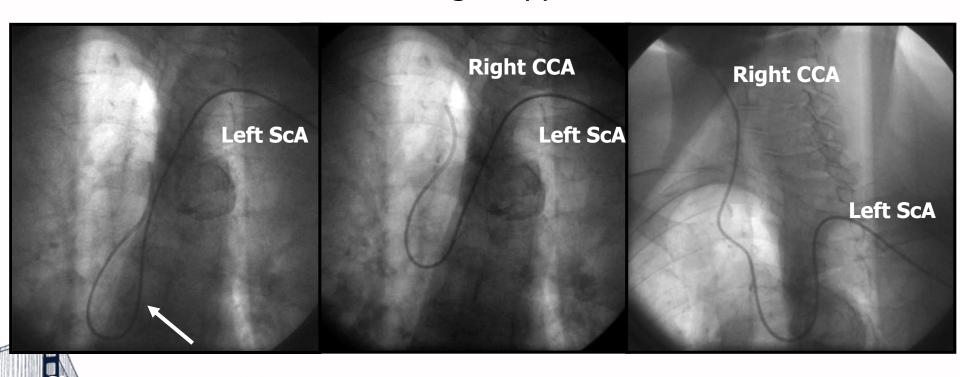





CCA access complications







"Proximal site" Complications

Dissection of the CCA

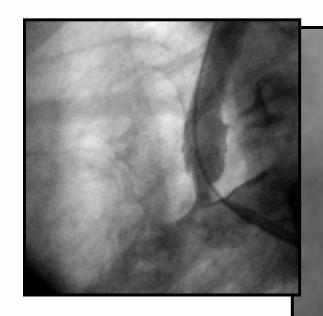

8Fr HS guide

Atheromatous origin of the CCA





"Proximal site" Complications - Handling-

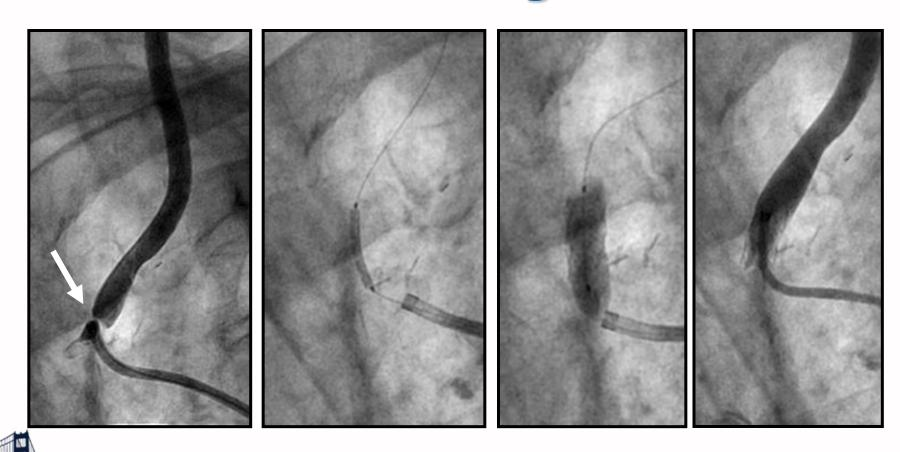

Treatment of iatrogenic dissection of the LCCA with stenting





Conclusions: From easy to complex







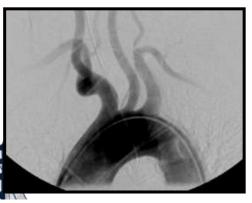

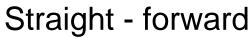

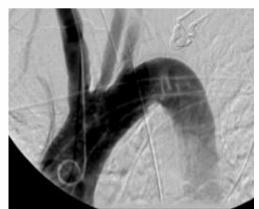

difficult

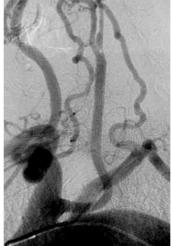

complex







..... all roads lead to Rome









