IVUS Assessment of Late Complications: Malapposition, Stent Fracture, and Aneurysm Formation

Gary S. Mintz, MD Cardiovascular Research Foundation







Disclosure Statement of Financial Interest

Within the past 12 months, I have had a financial interest/arrangement or affiliation with the organization(s) listed below.

Affiliation/Financial Relationship

- Grant/Research Support
- Grant/Research Support
- Consulting Fees/Honoraria

Company

- Volcano
- BostonScientific
- Volcano
- BostonScientific
- Terumo
- Prescient
- LightLab



Two Cases of Very Late Stent Thrombosis after DES Implantation

- LSM @ 6 months occurred in 10/195 (5.1%) lesions overall
 - 7/175 sirolimus-eluting stents
 - 3/20 paclitaxel-eluting stents
- Subsequent follow-up of 19±9 months
- Two patients developed late stent thrombosis (331 and 1152 days). These patients had a 20% (50mm³) and a 39% (135mm³) increase in EEM volume and, presumably, severe LSM

COLUMBIA UNIVERSITY MEDICAL CENTER NewYork-Presbyterian The University Hospital of Columbia and Col

CARDIOVASCULAR RESEARC

(Siquiera et al. J Am Coll Cardiol 2006;47:365A) (Feres et al. Cath Cardiovasc Intervent 2006;68:83-8) (Siquiera et al. Eur Heart J 2007;28:1304-9)



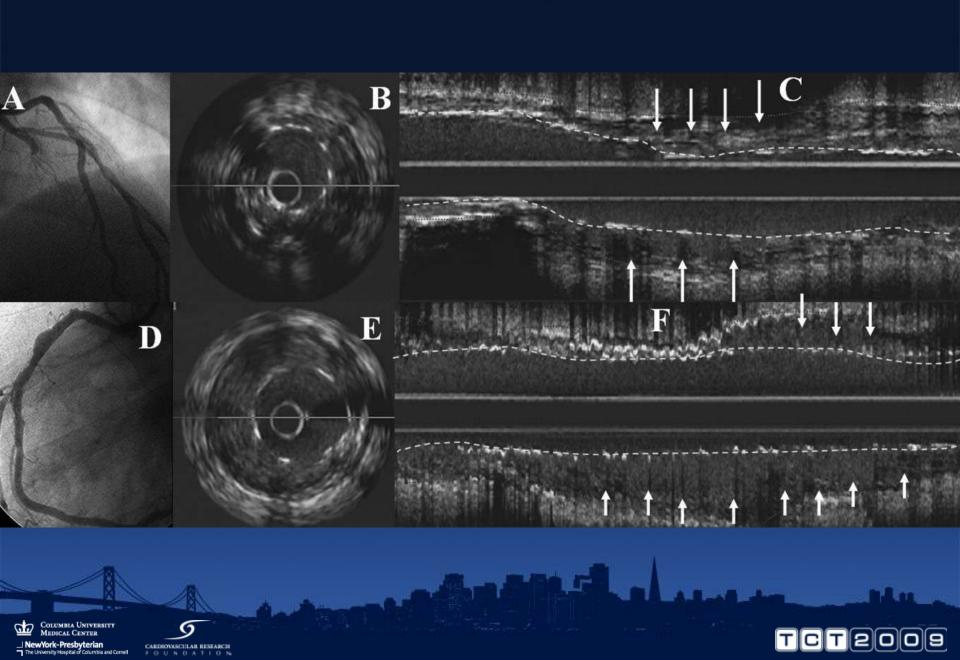

IVUS Predictors of Very Late (>12 months) DES Thrombosis

| | Very Late ST | Controls | Р | |
|--------------------|--------------|----------|--------|--|
| Ν | 13 | 144 | | |
| ACS | 69% | 50% | NS | |
| Diabetes | 0 | 18% | 0.13 | |
| Lesion length (mm) | 23.9±16.0 | 13.3±7.9 | <0.001 | |
| Stent length (mm) | 34.6±22.4 | 18.6±9.5 | <0.001 | |
| Stent overlap | 39% | 8% | <0.001 | |

COLUMBIA UNIVERSITY MEDICAL CENTER NewYork-Presbyterian The University Hospital of Columbia and G

CARDIOVASCULAR RESEARCH

(Cook et al. Circulation 2007;115:2426-34)

009

2

TC

IVUS Predictors of Very Late DES Thrombosis

Late DES Thrombosis (n=13)
 Controls (n=175)

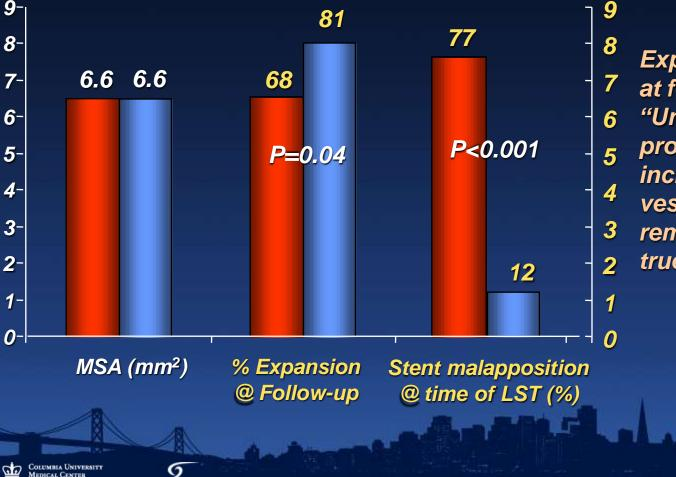

NewYork-Presbyterian

CARDIOWASCULAR RESEARCH

Expansion was assessed at follow-up. "Underexpansion" probably represented an increase in reference vessel size (positive remodeling) rather than true underexpansion.

(Cook et al. Circulation 2007;115:2426-34)



Meta-Analysis of Late Stent Malapposition (LSM) Frequency

- 17 studies with 4648 patients
 - 2453 BMS and 2195 DES
 - 4 SES, 4 PES, 1 EES, 2 ZES, 3 DES vs DES, and 3 BMS only
- LSM more common in DES than BMS
 - OR=2.5, p=0.02 when both RCT and observational studies were included
 - OR=4.4, p=0.002 when only RCT were included
 SES > PES > ZES > EES

COLUMBIA UNIVERSITY MEDICAL CENTER NewYork-Presbyterian The University Hospital of Columbia and Col

CARDIONASCULAR RESEARCE

(Hassan et al. Eur Heart J, in press)



Meta-Analysis of Very Late ST in LSM

- 5 studies with 2080 patients
 - 228 LSM and 1852 no LSM
 - 3 Late ST (<12 mos), none in LSM</p>
 - 6 Very late ST (>12 mos), 4 in LSM
- Risk of very late ST was higher in LSM patients (OR=6.5, p=0.02).
- Based on the expected numbers of very late ST, 3 of 5 studies favored the relationship between LSM and very late ST.



(Hassan et al. Eur Heart J, in press)



LSM in acute myocardial infarction

| | Mission (AMI) | | HORIZONS (AMI) | |
|-----------------------------------|---------------|-------|----------------|-------|
| | SES | BMS | TAXUS | BMS |
| Any malapposition at follow-up | 37.5% | 12.5% | 46.3% | 29.0% |
| Late acquired stent malapposition | 25.0% | 5.0% | 30.8% | 8.1% |

Frequency of late acquired stent malapposition in BMS presumably related to thrombus dissolution Increased frequency of late acquired stent malapposition in DES vs BMS related to positive remodeling (77% of DES with LSM)





(van der Hoeven et al. J Am Coll Cardiol 2008;51:618-26) (Maehara et al, Circulation, in press)



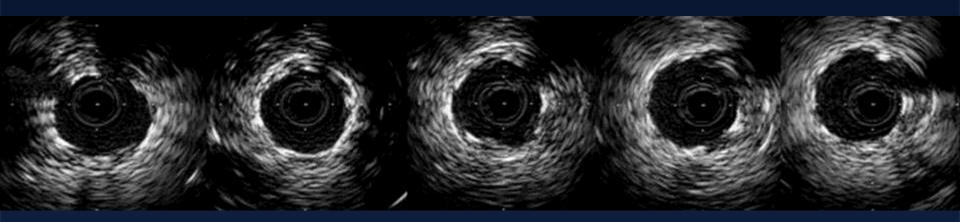

10.0mm

•

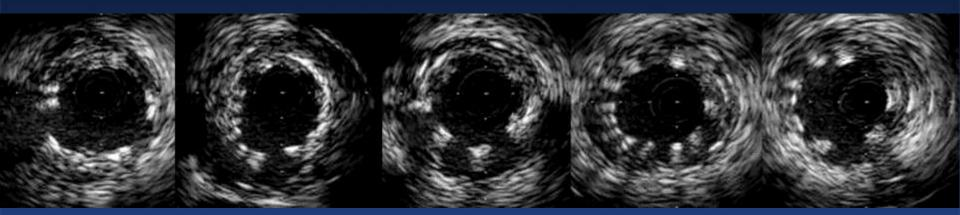







-

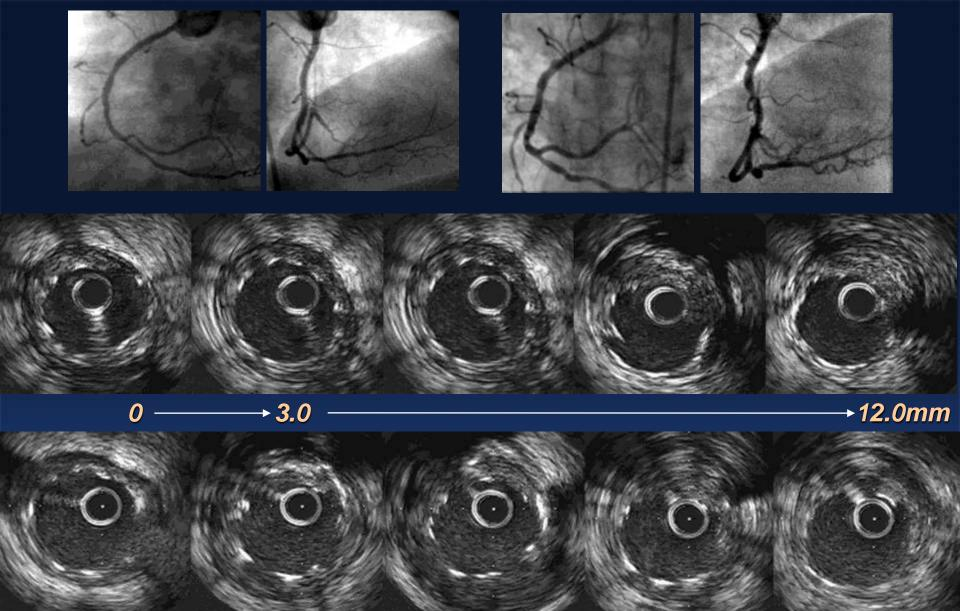







LSM CSA (mm²)

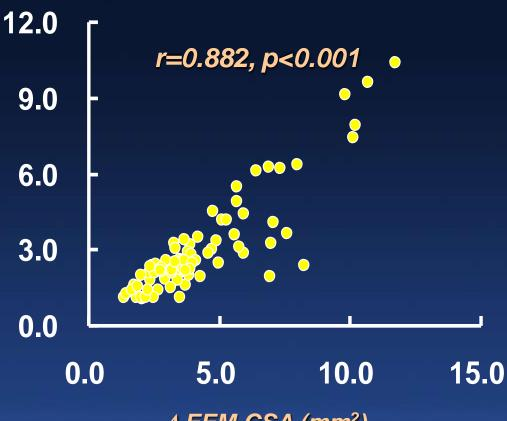

Remodeling

 Increased EEM area greater than the increase in plaque area or in the absence of an increase in plaque

Т

0 9

Thrombus dissolution

△ EEM CSA (mm²)

COLUMBIA UNIVERSITY MEDICAL CENTER NewYork-Presbyterian The University Hospital of Columbia and Com

CARDIONASCULAR RESEARCH

(Ako et al. J Am Coll Cardiol 2005;46:1002-5) (Hong et al. Circulation 2006;113:414-9)

Serial (post-stenting and 6-month and 2-year follow-up) IVUS analysis of LSM at Asan Medical Center

- Among 250 patients with complete serial IVUS data, LSM was identified at 6 months in 19 (7.6%). An additional 23 LSM were identified at 2 years. Because no LSM resolved between 6 months and 2 years, the LSM at 2 years was 12.8%.
- LSM noted at 6 months continued to increase from 6 months to 2 years and correlated to the ongoing increases in EEM.

COLUMBIA UNIVERSITY MEDICAL CENTER NewYork-Presbyterian The University Hospital of Columbia and Co

CARDIOVASCULAR RESEARC

(Kang et al. unpublished)



| | # (%) in IVUS substudy | % With LSM | LSM | Events |
|-------------------|------------------------------|---|--|-----------|
| CYPHER | | | | |
| RAVEL | 48 (40%) | 21% @ follow-up | 3mm² (mean area) | 0 |
| SIRIUS | 80 (15%) | 7.5% persistent 8.7% late acquired | 0.4±0.1mm (max depth) 0.7±0.3mm (max depth) | 0 |
| TAXUS | (85%) | | | |
| II-MR | 116 | 0% persistent 9.5% late acquired | - 3.4±2.6mm² (max area) | 0 |
| II-SR | 113 | 4.4% persistent 8.0% late acquired | - 5.1±1.8mm² (max area) | 0 |
| IV,V, and VI | (20%) | | | |
| MR | 78 | 10.3% persistent 16.7% late acquired | | 0 |
| SR | 209 | 2.5% persistent 5.3% late acquired | | 0 |
| AMC Experience | 705 | 12.1% late acquired | 3.0±1.9mm² (max area) | 0 T200 |

Quantification of LSM in Patients with Very Late DES Thrombosis

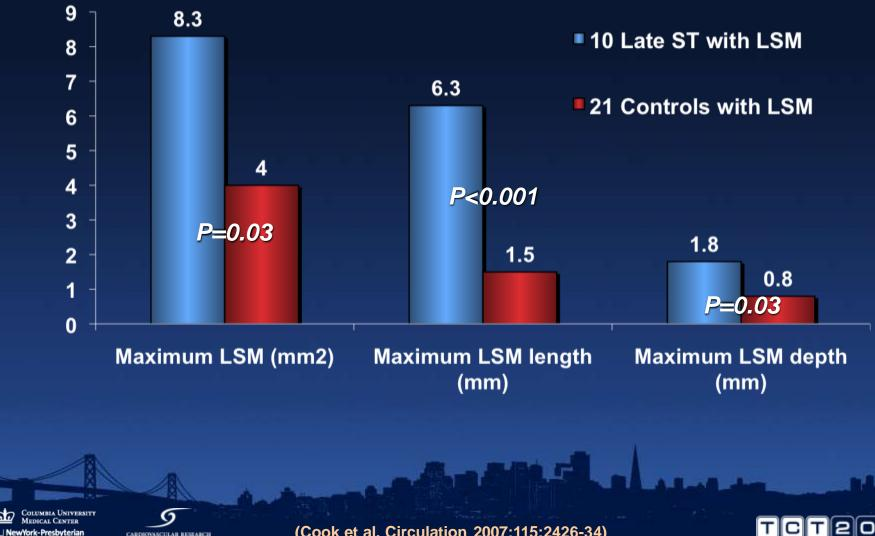

0 9

(Cook et al. Circulation 2007;115:2426-34) CARDIOWASCULAR RESEARCH

Coronary Aneurysm Formation

- Coronary aneurysms developed in 15/1,197 (1.25%) consecutive pts with late angiographic follow-up after DES implantation.
 - Coronary aneurysms were more frequently implanted during acute myocardial infarction and use of longer stents.
 - On IVUS, LSM area measured 12.1±8.6mm².
 - Two patients presented with acute myocardial infarction secondary to DES thrombosis, and 4 additional patients presented with unstable angina and underwent repeat PCI with a significant reduction in LSM area (11.6±3mm² to 5.5±0.6mm², p<0.05).
 - Dual antiplatelet therapy was recommended in the remaining 9 patients who were asymptomatic at CAN diagnosis
- After a mean follow-up of 399±347 days, the 1-year event-free survival was 49±14% and was related to aneurysm size on IVUS. In 2 pts aneurysms disappeared and IVUS showed abluminal thrombosis.

COLUMBIA UNIVERSIT MEDICAL CENTER

(Alfonso et al. J Am Coll Cardiol. 2009;53:2053-60)

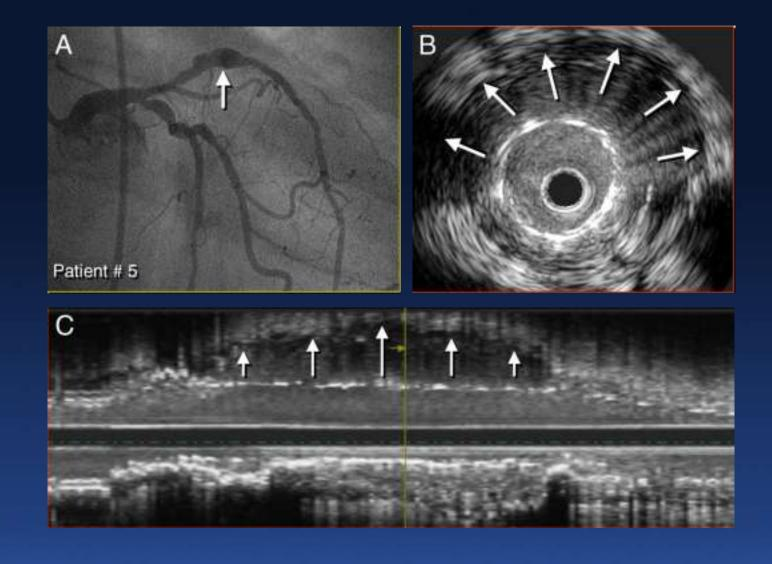

COLUMBIA UNIVERSITY MEDICAL CENTER NewYork-Presbyterian The University Hospital of Columbia and Cornell

CARDIOVASCULAR RESEARCH F O U N D A T I O N (Alfonso et al. J Am Coll Cardiol. 2009;53:2053-60)



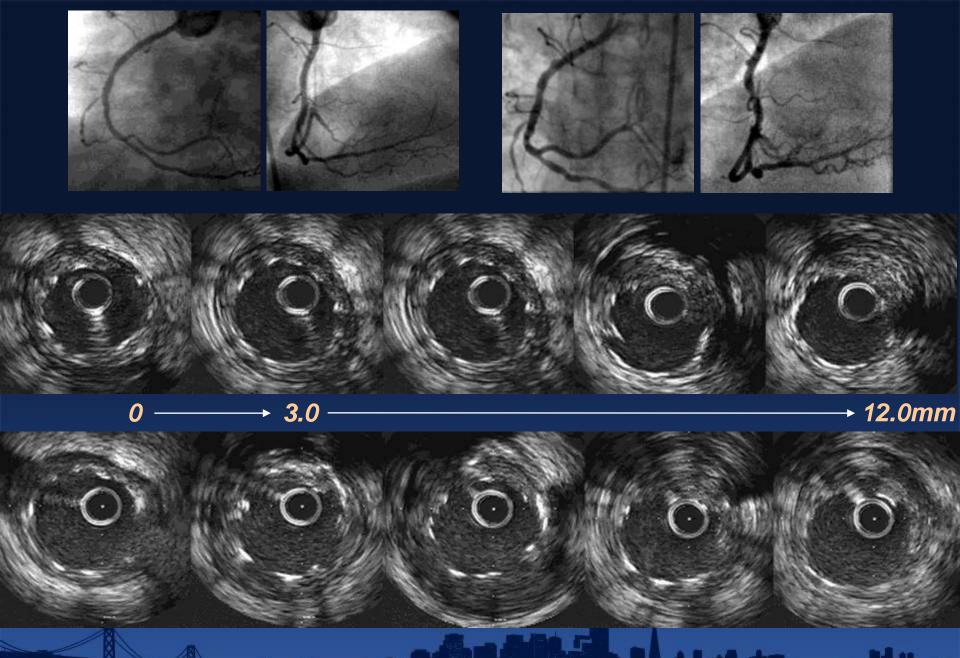







Correlation of IVUS Findings With Aspirates in 28 Pts with Very Late DES Thrombosis

- 28 pts with very late DES ST and 26 controls (7 spontaneous MI, 4 early BMS thrombosis, 5 late BMS thrombosis, and 10 early DES thrombosis).
- LSM was present in 73% of very late DES ST segments. Maximal LSM area measured 6.2±2.4mm², and length measured 9.4±9.5mm. LSM area exceeded 5.0mm² in 5 of 8 segments (63%)
- LSM area was associated with total eosinophil count (p=0.008)

| | WBCs | p-ANOVA | Eosinophils | P-ANOVA | |
|------------------|---------|---------|-------------|---------|--|
| Spontaneous MI | 291±94 | | 7±10 | | |
| Early ST-BMS | 146±117 | 0.0001 | 1±1 | 0.038 | |
| Early ST-DES | 73±117 | 0.0001 | 1±2 | 0.030 | |
| Very late ST-BMS | 84±50 | | 2±3 | | |
| Very late ST-DES | 283±149 | | 20±24 | | |

COLUMBIA UNIVERSITY MEDICAL CENTER

CARDIOVASCULAR RESEARCH

(Cook et al. Circulation 2009;120:391-9)

"We have shown that in humans delayed healing is common with current DES and that in those that thrombose, other factors, such as hypersensitivity reaction, bifurcating and ostial stenting, penetration of a necrotic core, stent malapposition, and restenosis, may also be important predictors of thrombosis."

COLUMBIA UNIVERSITY MEDICAL CENTER



(Luscher et al. Circulation 2007;115:1051-8)



IVUS Classification of stent fractures

Complete fracture



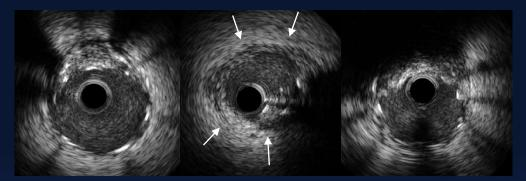

Partial fracture

Absence of strut > 120° (Max angle in control 65±12°)



Mal-alignment

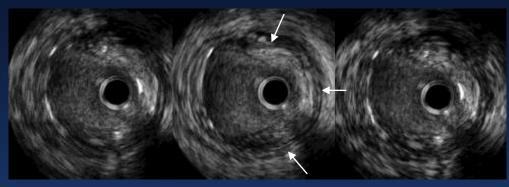

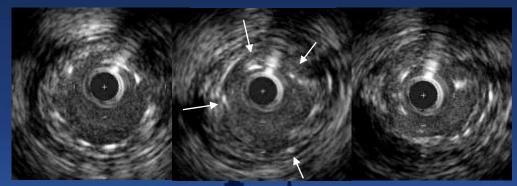





Comparing PES vs SES fractures

- Similar frequency of complete stent fracture (17% vs. 21%)
- Better angiographic detection (110% vs. 71%)
- Similar frequency of fracture adjacent to calcified plaque or stent metal overlap (86% vs. 100%)
- Similar stent lengths (45.2mm vs. 39.3mm)
- More frequent complete malalignment of proximal and distal fragments in PES-strut fractures compared to SES fractures (83% vs. 7%)

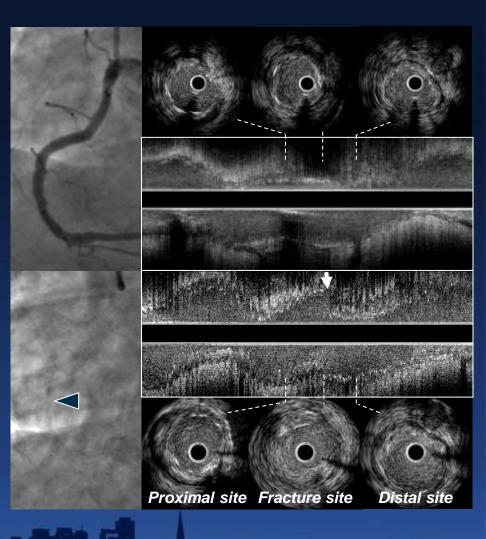

COLUMBIA UNIVERSITY MEDICAL CENTER INewYork-Presbyterian The University Hospital of Columbia and Co

ARDIOVASCULAR RESELARC

(Doi et al. unpublished)

TCT2009

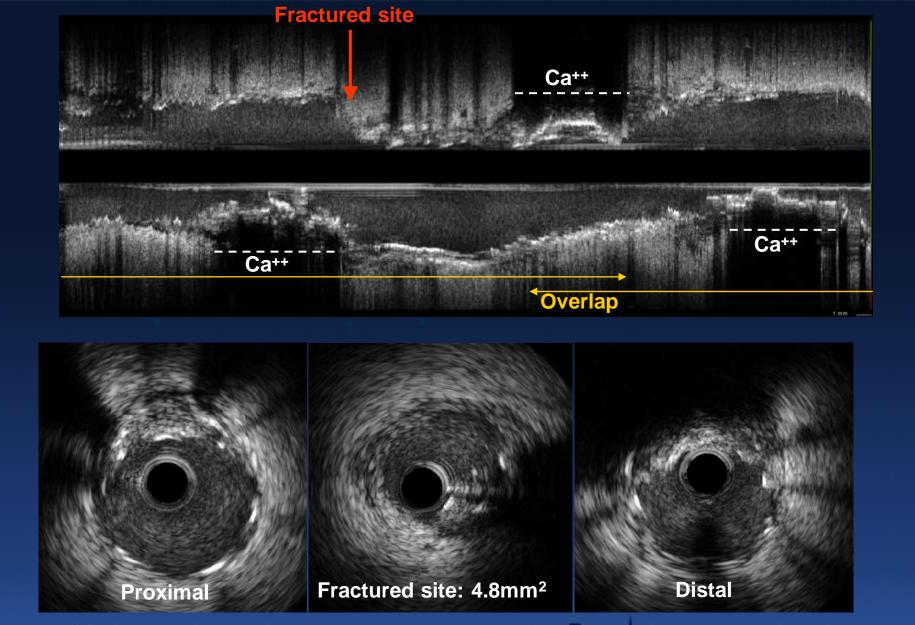

COLUMBIA UNIVERSITY MEDICAL CENTER





Multiple Taxus stent fractures accompanied by malapposition after successful CTO recanalization

• A 50-year-old male with CTO of the proximal RCA

- The guidewire passed through the occluded lesion in the retrograde direction
- PES were successfully implanted (2.75-32, 3.0-32, 3.0-32, and 3.5-28).

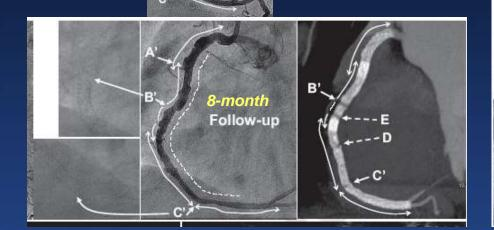

Index

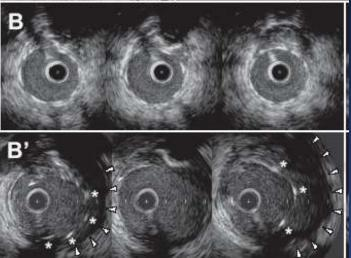

• There were 2 stent fractures (B' and E) identified by Angio, IVUS and MDCT.

COLUMBIA UNIVERSITY MEDICAL CENTER

pre

(Tsujita et al JACC Cardiovasc Interv. 2009;2:156-8)



Three Mechanisms of Stent Fracture

Type I: Stent fracture in lesion with neither aneurysm nor myocardial bridge

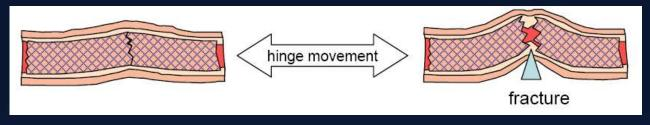

Type II: Stent fracture in an aneurysm with incomplete apposition

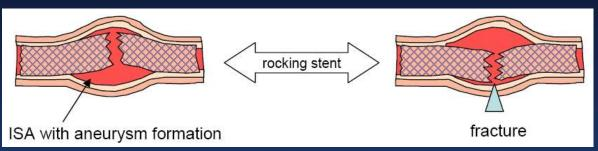

Type III: Stent fracture in a myocardial bridge

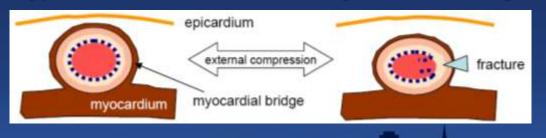

Columbia University Medical Center

CARDIOVASCULAR RESEARCH

Analysis of 20 stent fractures in 17 patients

- 15 stent fractures were detected by angiography and IVUS, and 5 were detected only by IVUS
- 15 stent fractures in 13 patients were associated with in-stent restenosis (all focal); and 2 stent fractures in 2 patients were associated with very late stent thrombosis
- Five stent fractures occurred within a coronary aneurysm accompanied by malapposition despite the absence of a coronary aneurysm at index stenting.
 - Comparing stent fractures associated with an aneurysm to ones that did not occur in association with an aneurysm, complete stent fracture was more frequent (100% vs. 27%, p=0.008), and all presented >1 year after index stenting (vs. 33%, p=0.03).



(Doi et al. Am J Cardiol 2009;103:818-23)

DES after VBT failure for Rx of BMS Restenosis

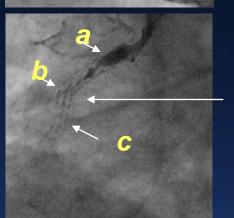

proximal

CARDIOVASCULAR RESEARCH

Columbia University Medical Center

NewYork-Presbyterian
 The University Hospital of Columbia a

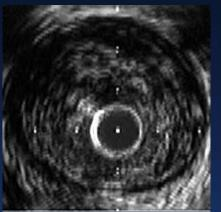

2 years later

TCT2009

IVUS analysis of 23 very late DES thrombosis cases at Asan Medical Center

- LSM was observed in 17 DES patients (73.9%)
- Disease progression with neointimal rupture within the stent was observed in 10 DES patients (43.5%) and reference segment plaque rupture in another 5 DES patients (21.7%)
- Only two very late DES thrombosis patients had neither of these findings



CARDIOVASCULAR RESEAR

(Lee et al. unpublished)



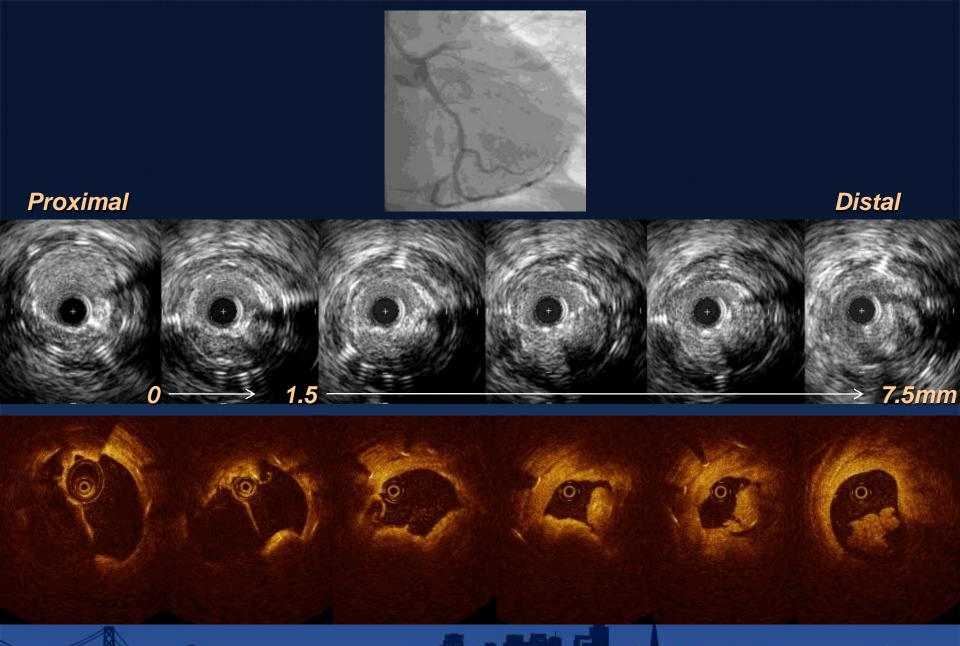

COLUMBIA UNIVERSITY MEDICAL CENTER





Conclusions

- LSM is common, occurring in 10-20% of DES and is higher in Cypher compared to Taxus and BMS
- Positive remodeling continues beyond 6 months to increase the frequency of very late stent malapposition at 2 years vs 6 months
- Routine follow-up detects LSM that is modest in size and has not been associated with very late ST
- The size of LSM that has been reported in cases of very late ST is <u>much larger</u> than detected at routine follow-up.
- Aneurysm formation is an exaggerated form of LSM and is associated with increased vessel wall inflammation, delayed healing, hypersensitivity, inflammation, etc. and, therefore, very late ST
- We postulate that the increased frequency of DES fracture (compared to the rare stent fracture in the equivalent BMS) is partly related to suppression of neointima that helps to stabilize BMS. This would explain the finding that malapposition or aneurysm formation appears to increase the frequency of DES strut fracture by destabilizing the stent structure.
- Although still relatively uncommon, DES fracture is associated with increased restenosis and ST
- Neoatherosclerosis can develop within DES leading to vulnerable plaques, plaque rupture, and thrombosis





