Prevention, Recognition, & Management of Complications of Carotid Interventions Lee R. Guterman PhD MD University at Buffalo State University of New York



Department of Neurosurgery

TOSHIBA STROKE RESEARCH CENTER

I am Very Conflicted

- Participated all carotid stent trials
- Research support all major device companies
- Medical advisor
 - MTI, EKOS
- Niagara Gorge Medical Device LLC
- Primus Medical LLC
- Sapient capital, Pequot capital

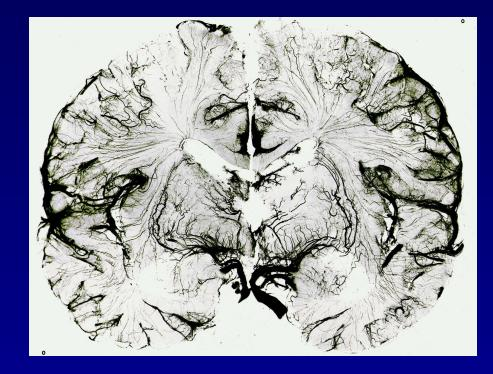

Avoid Complications



Trongsa Dzong Bhutan

Severe Arch Disease Potential for Dissection

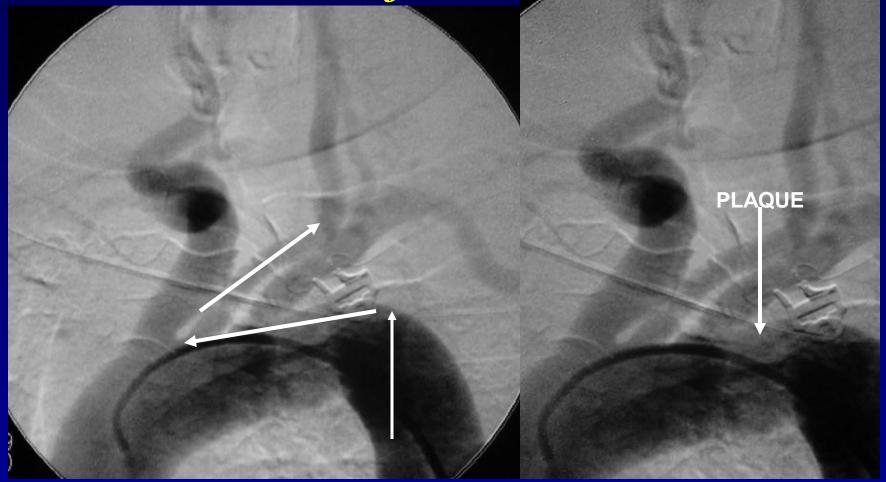

54 yr female nurse presents after cerebral angiogram

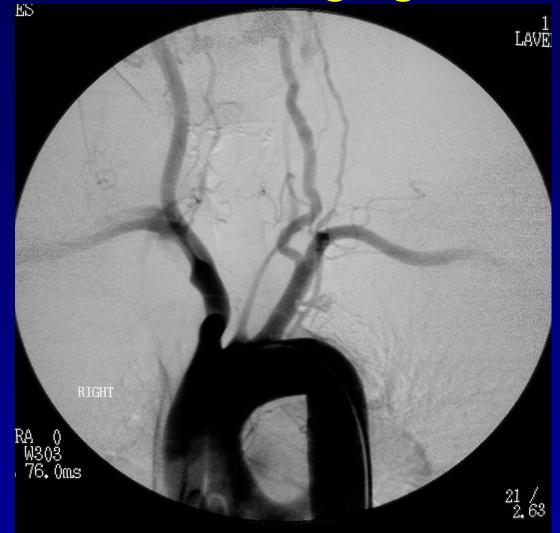

Access Complications

 Common carotid artery dissection during diagnostic angiogram in preparation for CAS

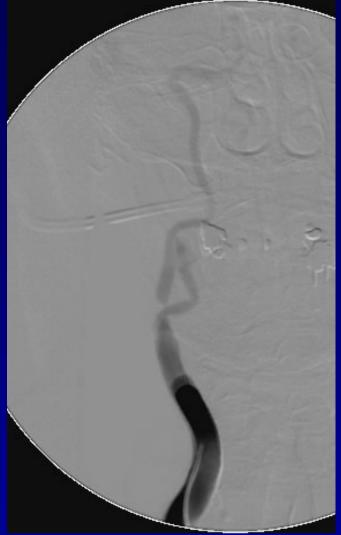

Search For the True Lumen

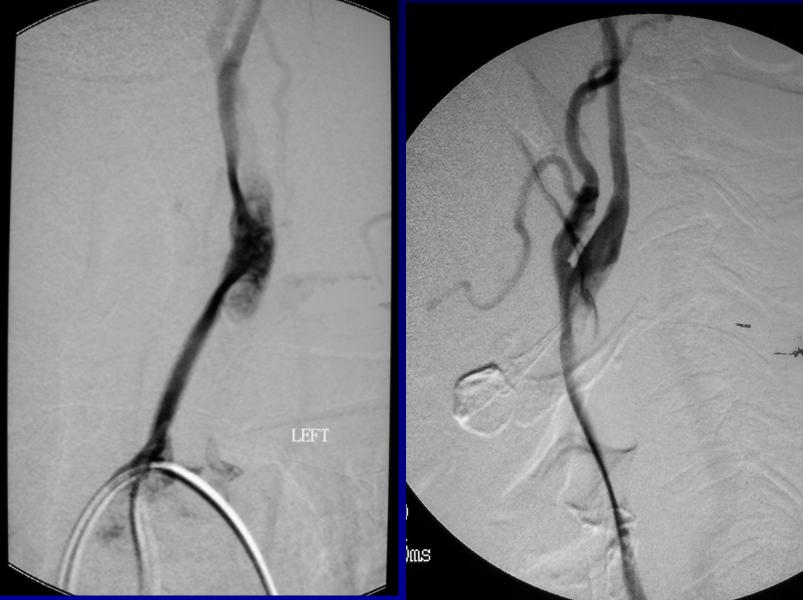

Dissections

- Must find true lumen
- Place microcatheter through the dissection distal into normal vessel and perform angiogram, prove you are in the true lumen
- Tack down flap with stent OR
- If asymptomatic
 - Heparin/coumadin it will heal
- Perfusion study?

Symptomatic Stenosis

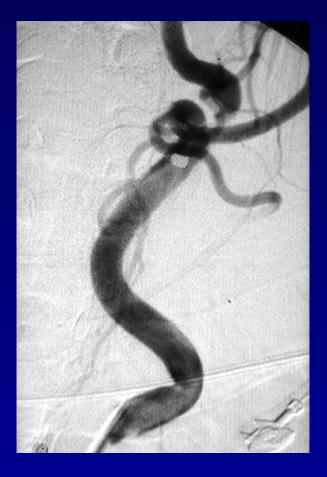

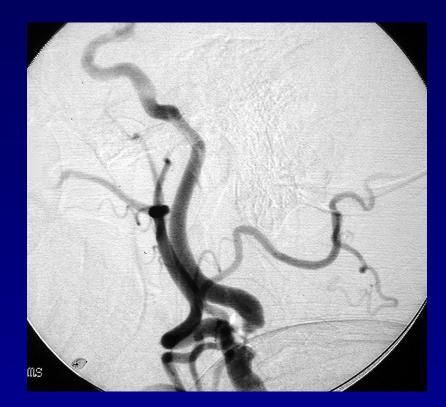

Accunet Filter in ICA

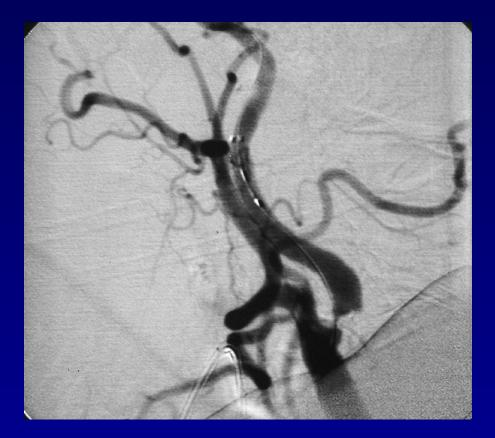

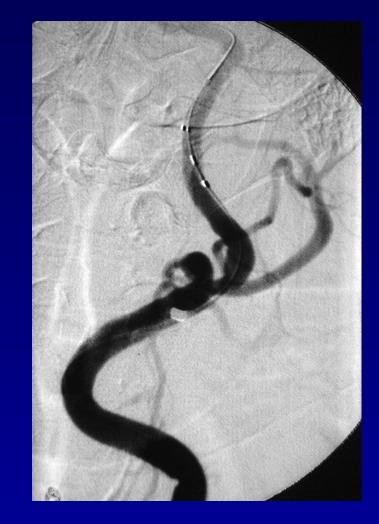

Proximal ICA

- Best way to manage complications
 establish stable purchase with the guide
 - 6 Fr guide catheter
- If filter pulls through
 - Check lesion for dissection
 - Look at intracranial circulation for vessel drop out from emboli
 - Try again

72 yr female hemiplegic cresendo TIAs

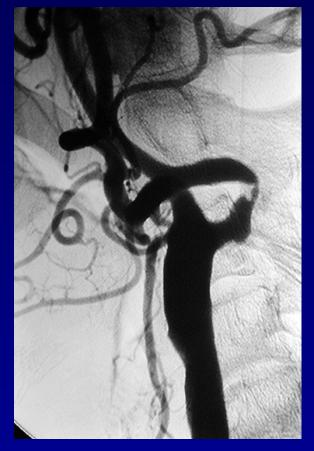

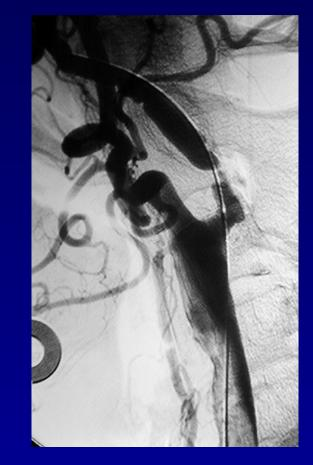

Acute Neurologic Change

- Don't Panic
 - William Osler
- Digital run of the CCA/ICA
- Intracranial DSA
- Examine the Patient
- Identify the cause

FILTER COMPLICATIONS

Full Filters

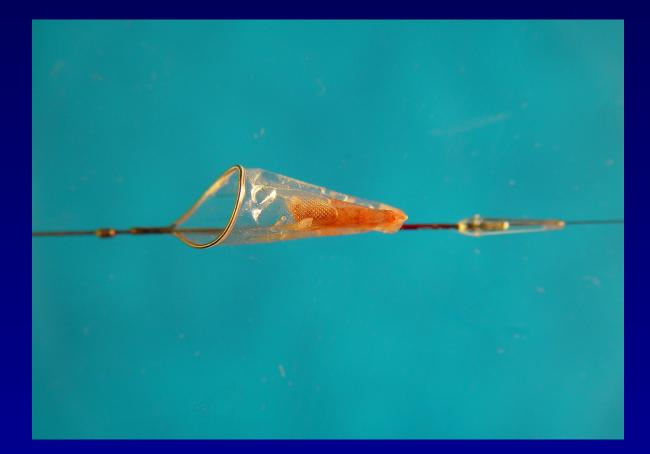

Carotid Occluded after Angioplasty

- Can suck out contents of filter with monorail catheter over wire
- Examine Patient
- Neurologically Stable?
- Finish the case
- Withdraw the filter carefully, don't fully withdraw into the capture sheath

Shearing

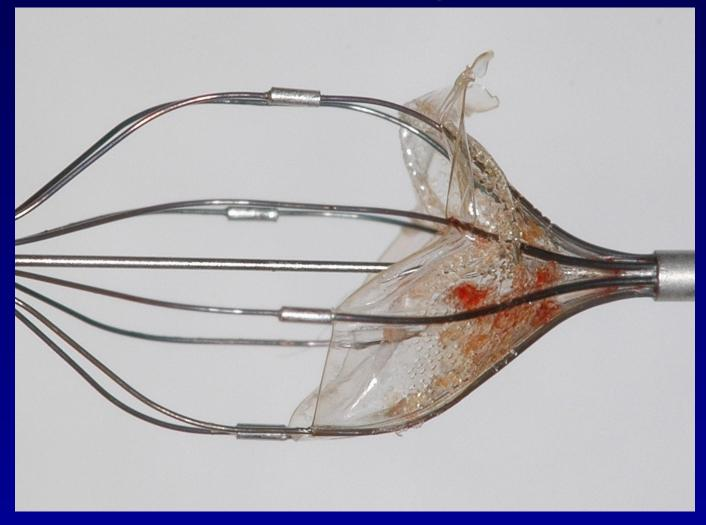

Overflow



ICA with Teeth





87 yr male symptomatic stenosis

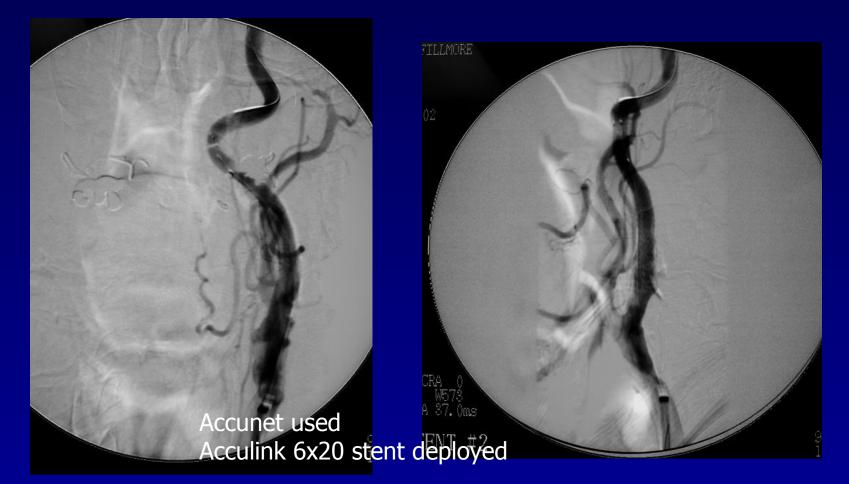

Aphasic/hemiparetic post stent

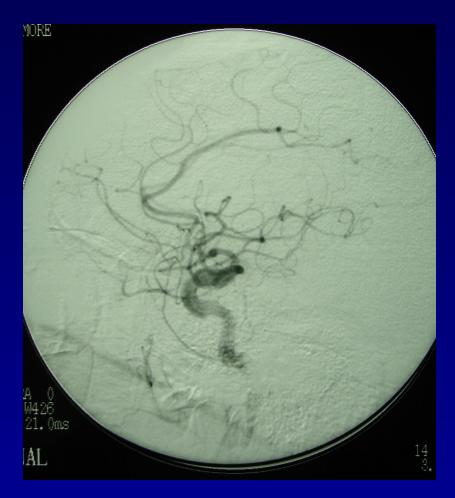

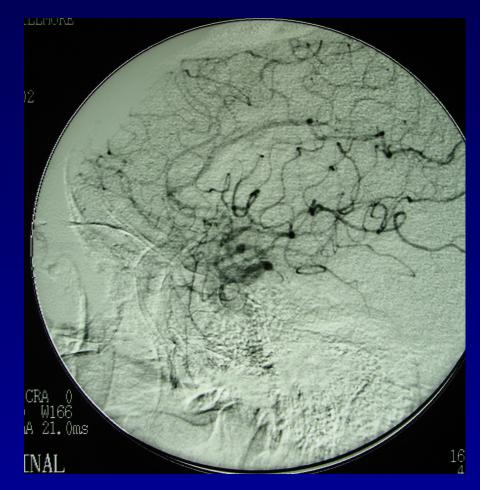

CT perfusion post

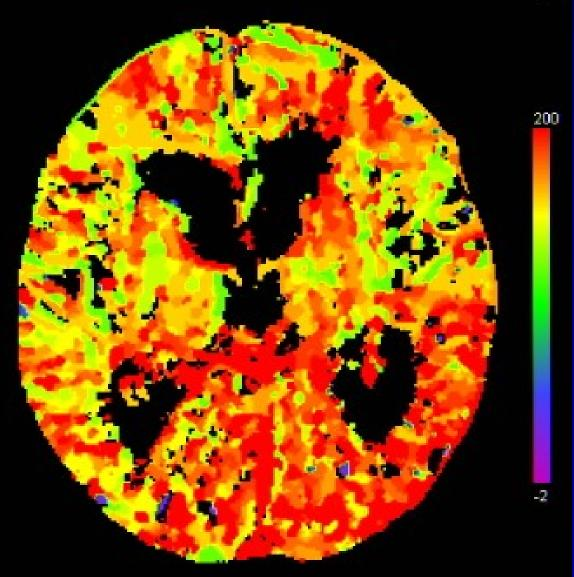

Shower of Emboli Brain Arterioles

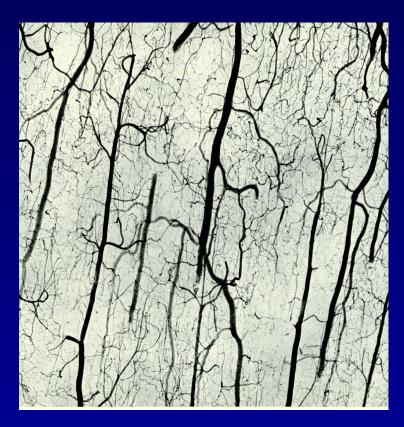

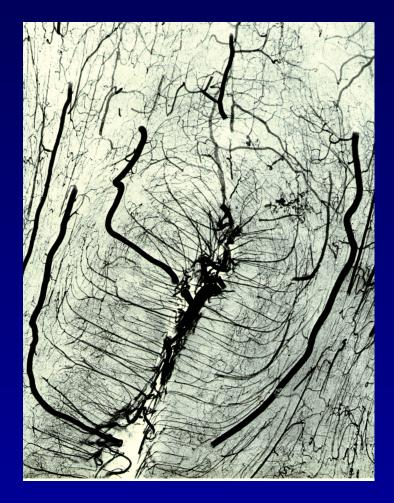

Shower of emboli

- Symptomatic Patient
- Slow flow intracranially
- No obvious vessel occlusion
- Treatment
 - Volume expansion
 - IIb/IIIa Integrilin
- Majority of patients improve 24-48 hrs

CT perfusion POD 4 NIHSS 0

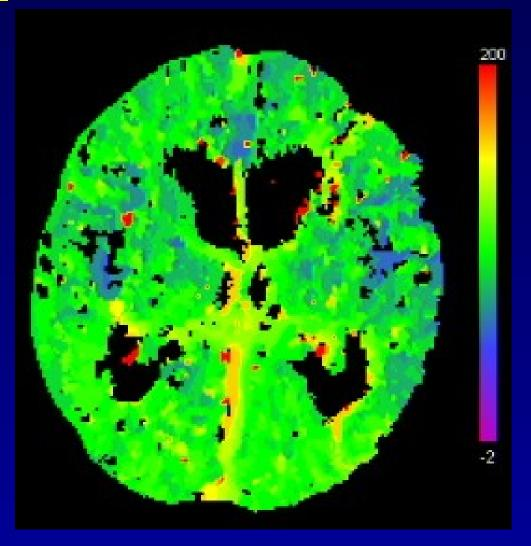

Intracerebral Hemorrhage

- Associated with IIb/IIIa admin to ischemic cerebrovascular bed
- Subacute stent thrombosis
- Shower of emboli
- Acute stroke with clot burden ICA

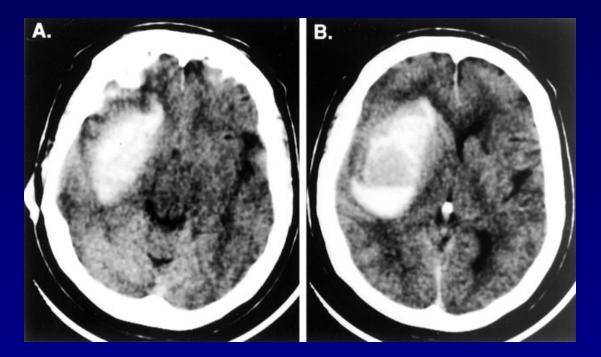

Intracranial Hemorrhage

- Reverse heparin with protamine
- FFP
- Platlets
- Epigen, factor VII
- Evacuation of hematoma
 - Hemicraniectomy vs craniotomy
- Dilantin/mannitol





67 yr female acute hemiplegia

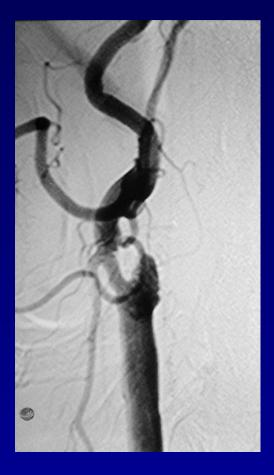

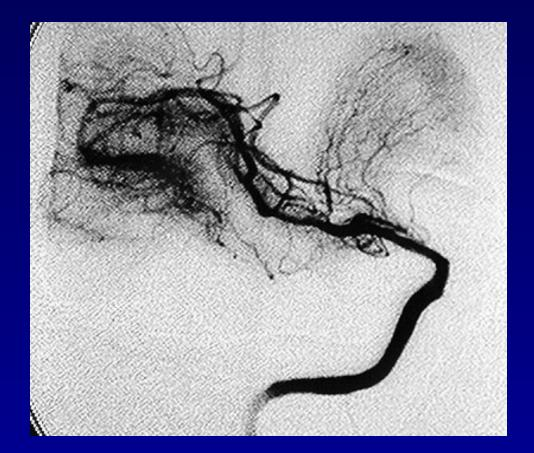

Infection

Left CCA origin stenosis

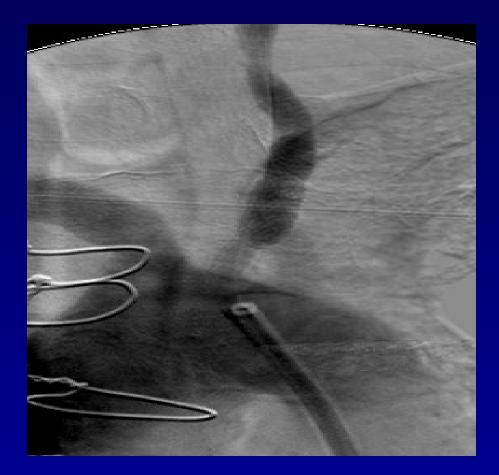

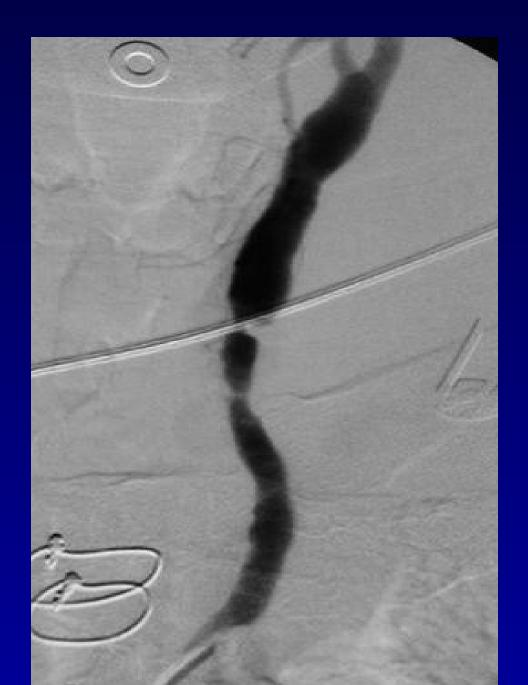

• UTI

- Admitted to rural hospital ICU
- TIA
- Sepsis
- Pseudoaneurysm formation
- Methicillin-resistant *Staphylococcus aureus* infection

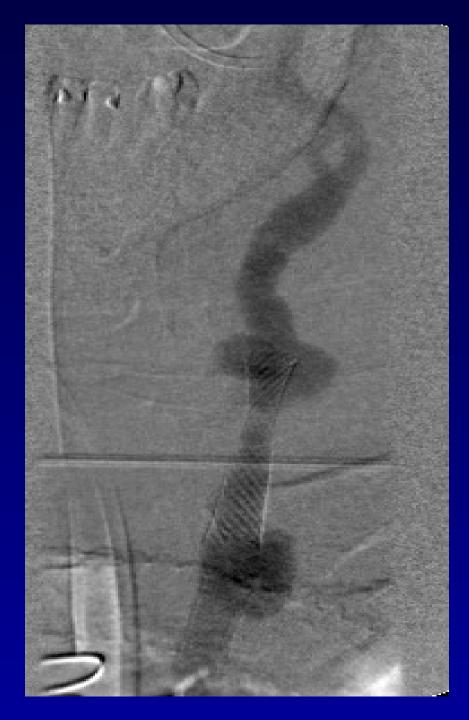

Don't Leave Town

Surgery Consult

- To Or
- Attempted resection carotid to arch
- Able to sacrifice CCA remove stent
- Artery friable
- Stroke, renal failure, dialysis
- Ventilator Dependant
- Death

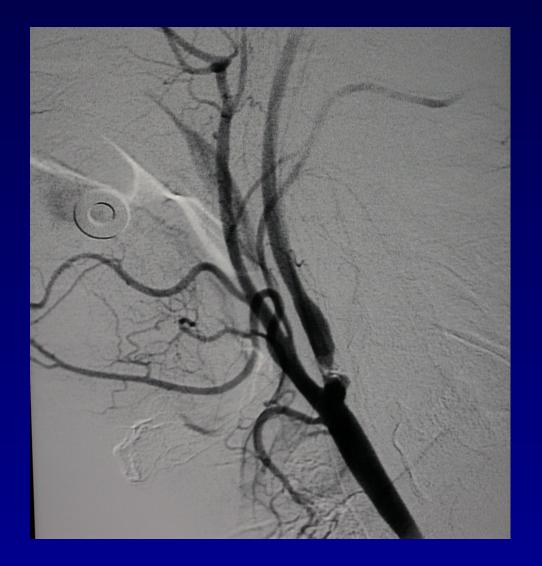

62 yr female Left Hemispheric TIAs **PMHx: HTN,** NIDDM, PVD **PSHx:** Thyroidectomy **Carotid Doppler: PSV 370**

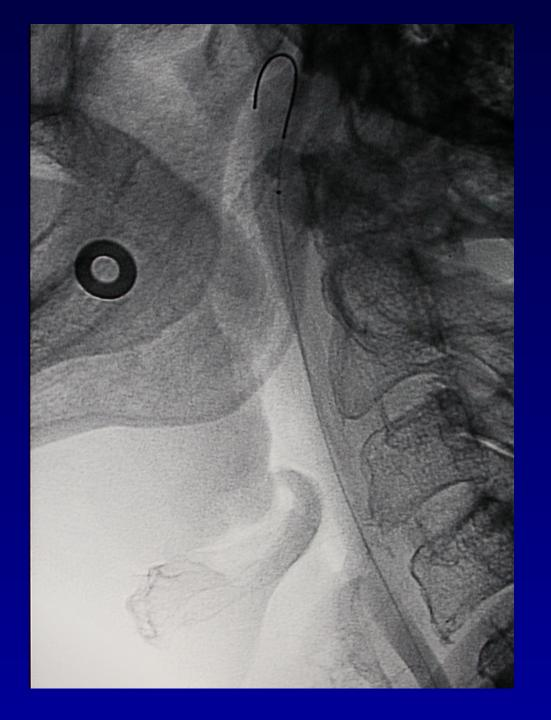

Balloon Wire Distal Protection placed in ICA



DSA with Balloon Inflated

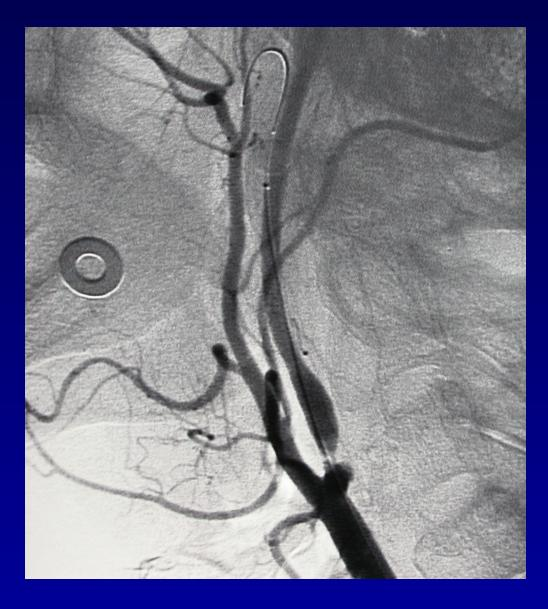

Balloon deflated

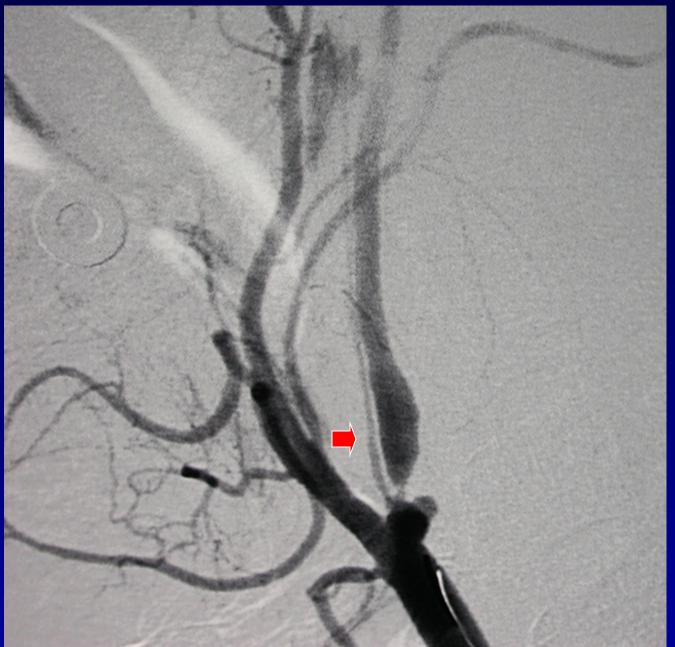

Don't Panic

- Protamine 30 mg IV given immediately
- Concerned about airway
- Retropharynx soft tissue swelling
- Ask patient to swallow repeatedly
- Converse with patient
- Pulse oximetry

Microcatheter into AP

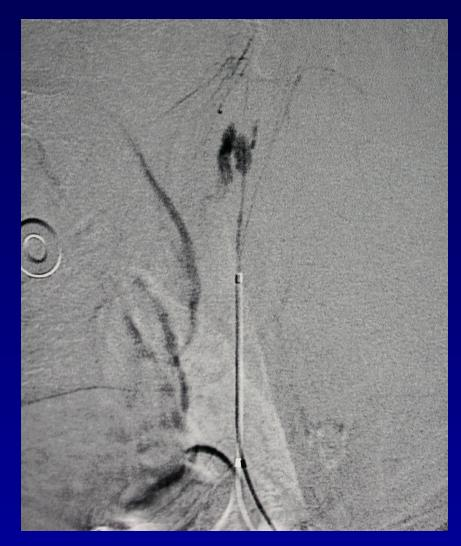

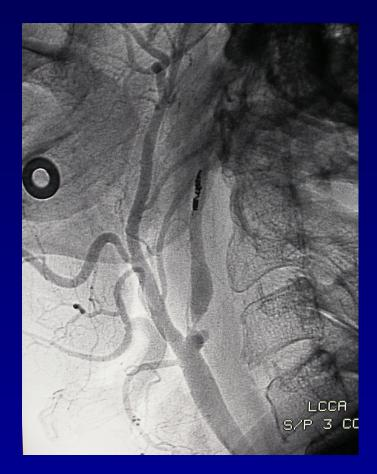

Final Result

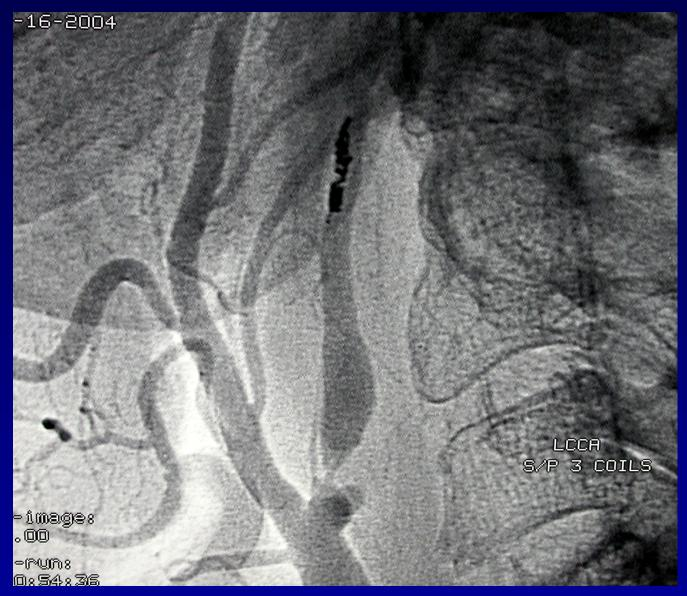

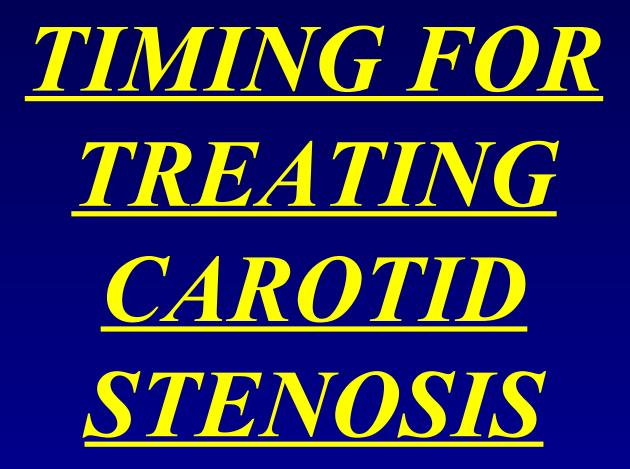

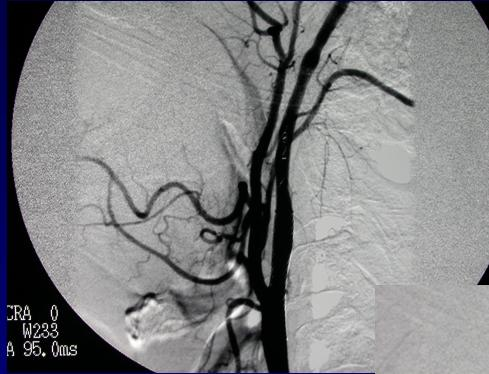

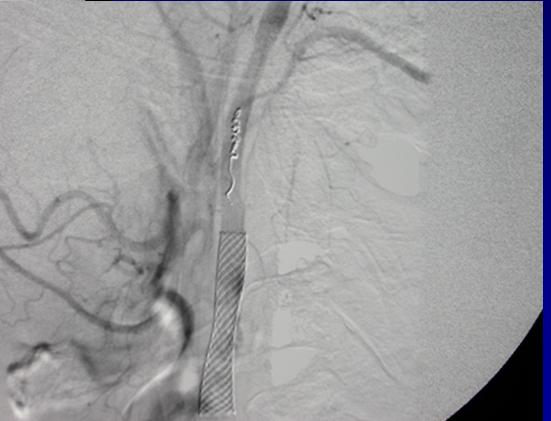

Visual problems and right hemiparesis after Dx angiogram

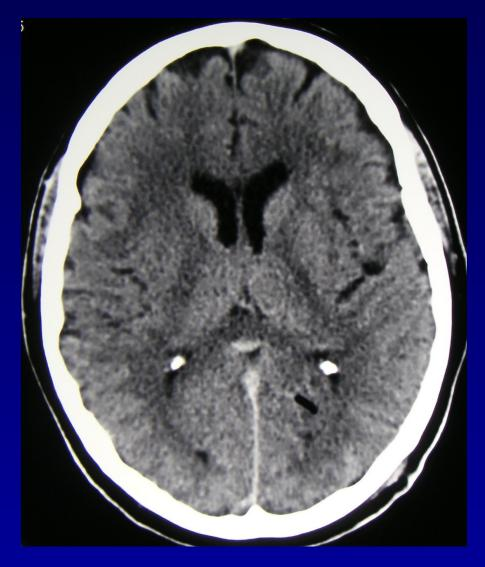

Right Vert Injection

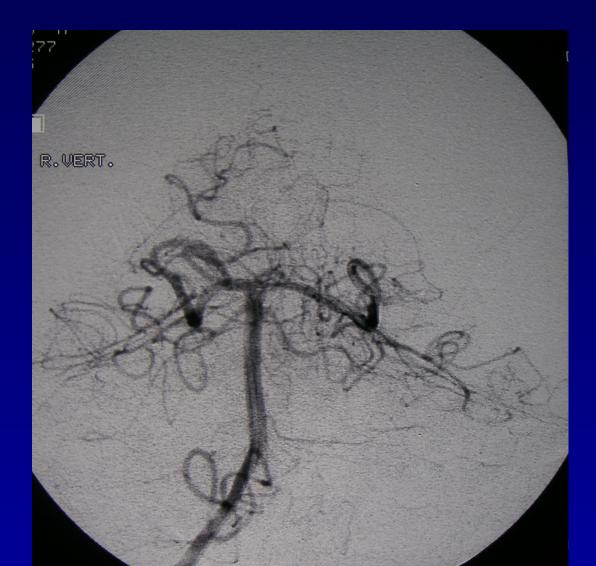

Selective Left PCA Injection

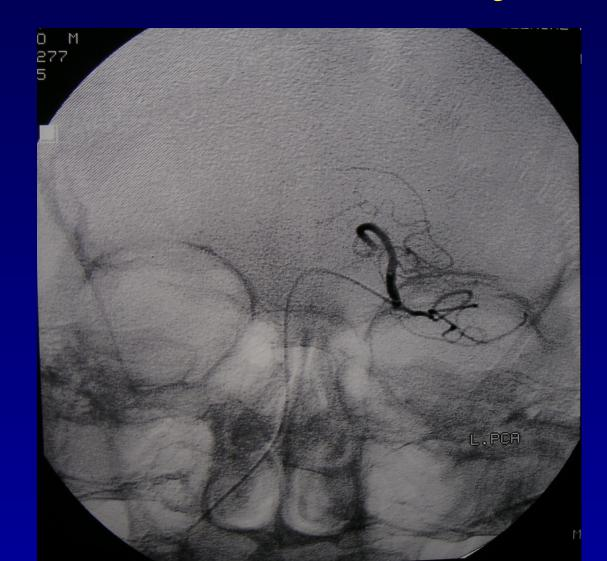

Selective left PCA distal

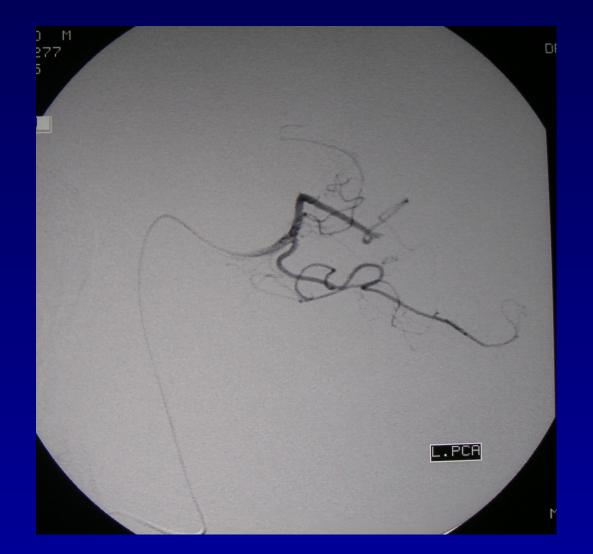

Final AP

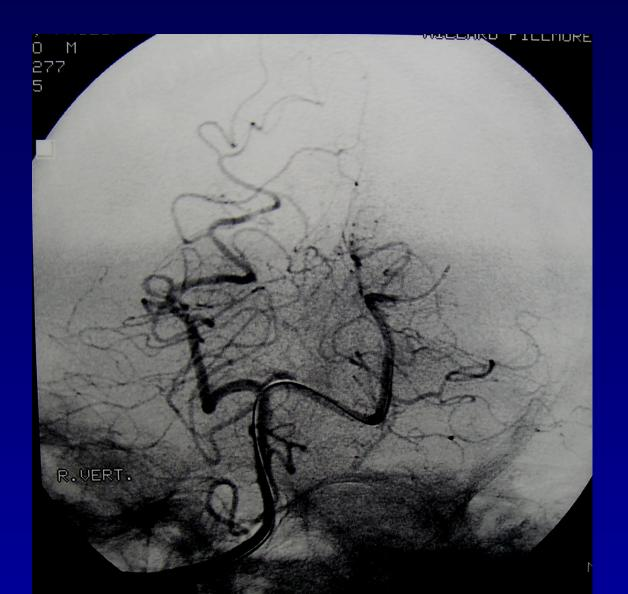

LARGE VESSEL OCCLUSIONS

MCA Occlusion

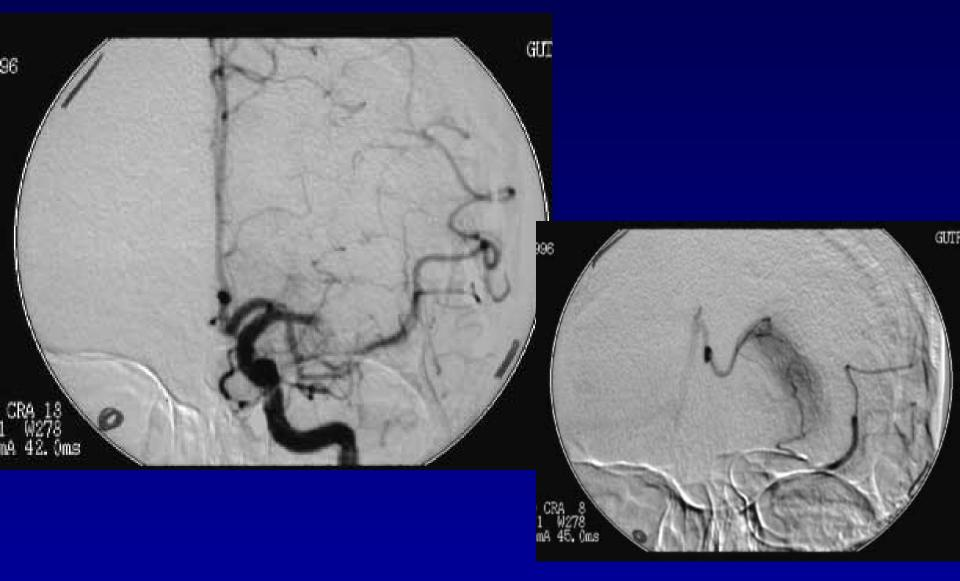

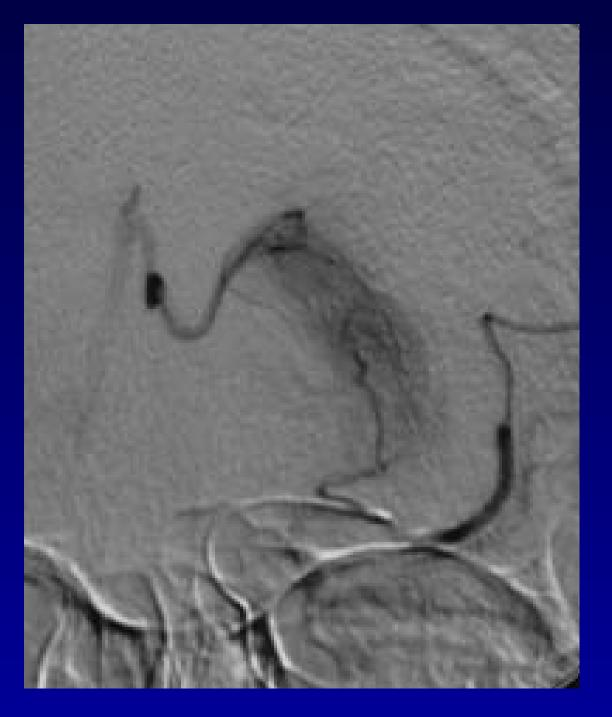

Microcatheter into MCA

Perforators

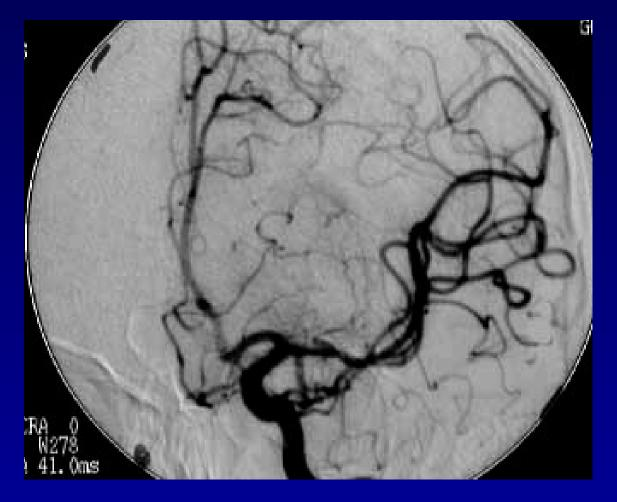

- Saved cortex
- Proximal M1 segment occluded 3 hours
- Perforators?
- End arteries without collateral supply

Thank you

