



🔛 🍘 Changhai Hospital | OCIN

Vetebrobasilar Aneurysm Treated with Inverted Y-configuration **Stent-assisted Coiling**

Physician: Dr. Qinghai Huang

Dr. Pengfei Yang

Dr. Nan Lyu

Clinical Data

Male, 40Y

CC: Found Intracranial Aneurysm Incidentally

10Ds ago

PE: Negative

PH: Hypertension

DX: Vertebrobasilar Aneurysm

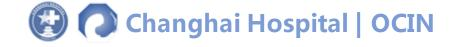

Pre-operative MRA

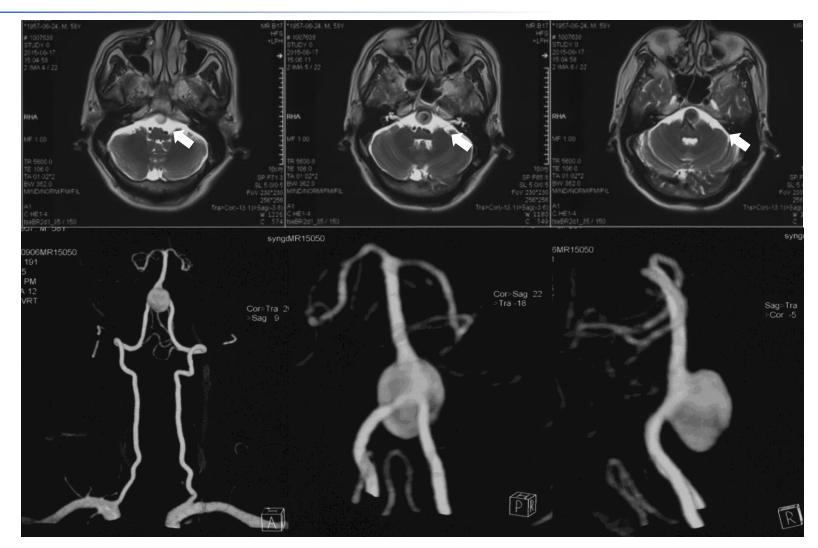

Operation Process

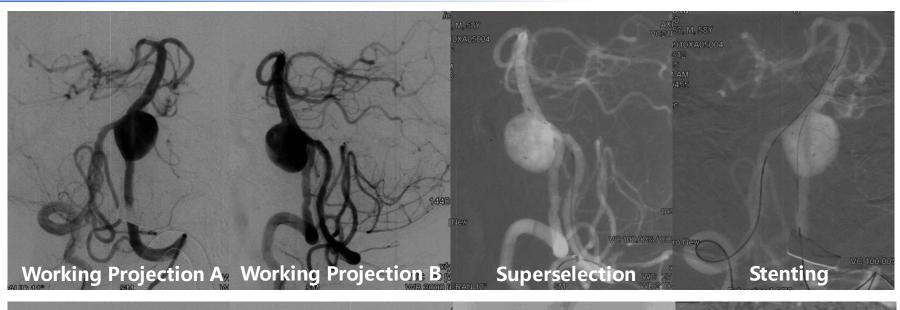

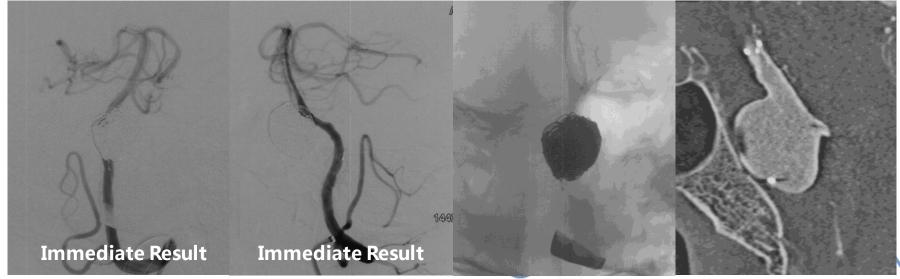

Thanks!