

*WLNC 20156  
World Live Neuro-  
Vascular Conference  
Shanghai, PR China*

# **Endovascular Surgical Management of PICA blister Peripheral Aneurysms**

**John C. Chaloupka, MD, FAHA, FACA**  
**Chief, Division of Neuro-Interventional Services**  
**Departments of Neurosurgery and Radiology**  
**Mount Sinai Medical Center,**  
**Miami Beach, Florida, USA**  
**Clinical Professor of Radiology Neurosurgery**  
**Florida International University, and**  
**Honorable Professor of Neurosurgery,**  
**Harbin Medical University First Affiliated Hospital**  
**Harbin, P.R. China**

# Dissection/dissecting aneurysm of lateral medullary segment of left PICA

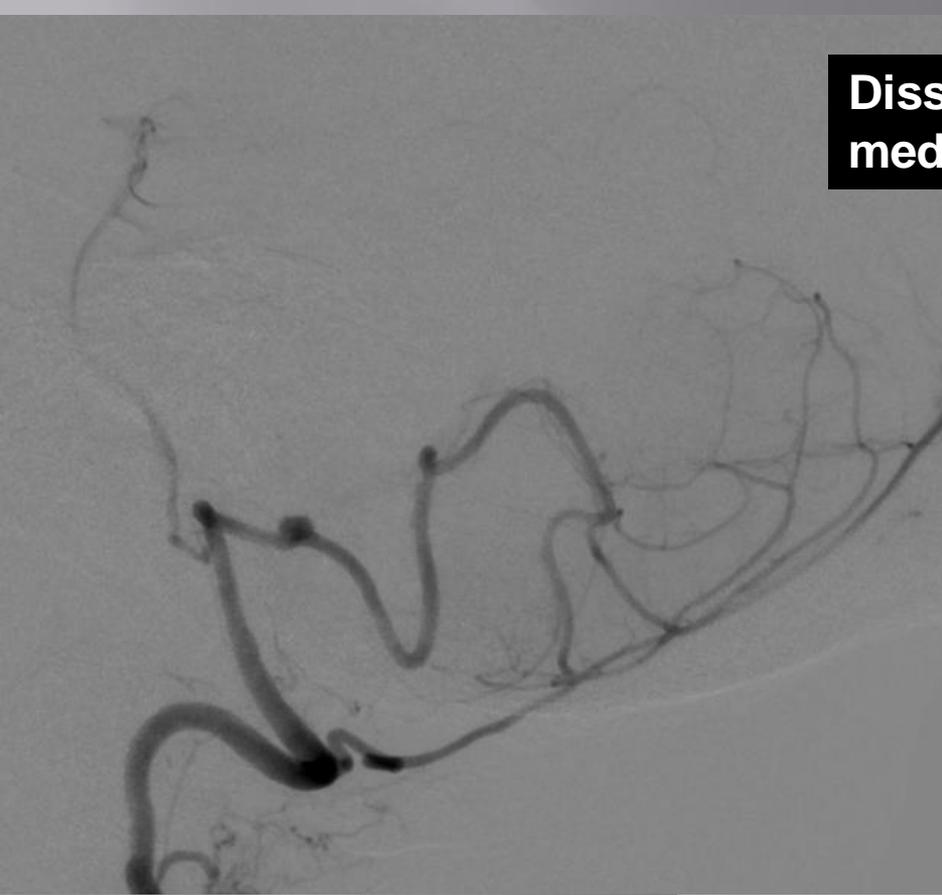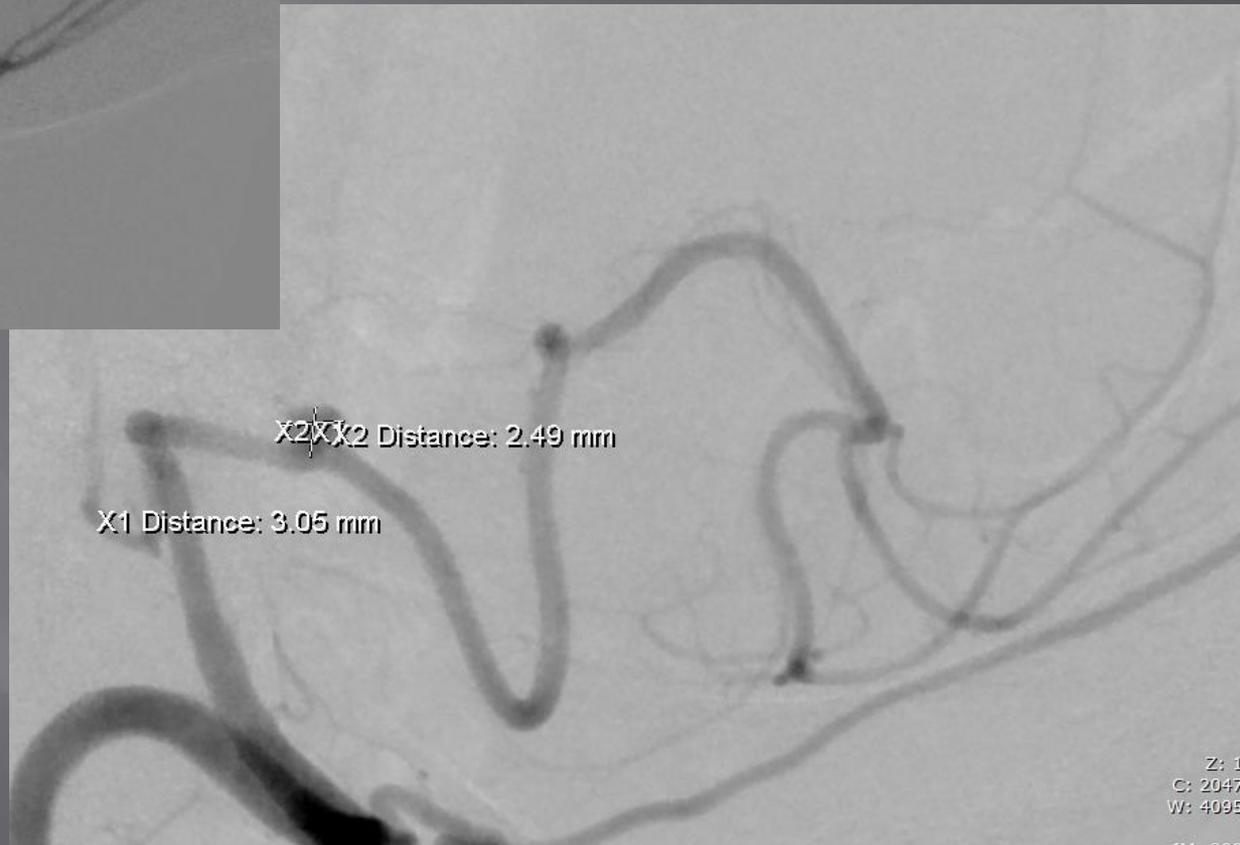

SL 10 kicked out!

Distance: 1.63 mm X1

**SL 10 past the aneurysm  
into tonsillar loop**

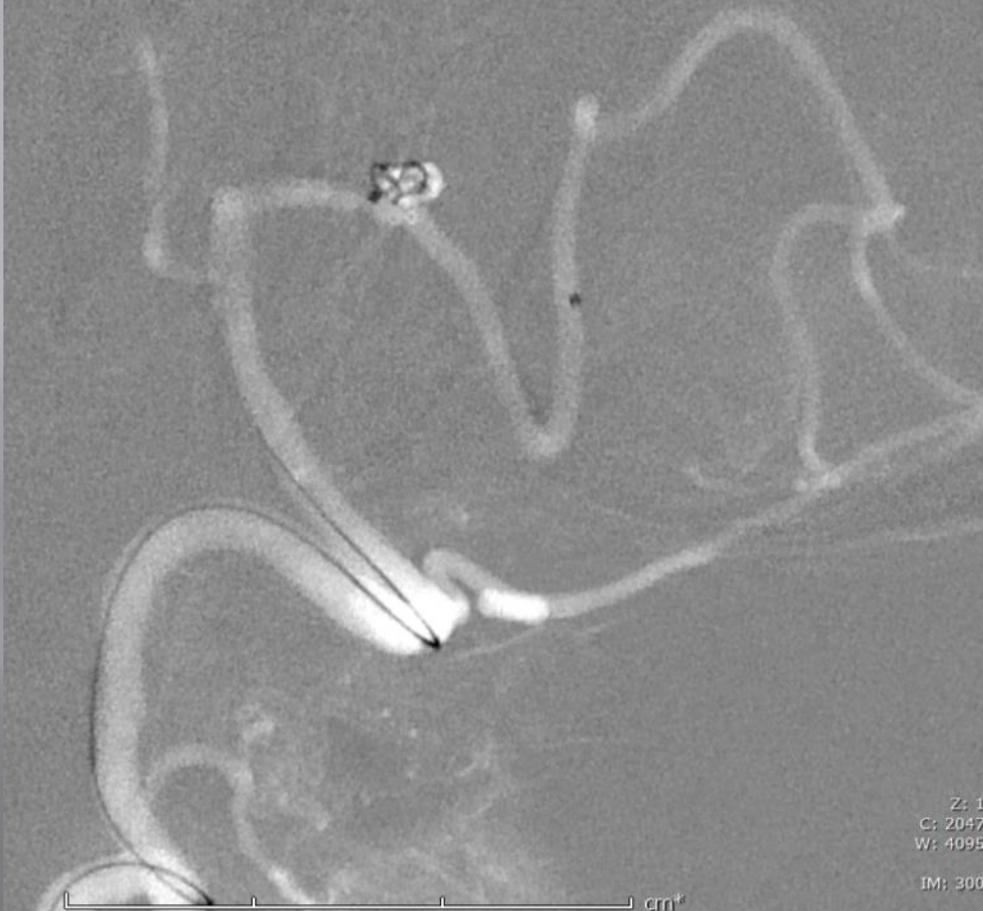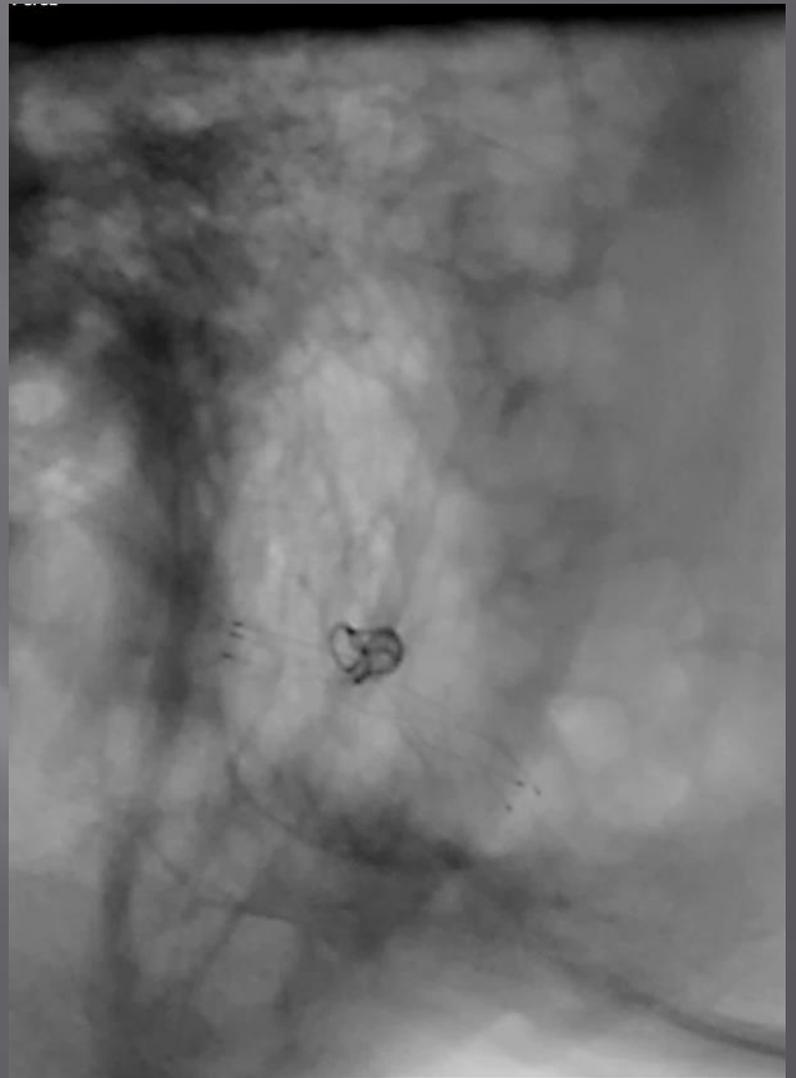

**2.5 mm x 13 mm LVIS-Jr deployed**

# Immediate Final Control DSA

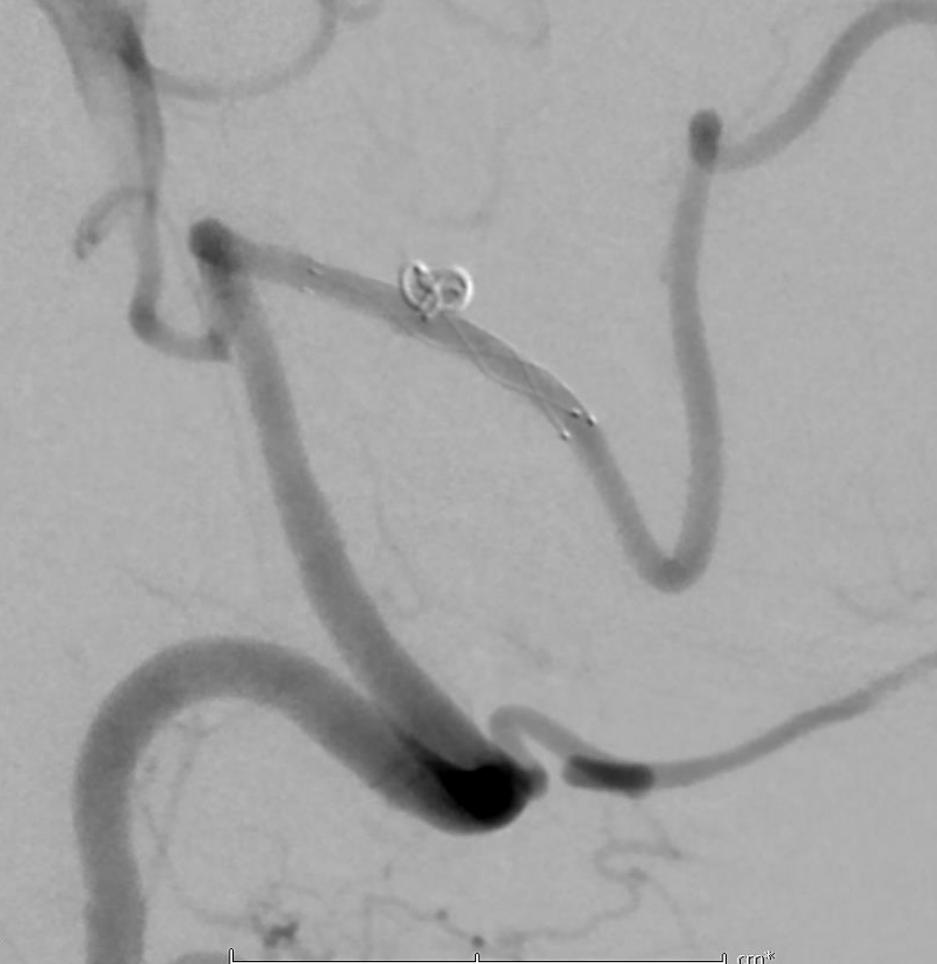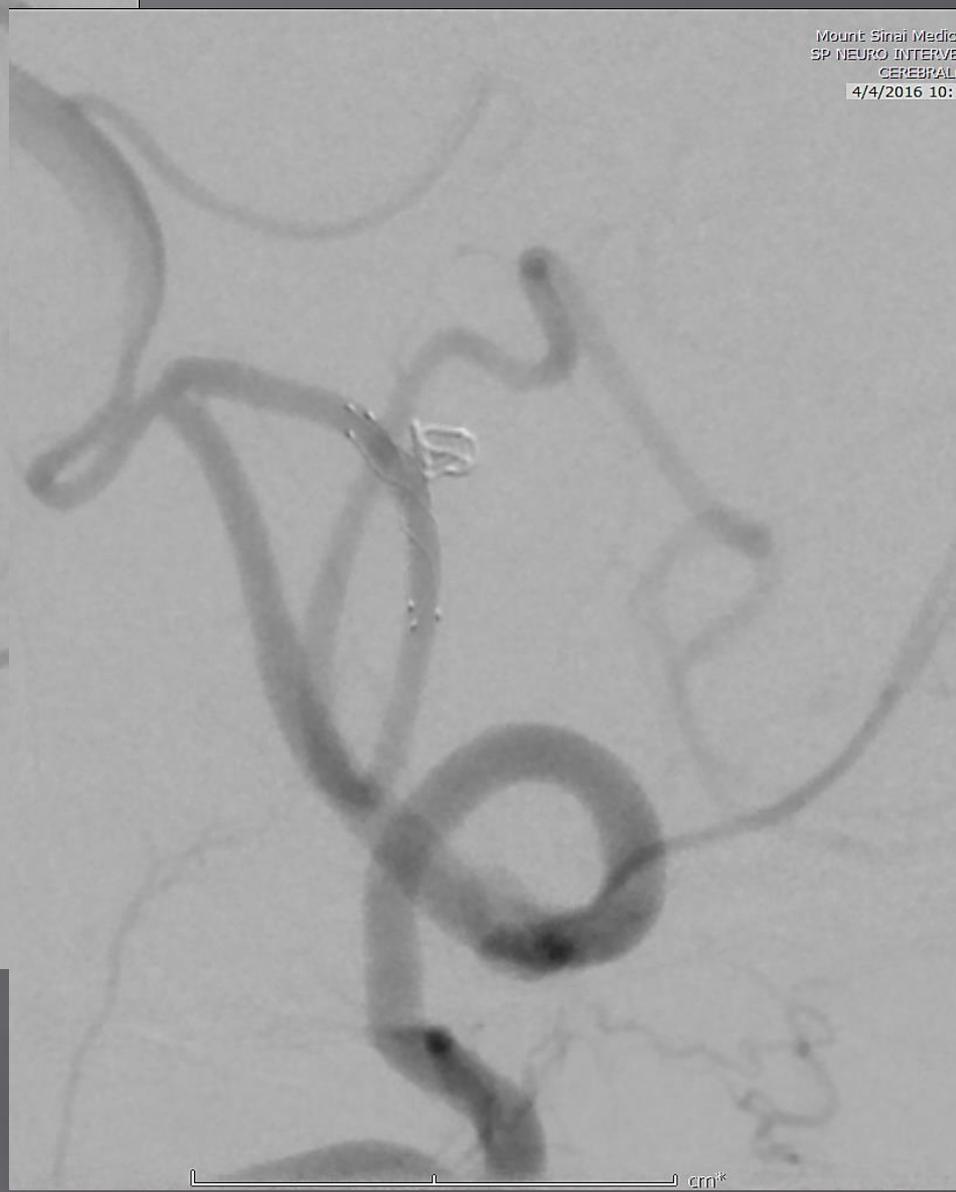

4 day F/U Control DSA

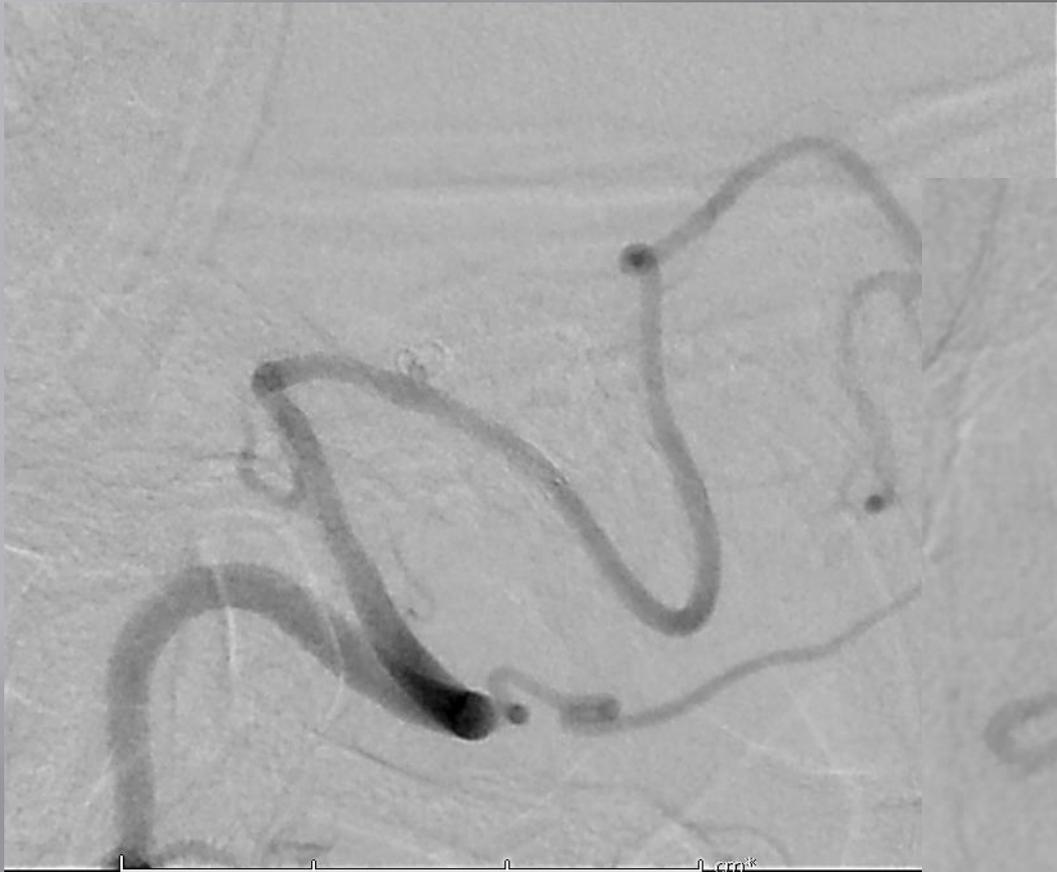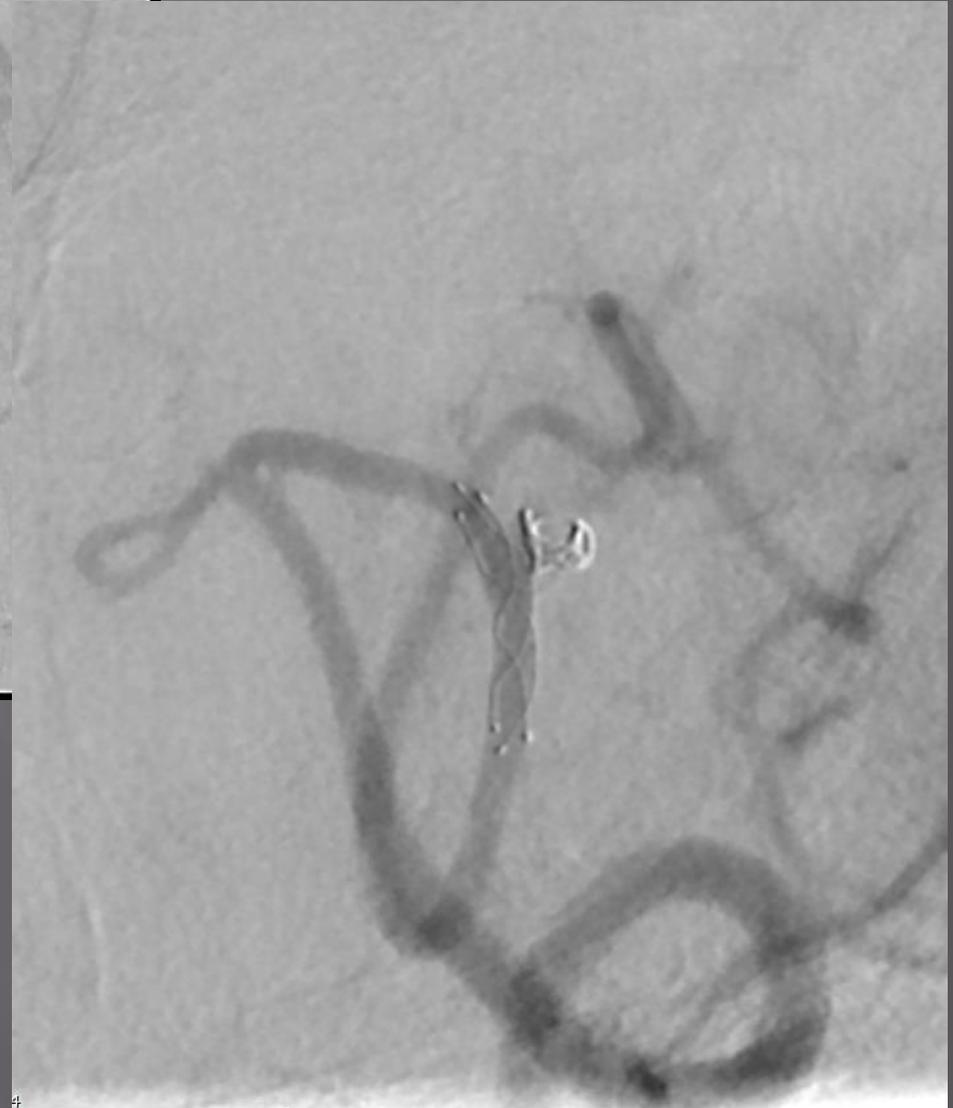

**Dissection/dissecting aneurysm at choroidal point of right PICA tonsillar loop**

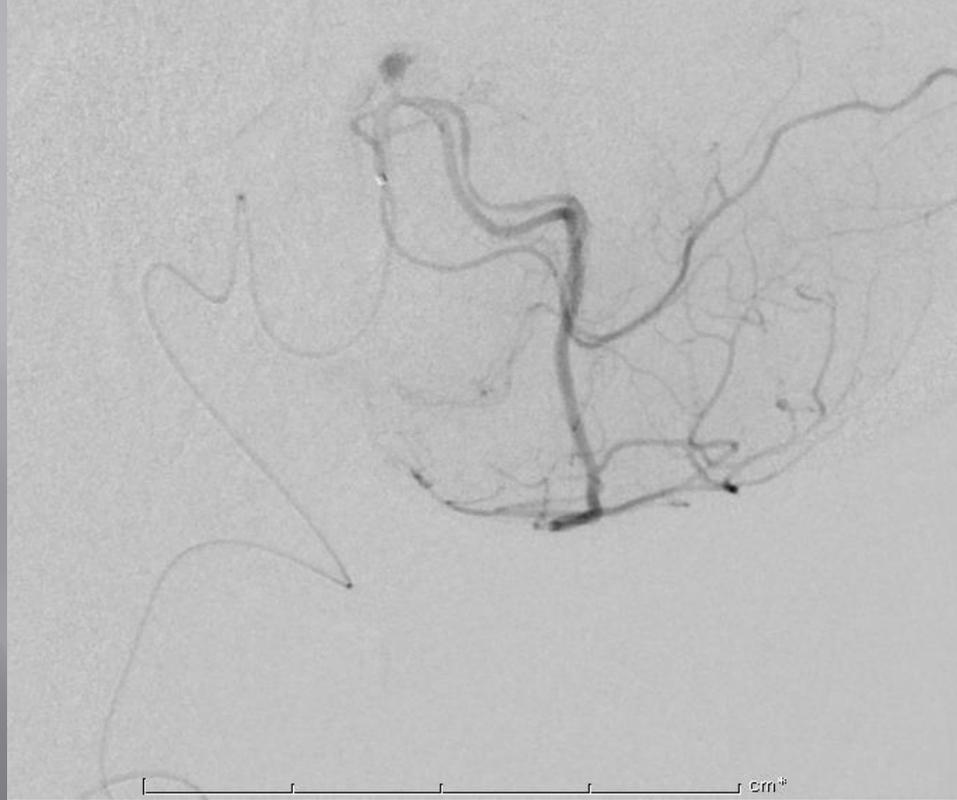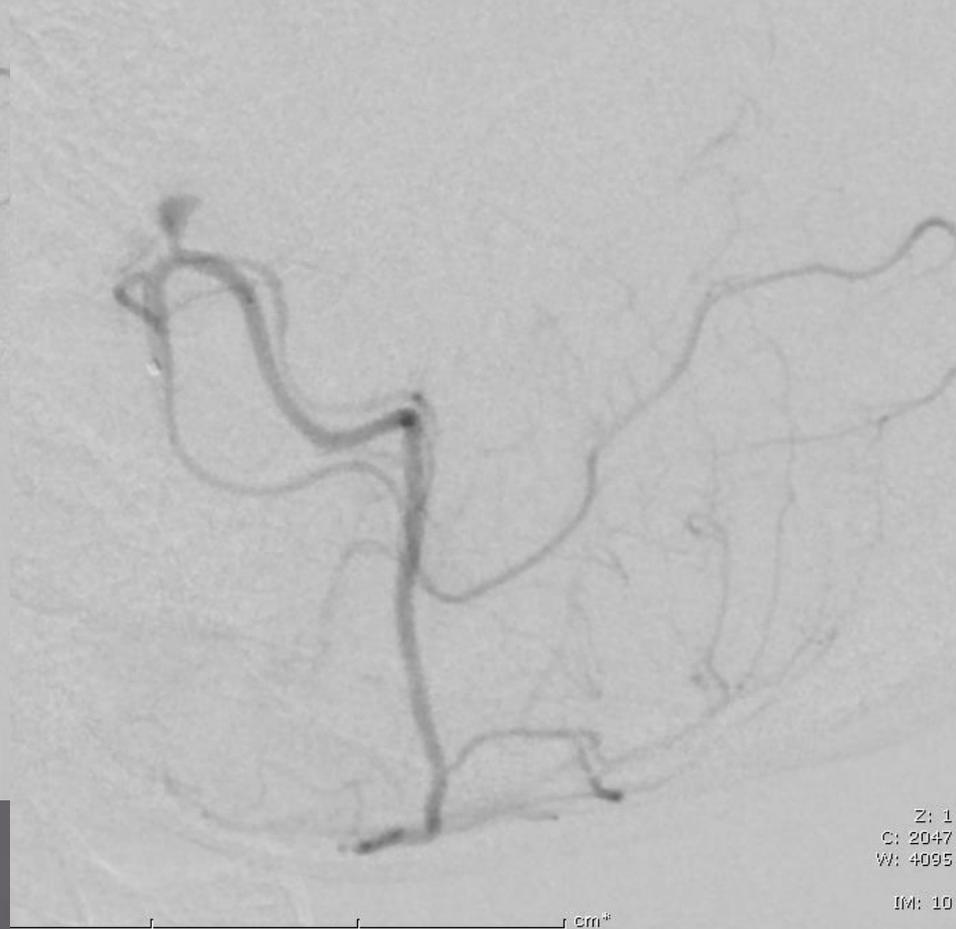

# Access- #1.5-Fr Marathon

Myrna F

16  
3

Mount Sinai Medical Center  
SP NEURO INTERVENTI  
CAROTID(fra  
1/9/2013 9:52:3  
253  
10

Liquid embolization- NBCA (2:1 dilution)

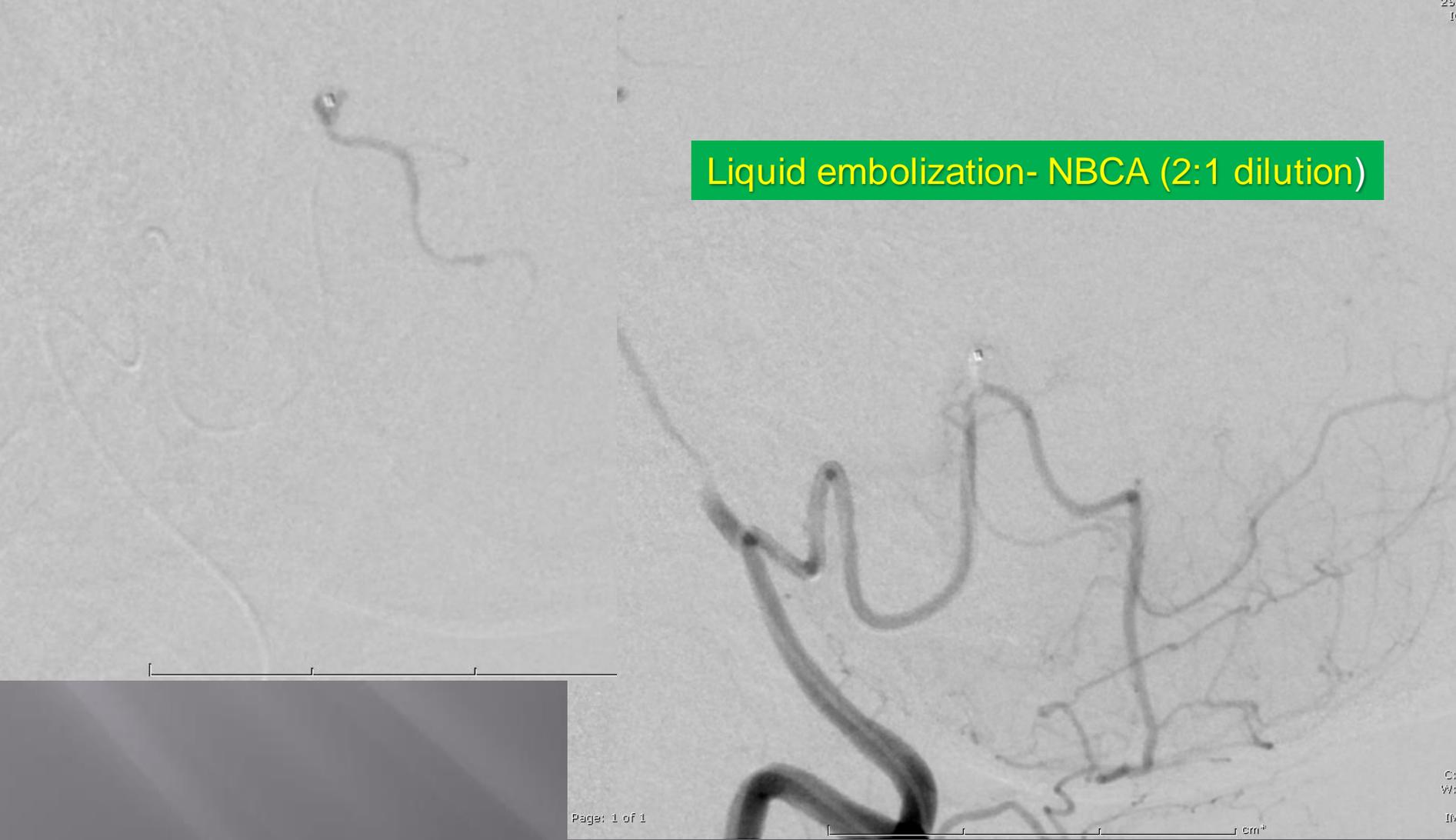

# Final Control