

### Lvis Jr and Microcathter for BA-AN

### **Operator : Dr. Jian-Min Liu**



## **Clinical Data**

Female , 64Y

- CC: Found Basilar tip Aneurysm for 2M
- PE: Negative
- PH: Hypertension
- DX: BA-Aneurysm



# LVIS Jr and Microcathter for BA-Aneurysm 2014-6-23

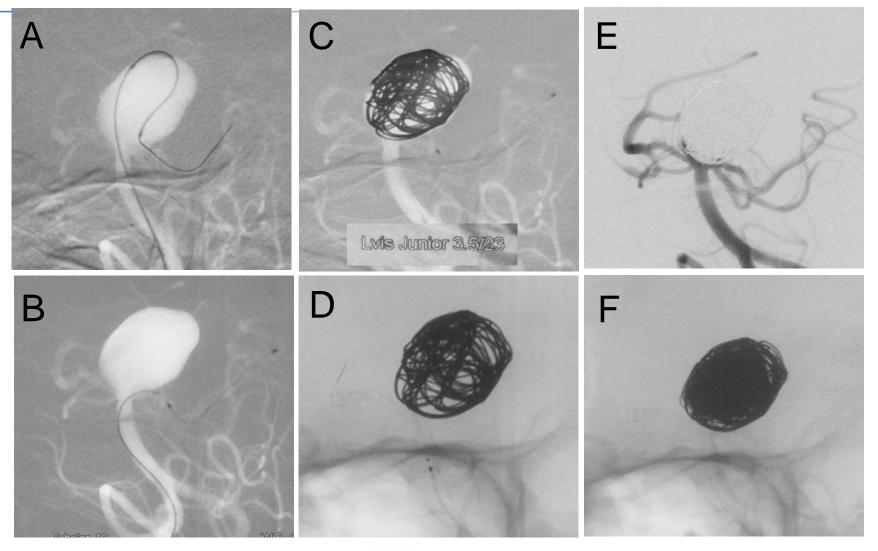



Changhai Hospital | Shanghai, China

#### LVIS Jr and Microcathter for BA-Aneurysm

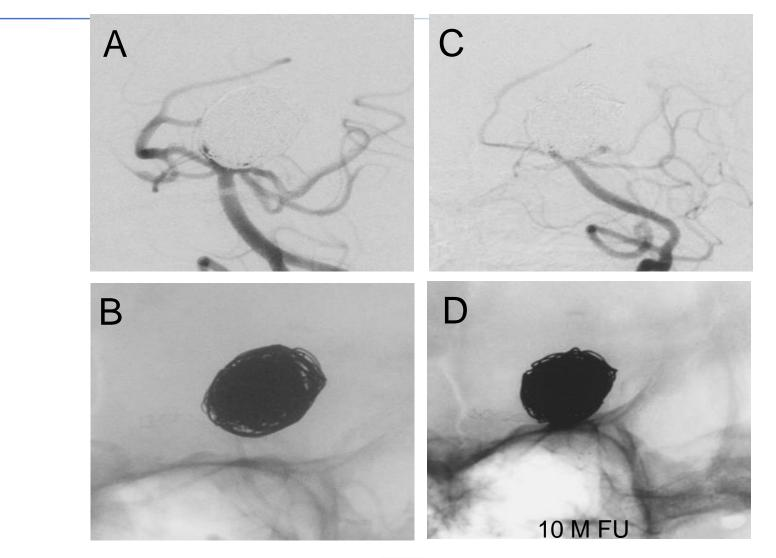



## Thanks !

