Pipeline in Giant Unruptured ICA Aneurysm

Italo Linfante MD, FAHA

Director Endovascular Neurosurgery Interventional Neuroradiology Miami Cardiac and Vascular Institute Clinical Professor





Disclosures

Medtronic/Covidien: Consultant, Speaker, Proctor for Pipeline and Barrel Stryker: Consultant, Speaker Codman Neurovascular: Consultant, Speaker Surpass, InNeuroCo: Stock holder

Giant Fusiform Aneurysms

- Great result with PED implant
- Anchor PED distally, be ready to deploy multiple devices
- Angioplasty to insure distal and proximal wall apposition

Patient

- 64 year old woman with severe headaches
- Found to have a large R ICA cavernous aneurysm
- Previously underwent clipping of a left
 Pcomm aneurysm
- Subsequently, developed right III and VI CN palsy
- Aneurysm was noted to be enlarged from previous studies

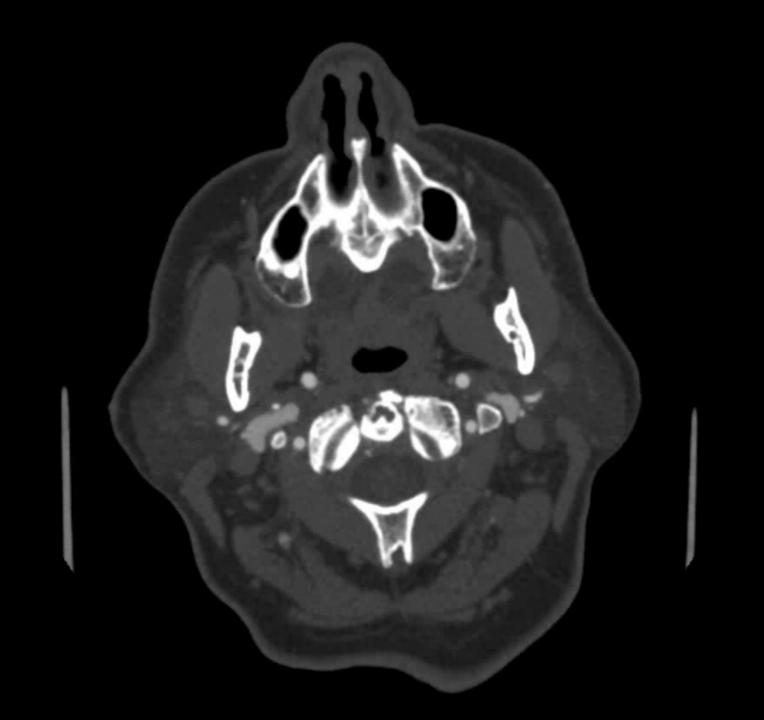

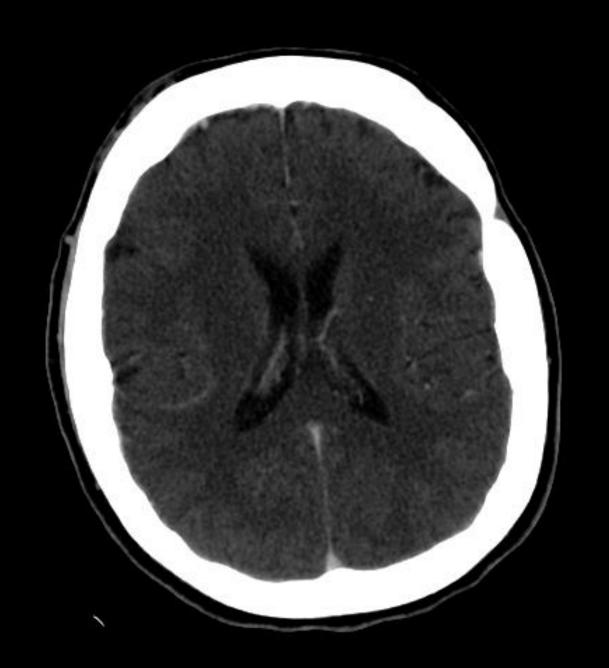

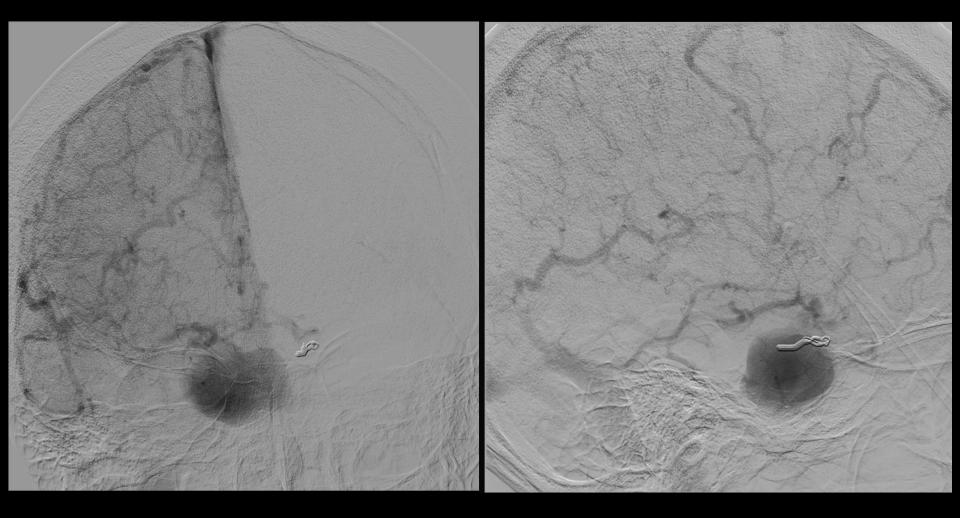

DSA – RICA AP

DSA-RICA Lat

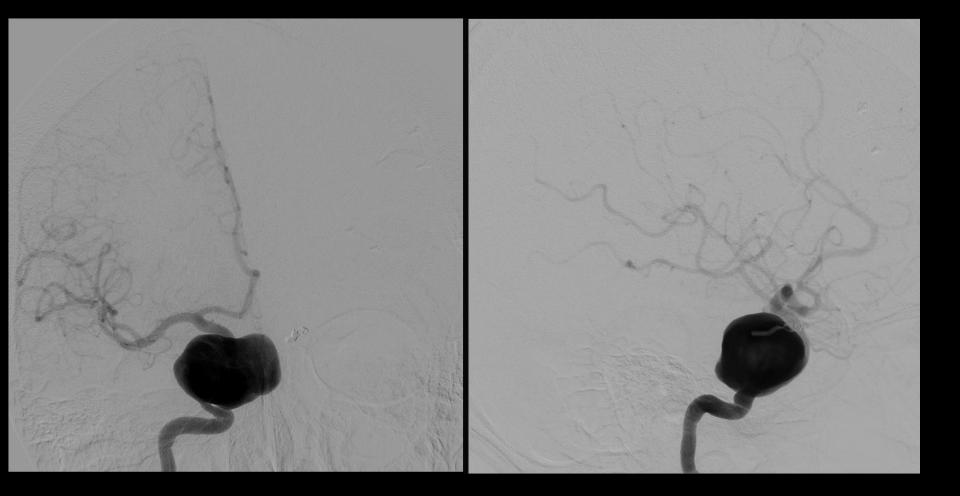

DSA – LICA AP

DSA – LICA Lat

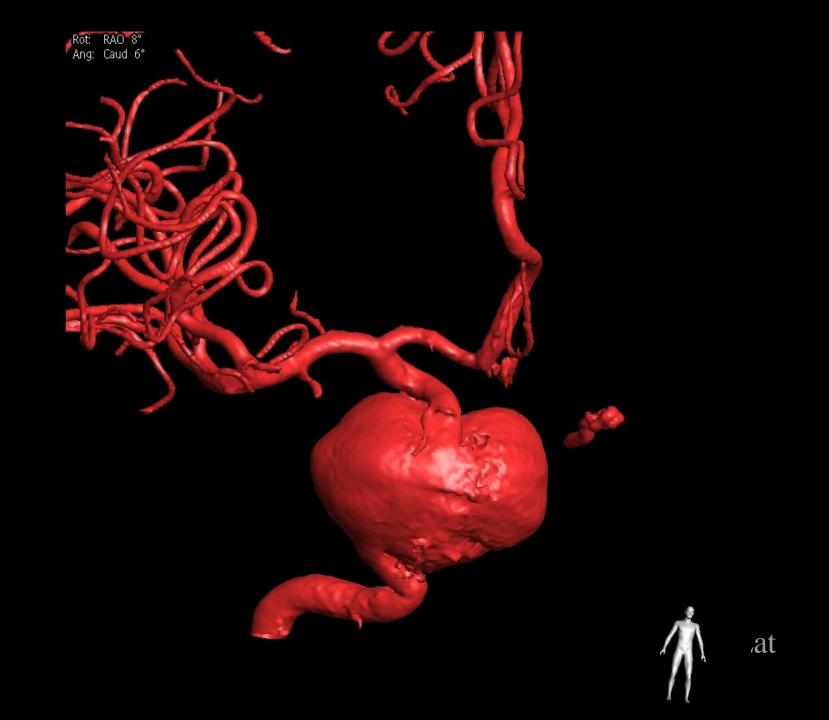

Pipeline FLEX

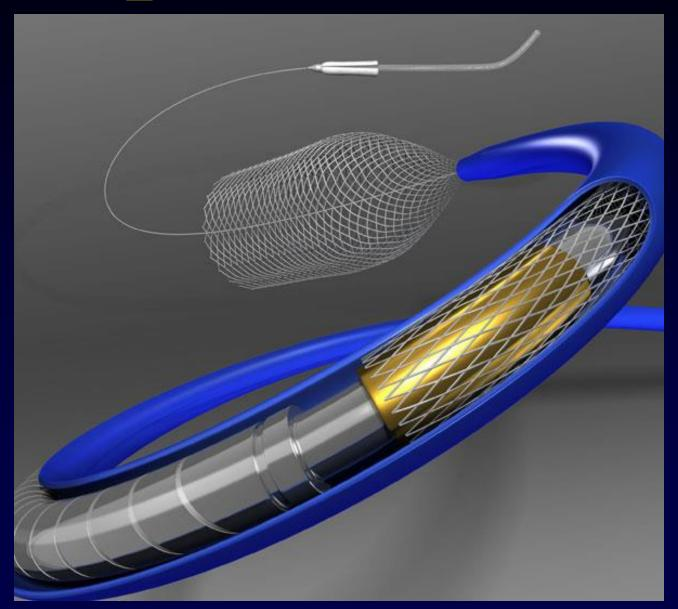

Under Fluoroscopy

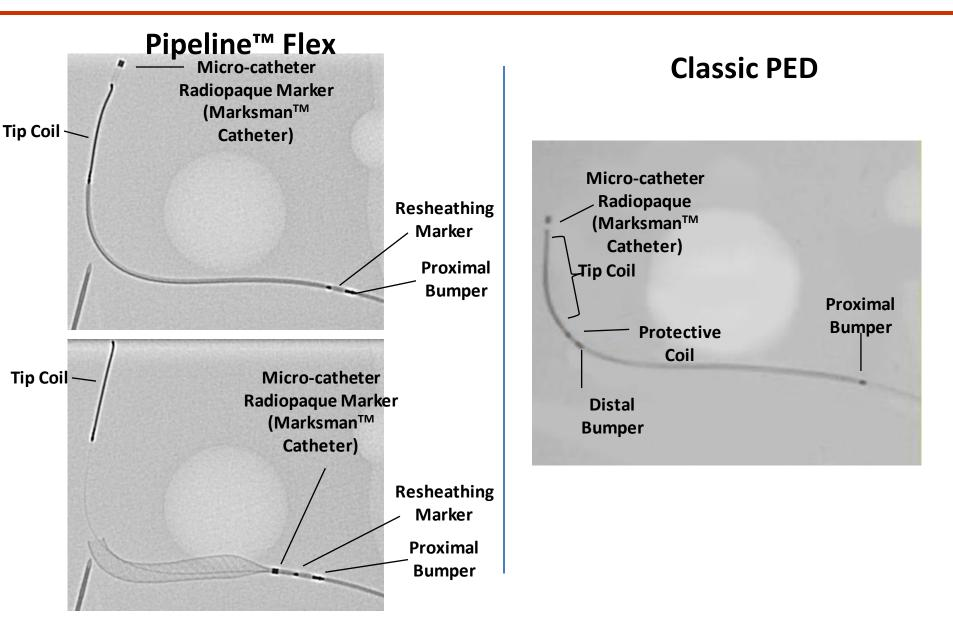



- Neuron Max
- Navien 00.58"
- Marksman
- Synchro 0.014"

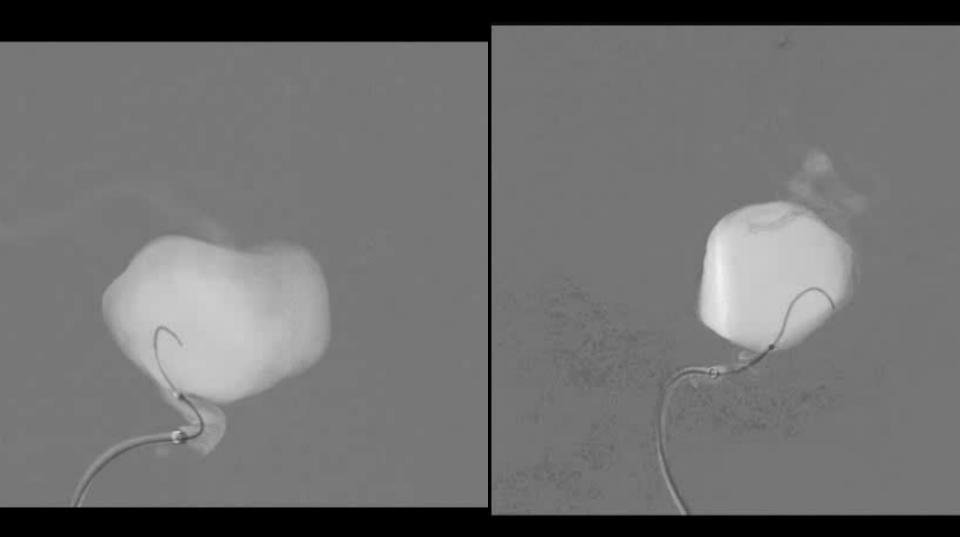

DSA – RICA AP

DSA-RICA Lat

Patient

PED Flex 4 x 35 mm

Subsequently a 4 x 25 mm was deployed inside the first PED

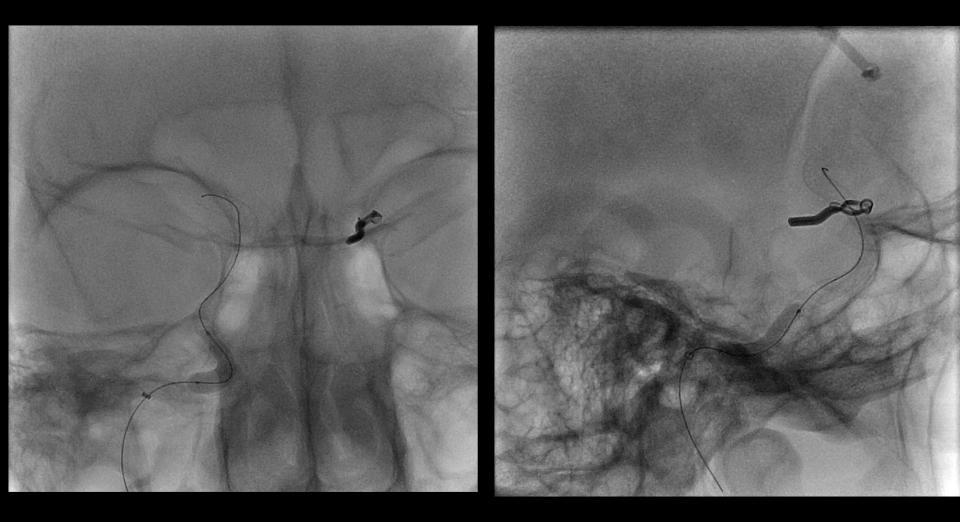

DSA – RICA AP

DSA-RICA Lat

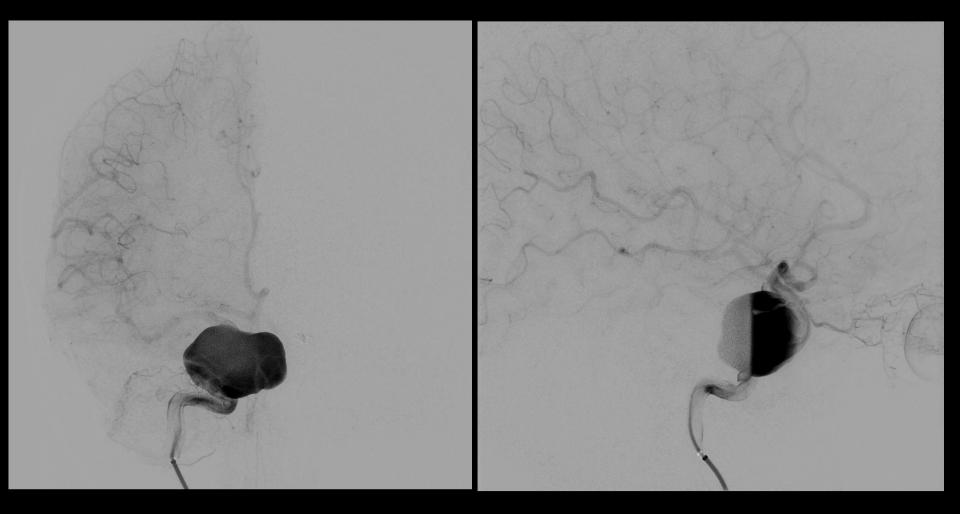

DSA – LICA AP

DSA – LICA Lat

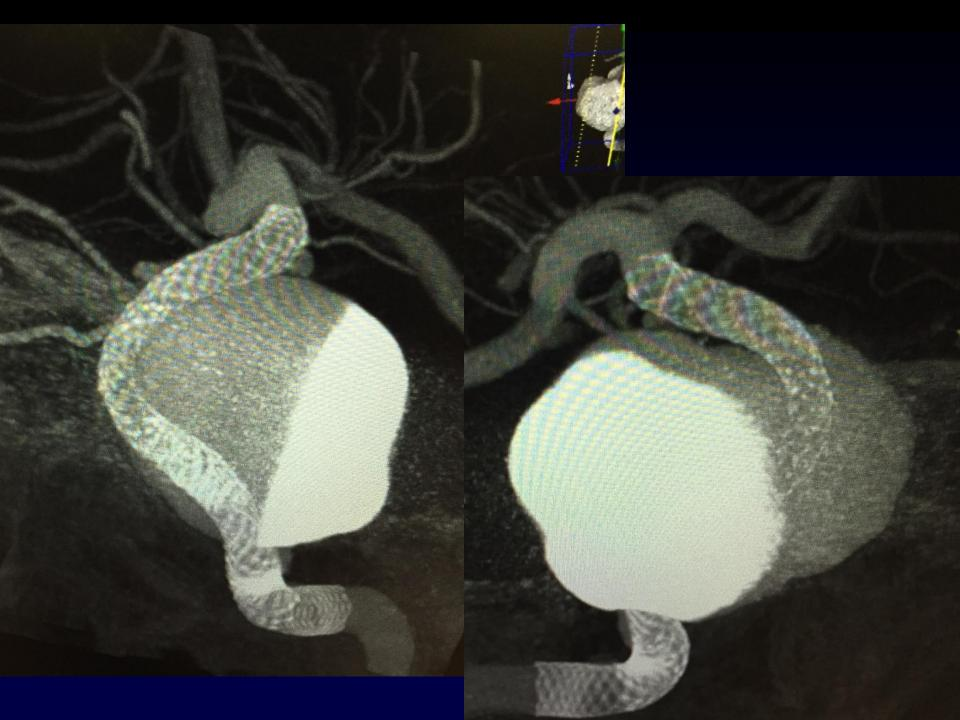

Follow-Up

 30 days later she underwent treatment of a regrowth of the previously clipped Left
 Pcomm aneurysm

 Therefore angiography of the right ICA was performed

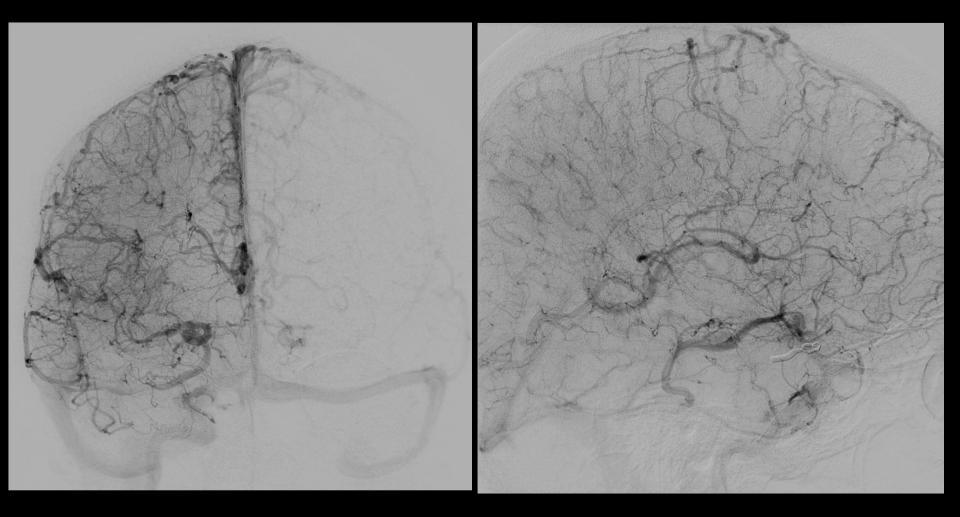

DSA-LICA AP

DSA-LICA Lat