Managing the Tortuous Carotid

Peter A. Schneider, MD

Hawaii Permanente Medical Group and

Kaiser Foundation Hospital

Honolulu, Hawaii







Disclosure Statement of Financial Interest

Within the past 12 months, I or my spouse/partner have had a financial interest/arrangement or affiliation with the organization(s) listed below.

Affiliation/Financial Relationship

- Grant/Research Support
- Consulting Fees (Chief Medical Officer)
- Major Stock Shareholder/Equity
- Royalty Income (modest)

Company

- AbbottVascular, Cordis, Aptus, Gore, Medtronic
- Intact Vascular
- Intact Vascular
- Cook







Tortuosity is not you friend. 180 36°

Tortuous approach makes sheath access a challenge.

Tortuous distal arteries make stenting a challenge.

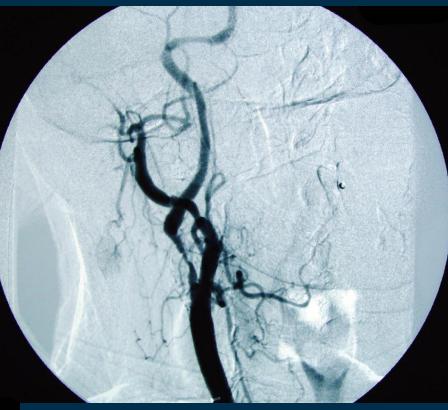

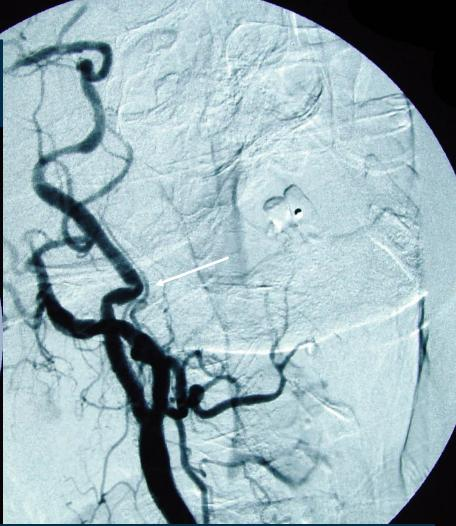

Stents don't remove tortuosity, they displace it.

Cover shortest possible segment.

Use more flexible stent.







Tortuosity Principles

- There is a limit to the degree of curvature in a single vessel that can be safely manipulated (180 degrees).
- When tortuosity is combined with calcification, the degree of manipulation is less.
- Progressive stiffening-buddy wires
- Patient positioning-neck extension
- Stent placement-across kink?



Filter choice-use free wire system





Tortuous arteries are a set up for injury.

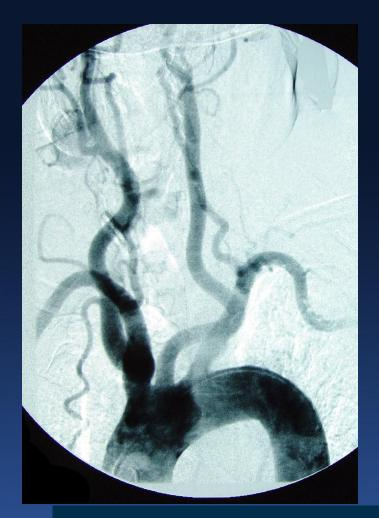

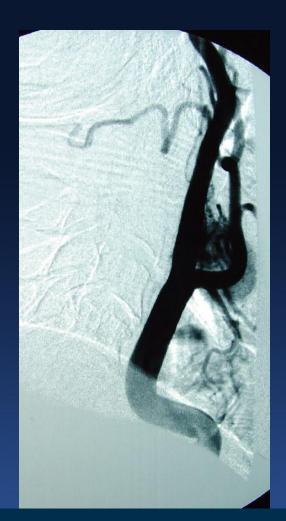

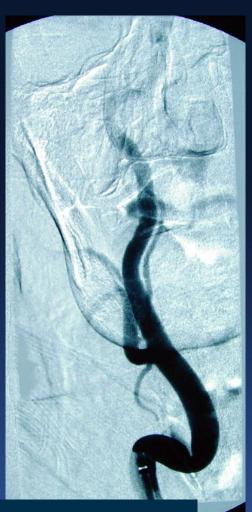

Tortuosity does not go away! Maintain a buddy wire to straighten efferent loop.





Tortuous Great Vessels Attempt to "Spit out" the Sheath

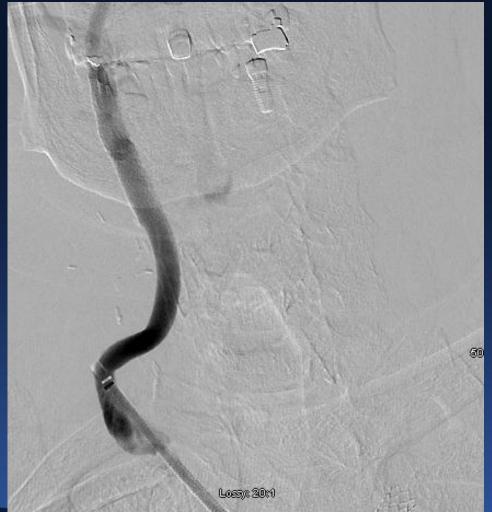

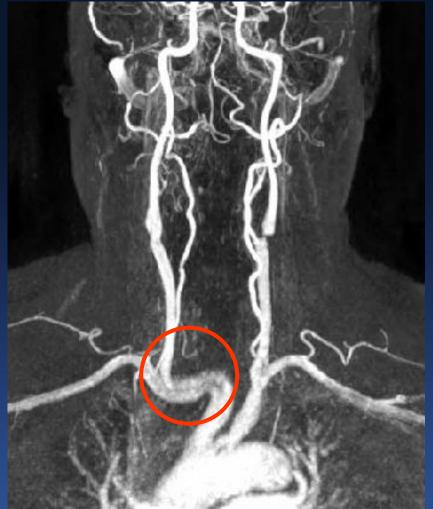







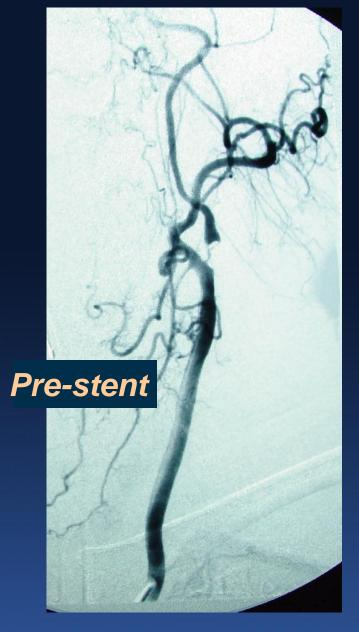

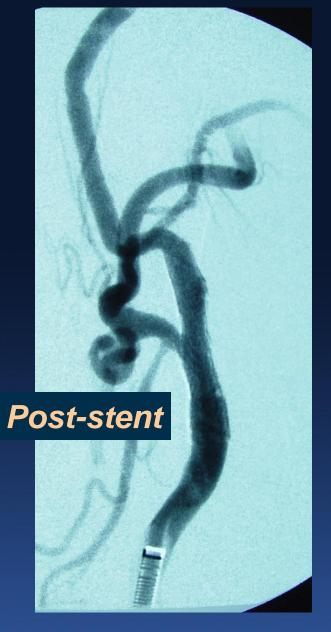

Straightening one segment accentuates the curvature of another segment.







Use Buddy Wire to Deliver the Filter

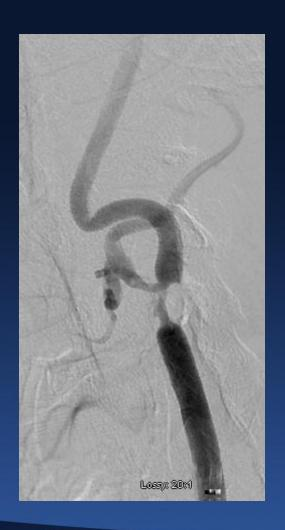

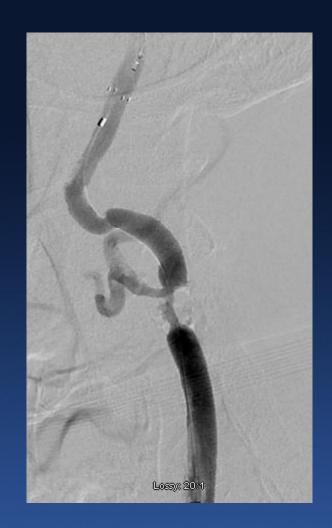

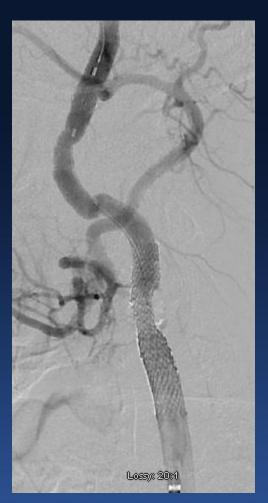







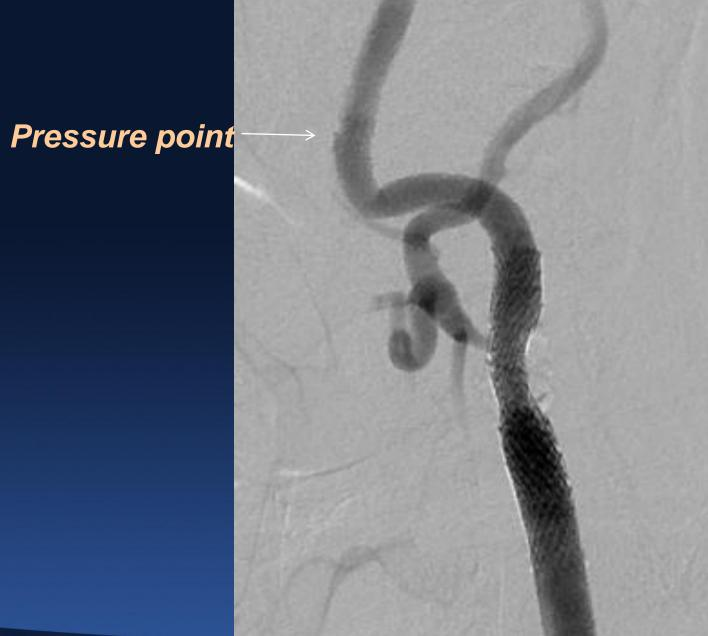

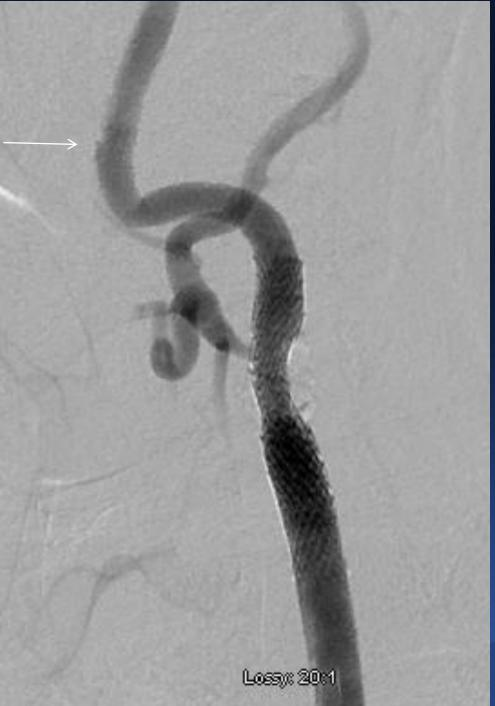







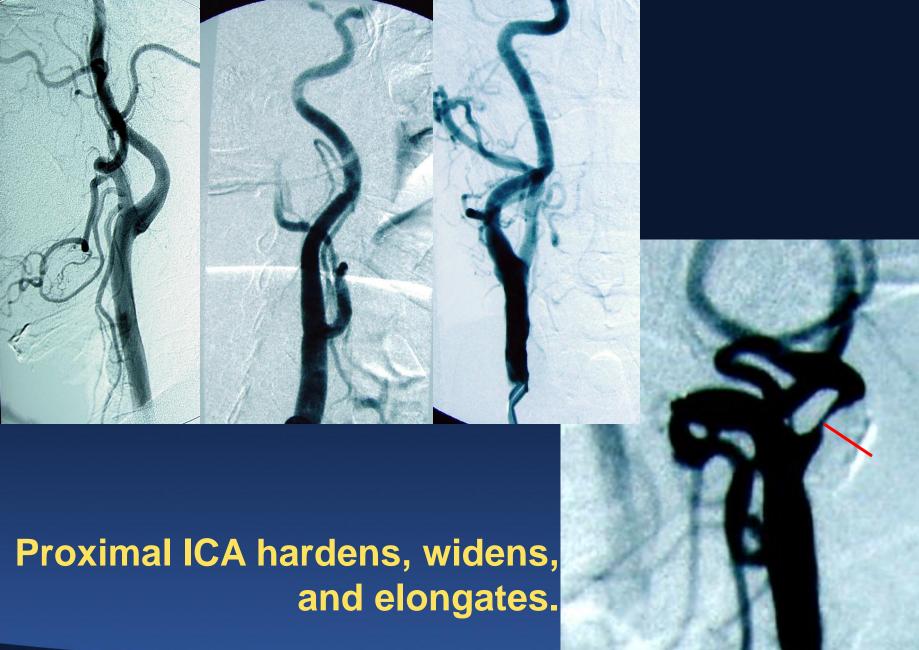



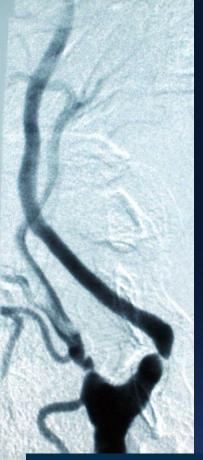

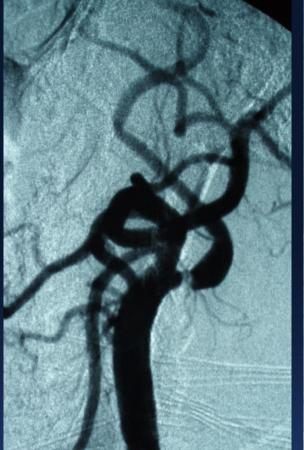

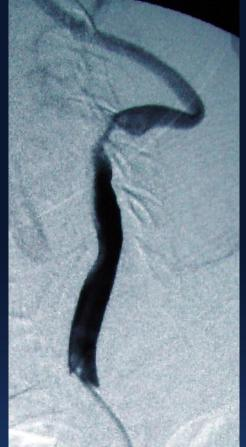

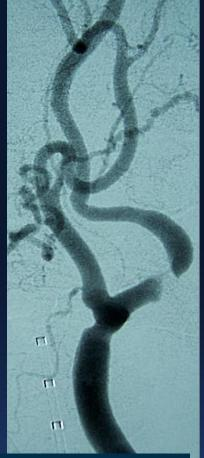

If the turn is >1cm distal to the lesion, don't stent across. If it is closer, you will likely have to stent across the turn. If a kink occurs, do not stent further unless there is significant flow limitation.







Tortuosity of the bifurcation and distal ICA makes filter placement and stenting more challenging.

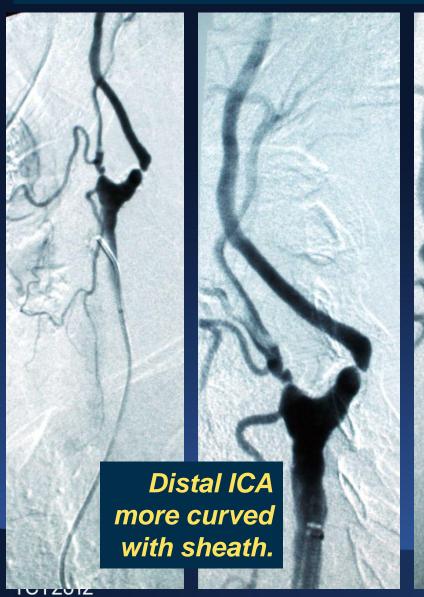

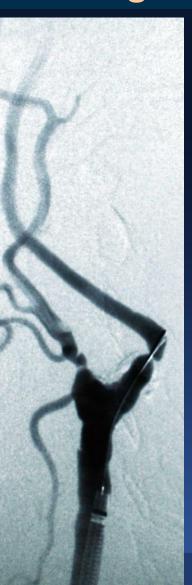

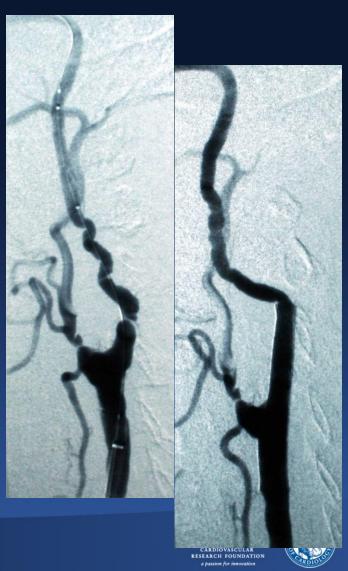

Tortuosity and calcification are a bad combination

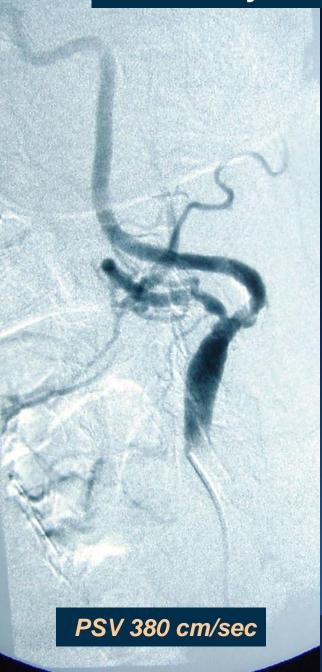

Filter

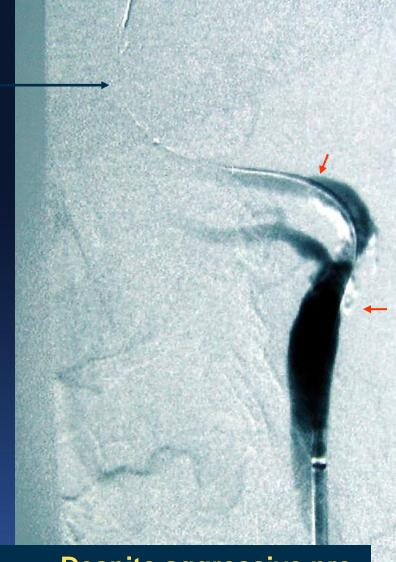

Despite aggressive predilatation, the stent delivery catheter would not pass.

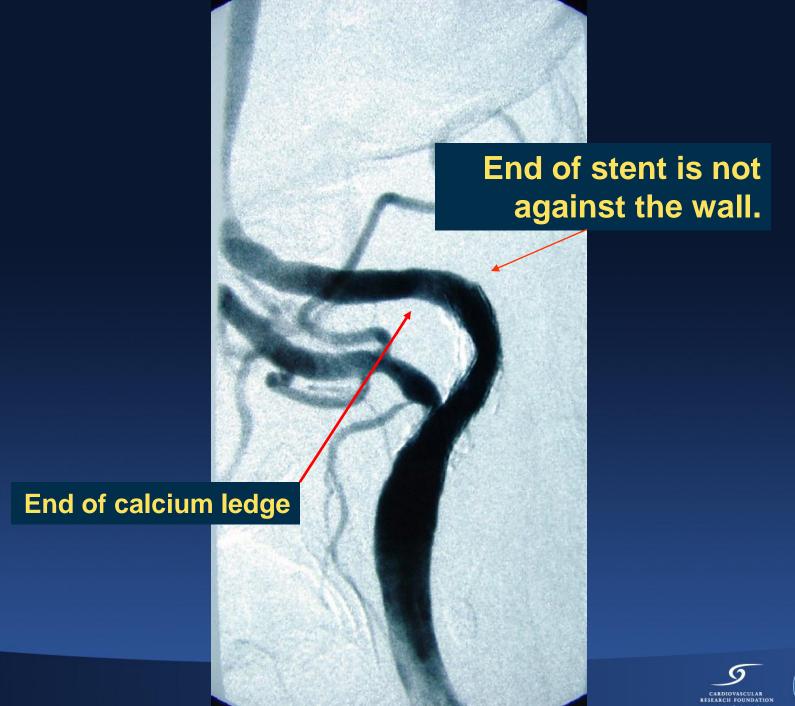







Sheath placement tends to bunch up the distal ICA, which was already tortuous.

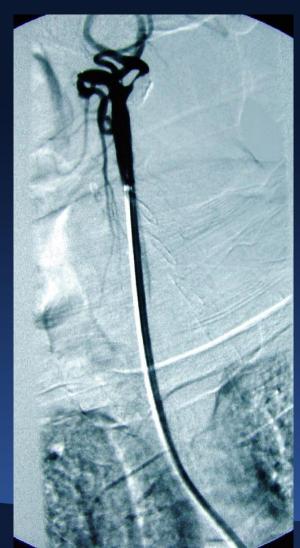

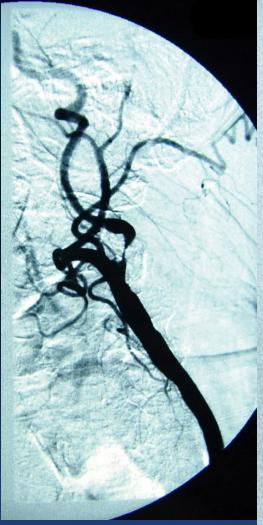

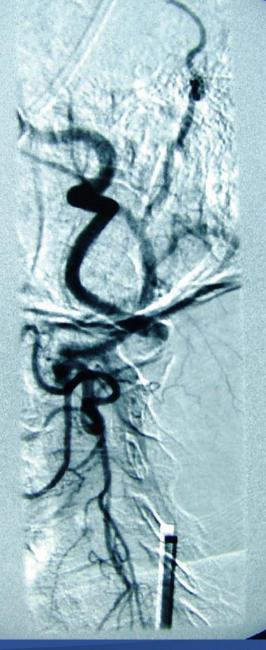



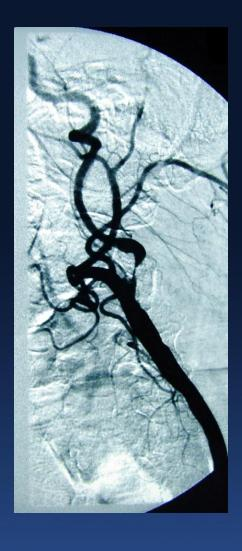

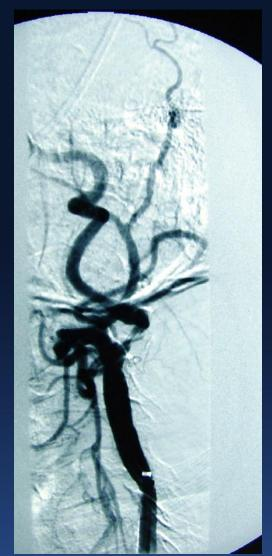

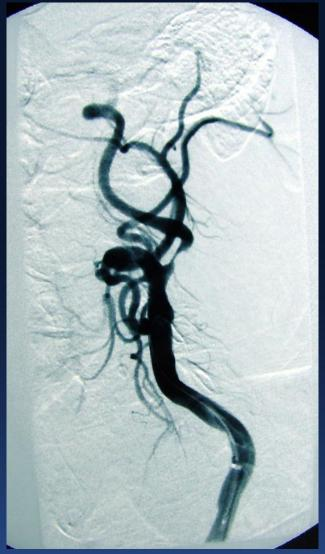

Pull sheath back a little bit to more evenly distribute tortuosity.







Distal ICA tortuosity limits filter landing zone options.

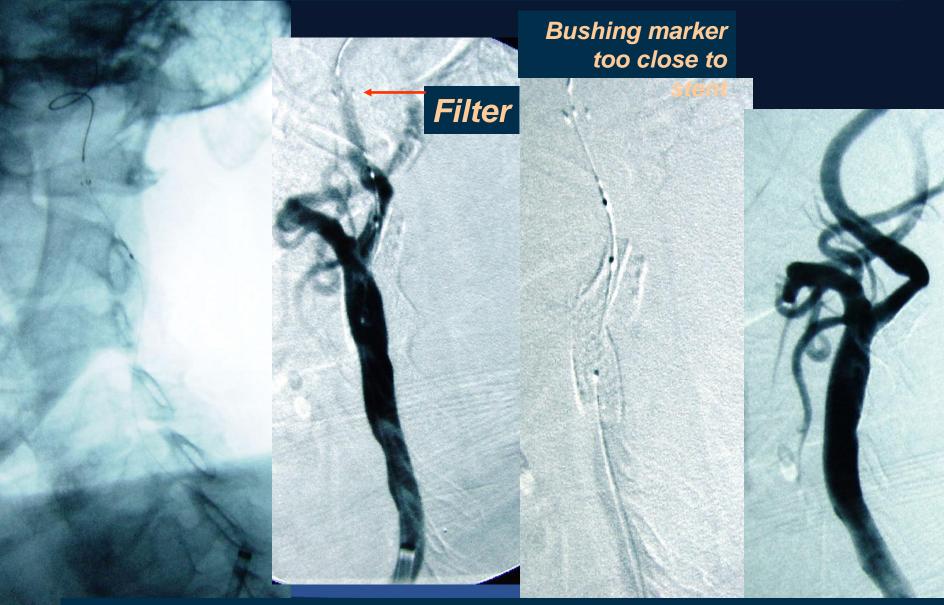

Each maneuver impacts the tension or stored energy in the system.

Tortuosity Conclusion

 Great vessels-affects sheath access and stability

 Bifurcation-stent choice (open cell), passage, location of stent placement

 Distal ICA-choice of protection, filter landing zone, filter retrieval





