Case 2 (48 yo F)

SAH due to ruptured left P1 tiny aneurysm (day 0. Hunt GII, Fisher G3)



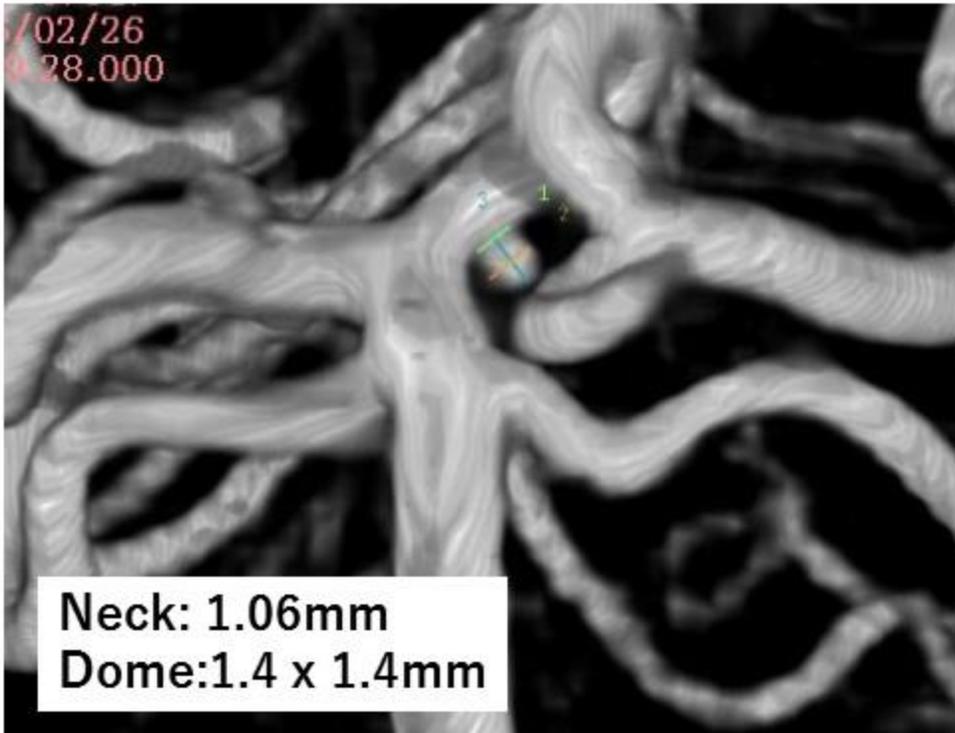

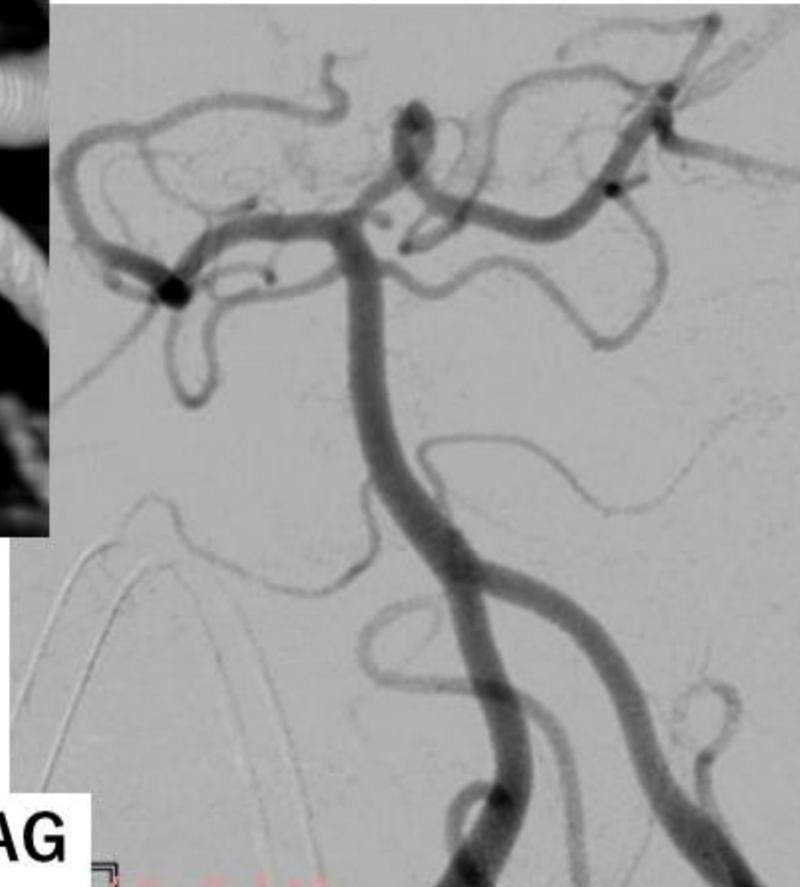

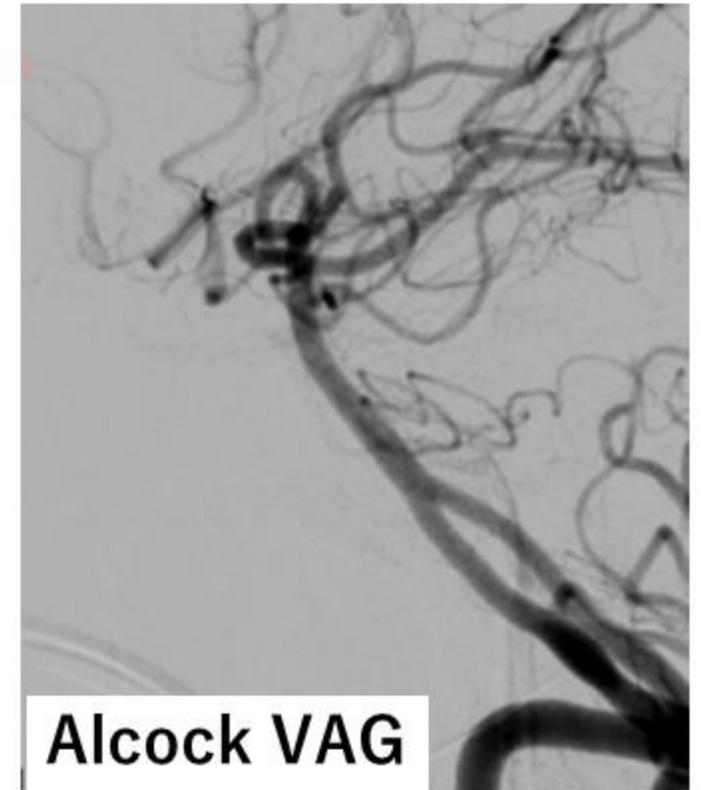

Diagnosis

Ruptured PCA (P1) aneurysm

Sacular or dissecting aneurysm??

Surgical strategy

Antiplatelet drug (clopidogrel 300mg, Aspirin 200mg, TXA2 inhibitor)
telescopic stent (Lvis Jr x 2) or Stent assist aneurysm embolization

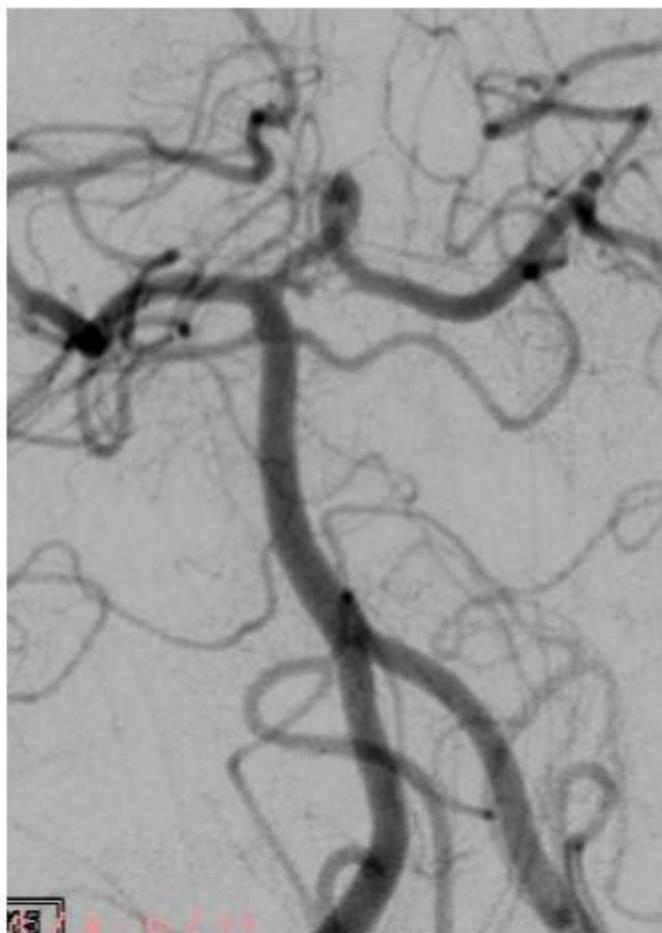

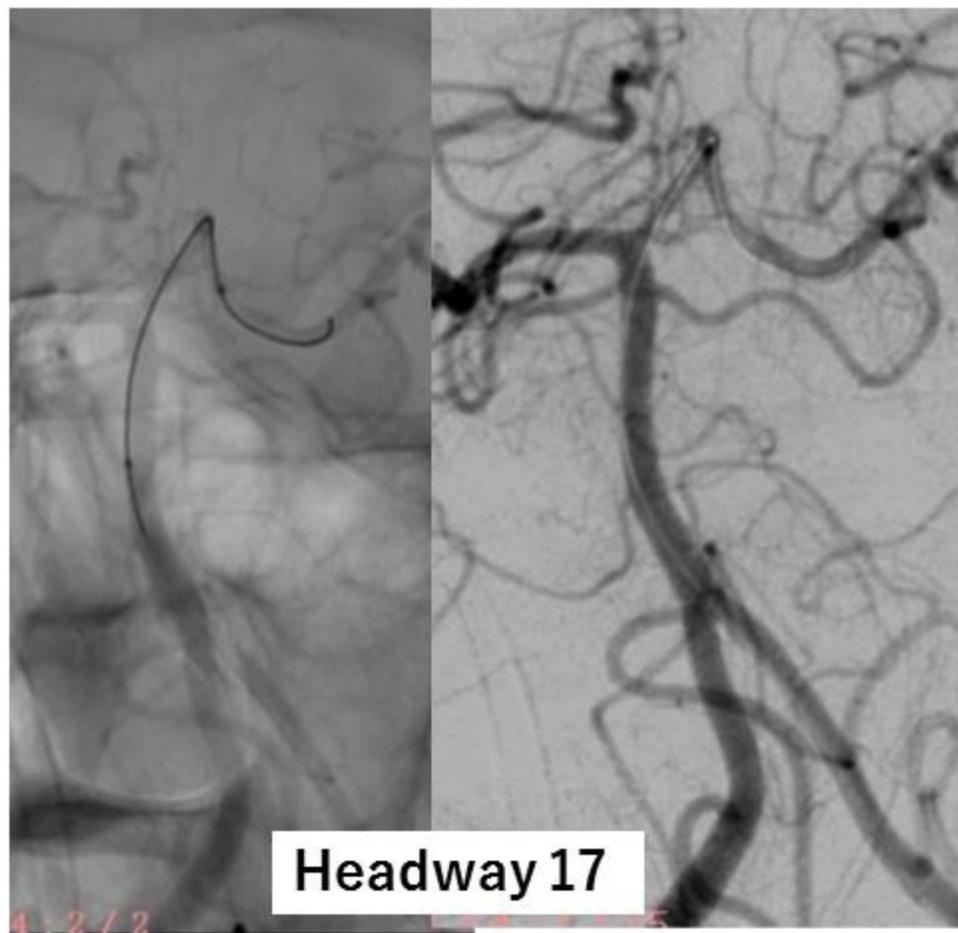

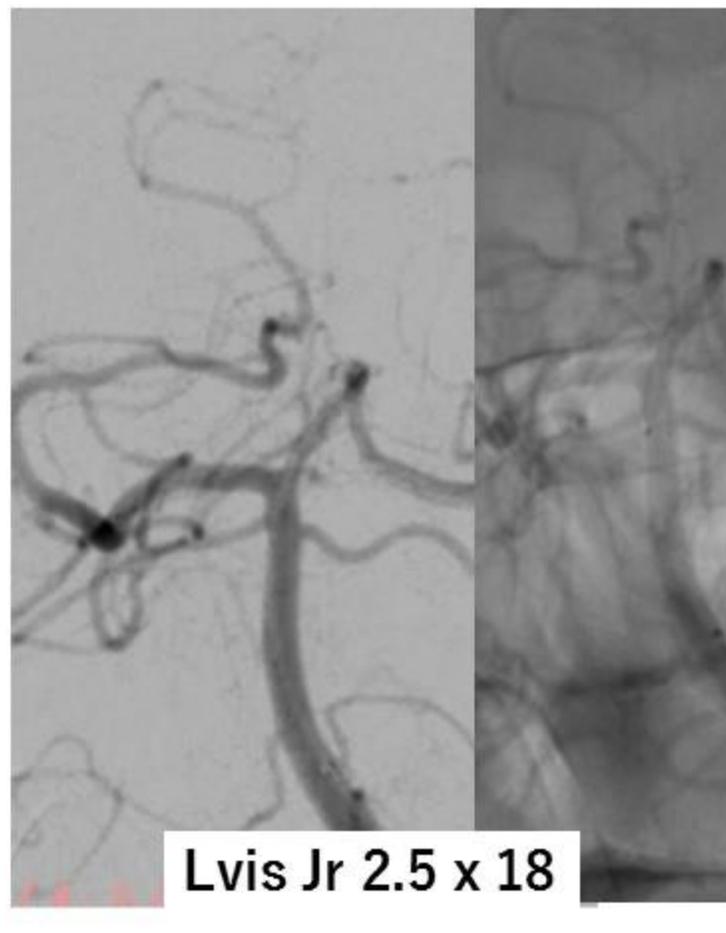

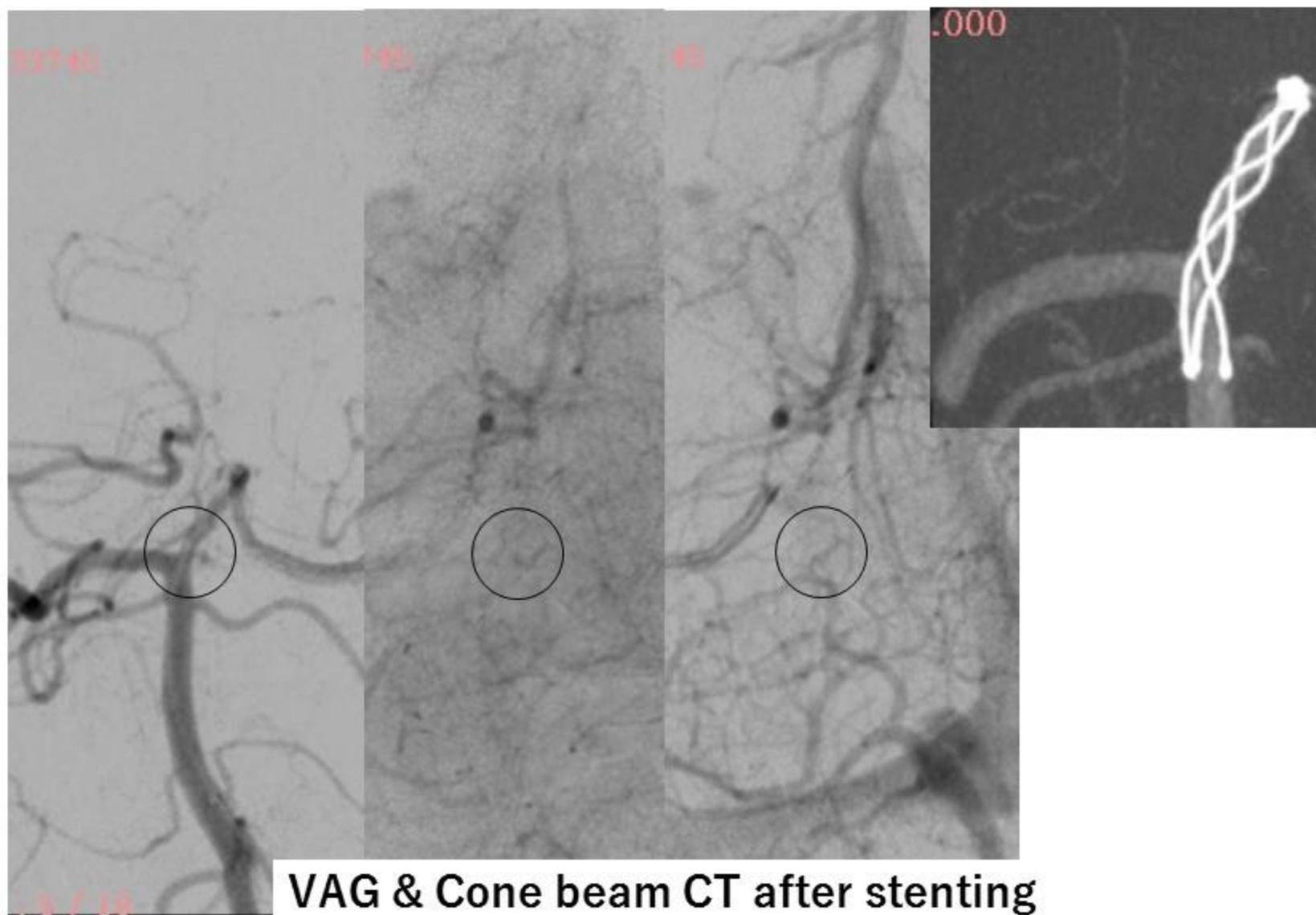

VAG & Cone beam CT after stenting



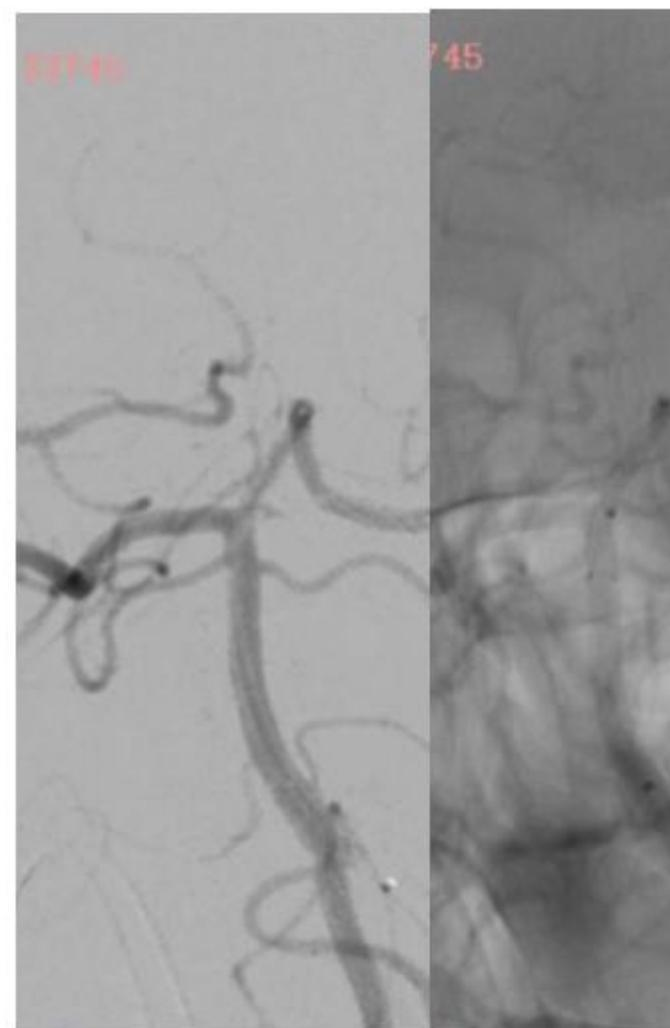

SL-10 @ neck (trans cell)





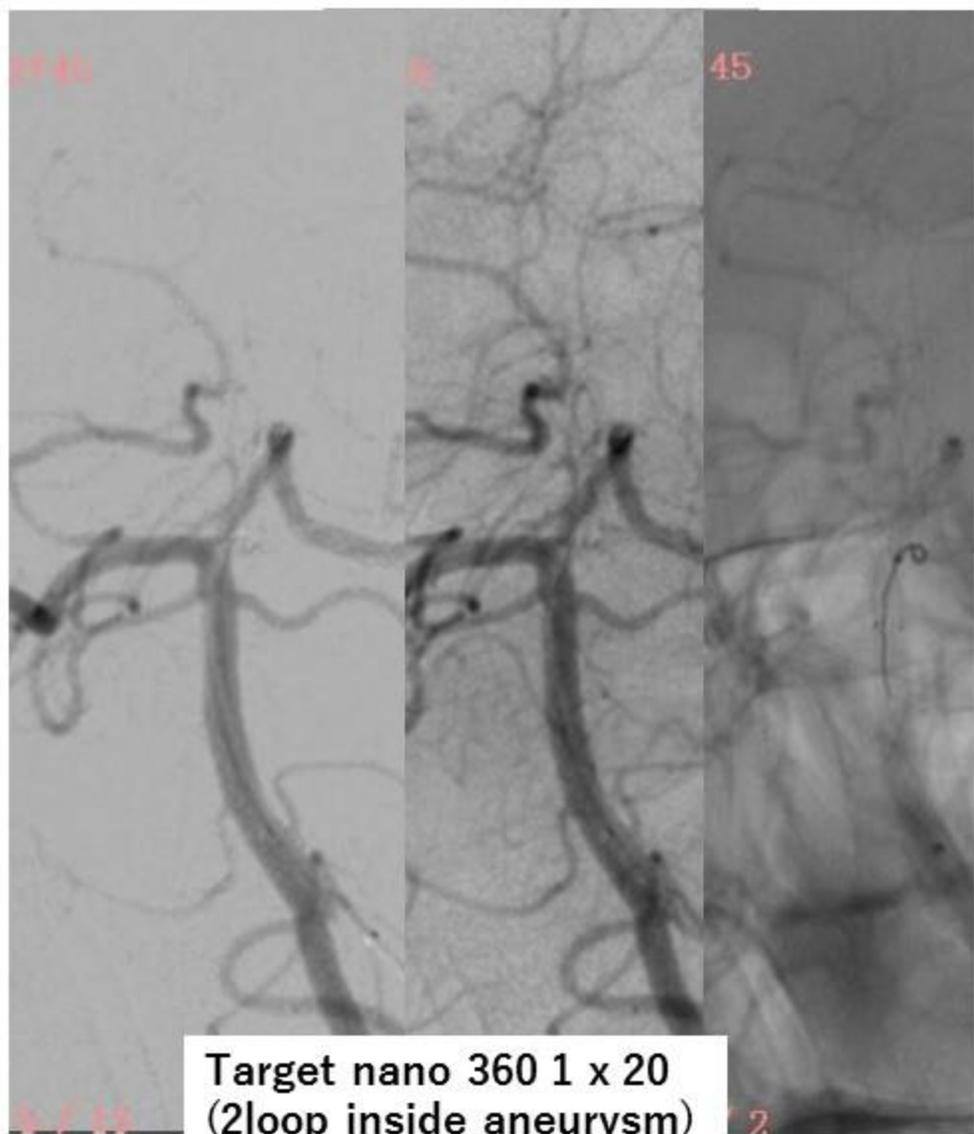

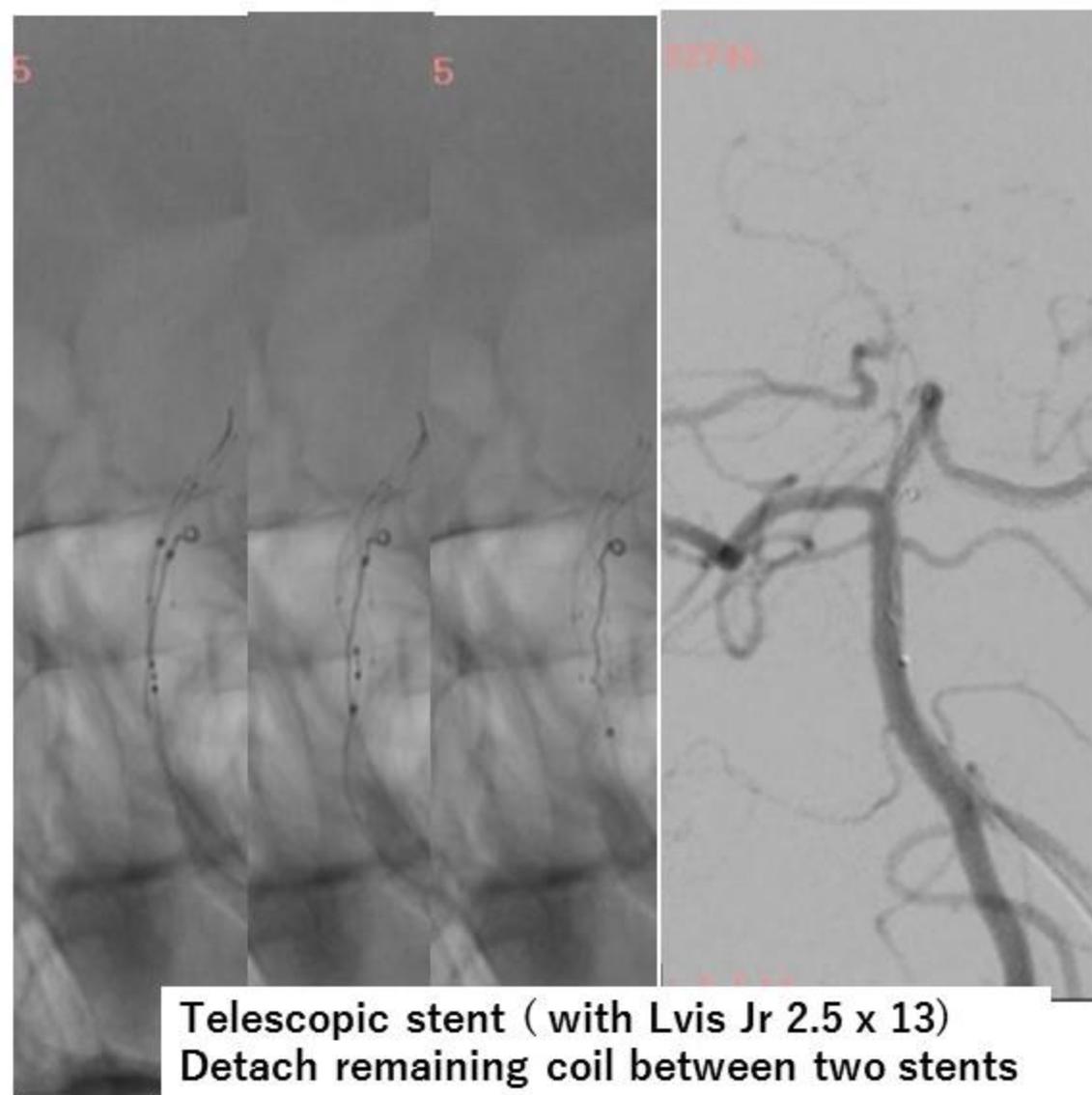

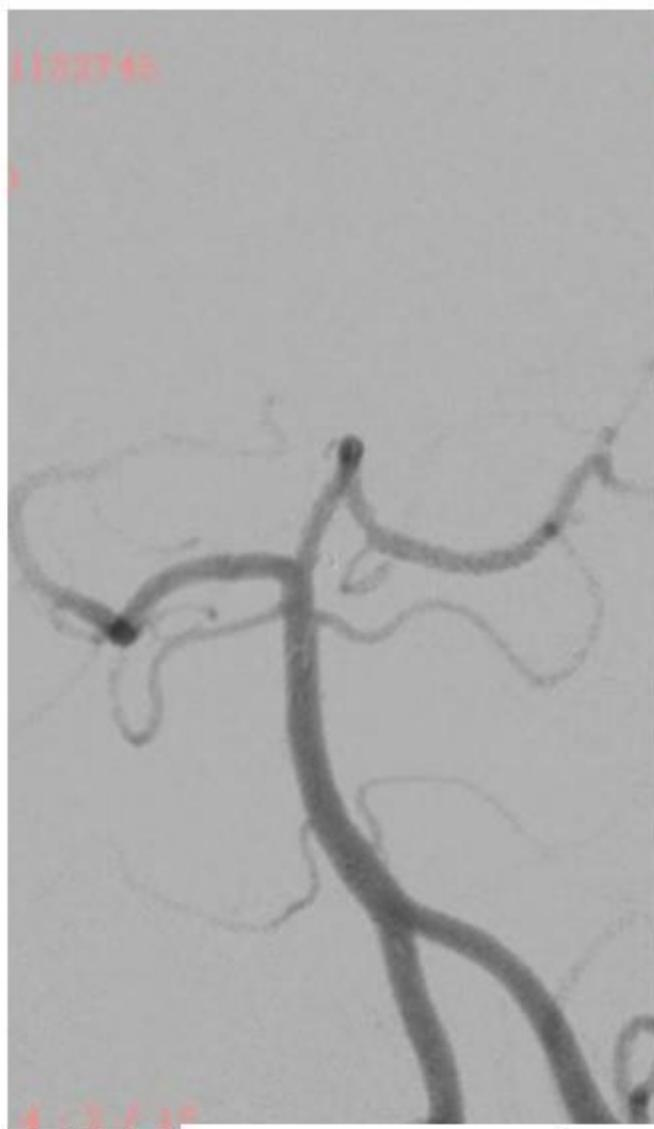

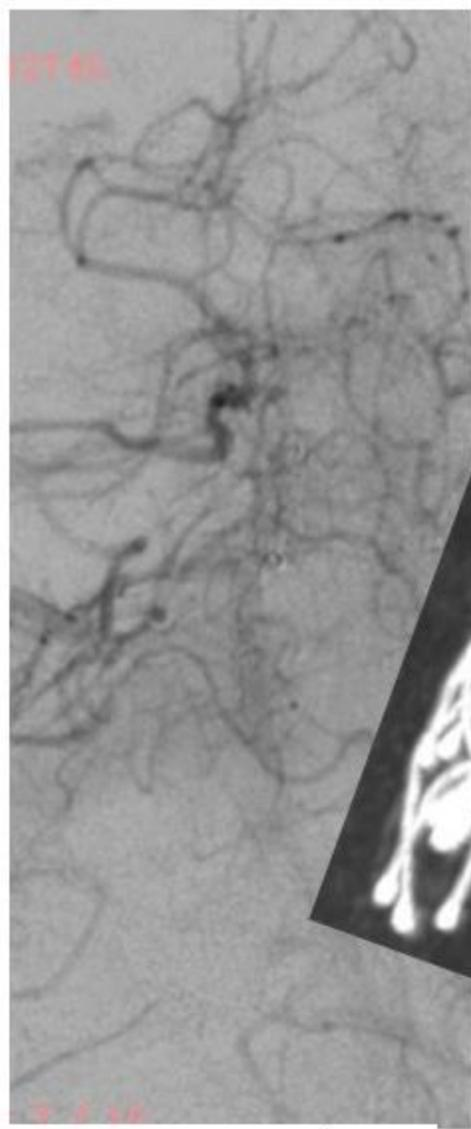

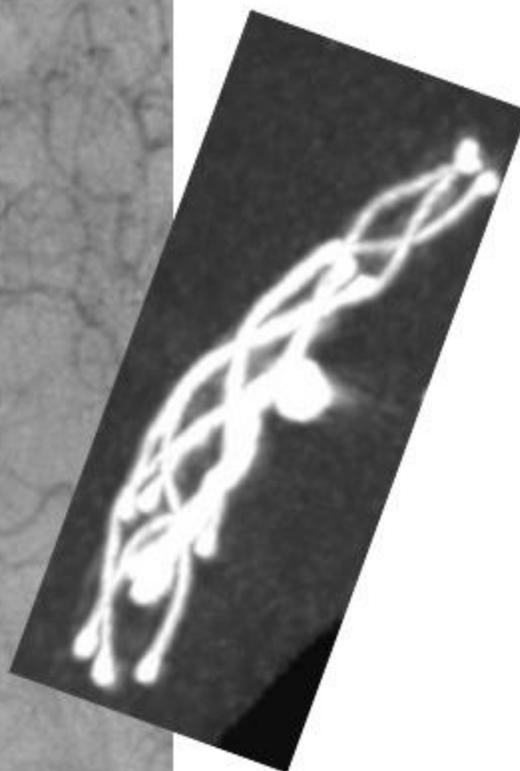

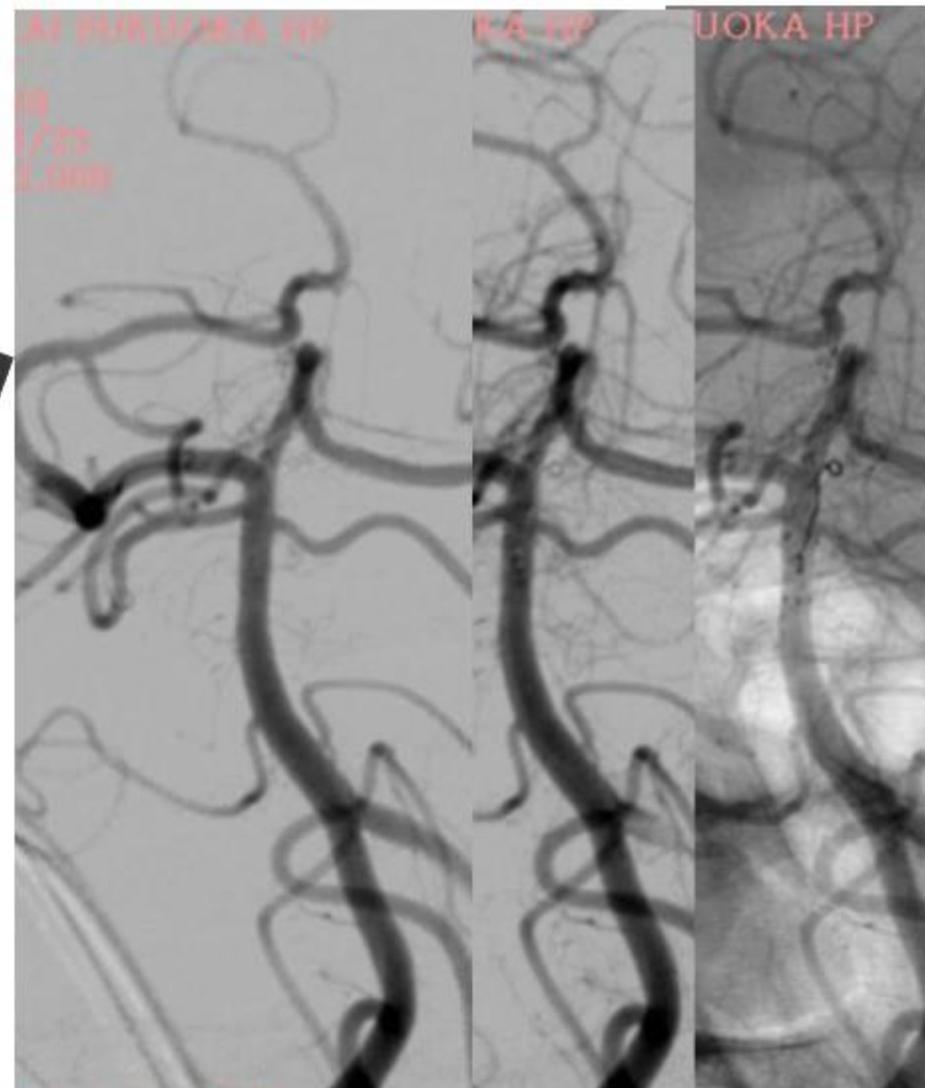

Telescopic stent (with Lvis Jr 2.5 x 13)
Detach remaining coil between two stents

Follow up VAG (before discharge day 21)
mRS: 0